



Himalayan DIAGNOSTICS

PT. NAME :	MRS. SOUMYA	AGE/SEX :	28 Y / F
REF. BY :	DR. ASTHA YADAV (AIIMS HOSPITAL)	DATE :	12.06.2023

INVESTIGATION: USG EARLY PREGNANCY (NT/NB SCAN)

LMP = 10/03/2023 GA (LMP) = 13 weeks 3 days EDD (LMP) = 15/12/2023

- Single live intrauterine fetus with variable position at present.
- CRL measures 6.64 cm corresponding to 13 weeks 0 day.
- Cardiac activity is present. (FHR = 154 b/min)
- Nuchal translucency measures 1.4 mm (within normal limits).
- Nasal bone is present, measures 2.7 mm.
- Intracranial translucency (IT) measures 1.0 mm (within normal limits).
- No tricuspid regurgitation noted.
- Ductus venosus shows normal waveform.
- Normal echogenic choroid plexus are seen.
- All four limbs are visualized. Stomach bubble is seen. No evidence of abnormal herniation is seen at umbilical cord insertion level.
- Placenta is anteriorly placed.
- Cervical length measures ~ 3.9 cm.
- Internal os is closed.
- No free fluid noted in pouch of Douglas.

IMPRESSION: USG EARLY PREGNANCY (NT/NB SCAN) REVEALS -

- Single live intrauterine fetus of 13 weeks 0 day +/- 1 week 1 day with normal NT-NB scan.
- EDD by USG: 18/12/2023

Declaration of the doctor/person conducting Ultrasound/Image scanning.

I, **Dr. Arvindra Singh** (Name of the doctor conducting ultrasound) declare that while conducting ultrasound/ image scanning on **Mrs. Soumya** (Name of pregnant woman), I have neither detected nor disclosed the sex of the fetus in any manner.

Consultant Radiologist
Dr. Arvindra Singh (M.D.)
Reg No. MP-17148

Consultant Radiologist
Dr. Sanjeev K Shukla (M.D.)
Reg No. MP-14228

Consultant Radiologist
Dr. Shivya Parashar (M.D.)
Reg No. MP- 23586

It is a professional opinion, not valid for medico legal purpose.

• This is only a professional opinion & not the diagnosis, Findings should be co-related clinically • Not for Medico legal Purposes.

4, Near AIIMS Gate No.-3, In Front of Gurudwara (Shakti Nagar Road), Saket Nagar, Bhopal (M.P.) Mob.: 8305083



अखिल भारतीय आयुर्विज्ञान संस्थान भोपाल
साकेत नगर, भोपाल 462 020 मध्य प्रदेश
All India Institute of Medical Sciences Bhopal
Saket Nagar, Bhopal 462 020 Madhya Pradesh

2076
2023

1pm.

DEPARTMENT OF OBSTETRICS AND GYNAECOLOGY
ANTENATAL RECORD

Patient-Id	21230/29/921.	Consultant in charge	Dr. R. (Mm/wed) (Ri)		
Patient's Name	Soumya. claudhary	Age	28	Religion	Hindu
Husband's Name	Ashutosh claudhary	Address	Bhopal.		
L.M.P.	1/03/23.	E.D.D	17/12/23	Menstrual cycle	
Married life	4yrs	Consanguinity			
Medical and Surgical History: Heart Disease, Diabetes, Operations, Allergies, HTN, BA, Epilepsy, TB, Others					
Family History: Diabetes, Hypertension, Allergies, Others					
Obstetrics History					

No.	Date of Birth	B/UB	Antenatal	Labour			Wt. at birth	Alive or Dead	Post Natal Complication
			Complication	Place	Spont /CS	Indication of CS			
1									
2									
3									
4									
5									
6									

Risk factors in present pregnancy

1. Elderly/Teenaged
2. Height <4'8"
3. Grand Multipara
4. Infertility Treated
5. H/O Vaginal Bleeding
6. Exposure to Teratogens
7. Anaemia
8. Past history of :
 - (i). SFD
 - (ii). LFD
 - (iii). Fetal Abnormality
 - (iv). Abortions
 - (v). Still birth/ Early Neonatal Death
 - (vi). Pre eclampsia / Eclampsia
 - (vii). DM
 - (viii). BT
 - (ix). Thyroid abnormality
 - (x). Preterm Labour
 - (xi). LSCS
 - (xii). Third Stage complication

INVESTIGATIONS

Blood gp.	Rh	ICT		
HIV	VDRL	HbsAg		
USG:				
Date		DATE		
HB				
urine R/E				
Urine C/S				
FBS				
PPBS				
TSH				
GTT				
Special investigation	HbA1C	ACA/LA		
Inj. TT1	Inj. TT2			

AIIMSB/2017/5000/GA











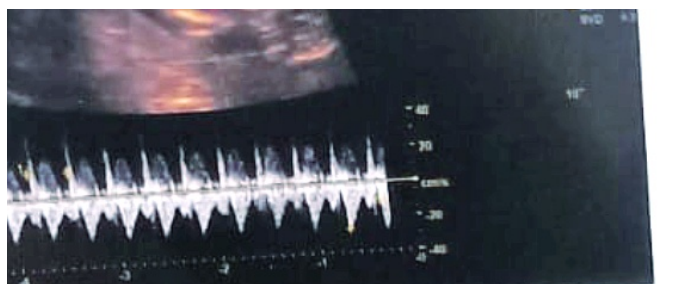

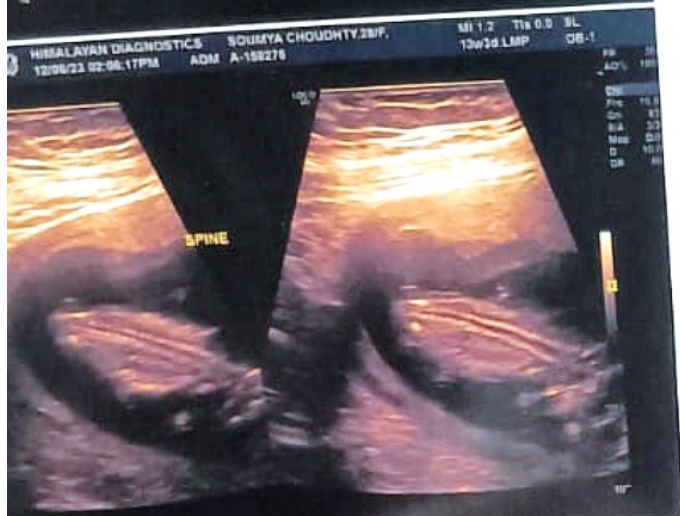

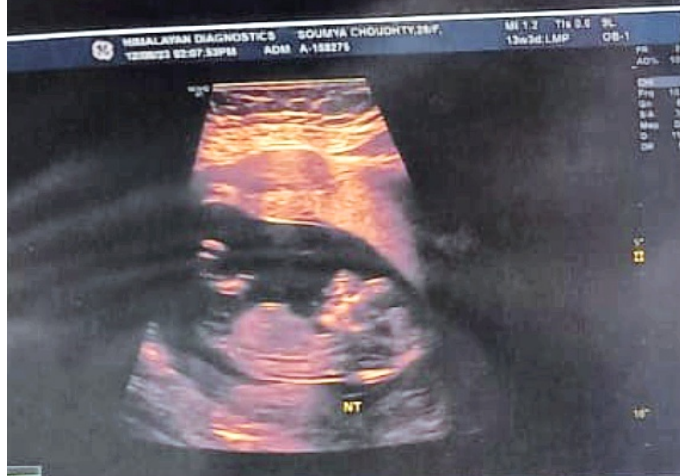

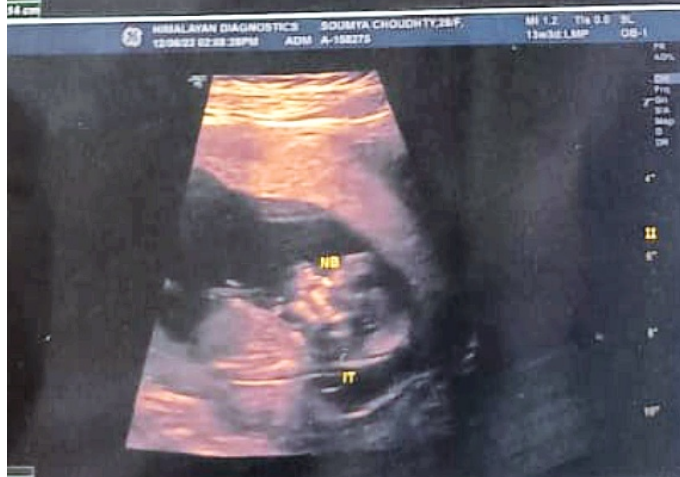

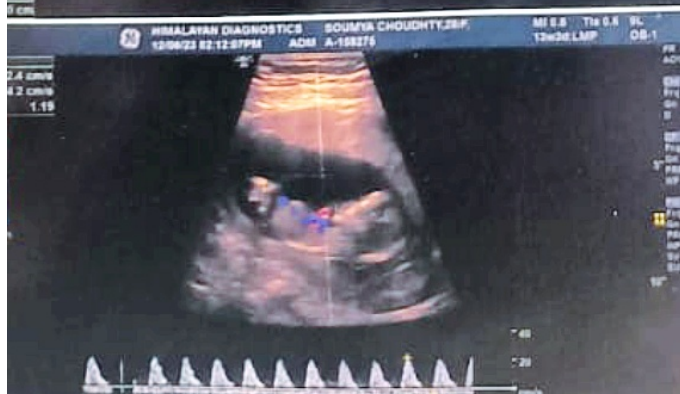

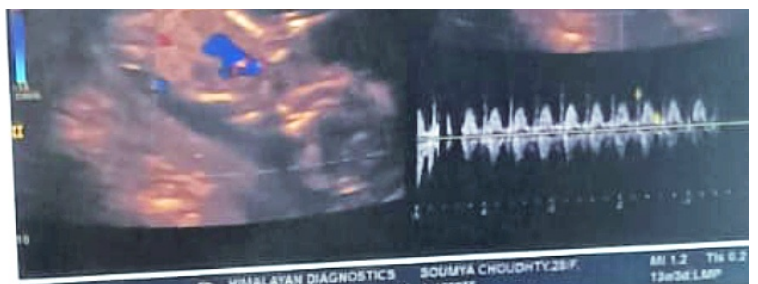

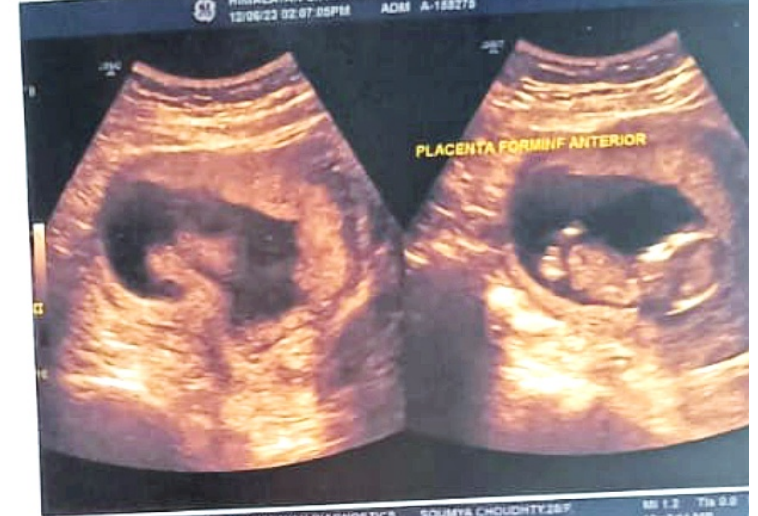

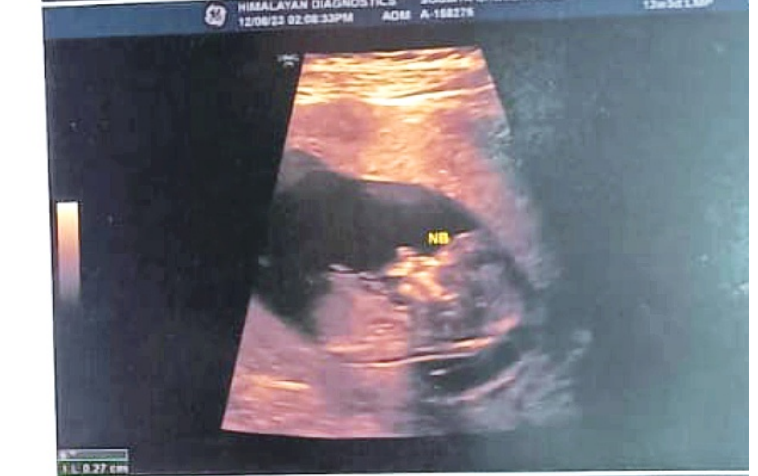

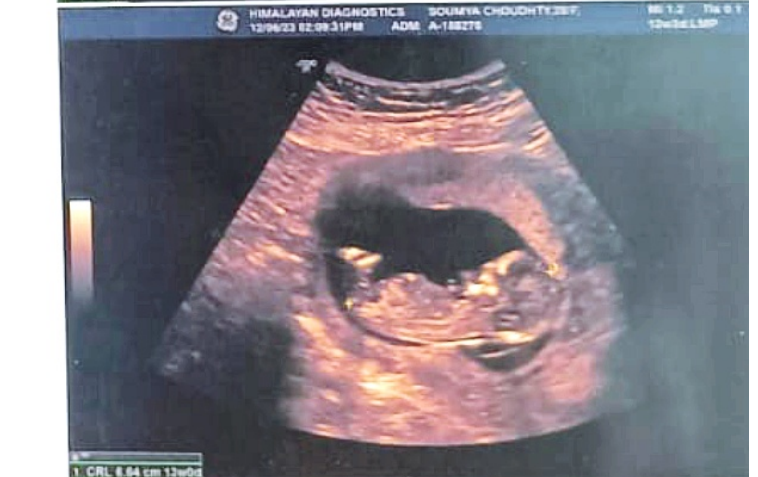

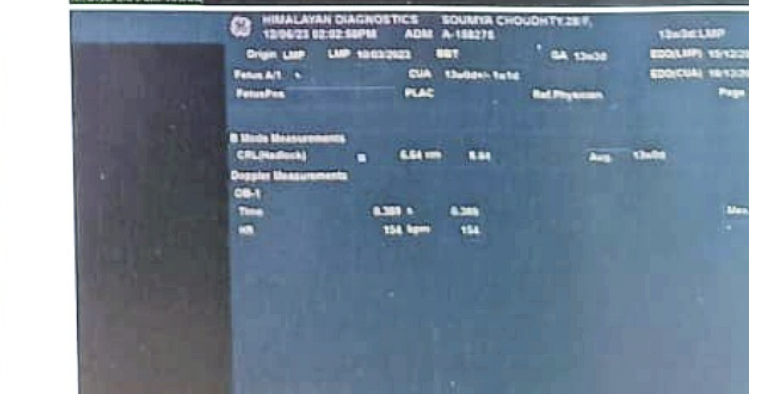

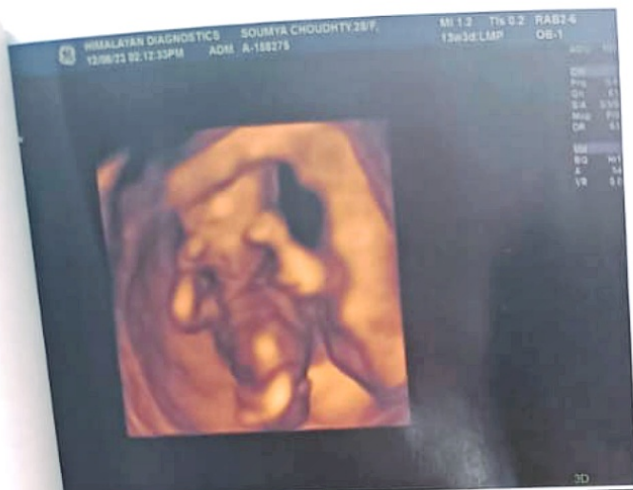

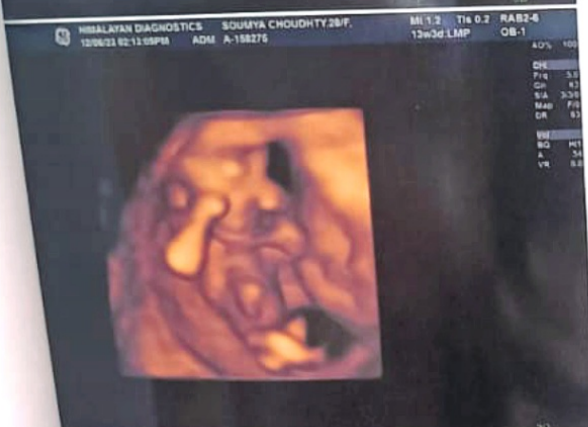

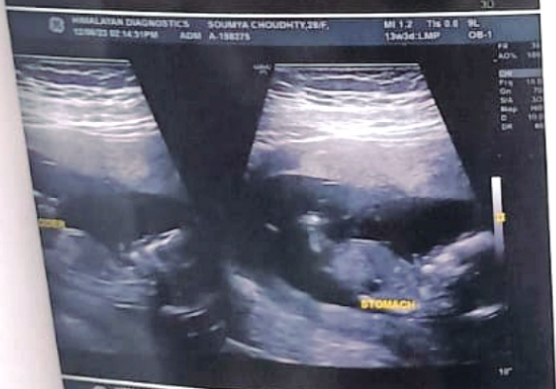

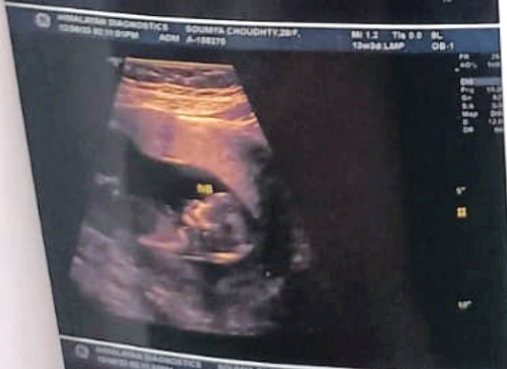

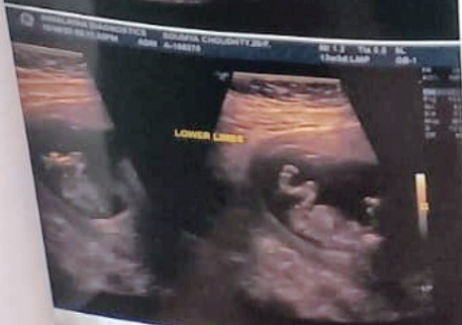

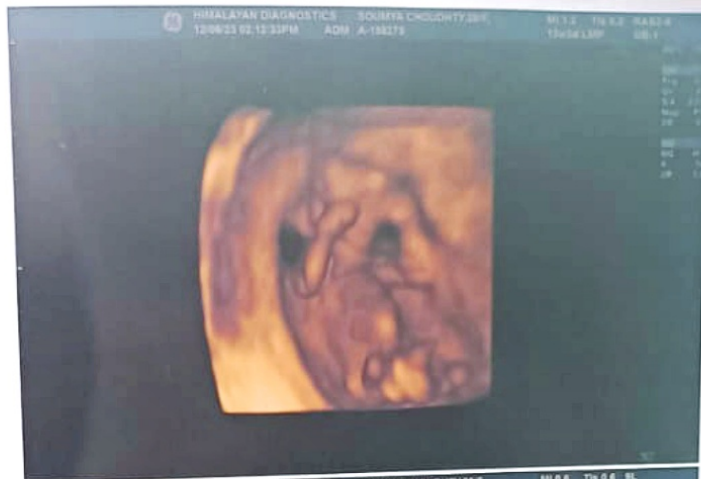

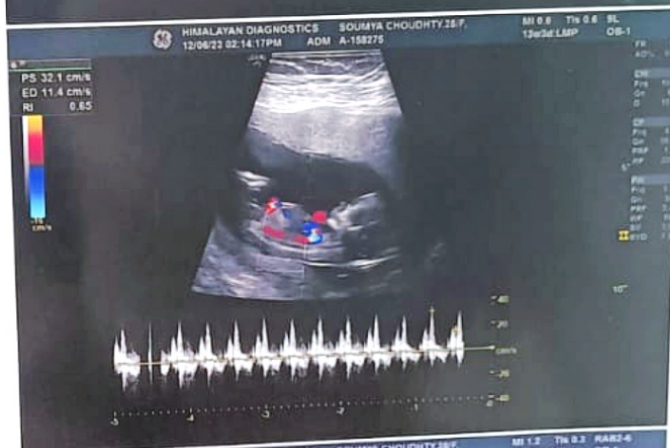

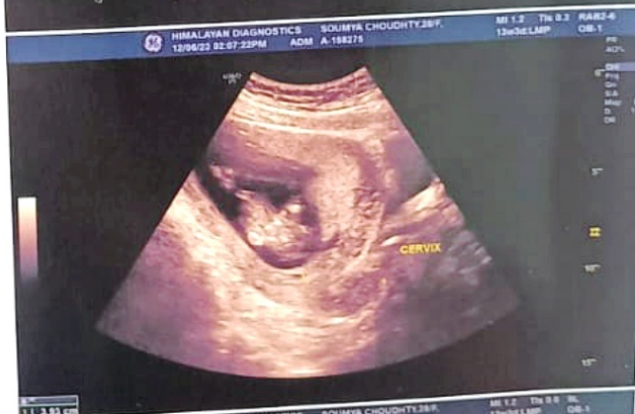

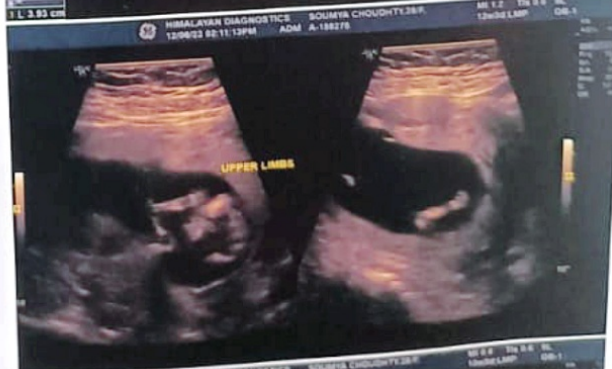

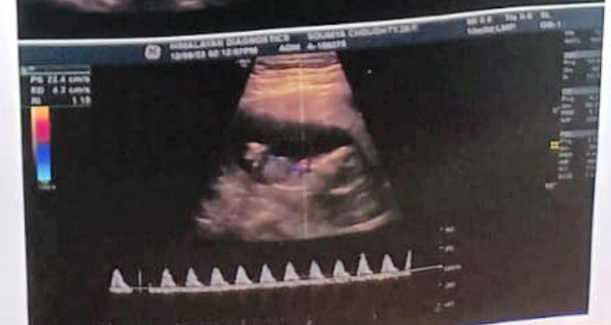

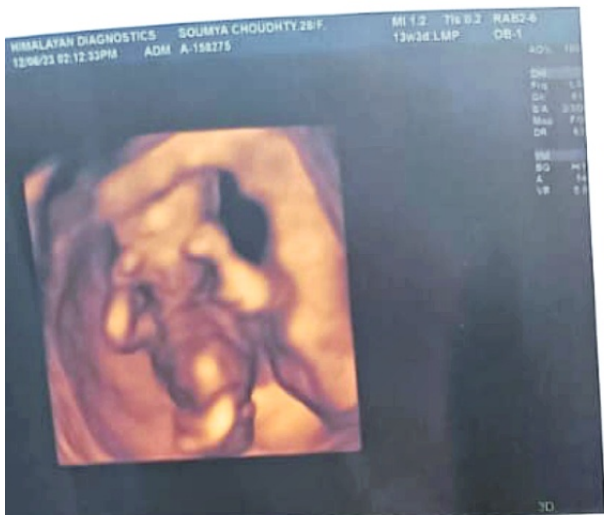

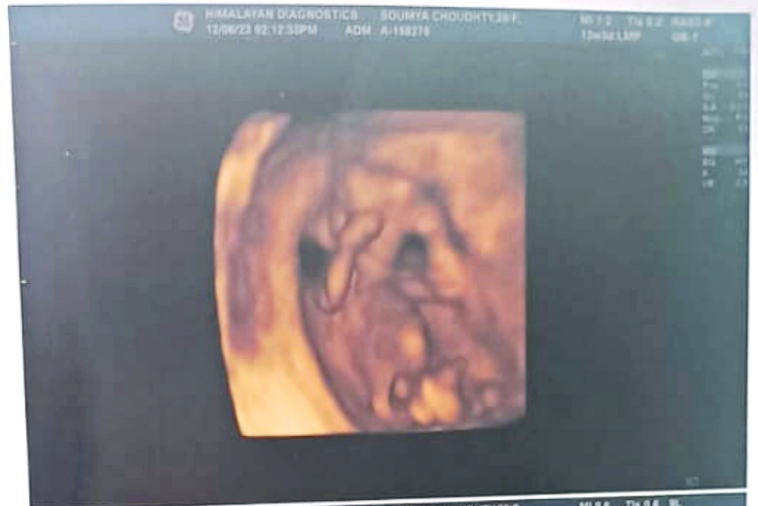

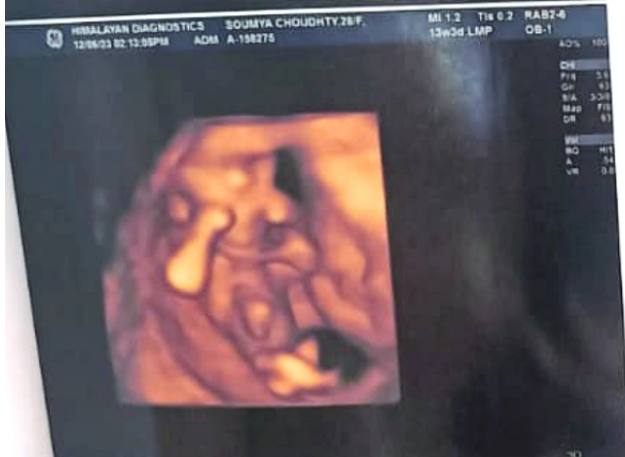

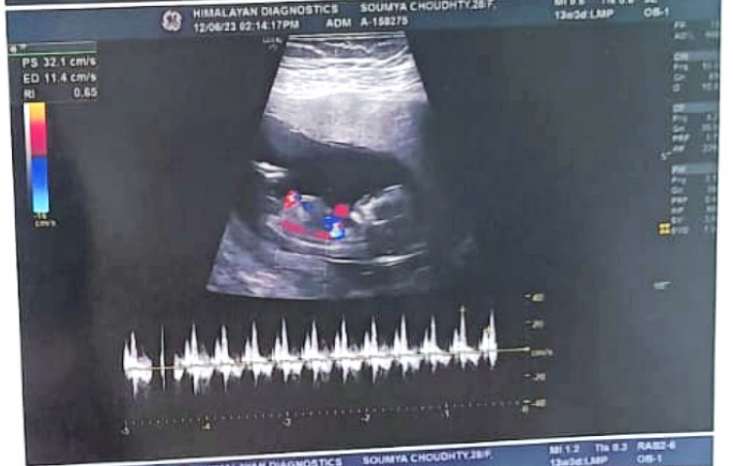

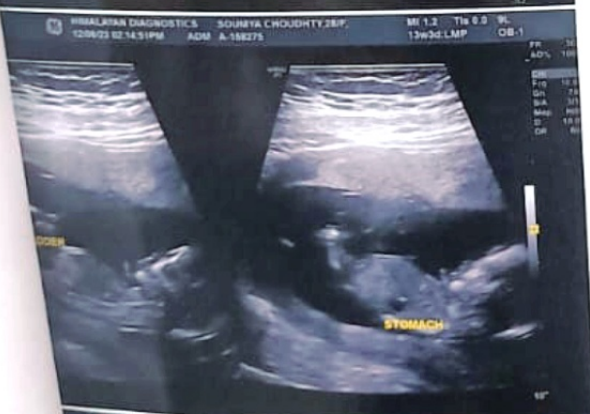

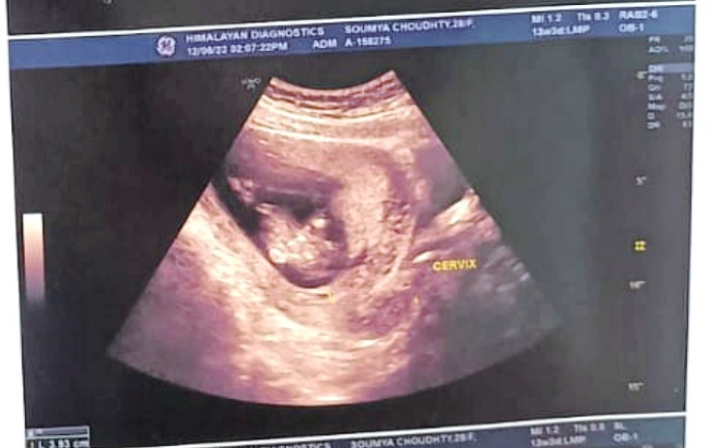

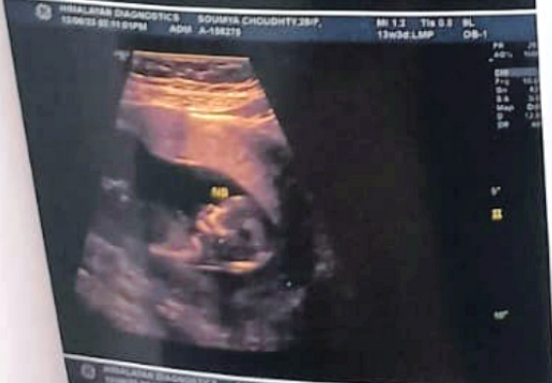

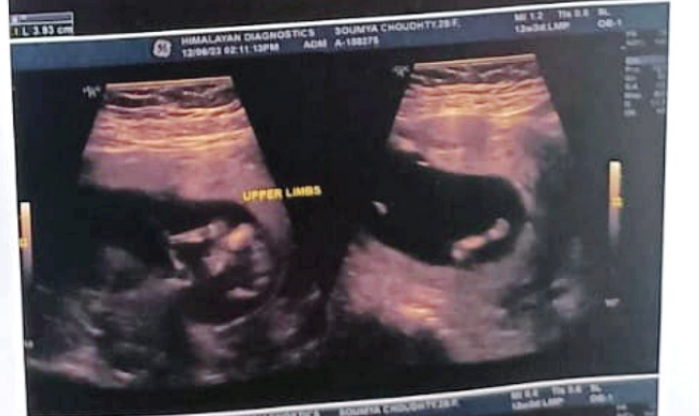

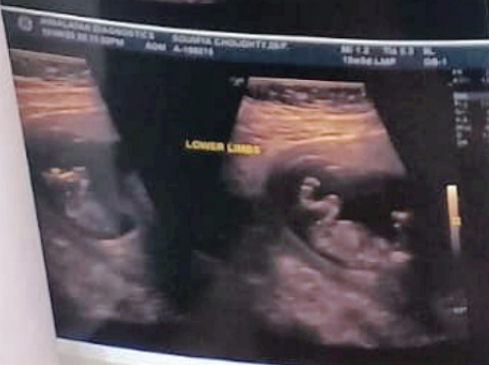

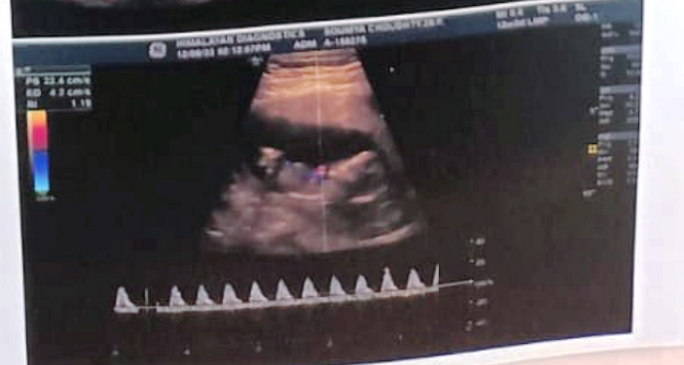

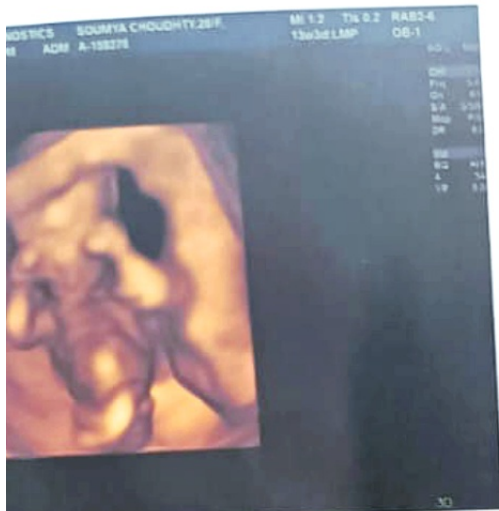

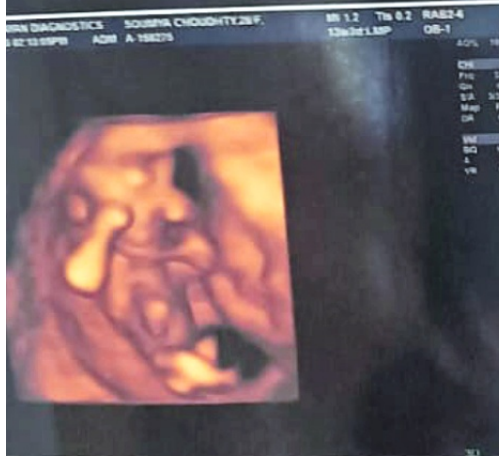

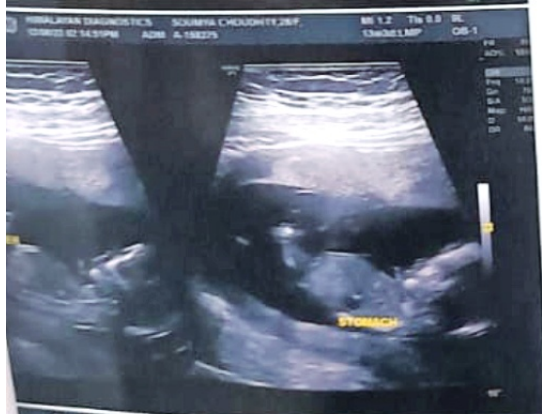

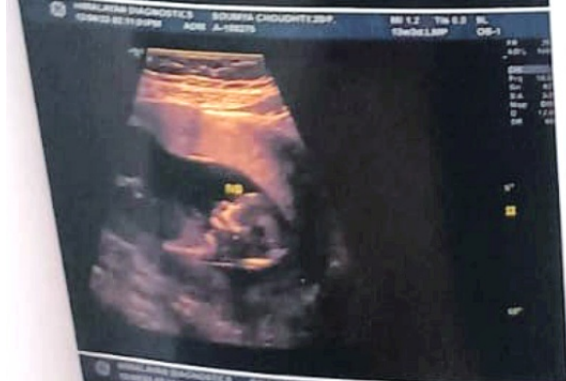

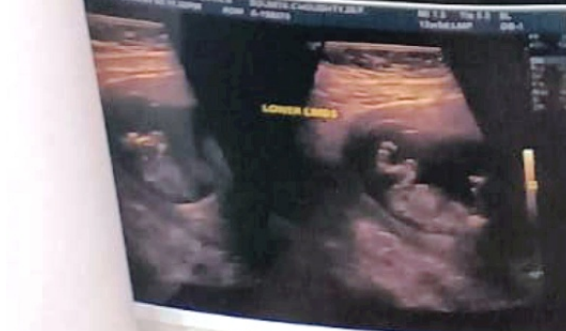

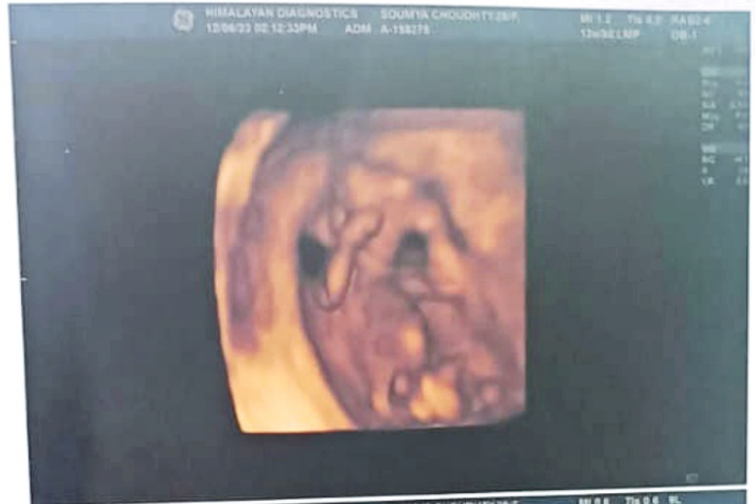

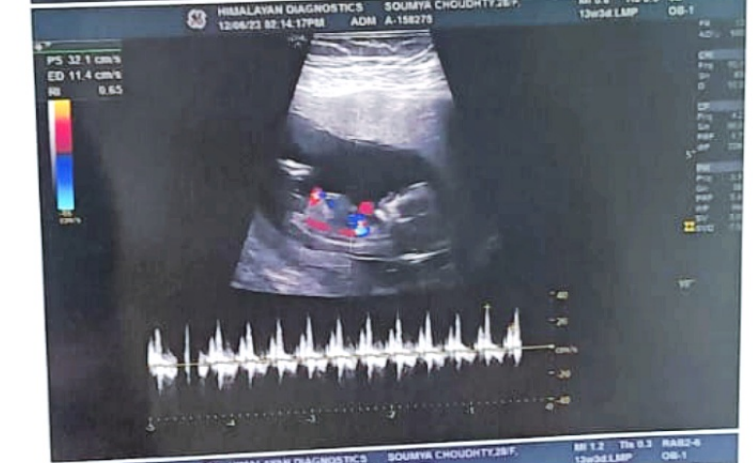

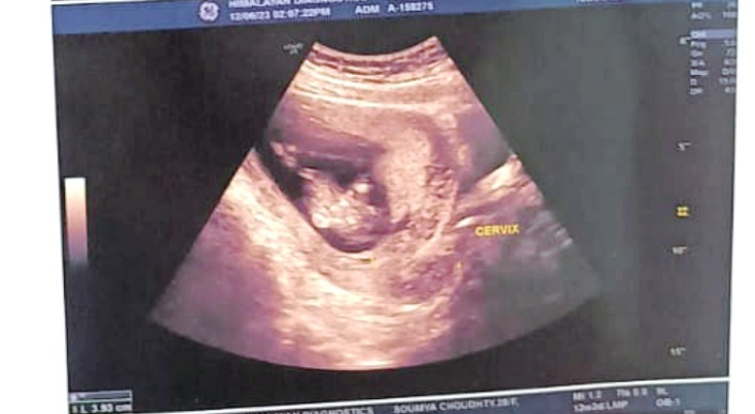

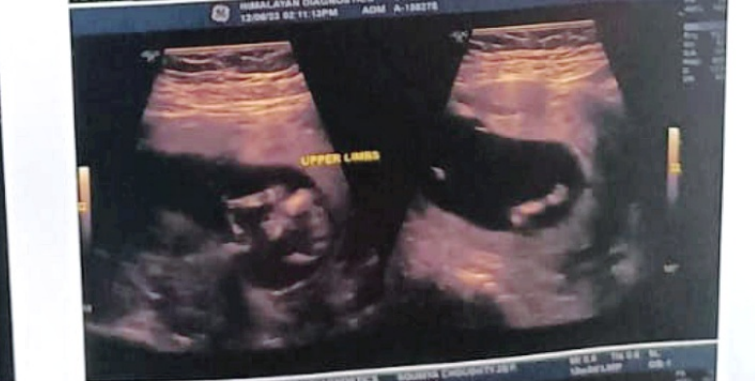

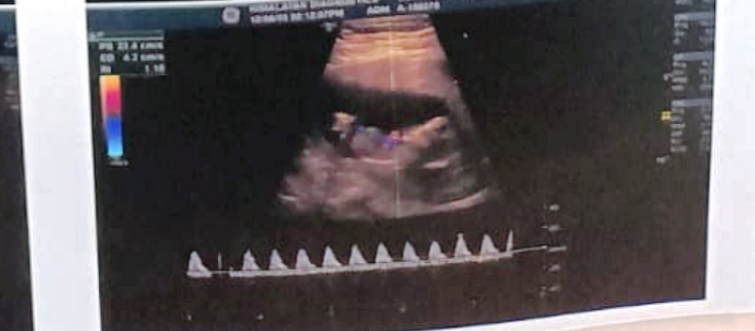

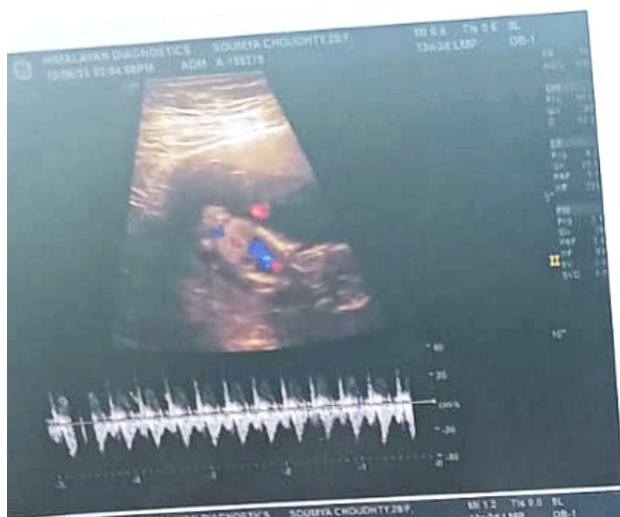

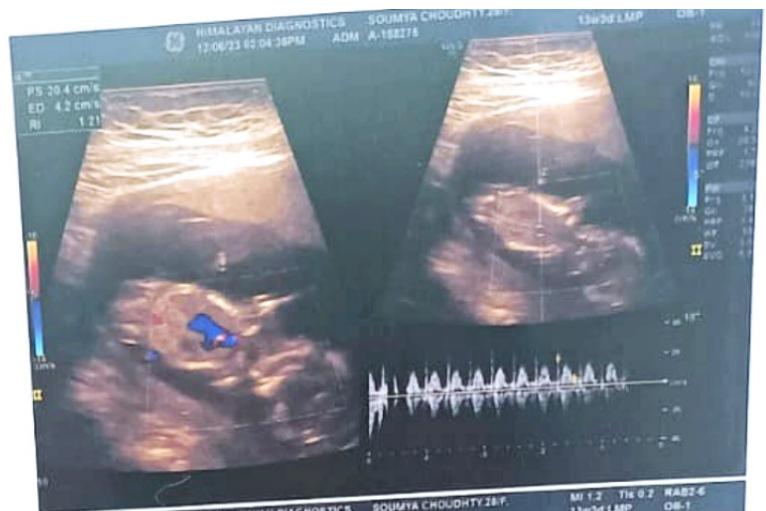

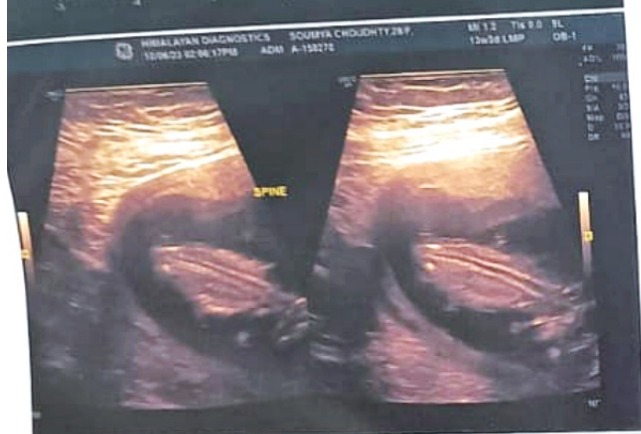

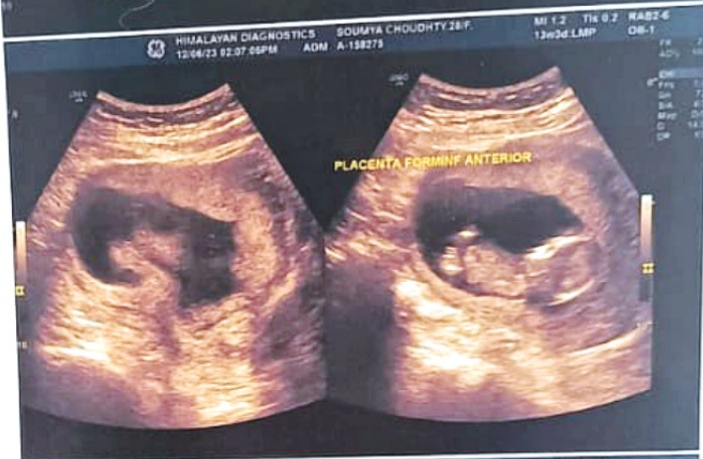

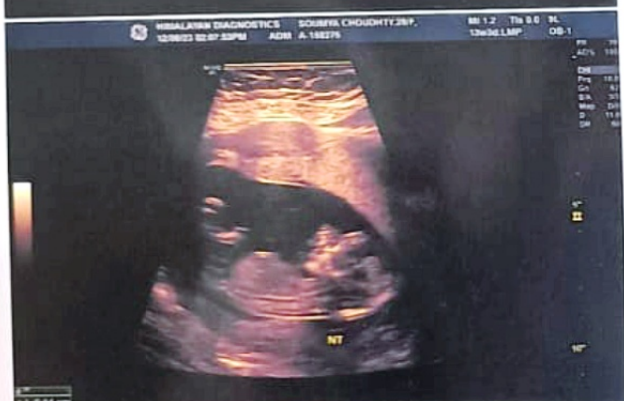

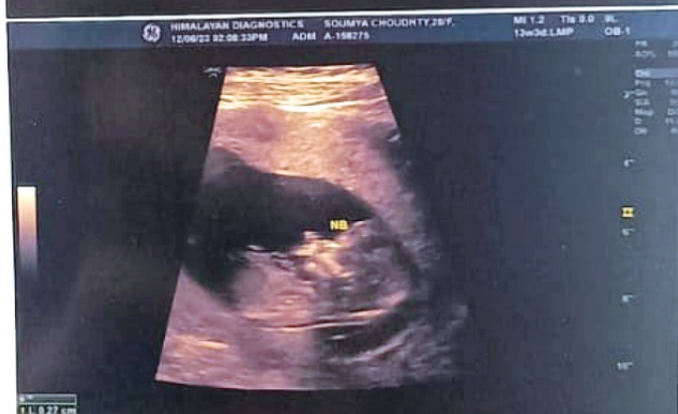

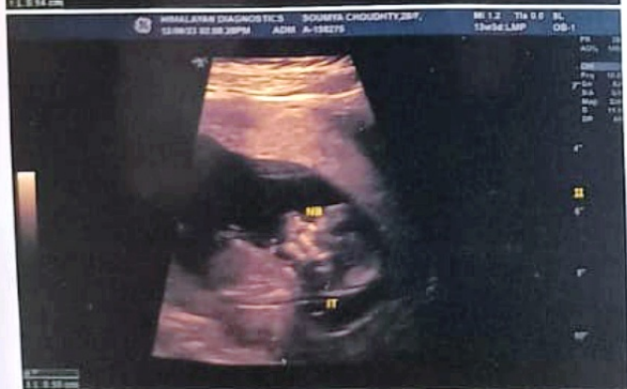

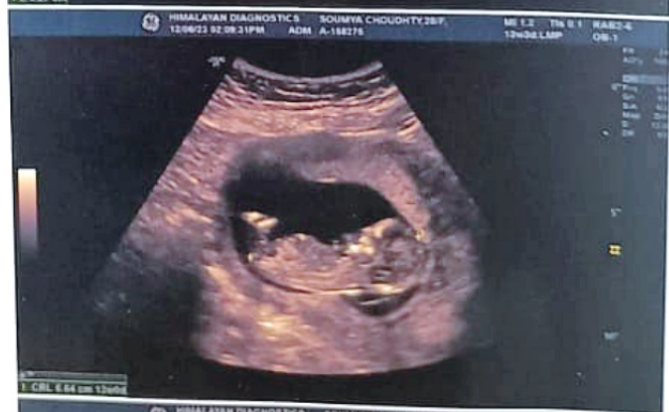

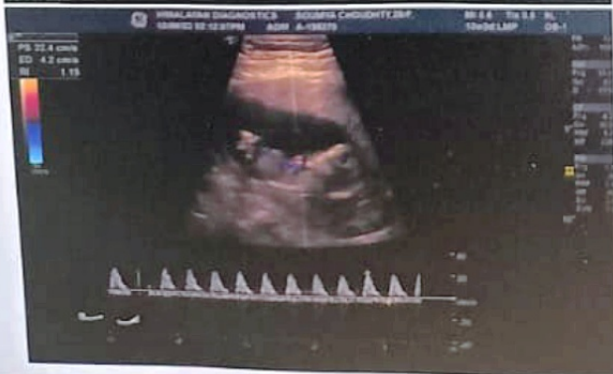

Origin: LMP	LMP	06/05/2023	WT	54	120kg	13w3d LMP
Fetus A1	a	CMA	12w3d to 14w	PLAC	Red Physician	13w3d LMP
Fetus B1	b	CMA	12w3d to 14w	PLAC	Red Physician	13w3d LMP
B-Mode Measurements						
CR/MS/MSA	a	8.84 cm	8.61	Aug	13w3d	
Doppler Measurements						
OB-1						
Time		0.300 s	0.300			
MS		104 bpm	104			

muskan hanber 201F

H. — 150 cm

weight — 42 kg

DOB 25-05-2003

DIAGNOSTICA SPAN

when quality matters....

| Mumbai | Pune | Barshi | Aurangabad | Bhopal | Nanded | Nash

To know more about our network, please visit our website

www.spandiagno.com

contact our customer care

+91 98887 99994

