



NAME : MRS. AMREEN BANO-  
AGE / SEX : 25 YEARS / FEMALE  
REF.BY : DR. B. DHOREPATIL.

DATE: 13.06.2023

**OBSTETRIC USG (NT)**

LMP: 16/03/2023      GA WITH LMP: 12 WEEKS 5 DAYS      EDD: 21/12/2023

A single intra uterine gestation is noted.

Fetal cardiac activity and fetal movements appear normal. FHR=169 bpm.

Placenta is anterior.

CRL = 5 cm (11 weeks 5 days)

Nuchal translucency is within normal limits and measures 0.09 cm.

All 4 limbs are visualized.

Maxillary triangle and nasal bone appear normal.

Ductus venosus appears normal.

No e/o tricuspid regurgitation.

Mean uterine artery PI : 2.3

Internal os is closed. Cervical length measures 3.7 cm.

**IMPRESSION:** A single live intra uterine gestation with average gestational age of 11 weeks 5 days.

EDD by USG: 28/12/2023.

**Suggest: correlation with dual marker and follow up at 19 weeks to rule out congenital anomalies.**

(All congenital abnormalities cannot be detected on USG.)

I Dr. KANCHAN KALE that while conducting USG on MRS. AMREEN BANO- ---  
I have neither detected nor disclosed the sex of her fetus to anybody in any manner.

**DR.KANCHAN. B. KALE**  
MBBS, DMRE.  
Consultant Radiologist

**DR. KANCHAN B. KALE**  
MBBS, DMRE  
Consultant Radiologist  
Reg. No.:2005/03/2129

SECTION D: Declaration

DECLARATION OF THE PERSON UNDERGOING PRENATAL DIAGNOSTIC TEST/ PROCEDURE

I, Mrs./Ms AMREEN BANO---declarer that by undergoing...ultrasound prenatal diagnostic procedure I do not want to know the sex of my fetus.

Date : 13.06.2023

*Amreen*

DECLARATION OF DOCTOR/PERSON CONDUCTING PRE NATAL DIAGNOSTIC PROCEDURE/TEST

I, DR. Kanchan Kale declare that while conducting ultrasonography / image scanning on

MRS. AMREEN BANO ----I have neither detected nor disclosed the sex of her fetus to anybody in manner.

Date : 13.06 .2023

Place: pune

Signature:



Name in Capitals , Registration Number with se  
The Gynaecologist / Radiologist/Registered Me  
Practitioner Conducting Diagnostic Procedure

DR. KANCHAN B. KALE

MBBS, DMR

Consultant Radiologist

Reg. No.: 2005/03/2129



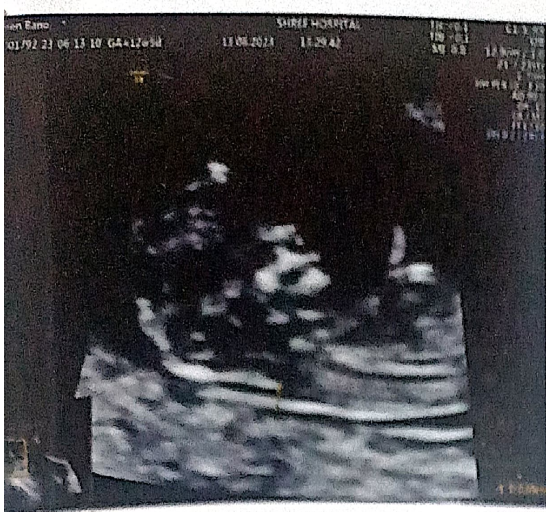

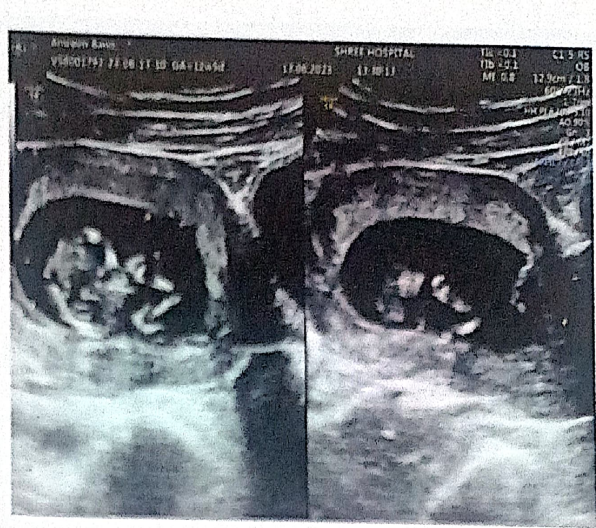

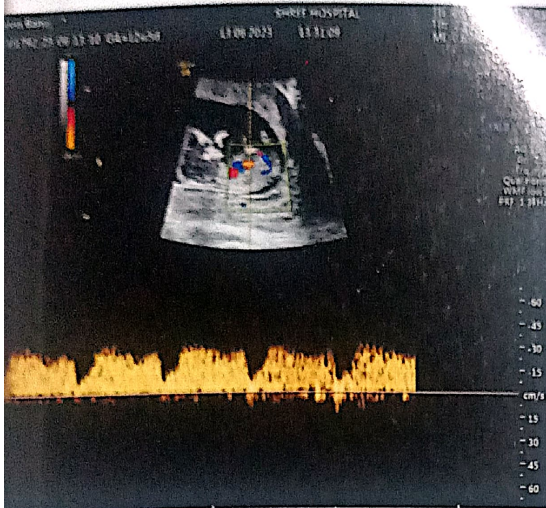

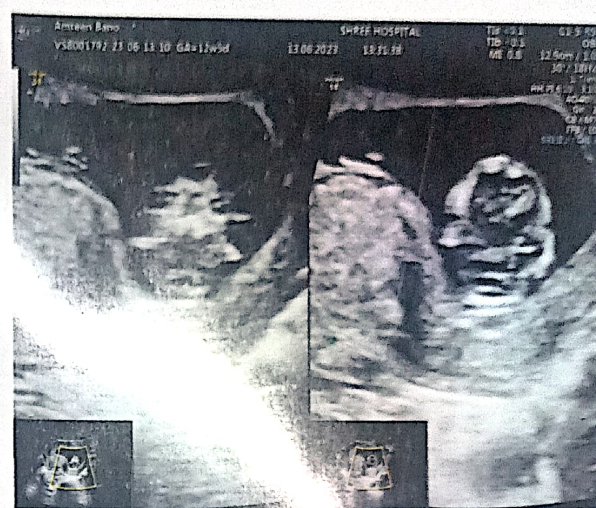

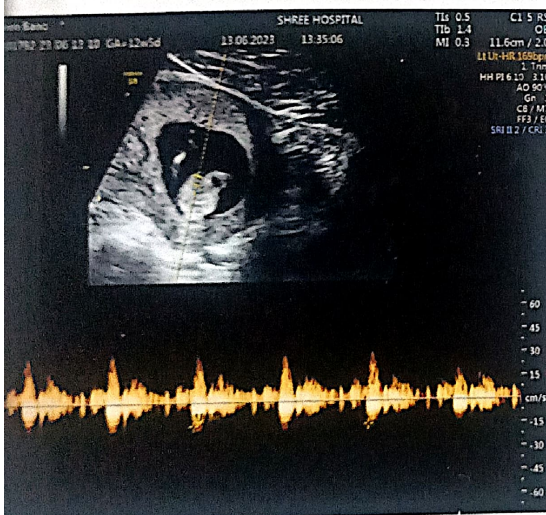

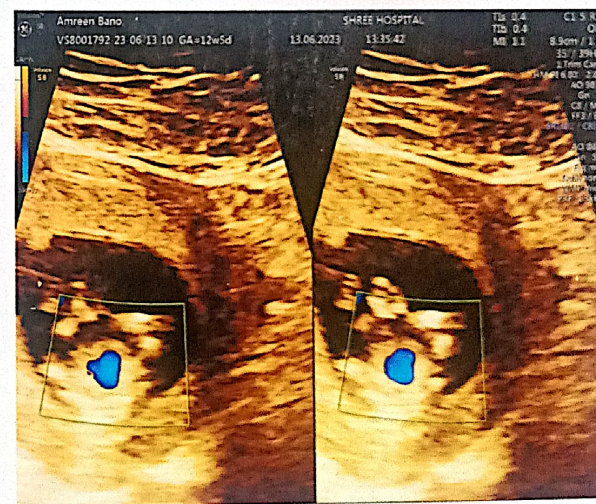

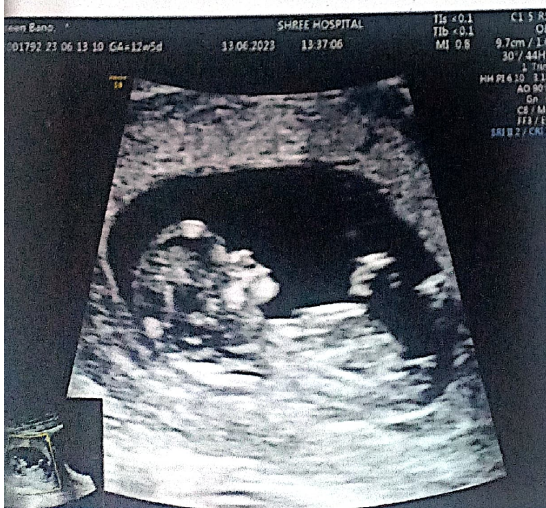

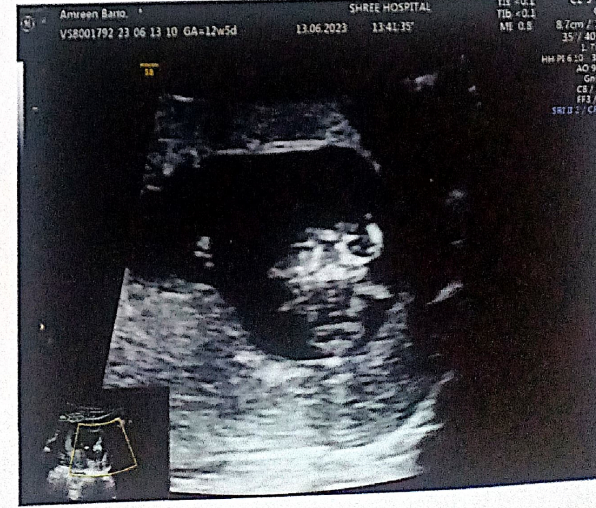

Amreen Bano

25 / Fe

Double marker

D.O.B 17 / 10 / 97

Wt

81 kg

Ht

158 cm