

4D TARGET SCAN

Name MRS NISHA	Ref By DR P SINGH
Age/Sex-A/F	Date 20 /6 /23

REPORT

FETAL CNS

Fetal spine is traced normal.

No evidence of any spina bifida or meningomyelocele is seen.

Fetal brain is normal.

Both thalamus, cerebellum and cavum septum are normal.

Ventricles and brain stem are normal.

No evidence of hydrocephalus is seen

FETAL LIMBS

Fetal upper and lower limbs are normal.

Hands and feet are normal.

No evidence of CTEV is seen.

FETAL CHEST & ABDOMEN

Both lungs are normal.

Normal four chambers of heart seen (dedicated fetal echo not done).

No evidence of any omphalocele is seen.

No evidence of gastroschisis is seen.

No diaphragmatic hernia / sequestration.

Fetal- Liver, stomach, both kidney and urinary bladder are normal.

No dilated echogenic bowel loops seen.

Dr. SAURABH BAWEJA
DMRD, DNB
Radiologist & Sonologist
Reg. No.: MP-2169



Pt. Name - Nisha Pawar - 22 Y

Husband - Vijay Pawar

WT - 41.8 kg

BP - 110/70 mmHg

P/R - 70/min

SpO₂ - 96 %

DOB - 12/05/2001

Ad. L2-58 Sant Ashram Nagar

Fave - 3 Jahanpur Bhopal

mob. No. 700086893

BAWEJA SONOGRAPHY CENTRE

SHOP NO.7, G.F.-2, NIRUPAM ESTATE, HOSHANGABAD ROAD, BHOPAL.

40

Dr.Saurabh Baweja
MBBS, DMRD, DNB
Mobi:-9303131845, 7723965552

Name	MRS NISHA	A/F	REF	DR P SINGH
			20/6/23	

USG ANC'

single live intrauterine 'fetus is seen' with variable position GA 20 weeks 3d

cardiac activity normal HR 150 b/min

PD	51	mm	GA 21 weeks 3d
L	31.5	mm	GA 19 weeks 5d
AC	146.9	mm	GA 20 weeks

stomach bladder seen

Amniotic fluid is adequate

AFI 13

EDD by USG 4/11/23

uterine spine is normal

Placenta is posterior upper mid segment
EFW 320 gms
C/S closed Cx 40 mm Long

Single live intrauterine fetus is seen with variable position presently GA 20 weeks 3d

declaration

Dr S Baweja declare while doing ultrasound of Mrs NISHA I have not disclosed the sex of her fetus
to anybody in any manner.



Dr. SAURABH BAWEJA
DMRD, DNB
Radiologist & Sonologist
Reg. No.: MP-2169



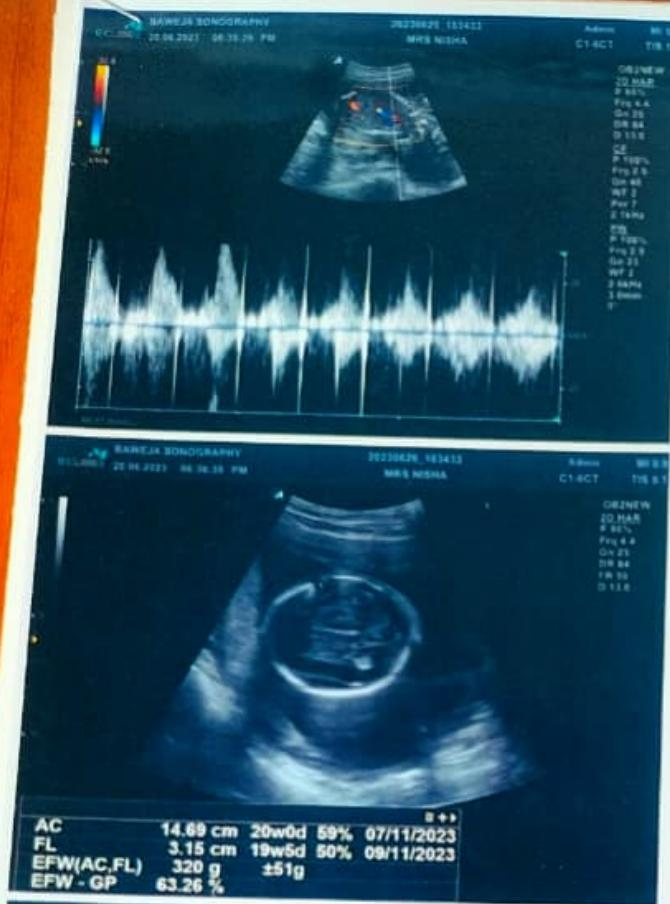

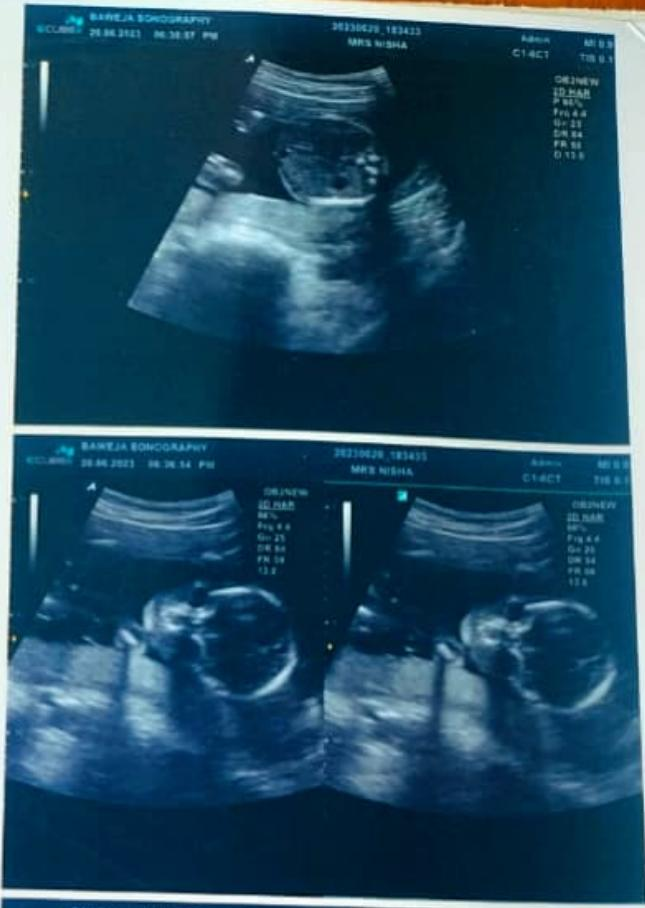

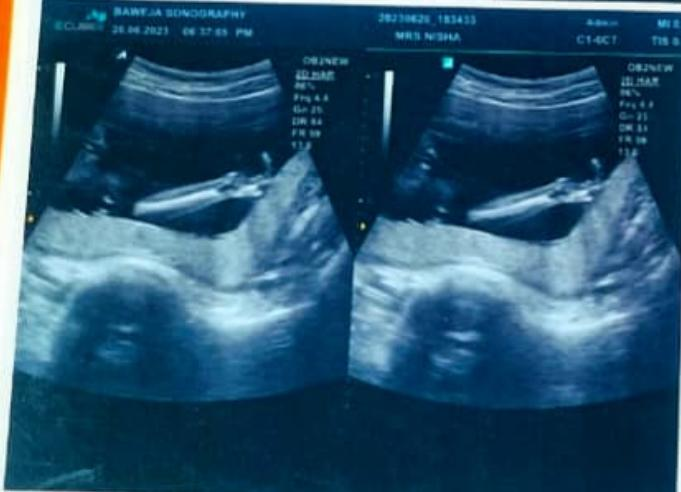

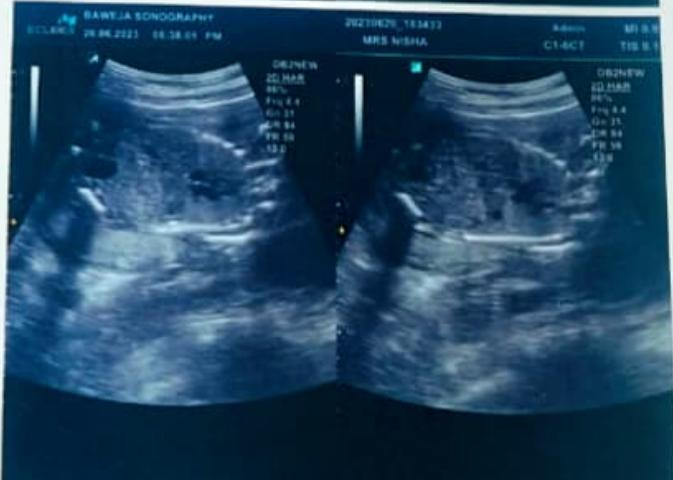

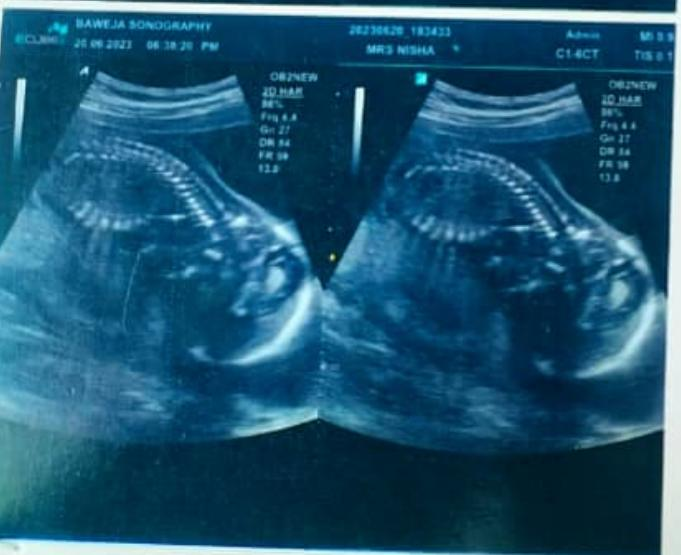

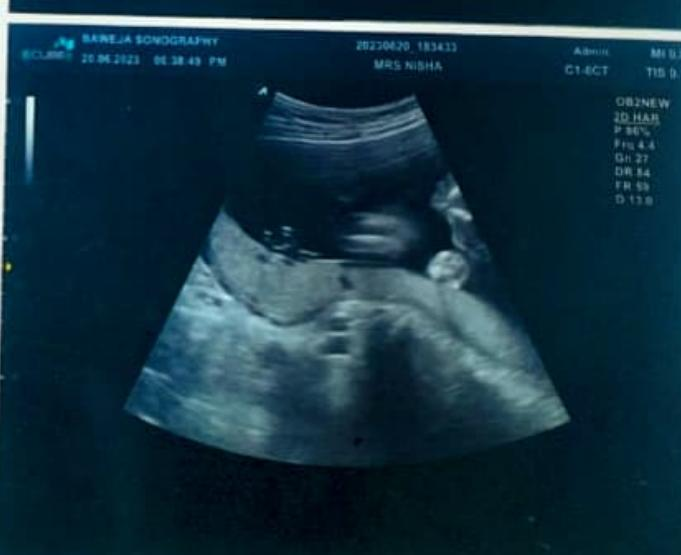

Cont.

Name	NISHA	Age/Sex: A/F
Ref By	DR P SINGH	Date: 20 /6 /23

UMBILICAL

Number of vessels three.

Inception normal.

FETAL FACE & NECK

Fetal orbits, palate and mandible are normal.

Interorbital distance is normal.

No evidence of any cleft palate is seen.

Imp:- NORMAL STUDY

Declaration

I Dr S Baweja declare while doing ultrasound of Mrs NISHA I have not disclosed the sex of her fetus to anybody in any manner


  DR S BAWEJA

MP2169

 Dr. SAURABH BAWEJA
 DMRC, DNB
 Radiologist & Sonologist
 Reg. No.: MP-2169