

Patient:-Mrs. Ayushi Shrivastava

UHID No:-APJ1.0012746286

Age:-23yrs/Female

Referring physician:-Dr.Sapna Bajaj Jain

Date of exam:- 20-June-2023

Done by:-Dr.Manupriya Madhavan

Indication for scan and relevant clinical information:-NT NB Scan

LMP:- 23-03-2023

Technical conditions: Good

Number of fetus:-Singleton

Anomaly:

MEASUREMENTS	mm	Centile(Reference range)
Crown-rump length	6.17cm	12w 4d
Nuchal translucency	1.2mm	-

Abnormal findings (please detail):-NAD

Gestational Age by LMP 12weeks 5 days

Gestational Age by USG 12 weeks 4 days

EDD by LMP 28-12-2023

EED by USG 29-12-2023

Others Findings:-

- Placenta Position:-**Anterior** away from OS.
- Cervical length- 4.10cm.
- Bilateral uterine arteries notching seen.

CONCLUSION:-

- Normal and complete examination.
- Plans:
- Anomaly scan at twenty weeks
- Combined test

APPEARANCE OF FETAL ANATOMY:
(N=Normal;Ab=Abnormal*, NV=Not visualized)

	N	A b *	NV
Head	N		
Shape	N		
Cranial ossification	N		
Midline falx	N		
Choroid plexus	N		
Face	N		
Nasal bone	2.69mm		
Orbits	N		
Profile	N		
Neck	N		
Thorax	N		
Pulm.area	N		
Diaphragm	N		
Heart	N		
Heart activity	158bpm		
Size	N		
Cardiac axis	N		
Four- chamber view	N		
Abdomen	N		
Stomach	N		
Bowel	N		
kidneys	N		
Urinary bladder	N		
Cord insertion/adnominal wall	N		
Cord vessels	3vc		
Spine	N		
Limbs	N		
Right arm(incl. hand)	N		
Right leg(incl. foot)	N		
Left arm(incl. hand)	N		
Left leg (incl.foot)	N		
Others:	N		
Ductus venosus	N		
Mean uterine artery PI	2.3		
Trisuspid regurgitation	Absent		

IMPRESSION:-Single Live Intrauterine Fetus of 12 weeks 4 days.

I, Manupriya Madhavan declare that while conducting ultrasonography on the patient, I have neither detected nor disclosed the gender of the fetus to anybody in any manner. Please also note that all congenital anomalies cannot be detected by ultrasound.

Dr. Manupriya Madhavan

MBBS, DNB PDCC

FETAL MEDICINE

Consulting Fetal medicine specialist



Scan here to know us better

ApolloSageHospitals

apollosagehospital

apollo-sage-hospital

Apollo Sage Hospital - Bhopal

Regd No. NH/7272/Sept. 2022

(A unit of S. R. Associates)

KH.No. 98/3-99-100, E-8 Arera Colony, Bhopal - 462026 (MP) India

+91 -755- 4308101 Emergency +91 -755- 3505050

info@apollosage.in www.apollosage.in

Note - Ultrasound is a modality of diagnosis but it has its own limitations -

- It can detect structural malformations in up to 60-70% of cases depending on the organ involved.
- Functional abnormalities in the fetus cannot be detected by USG.
- Conditions like trisomy 21 (Down syndrome) may have normal ultrasound findings in 60% cases. Additional tests like serum markers (**double test at 11-13+6 weeks/Quadruple test at 16-20 weeks**) will help in detecting more number of cases (**80% by Quadruple test/90% by double test**)
- Subtle abnormalities like polydactyly and cleft palate are not looked up in a routine scan, which are surgically correctable after birth.
- Some conditions present late in intrauterine life and require serial follow up scans to rule out their presence.
- All the anomalies do not manifest in intrauterine life and may present postnatally for the first time.

Reported by:-


Dr. Manupriya Madhavan
MBBS, DNB PDCC
Consultant, Fetal medicine
FMF UK ID-204410



Scan here to
know us better

Dr. SAPNA BAJAJ JAIN

Outpatient Summary and Prescription

MD

OBSTETRICS AND GYNAECOLOGY

Apollo Sage
HOSPITALS

Mrs. AYUSHI SRIVASTAVA

UHID : APJ1.0012746286

Female, DOB 24-JUN-1999(23Y 11M 27D) OP Number - Visit ID : OP458346-1 Visit Date : 20-Jun-2023

Address : ANSHAL BACCITER ENCLAVE, LUDHIANA Other Other 141002 Punjab India

Phone 91-8840347148

Email ayushi06srivastava@gmail.com

Allergy :- No Known Allergy

PRESENTATION

Primi with 3 MA for ANC

C/O Pain in lower Abdomen since 2 days

very light reddish white discharge once yesterday

KCO hypothyroidism on Rx

DIAGNOSIS :

1. Primi with 3 month pregnancy

EXAMINATION

PA - Ut JP

TESTS / PROCEDURES ADVISED :

- URINE ROUTINE (CUE) & microscopic.
- ULTRASOUND - OBSTETRIC SCREENING(USG-62-024) NT, NB
- Hb ELECTROPHORESIS

OTHER ADVICE

REST

Inj.Proluton Depot 500 mg Stat and weekly Tuesday

Tab.Isofit 10mg 1 bd Morning & Evening x 10 days.

Tab.Ranispa 1 OD x3 Days

Tab.Duvadilan 10 mg 1 TDS x 5 Days after meals

Syp.Bevon 2 TSF OD x 10 Days

PLAN

NT,NB scan

Double marker

FOLLOW UP

Follow-Up slot is selected on 27-Jun-2023

at 10:15

Dr. Sapna Jain

Sr. Consultant-Obst. & Gynaecology

MD (Ob. & G.)

Apollo Sage Hospital Bhopal

Reg. No. MP 13317

Dr. SAPNA BAJAJ JAIN

No Scar Hysterectomy

Laparoscopic Surgery

Natural Vaginal Delivery

Registration No :13317

Printed By: 725239

Printed Date & Time : 20-Jun-2023 13:25

Page 1 of 1

Apollo Sage Hospital - Bhopal

Regd No. NH/7272/Sept. 2022

(A Unit of S. R. Associates)

Plot No. 98/3-99-100, E-8 Arera Colony, Bhopal - 462026 (MP) India

+91 - 755- 4308101

info@apollosage.in

www.apollosage.in

Emergency +91 755- 3505050

www.apollosage.in



Scan here to
know us better

ApolloSageHosp

apollosagehosp

apollo-sage-hos

Apollo Sage Hospital - Bhopal

Regd No. NH/7272/Sept. 2022

(A Unit of S. R. Associates)

Plot No. 98/3-99-100

congenital anomalies



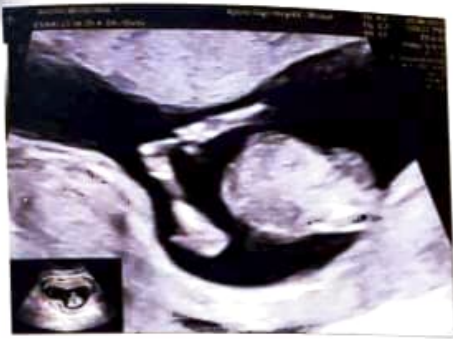

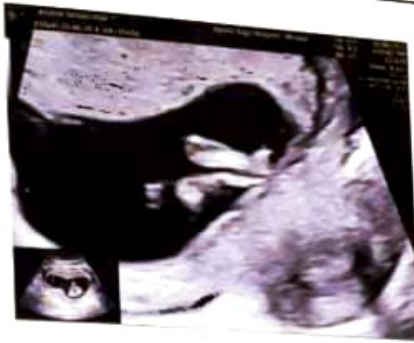

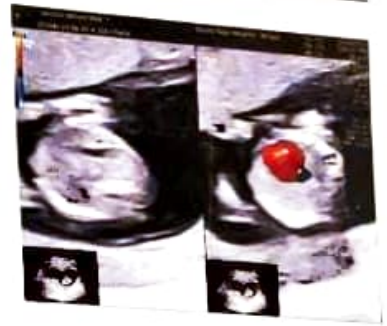

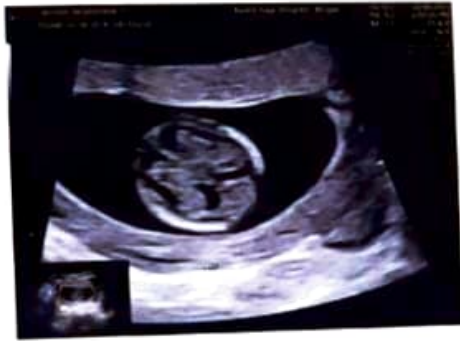

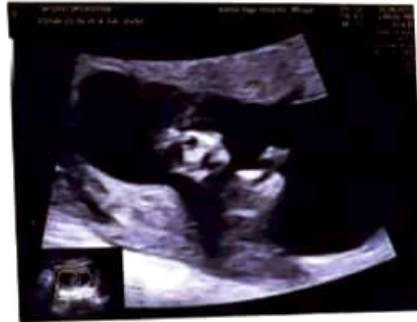

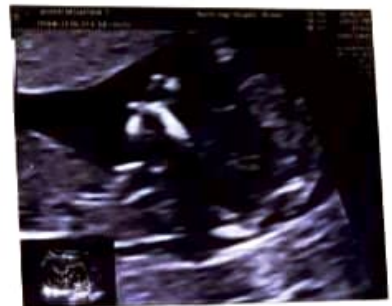

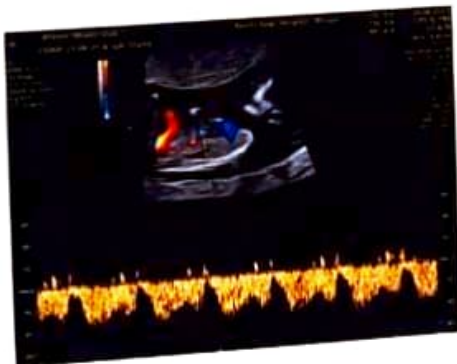

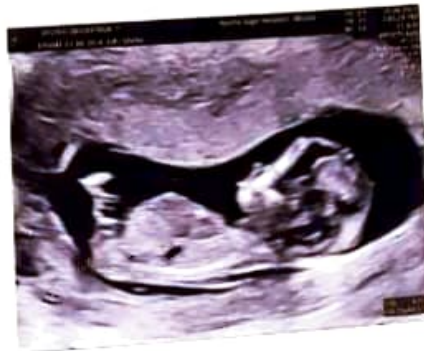

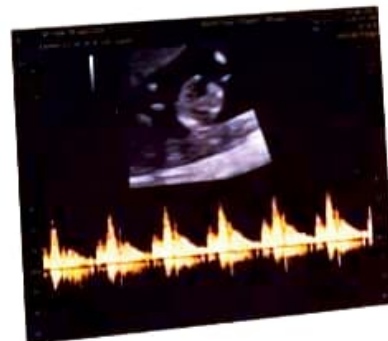

03-06-20-4

AYUSHI SRIVASTAVA

Exam Date: 20.06.21

