HINGNA SONOGRAPHY CENTRE



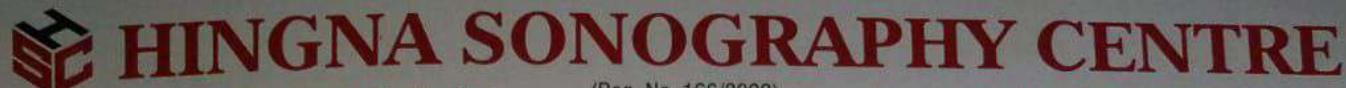

Dr. Rajeshwar Gudadhe
M.B.B.S., D.M.R.E.
Worked at : CHIKITSA
Diagnostic Centre, Mumbai
IGGMC, Nagpur
OCHRI, Nagpur

(Reg. No. 166/2022)



Dr. Rina Gudadhe
M.B.B.S., D.M.R.E.
Worked at : IGGMC, Nagpur
Getwell Hospital, Nagpur
Lata Mangeshkar Hospital, Nagpur
Mure Memorial Hospital, Nagpur

NAME : MRS. POOJA PATEL

AGE : 32 Yr/F

REF BY : DR. P.PRASAD

DATED : June 20, 2023

ANOMALY SCAN

LMP- 14.01.2023

MA- 22 wks 3 days

EDD - 21.10.2023

Real time USG of II trimester of pregnancy reveals a single live intrauterine pregnancy in changing presentation.

Normal foetal movements and cardiac activity noted. FHR-149 bpm.

The placenta is **anterior** and of grade I maturity. It is away from the internal os. Three vessel cord seen.

Amniotic fluid is normal.

Cervical length is adequate. Internal OS is closed. Cx- 3.3 cm

Fetal maturity, as derived from fetal parameters is as follows.

BPD - 44 mm - 19 wks , 2 days

AUA -21 wks . 2 days

HC - 182 mm - 20 wks , 4 days

USG EDD - 29.10.2023

AC - 157 mm - 20 wks , 6 days

FL - 37 mm - 21 wks , 6 days

EWF - 397 gms

ANOMALY SCAN

➤ **Cranium** – Bones of the skull appears normal .

Brain parenchyma appears normal , No e/o SOL.

Choroid plexus appears normal. No e/o cyst or hydrocephalus.

Posterior fossa shows normal features, cerebellum is w shaped with normal vermis.

Cerebellar transverse diameter 21 mm.

Cisterna magna 6.1 mm- normal upto 8 mm (8-10 borderline and > 10 mm abnormal).

Right lateral ventricle- 6.1 mm

Left lateral ventricle- 5.6 mm (abnormal > 10 mm)

INFINIX HOT 8 | 13MP

AI TRIPLE CAMERA

3D 4D Ultrasound

Doppler Studies • Digital X-Ray & Procedures

915, 2nd Floor, Above Reliance Smart, Jalaram-Mangalam Complex,

Time : 10.00 am to 6.00 pm

9822666666, 9702100000

HINGNA SONOGRAPHY CENTRE

Dr. Rajeshwar Gudadhe
M.B.B.S., D.M.R.E.
Worked at : CHIKITSA
Diagnostic Centre, Mumbai
IGGMC, Nagpur
OCHRI, Nagpur

(Reg. No. 166/2022)



Dr. Rina Gudadhe
M.B.B.S., D.M.R.E.
Worked at : IGGMC, Nagpur
Getwell Hospital, Nagpur
Lata Mangeshkar Hospital, Nagpur
Mure Memorial Hospital, Nagpur

- Neck – nuchal fold thickness is 4.5 mm – within normal limit . more than 6 mm is abnormal.
- Face – profile view reveals normal nasal bone. nasal bone length -7.4 mm
- Orbita – Both orbits, OD, IOD, appears normal. Both lenses seen.
- Lips – appears normal.
- Nostrils – Both nostrils seen and normal.
- Thorax – Ribs- appears normal with normal chest wall.
Lungs – both lungs seen with normal echogenicity.
Diaphragm appears normal .
Heart appears normal in situ, position, shape, size, axis, 4 chamber view seen with normal outflow tracts and normal both arches.
- Spine – cervical ,dorsal, lumbar and sacro-coccygeal vertebrae appears normal.
- Abdomen – single bubble of stomach seen .
Liver shows normal echopattern.
Bowel shows normal echogenicity.
Both kidneys are normal in shape and position. Both renal pelvis normal
Bladder is well distended and normal.
- Skeleton – long bones of upper and lower limbs and mandible appears normal.

ARTERY	PI
Right uterine	0.5
Left uterine	0.8

IMPRESSION : Single live intrauterine pregnancy of AUA 21 wks 2 day.

I, Dr. Rina gudadhe, declare that while conducting Ultrasonography, I have neither detected nor disclosed the sex of her foetus to anybody in any manner.

DR. RINA GUDADHE
MBBS, DMRE

INFINIX HOT 8 | 13MP
AI TRIPLE CAMERA