

दडा हास्पिटल

डॉ. आर. एच. दर्डा

MBBS, EX. TALUKA HEALTH OFFICER

फिजीशियन अँड सर्जन

Regd. No. 68007

समय : सुबह ११ से ३, शाम ७ से १०



रविवार समय : सुबह ११ से २

हॉस्पिटल : इतवारा स्टेशन रोड, बिनाकी, नागपूर - ४४००१७

डॉ. अनिता आर. दर्डा

MBBS, DGO (ICMCH)

प्रसूती व स्त्री रोग तज्ञ

Regd. No. 74888

समय : सुबह १२ से ३, शाम ७ से ९

8999797908

Rutale Porke

age - 36 / female.

Adv
triple marker test



L.M.P - 22 may 2023

Height - 5.3

Weight - 47.3

D.O.B - 21/7/1986

Phone num - 7972291548.

Dr. Anita R. Darda
M.B.B.S., DGO
Gynaecologist
Regd. No. 74888

उपलब्ध सुविधाएँ

शासनमान्य गर्भपात केंद्र

कुटुंबकल्याण शल्यक्रिया केंद्र

बंधत्व निवारण केंद्र

प्रसूती सुविधा

सुसज्जित ऑपरेशन कक्ष

फिटल मॉनीटर

ई.सी.जी.

नेब्युलायझर

रक्तचाप, शुगर तपासणी

लेप्रोस्कोपीक शल्यक्रिया

हड्डी के ऑपरेशन कि सुविधा

ए.सी. रुम, स्पेशल रुम व जनरल रुम

हर्निया, हायड्रोसेल, अपेन्डीक्स, पाईल्स,

भगंदर व सभी प्रकार के ऑपरेशन कि सुविधा

चमडी के रोग का चर्म रोग तज्ञ द्वारा ईलाज

सोनोग्राफी केन्द्र

SONOLINE (M) 9881725969

BHAWATKAR DIAGNOSTIC CENTRE

Dr. Mrs. Manisha Bhawatkar

M.B.B.S., D.M.R.E (FMF 203671)

(Mumbai)

Reg.No 1025/03/2003 Consultant in **FETAL MEDICINE**
& **RADIOLOGIST Certified fellow SCHOLAR MD, INDIA.**

101, Karamsheel Heights, Infront of Maharashtra Emporium, Dr Ambedkar Marg, Indora Square, Nagpur (Ph.2644889)

Dr. Ashish Bhawatkar

M.B.B.S. D.M.R.D. (FMF 203670)

(Govt. medical college, Nagpur)

Reg. No. 083558 Consultant in **FETAL MEDICINE**
RADIOLOGIST Certified fellow SCHOLAR MD, INDIA.

101, Karamsheel Heights, Infront of Maharashtra Emporium, Dr Ambedkar Marg, Indora Square, Nagpur (Ph.2644889)

Patient name Mrs. RUPALI BORKAR

Patient ID 22-06-2023-0022

Referred by Dr. ANITA DARDA MBBS DGO

LMP date 22/03/2023, LMP EDD: 27/12/2023[13W 1D]

Age/Sex 36 Years / Female

Visit no 1

Visit date 22/06/2023

OB - First Trimester Scan Report

Indication(s)

NT SCAN

Real time B-mode ultrasonography of gravid uterus done.

Route: Transabdominal

Single intrauterine gestation

Maternal

Cervix measured 3.95 cm in length.

INTERNAL OS CLOSED

Right Uterine 2 ———●——— (75%)

Left Uterine 2.4 ———●——— (99%)

Mean PI 2.2 ———●——— (86%)

Fetus

Survey

Placenta : Posterior

Liquor : Adequate

Umbilical cord : Three vessel cord seen

Fetal activity : Fetal activity present

Cardiac activity : Cardiac activity present
Fetal heart rate - 148 bpm

Biometry (mm)

CRL 65.2, 12W 5D ———●——— (33%)

BPD 23.4, 13W 6D ———●——— (66%)

HC 87, 13W 6D ———●——— (58%)

AC 69.4, 13W 4D ———●——— (67%)

FL 10.3, 13W ———●——— (40%)

Fetal doppler

Ductus Venosus PI 1.2 ———●———

Mrs. RUPALI BORKAR / 22-06-2023-0022 / 22/06/2023 / Visit No 1

Aneuploidy Markers (mm)

Nasal Bone 2.9   (35%)

Present

NT 1.71   (62%)

Normal

Ductus Normal flow

Venous

Tricuspid No TR

Regurgitation

Fetal Anatomy

Intracranial structure appeared normal. Midline falx seen.

Both lateral ventricle appeared normal..

No identifiable lesion seen.

Neck appeared normal.

Foetal spine, appears normal

No evidence of cleft /palate seen

No evidence of significant open neural tube defect seen.

Foetal face seen in coronal and profile views.

Both orbits nose and mouth appeared normal.

Both lungs seen. No evidence of pleuropericardial effusion seen.

No evidence of SOL in thorax.

Normal cardiac situs .Four chambers ,three vessels view normal. .Overall heart appeared normal . Cardiac situs normal.

Abdominal situs appeared normal.

Normal insertion of three vessel cord seen.

Stomach and bowel appeared normal.

Both foetal kidneys and urinary bladder appeared normal.

All four limbs overall appeared normal.

No evidence of club foot noted.

No obvious congenital anomaly noted as per this scan.

SONOLINE (M) 9881725969
BHAWATKAR DIAGNOSTIC CENTRE

Dr. Mrs. Manisha Bhawatkar
M.B.B.S., D.M.R.E (FMF 203671)
(Mumbai)
Reg. No 1025/03/2003 Consultant in FETAL MEDICINE
& **RADIOLOGIST Certified fellow SCHOLAR MD, INDIA.**
101, Karamsheel Heights, Infront of Maharashtra Emporium, Dr Ambedkar Marg, Indora Square, Nagpur (Ph.2644889)

Dr. Ashish Bhawatkar
M.B.B.S. D.M.R.D. (FMF 203670)
(Govt. medical college, Nagpur)
Reg. No. 083558 Consultant in FETAL MEDICINE
RADIOLOGIST Certified fellow SCHOLAR MD, INDIA.
101, Karamsheel Heights, Infront of Maharashtra Emporium, Dr Ambedkar Marg, Indora Square, Nagpur (Ph.2644889)

Risk for preeclampsia

Report date 22-06-2023
Examination date 22-06-2023
Gestational age 12⁺⁶ weeks

Maternal characteristics

Age in years 36.9
Height in cm 157
Weight in kg 47
Racial origin South Asian
Smoking during pregnancy No
Family history of preeclampsia No
Method of conception Spontaneous
Singleton or twins Singleton

Medical history

Chronic hypertension No
Diabetes type I No
Diabetes type II No
Systemic lupus erytheromatosus No
Anti-phospholipid syndrome No

Obstetric history

Parity Nulliparous

Biophysical measurements

Mean arterial pressure 96 mmHg (1.19 MoM)
Uterine artery PI 2.2 (1.312 MoM)
Measurement date 22-06-2023

Preeclampsia risk from history only

< 37 weeks: 1 in 123

Preeclampsia risk from history plus MAP, UTPI

< 37 weeks: 1 in 28

SONOLINE BHAWATKAR DIAGNOSTIC CENTRE

Patient name Mrs. RUPALI BORKAR
Patient ID 22-06-2023-0022
Referred by Dr. ANITA DARDA MBBS DGO

Age/Sex 36 Years / Female
Visit no 1
Visit date 22/06/2023

Visit(s) used : 22/06/2023



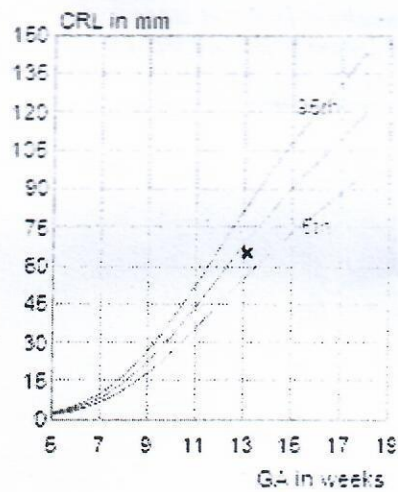

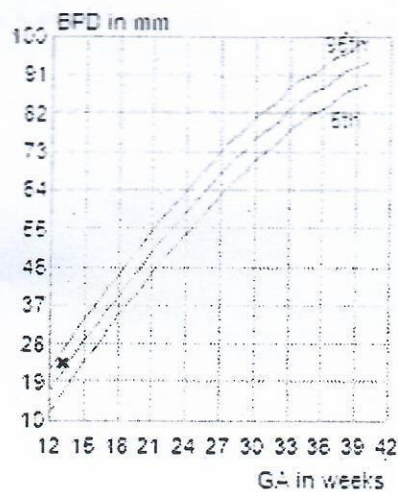

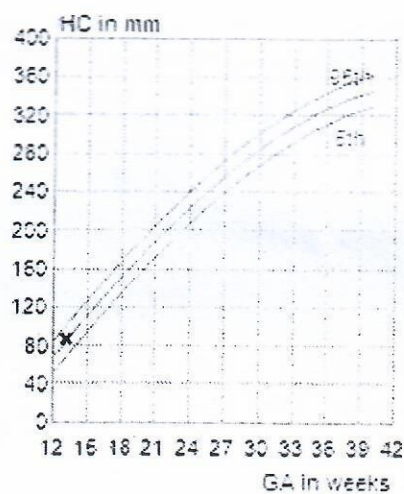

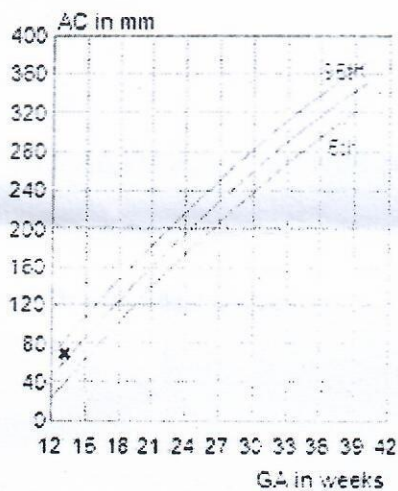

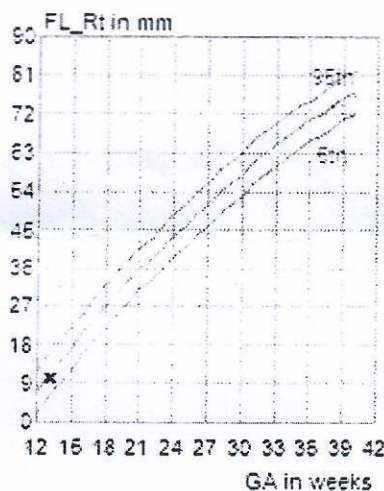

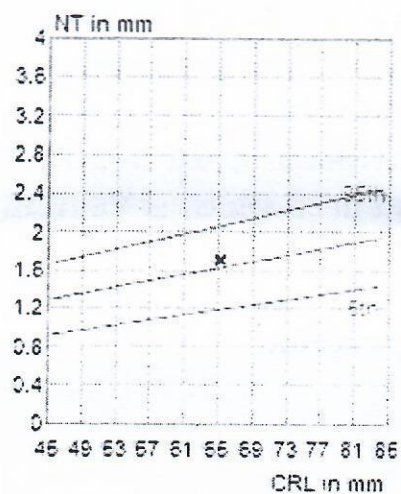

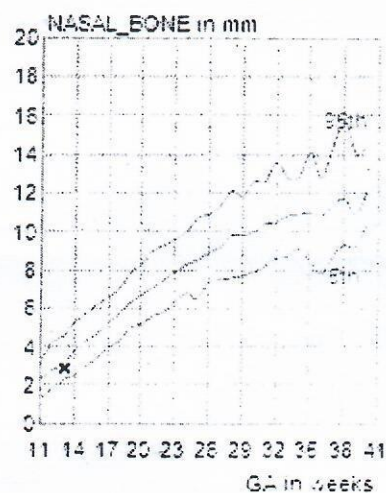

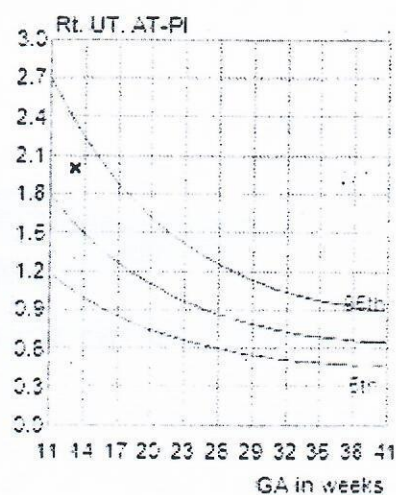

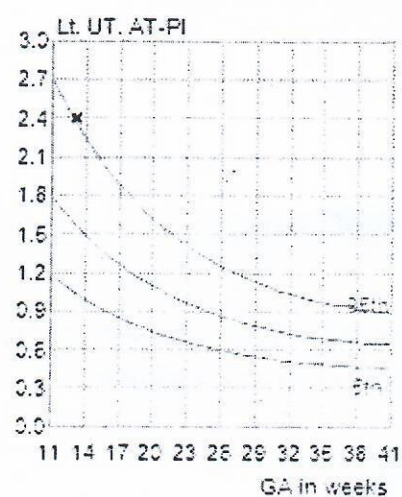

SONOLINE (M) 9881725969
BHAWATKAR DIAGNOSTIC CENTRE

Dr. Mrs. Manisha Bhawatkar
M.B.B.S., D.M.R.E (FMF 203671)
(Mumbai)
Reg.No 1025/03/2003 Consultant in FETAL MEDICINE
& RADIOLOGIST Certified fellow SCHOLAR MD, INDIA.
101, Karamsheel Heights, Infront of Maharashtra Emporium, Dr Ambedkar Marg, Indora Square, Nagpur (Ph.2644889)

Dr. Ashish Bhawatkar
M.B.B.S. D.M.R.D. (FMF 203670)
(Govt. medical college, Nagpur)
Reg. No. 083558 Consultant in FETAL MEDICINE
RADIOLOGIST Certified fellow SCHOLAR MD, INDIA.
101, Karamsheel Heights, Infront of Maharashtra Emporium, Dr Ambedkar Marg, Indora Square, Nagpur (Ph.2644889)

Mrs. RUPALI BORKAR / 22-06-2023-0022 / 22/06/2023 / Visit No 1

Impression

INTRAUTERINE GESTATION CORRESPONDING TO A GESTATIONAL AGE OF 13 WEEKS 1 DAY
GESTATIONAL AGE ASSIGNED AS PER LMP

EDD 07-11-2023 is assigned as per LMP

Preeclampsia risk from history only

< 37weeks : 1 in 123

Preeclampsia risk calculated from MATERNAL CHARACTERISTIC plus MAP & MEAN UT.ART. PI
AS the risk is 1 in 28 which is VERY HIGH RISK

Hence suggested tablet ASPRIN 150mg daily-at night till 36weeks

Highly recommended to incorporate this new PE risk with serum PAPP A to derive the final risk
for Preeclampsia/FGF

First trimester screening for Downs

Maternal age risk 1 in 271

Fetus	Risk estimate - NT	Risk estimate - NT + NB	Markers name
A	1 in 1129	1 in 3764	Nasal Bone Present

Disclaimer

I DR. MANISHA BHAWATKAR NEITHER DETECT NOR DISCLOSED THE SEX OF THE FOETUS TO THE PATIENT OR RELATIVE IN ANY MANNER.

Dr.MANISHA BHAWATKAR
DMRE, FMF (U.K) CERTIFIED FELLOW SCHOLAR MD..(203671)
CONSULTANT FETAL MEDICINE EXPERT & RADIOLOGIST.