

डॉ. आरती सौंधिया

MBBS, CCWH

स्त्री रोग एवं प्रसूति चिकित्सक

WOMAN ASST. SURGEON

॥ सर्व भन्तु सुखिनः सर्व सन्तु निरामयाः ॥



निवास - एफ-4, शासकीय जिला

चिकित्सालय, कटनी

मो. 9993215212

9424322221

नाम: Smt. Rashmi Jaiswal उम्र 27 दिनांक 29/06/2023

Done
Priming
amp → 30/03/2023

R,

Amnion 3 Months
M → LP

Amnion Priming 0.5

→ Lab Priming 0.5

→ Lab Priming 0.5

→ Lab Priming 0.5

→ Lab Priming 0.5

→ Lab Priming 0.5

→ Lab Priming 0.5

→ Lab Priming 0.5

→ Lab Priming 0.5

→ Lab Priming 0.5

→ Lab Priming 0.5

Weight 55kg

BP 110/70

Pulse

SPO2

Temp

Advice

Alcohol

Not Scalp 12

Full Body

Profile

Double Marker

नोट : यह पर्चा वैद्यनिक कार्यवाही हेतु मान्य नहीं है।

दवाईयां डॉ. से जांच के बाद उपयोग करें एवं अगली बार जांच के समय पर्ची अवश्य लावें।

गोपाल मेडिकल स्टोर्स

सभी प्रकार की दवाईयां उचित मूल्य पर मिलने का एकमात्र स्थान
शासकीय चिकित्सालय गेट के बाजू में, कटनी (म.प्र.) मो. 9300695996, 8349207345

JYOTSNA SONOGRAPHY & X'RAY CLINIC

4,6, - Venkat Library Complex, KATNI (M.P.), Mob.9179240114

Dr. Anil V. Watve
M.B.B.S., M.D. (Radiology)
Radiologist & Sonologist
Regd. No. 8153



Dr. (Mrs.) Jyotsna Watve
M.B.B.S., M.D. (Radiology)
Radiologist & Sonologist
Regd. No. 8909

Patient Name	SMT. RASHMI JAISWAL	Date: 30.06.2023
Ref. by	DR. MRS A SONDHIYA. MBBS	

OBSTETRIC SONOGRAPHY (NT, NB SCAN.)

LMP: 30.03.2023 - 13.1WKS.

BPD	24.5 mm	14.1 wks
FL	11.6 mm	13.3 wks
CRL	66.5 mm	13.0 wks
NT	1.5 mm	

- Nasal bone seen, approximate length is 3.5 mm.
- Single live intrauterine fetus is seen in **UNSTABLE** presentation at the time of examination.
- Fetal cardiac activity is noted.
- Fetal muscular movements noted.
- Amniotic fluid is normal for the period of gestation.
- Fetal stomach and visualized spine appears normal.
- Placenta is **ANTERIOR** and situated in **UPPER** segment.
- Placenta shows **Gr 0** maturity.

It is not possible to visualize entire fetus/ all fetal parts on routine scan, hence possibility of missing out congenital anomaly/ies will always remain there. This scan does not include evaluation of cardiac status and anomaly also. Possibility of missing out multiple pregnancies at any stage of gestational period remains there.

OPINION - SINGLE LIVE INTRAUTERINE FETUS OF AVERAGE MATURITY OF 13 WEEKS 4 DAYS $\pm$ 1.5 WKS. NORMAL FLOW NOTED IN DUCTUS VENOSUS. KINDLY CORRELATE WITH BLOOD MARKER REPORTS. ADV - RESCAN AROUND 20 WKS & SOS.

Mrs. I have Neither Detected nor disclosed the sex of her foetus to any body in any manner.

JYOTSNA SONOGRAPHY & X'RAY CLINIC, KATNI.

30 Jun 2023

Name : SMT RASHMI JAISWAL

Ref. by : DR MRS A SONDHIYA, MBBS

Done by : DR. ANIL V WATVE MBBS MD Radiology





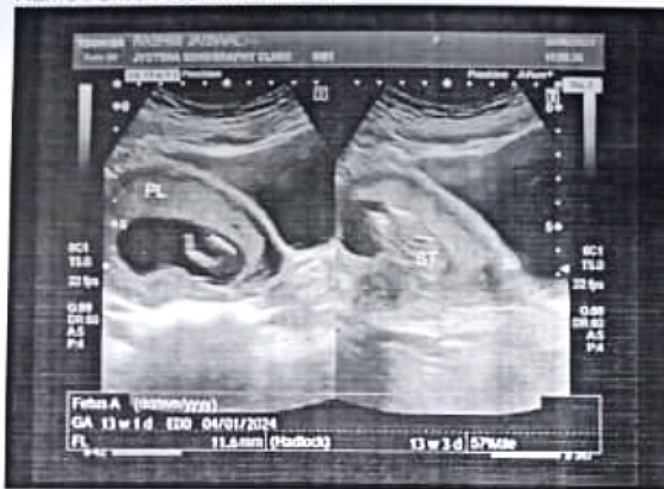

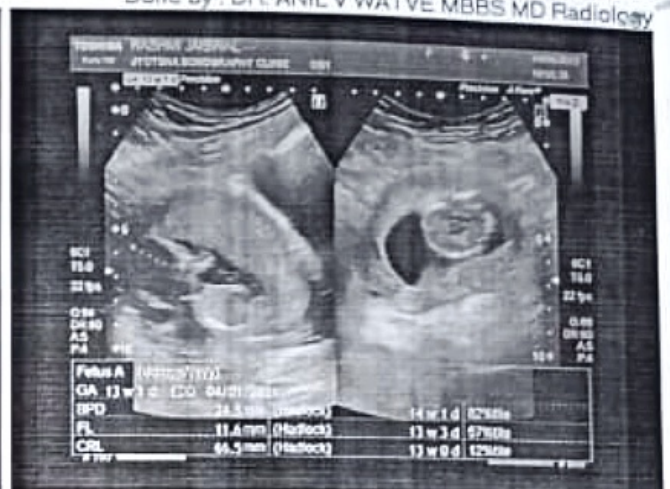

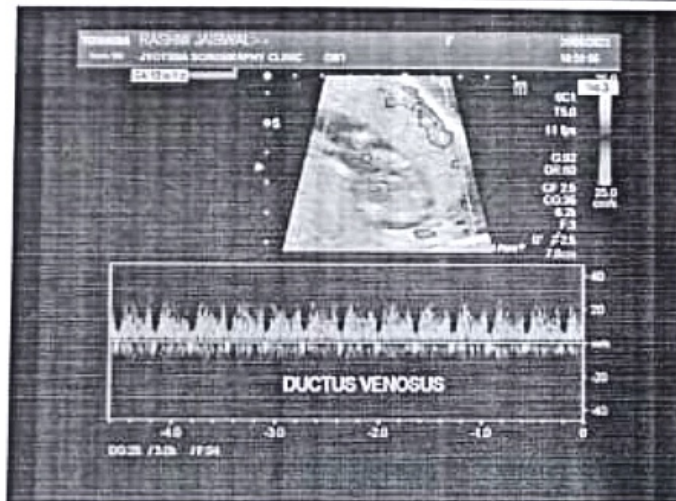

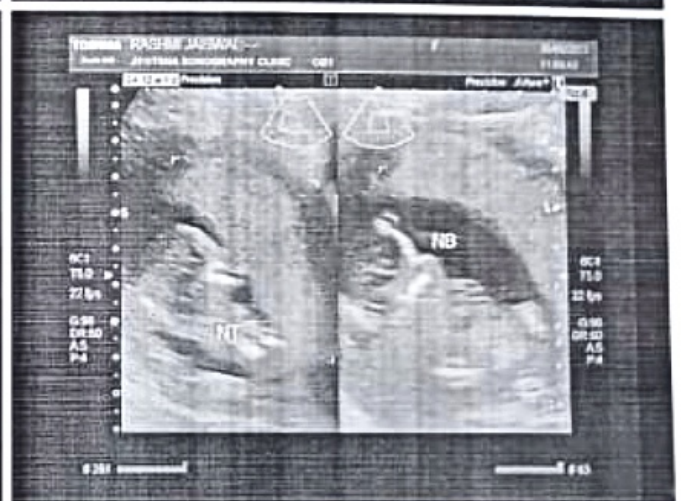

भारत सरकार
Government of India



रश्मि जायसवाल
Rashmi Jayswal
जन्म तिथि/DOB: 29/10/1995
महिला/ FEMALE

5200 5213 8977

VID : 9163 8959 8332 4766

मेरा आधार, मेरी पहचान



भारतीय विशिष्ट पहचान प्राधिकरण

Unique Identification Authority of India



पता:

23/1, बॉर्ड न 18, सॅमदा कालोनी, सॅमदा, जियावन,
सिंगरौली,
मध्य प्रदेश - 486881

Address:

23/1, ward no 18, samda kaloni, samda,
Jiyawan, Singrauli,
Madhya Pradesh - 486881



5200 5213 8977

VID : 9163 8959 8332 4766



1947



help@uidai.gov.in



www.uidai.gov.in