



TEST REQUISITION FORM (TRF)



Patient Details (PLEASE FILL IN CAPITAL LETTERS ONLY):

Name: MRS ANMOL

Age: 29 Yrs: Months Days

Sex: Male ☐ Female ☒ Date of Birth: ☐☐☐ ☐☐☐ ☐☐☐ ☐☐☐

Ph: 29 05 1994

Client Details:

SPP Code SPLCH020

Customer Name MSP Pathology

Customer Contact No

Ref Doctor Name B. DUBEY

Ref Doctor Contact No

Specimen Details:

Sample Collection date:	Specimen Temperature:	Sent	Frozen (<-20°C) ☐	Refrigerator (2-8°C) ☐	Ambient(18-22°C) ☐
Sample Collection Time: AM / PM		Received	Frozen (<-20°C) ☐	Refrigerator(2-8°C) ☐	Ambient (18-22°C) ☐

Test Name / Test Code	Sample Type	SPL Barcode No
Dual Marker.	Serum.	24137435

Clinical History: LMP Date - 24/04/2023

Weight - 70 kg. Height - 5' feet.

Note: Attach duly filled respective forms viz. Maternal Screening form(for Dual, Triple & Quad markers), HIV consent form, Karyotyping History form, IHC form, HLA Typing form along with TRF.

No. of Samples Received:
Received by:



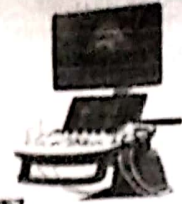

Sonologist

079/20003

sonichsp@gmail.com

सिम्स हॉस्पिटल रोड, रेडकपल दवाई दुकान के सामने, विलासपुर (छ.ग.) फोन : 07752 416717, 430757

nt name	Mrs. ANMOL	Age/Sex	29 Years / Female
nt ID	6985	Visit no	1
red by	Dr. B DUBEY MD,FCGP	Visit date	11/07/2023
date	Unknown	C-EDD	01/02/2024

OB - First Trimester Scan Report

time B-mode ultrasonography of gravid uterus done.

e: Transabdominal

e intrauterine gestation

rnal

x measured 3.60 cm in length.

ial os closed

t Uterine	1.2	●— — (5%)
Uterine	3.5	— — ●
n PI	2.35	— — ● (75%)

s

ey

enta : posterior low lying

or : Normal

ilical cord : Two arteries and one vein

l activity : Fetal activity present

liac activity : Cardiac activity present
Fetal heart rate - 187 bpm

metry(Hadlock)

- 40 mm(10W 3D)

uploidy Markers

il Bone : present

ial translucency : 1.4 mm normal.

ression

SLE LIVE INTRAUTERINE GESTATION CORRESPONDING TO A GESTATIONAL AGE OF 10 WEEKS 5 DAYS

RECTED EDD 01-02-2024

CENTA - POSTERIOR LOW LYING

OR - NORMAL

EASED MEAN UTERINE ARTERY PI .

PRASANNA SINGH here by declare that while conducting ultrasonography mrs. anmol i have neither detected
sclosed the sex of her fetus to any body in any manner.

: trimester screening for Downs

: rnal age risk 1 in 981

Risk estimate - NT	Risk estimate - NT + NB	Markers name
1 in 2180	1 in 7267	Nasal Bone Present

DIAGNOSIS IS BASED ON APPEARANCE OF GRAY SCALE SHADES AND IT IS ALSO AFFECTED BY TECHNICAL
ICE IT IS SUGGESTED TO CO RELATE ULTRASOUND OBSERVATIONS WITH CLINICAL AND OTHER INVESTIGATIVE
REACH THE FINAL DIAGNOSIS. NO LEGAL LIABILITY TO BE ACCEPTED. NOT FOR MEDICOLEGAL PURPOSE Dr. Prasanna Singh
MBBS, D.M.R.D.
Consultant Radiologist & Sonologist

PRE-NATAL SEX DETERMINATION IS NOT DONE HERE