

दडा हास्पिटल

डॉ. आर. एच. दर्डा

MBBS, EX. TALUKA HEALTH OFFICER

फिजीशियन अँड सर्जन

Regd. No. 68007

समय : सुबह ११ से ३, शाम ७ से १०



रविवार समय : सुबह ११ से २

डॉ. अनिता आर. दर्डा

MBBS, DGO (JOWOH)

प्रसूती व स्त्री रोग तज्ञ

Regd. No. 74888

समय : सुबह १२ से ३, शाम ७ से ९

हॉस्पिटल : इतवारा स्टेशन रोड, बिनाकी, नागपूर - ४४००१७

8999797908

Shweta Shukla
Age-31 | female

19/7/23



D.O.B - 3/11/1991

L.M.P - 17/April

Height - 5.3 cm

Weight - 55.3

Phone No - 9307461429

उपलब्ध सुविधाएँ

- | | | |
|----------------------------------|------------------------|------------------------------------|
| ■ आसन्नमान्य गर्भपात केंद्र | ■ सुसज्जित ऑपरेशन कक्ष | ■ रक्तचाप, शुगर तपासणी |
| ■ कुटुंबकल्याण शल्यक्रिया केंद्र | ■ फिटल मॉनीटर | ■ लेप्रोस्कोपीक शल्यक्रिया |
| ■ बंधत्व निवारण केंद्र | ■ ई.सी.जी. | ■ हड्डी के ऑपरेशन कि सुविधा |
| ■ प्रसूती सुविधा | ■ नेब्युलायझर | ■ ए.सी. रुम, स्पेशल रुम व जनरल रुम |

- हर्निया, हायड्रोसील, अपेन्डीक्स, पाईल्स,
- भगंदर व सभी प्रकार के ऑपरेशन कि सुविधा
- चमडी के रोग का चर्म रोग तज्ञ द्वारा ईलाज

सोनोग्राफी केन्द्र

Dr. Mrs. Manisha Bhawatkar

M.B.B.S., D.M.R.E (FMF 203671)

(Mumbai)

Reg. No 1025/03/2003 Consultant in FETAL MEDICINE
& RADIOLOGIST Certified fellow SCHOLAR MD, INDIA.

101, Karamsheel Heights, Infront of Maharashtra Emporium, Dr Ambedkar Marg, Indora Square, Nagpur (Ph.2644889)

Dr. Ashish Bhawatkar

MBBS D.M.R.D. (FMF 203670)

(Govt. medical college, Nagpur)

Reg. No. 083558 Consultant in FETAL MEDICINE
RADIOLOGIST Certified fellow SCHOLAR MD, INDIA.

Patient name Mrs. SHWETA SHUKLA
 Patient ID 15072023124544
 Referred by Dr. ANITA DARDA MBBS DGO
 LMP date 10/04/2023, LMP EDD: 15/01/2024[13W 5D]

Age/Sex 31 Years / Female

Visit no 1

Visit date 15/07/2023

OB - First Trimester Scan Report

Indication(s)

NT SCAN

Real time B-mode ultrasonography of gravid uterus done.

Route: Transabdominal

Single intrauterine gestation

Maternal

INTERNAL OS CLOSED

Right Uterine	1.07	●—| (11%)
Left Uterine	1.62	—|● (56%)
Mean PI	1.345	—|● (35%)

Fetus

Survey

Placenta : Posterior
 Liquor : Adequate
 Umbilical cord : Three vessel cord seen
 Fetal activity : Fetal activity present
 Cardiac activity : Cardiac activity present
 Fetal heart rate - 148 bpm

Biometry (mm)

CRL	76.9, 13W 5D	—|● (51%)
BPD	23.7, 13W 5D	—|● (49%)
HC	89.4, 14W	—|● (47%)
AC	74.2, 13W 6D	—|● (57%)
FL	11.8, 13W 3D	—|● (28%)

Mrs. SHWETA SHUKLA / 15072023124544 / 15/07/2023 / Visit No 1

Aneuploidy Markers (mm)

Nasal Bone 3   (27%)

Present

NT 1.87   (56%)

Seen

Ductus Venosus Normal flow

Tricuspid No TR
Regurgitation

Fetal Anatomy

Intracranial structure appeared normal. Midline falx seen.

Both lateral ventricle appeared normal.

No identifiable lesion seen.

Neck appeared normal.

Foetal spine, appears normal

No evidence of cleft /palate seen

No evidence of significant open neural tube defect seen.

Foetal face seen in coronal and profile views.

Both orbits nose and mouth appeared normal.

Both lungs seen. No evidence of pleuropericardial effusion seen.

No evidence of SOL in thorax.

Normal cardiac situs. Four chambers, three vessels view normal. Overall heart appeared normal. Cardiac situs normal.

Abdominal situs appeared normal.

Normal insertion of three vessel cord seen.

Stomach and bowel appeared normal.

Both foetal kidneys and urinary bladder appeared normal.

All four limbs overall appeared normal.

No evidence of club foot noted.

No obvious congenital anomaly noted as per this scan.

Risk for preeclampsia

Report date 15-07-2023
Examination date 15-07-2023
Gestational age 13⁺⁴ weeks

6BC2AD85H738

Maternal characteristics

Age in years 31.7
Height in cm 160
Weight in kg 54
Racial origin South Asian
Smoking during pregnancy No
Family history of preeclampsia No
Method of conception Spontaneous
Singleton or twins Singleton

Medical history

Chronic hypertension No
Diabetes type I No
Diabetes type II No
Systemic lupus erythematosus No
Anti-phospholipid syndrome No

Obstetric history

Parity Nulliparous

Biophysical measurements

Mean arterial pressure 85 mmHg (1.034 MoM)
Uterine artery PI 1.3 (0.864 MoM)
Measurement date 15-07-2023

Preeclampsia risk from history only

< 37 weeks: 1 in 137

Preeclampsia risk from history plus MAP, UTPI

< 37 weeks: 1 in 270

Patient name Mrs. SHWETA SHUKLA
Patient ID 15072023124544
Referred by Dr. ANITA DARDA MBBS DGO

Age/Sex 31 Years / Female
Visit no 1
Visit date 15/07/2023

Visit(s) used : 15/07/2023



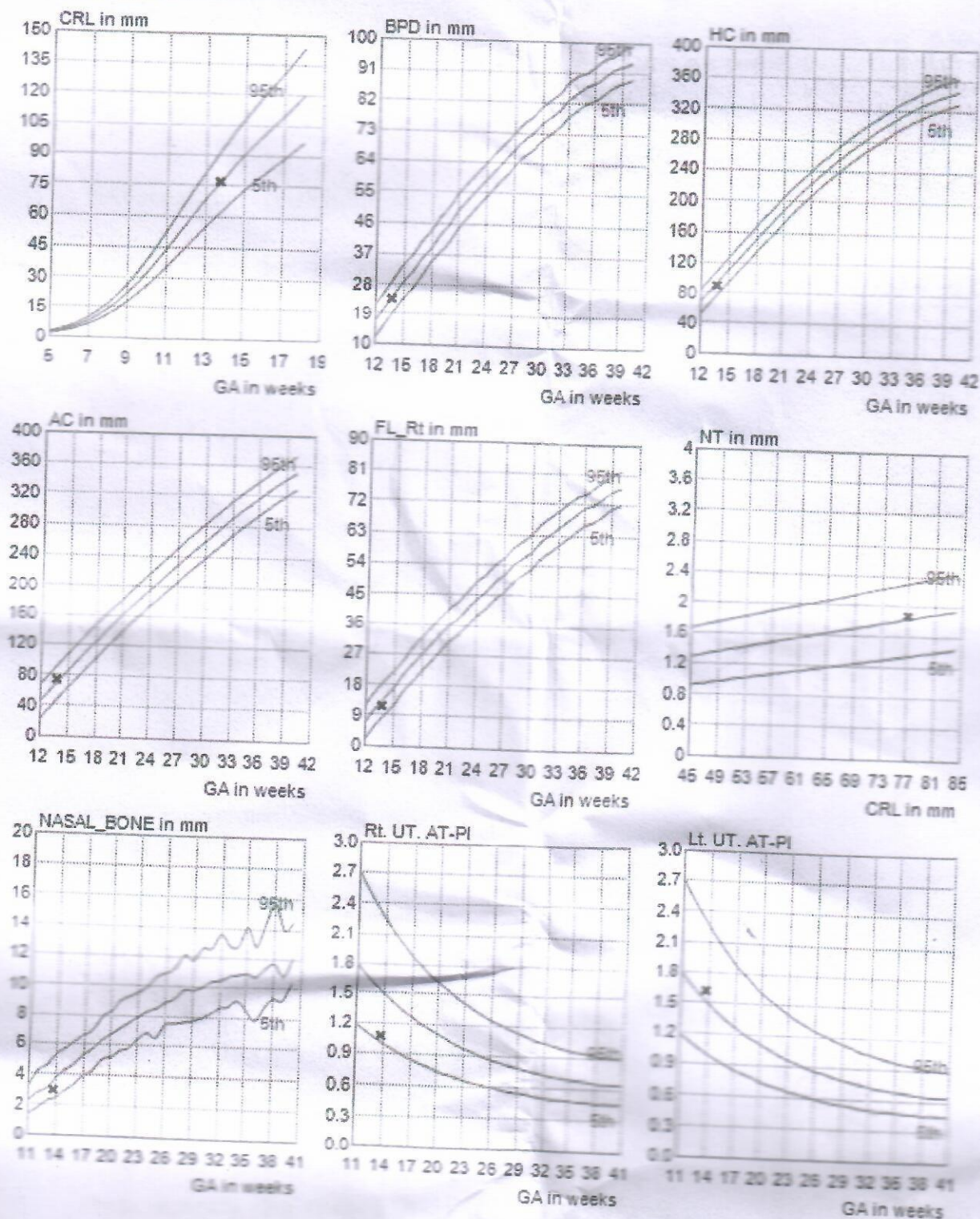

SONOLINE (M) 9881725969
BHAWATKAR DIAGNOSTIC CENTRE

Dr. Mrs. Manisha Bhawatkar
M.B.B.S., D.M.R.E (FMF 203671)
(Mumbai)
Reg.No 1025/03/2003 Consultant in FETAL MEDICINE
& RADIOLOGIST Certified fellow SCHOLAR MD, INDIA
101, Karamsheel Heights, Infront of Maharashtra Emporium, Dr Ambedkar Marg, Indora Square, Nagpur (Ph.2644889)

Dr. Ashish Bhawatkar
M.B.B.S. D.M.R.D. (FMF 203670)
(Govt. medical college, Nagpur)
Reg. No. 083558 Consultant in FETAL MEDICINE
RADIOLOGIST Certified fellow SCHOLAR MD, INDIA
101, Karamsheel Heights, Infront of Maharashtra Emporium, Dr Ambedkar Marg, Indora Square, Nagpur (Ph.2644889)

Mrs. SHWETA SHUKLA / 15072023124544 / 15/07/2023 / Visit No 1

Impression

INTRAUTERINE GESTATION CORRESPONDING TO A GESTATIONAL AGE OF 13 WEEKS 5 DAYS
GESTATIONAL AGE ASSIGNED AS PER LMP

EDD 15-01-2024 is assigned as per LMP

Preeclampsia risk from history only

< 37weeks : 1 in 137

Preeclampsia risk from history plus MAP, UTPI

< 37weeks : 1 in 270 (low risk) Cutoff is 1 in 150

Suggested to incorporate this new PE risk with serum PAPP A to derive the final risk for
Preeclampsia/FGR

First trimester screening for Downs

Maternal age risk 1 in 755

Fetus	Risk estimate - NT	Risk estimate - NT + NB	Markers name
A	1 in 3283	1 in 10942	Nasal Bone Present

Disclaimer

I DR. MANISHA BHAWATKAR NEITHER DETECT NOR DISCLOSED THE SEX OF THE FOETUS TO THE PATIENT OR RELATIVE IN ANY MANNER.

Dr. MANISHA BHAWATKAR
DMRE, FMF (U.K) CERTIFIED FELLOW SCHOLAR MD..(203671)
CONSULTANT FETAL MEDICINE EXPERT & RADIOLOGIST.