

दर्डा हॉस्पिटल

NMC Reg. No.-

डॉ. आर. एच. दर्डा

MBBS, EX. TALUKA HEALTH OFFICER

फिजीशियन अँड सर्जन

Regd. No. 68007

समय : सुबह ११ से ३, शाम ७ से १०



रविवार समय : सुबह ११ से २

डॉ. अनिता आर. दर्डा

MBBS, DGO (ICMCH)

प्रसूती व स्त्री रोग तज्ञ

Regd. No. 74888

समय : सुबह १२ से ३, शाम ७ से ९

हॉस्पिटल : इतवारा स्टेशन रोड, बिनाकी, नागपूर - ४४००१७

899979790

Dr. Priyanka Nikhare

2017/13

Adv

Double

marker tel

23809237

LMP : 22/4/23

Height : 155 cm

Weight : 61.8 kg

Mo. No. : 9518580155

Age : 25 Y/F

Dr. Anita R. Darda

M.B.B.S., DGO

Gynaecologist

Regd. No. 74888

उपलब्ध सुविधाएँ

■ शासनमान्य गर्भपात केंद्र

■ सुसज्जित ऑपरेशन कक्ष

■ रक्तचाप, शुगर तपासणी

■ हार्निया, हायड्रोसेल, अपेन्डिसाइटिस,

■ कुटुंबकल्याण शल्यक्रिया केंद्र

■ फिटल मॉनीटर

■ लेप्रोस्कोपीक शल्यक्रिया

■ भगंदर व सभी प्रकार के ऑपरेशन कि सु

■ वंध्यत्व निवारण केंद्र

■ ई.सी.जी.

■ हड्डी के ऑपरेशन कि सुविधा

■ चमडी के रोग का चर्म रोग तज्ञ द्वारा ईल

SONOLINE (M) 9881725969

BHAWATKAR DIAGNOSTIC CENTRE

Dr. Mrs. Manisha Bhawatkar

M.B.B.S., D.M.R.E (FMF 203671)

(Mumbai)

**Reg.No 1025/03/2003 Consultant in FETAL MEDICINE
& RADIOLOGIST Certified fellow SCHOLAR MD, INDIA.**

101, Karamsheel Heights, Infront of Maharashtra Emporium, Dr Ambedkar Marg, Indora Square, Nagpur (Ph.26448

Dr. Ashish Bhawatkar

M.B.B.S. D.M.R.D. (FMF 203671)

(Govt. medical college, Nagpur)

**Reg. No. 083558 Consultant in FETAL MEDICINE
RADIOLOGIST Certified fellow SCHOLAR MD, INDIA.**

Patient name Mrs. PRIYANKA NIKHADE
Patient ID 20-07-2023-0018
Referred by Dr. ANITA DARDA MBBS DGO
LMP date 22/04/2023, LMP EDD: 27/01/2024[12W 5D]

Age/Sex 25 Year

Visit no 1

Visit date 20/07/2023

OB - First Trimester Scan Report

Indication(s)

NT SCAN

Real time B-mode ultrasonography of gravid uterus done.

Route: Transabdominal

Single intrauterine gestation

Maternal

INTERNAL OS CLOSED

Right Uterine 0.72 ●—+— (2%)

Left Uterine 1.29 +—●—+— (24%)

Mean PI 1.005 ●—+— (4%)

Fetus

Survey

Placenta : Anterior

Liquor : Adequate

Umbilical cord : Three vessel cord seen

Fetal activity : Fetal activity present

Cardiac activity : Cardiac activity present
Fetal heart rate - 148 bpm

Biometry (mm)

CRL 68.6, 13W —+—●— (64%)

BPD 20.2, 13W 1D —+—●— (53%)

HC 77.4, 13W 2D —+—●— (48%)

AC 61, 12W 6D —+—●— (62%)

FL 8.7, 12W 4D —+—●— (40%)

Mrs. PRIYANKA NIKHADE / 20-07-2023-0018 / 20/07/2023 / Visit No 1

Fetal doppler

Ductus Venosus PI 0.79 —●— (38%)

Aneuploidy Markers (mm)

Nasal Bone 3.1 —●— (53%)

Present

NT 1.31 —●— (9%)

Normal

Ductus Normal flow

Venosus

Tricuspid No TR

Regurgitation

Fetal Anatomy

Intracranial structure appeared normal. Midline falx seen .

Both lateral ventricle appeared normal..

No identifiable lesion seen .

Neck appeared normal.

Foetal spine, appears normal

No evidence of cleft /palate seen

No evidence of significant open neural tube defect seen.

Foetal face seen in coronal and profile views.

Both orbits nose and mouth appeared normal.

Both lungs seen. No evidence of pleuropericardial effusion seen.

No evidence of SOL in thorax .

Normal cardiac situs .Four chambers ,three vessels view normal. .Overall heart appeared normal . C
situs normal.

Abdominal situs appeared normal.

Normal insertion of three vessel cord seen.

Stomach and bowel appeared normal .

Both foetal kidneys and urinary bladder appeared normal

SONOLINE (M) 9881725969

BHAWATKAR DIAGNOSTIC CENTRE

Dr. Mrs. Manisha Bhawatkar

M.B.B.S., D.M.R.E (FMF 203671)

(Mumbai)

Reg. No 1025/03/2003 Consultant in FETAL MEDICINE

& RADIOLOGIST Certified fellow SCHOLAR MD, INDIA.

101, Karamsheel Heights, Infront of Maharashtra Emporium, Dr Ambedkar Marg, Indora Square, Nagpur (Ph.2644889)

Dr. Ashish Bhawatkar

M.B.B.S. D.M.R.D. (FMF 203670)

(Govt. medical college, Nagpur)

Reg. No. 083558 Consultant in FETAL MEDICINE

RADIOLOGIST Certified fellow SCHOLAR MD, INDIA.

101, Karamsheel Heights, Infront of Maharashtra Emporium, Dr Ambedkar Marg, Indora Square, Nagpur (Ph.2644889)

Mrs. PRIYANKA NIKHADE / 20-07-2023-0018 / 20/07/2023 / Visit No 1

All four limbs overall appeared normal.

No evidence of club foot noted.

No obvious congenital anomaly noted as per this scan.

Impression

INTRAUTERINE GESTATION CORRESPONDING TO A GESTATIONAL AGE OF 12 WEEKS 5 D

GESTATIONAL AGE ASSIGNED AS PER LMP

EDD 27-01-2024 is assigned as per LMP

Preeclampsia risk from history only

< 37weeks : 1 in 93

Preeclampsia risk from history plus MAP, UTPI

< 37weeks : 1 in 400 (low risk) Cutoff is 1 in 150

Suggested to incorporate this new PE risk with serum PAPP A to derive the final risk for

Preeclampsia/FGR

First trimester screening for Downs

Maternal age risk 1 in 1319

Fetus Risk estimate - NT Risk estimate - NT + Markers name

A 1 in 7759 NB

1 in 25863

Nasal Bone Present

Disclaimer

I DR. MANISHA BHAWATKAR NEITHER DETECT NOR DISCLOSED THE SEX OF THE FOETUS TO
PATIENT OR RELATIVE IN ANY MANNER.

Dr. MANISHA BHAWATKAR

DMRE, FMF (U.K) CERTIFIED FELLOW SCHOLAR MD..(203671)

CONSULTANT FETAL MEDICINE EXPERT & RADIOLOGIST.

SONOLINE BHAWATKAR DIAGNOSTIC CENTRE

Patient name Mrs. PRIYANKA NIKHADE
Patient ID 20-07-2023-0018
Referred by Dr. ANITA DARDA MBBS DGO

Age/Sex 25 Years / Female
Visit no 1
Visit date 20/07/2023

Visit(s) used : 20/07/2023



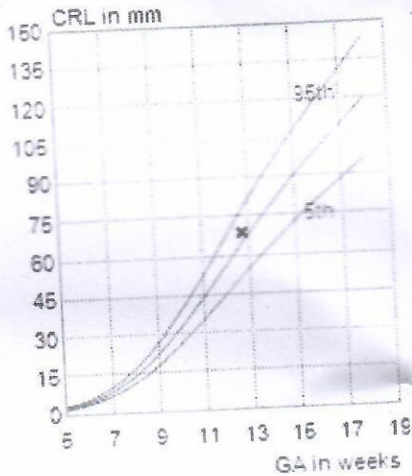

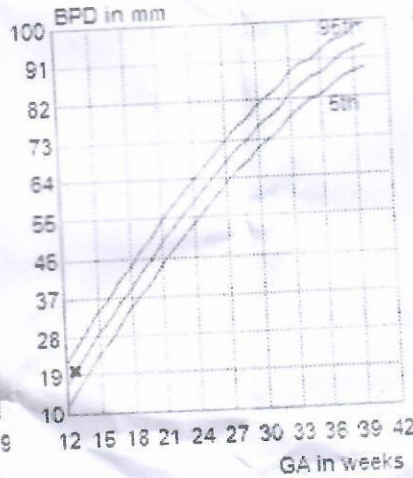

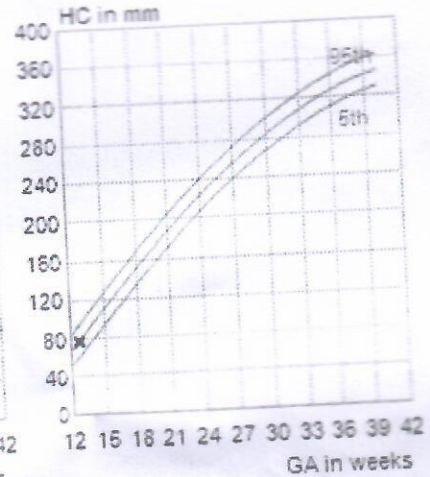

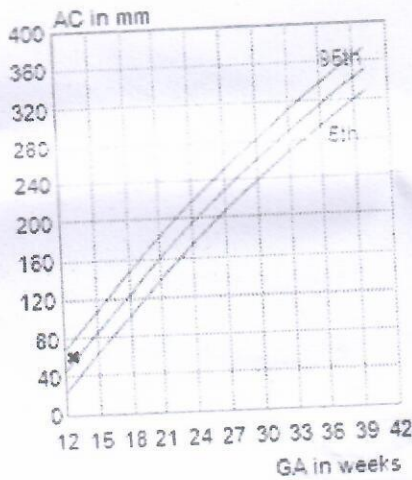

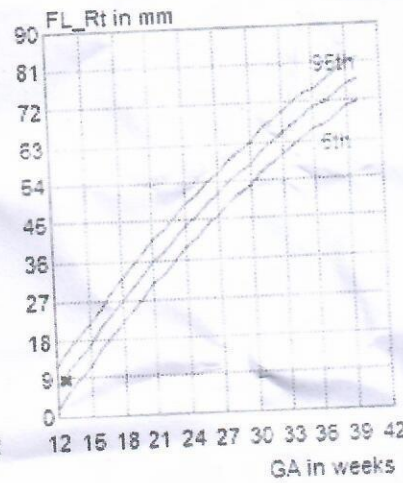

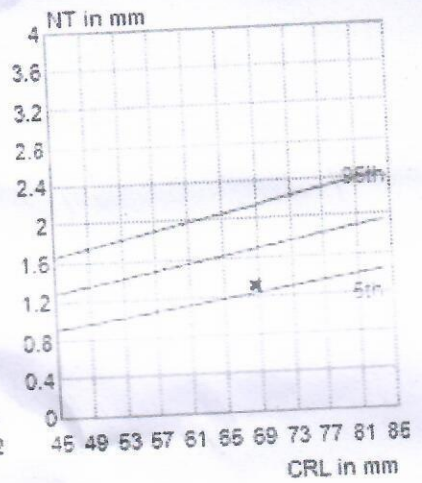

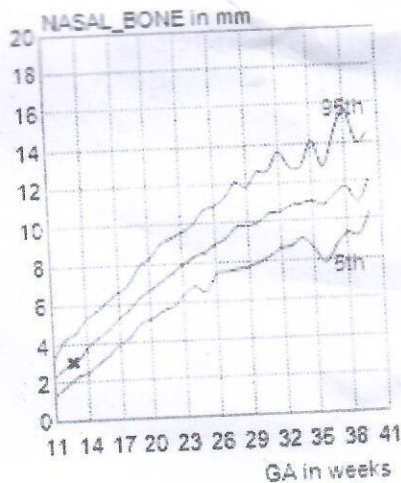

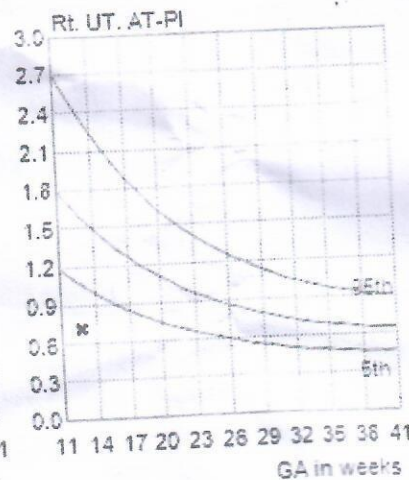

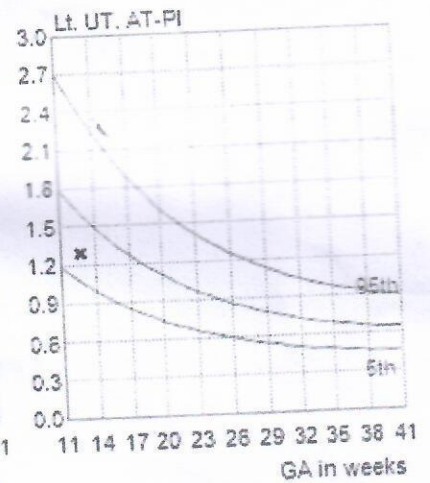

Risk for preeclampsia

Report date 20-07-2023

Examination date 20-07-2023

Gestational age 13⁺⁰ weeks

Maternal characteristics

Age in years 25.7

Height in cm 155

Weight in kg 60

Racial origin South Asian

Smoking during pregnancy No

Family history of preeclampsia No

Method of conception Spontaneous

Singleton or twins Singleton

Medical history

Chronic hypertension No

Diabetes type I No

Diabetes type II No

Systemic lupus erythematosus No

Anti-phospholipid syndrome No

Obstetric history

Parity Nulliparous

Biophysical measurements

Mean arterial pressure 87 mmHg (1.032 MoM)

Uterine artery PI 1.0 (0.621 MoM)

Measurement date 20-07-2023

Preeclampsia risk from history only

< 37 weeks: 1 in 93

Preeclampsia risk from history plus MAP, UTPI

< 37 weeks: 1 in 400