

ASHA VI CLINIC



Dr. Prerna Thapa

MBBS, CGO, DMCH
OBS/Gynae

Medical Officer
Indian Red Cross Society
Bhopal

Clinic :

Shop No. 5, Fortune Estate
Kolar Road, Bhopal (M.P.)

Mob.: 9425012122

Timing : 7 pm - 9:30 pm
(Sunday Closed)

Rx

Mrs Meely
IIⁿ qwai
2010

Date 20/2/23

Lip
26/4

An
2nd 24 L

PI Aet wP
NAD

Lab Alisf + 1 420 L

62ky

B 12/11/2022

Lab Calehi - m 420

Ael
us Cr

Lab Isafit 420

M 1/1/23
scant

Amifot powder
200 mg

Sechs
toctar
all very

Calachy (lalia)
ealrap

- Double
Marker.





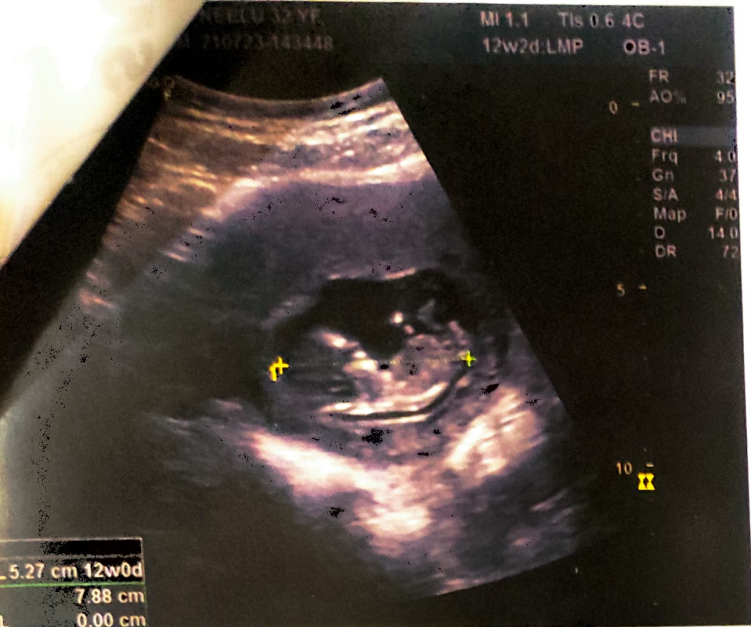

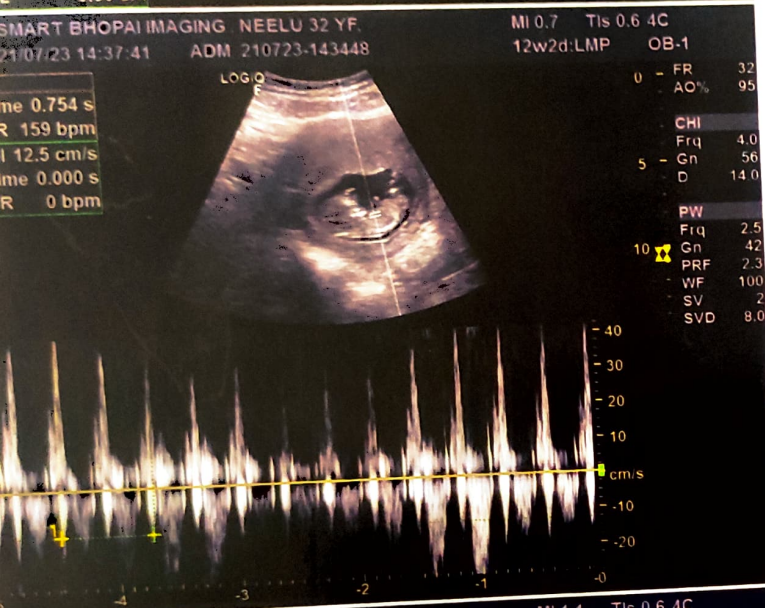

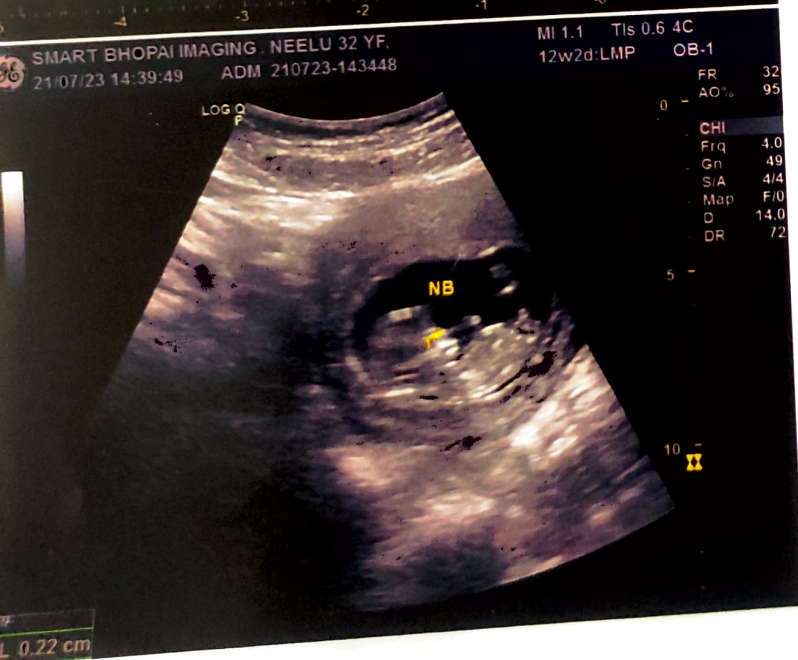

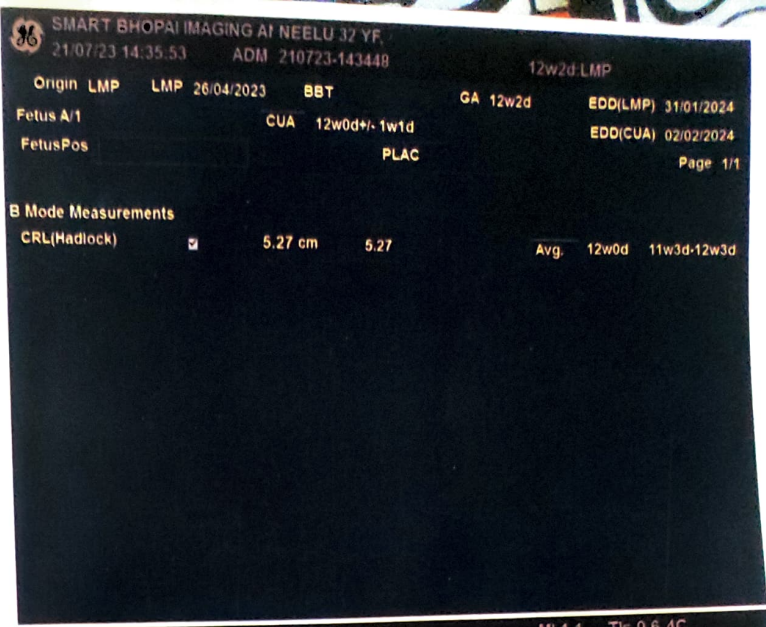

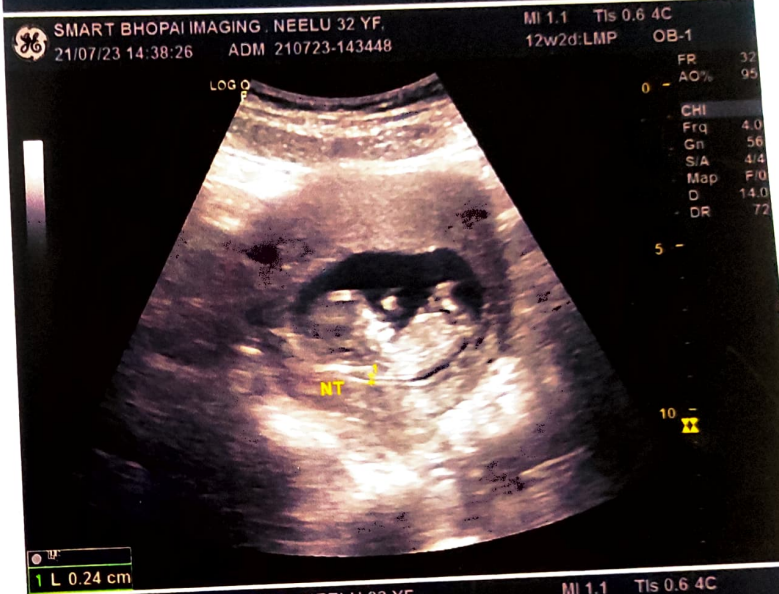

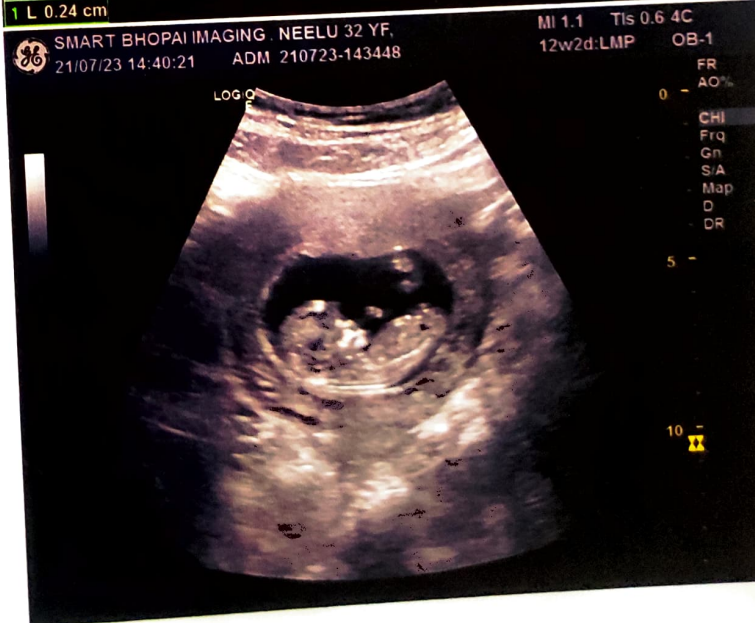

SMART BHOPAL IMAGING AND DIAGNOSTIC CENTRE

Dr. (Prof.) Santosh Raikwar
MD Radiodiagnosis
Ex. HOD, Chirayu Medical College Bhopal
Medical Director RKDF Medical College Bhopal

Reg. No.: MP-1261

Shop No. 2, Sarswati Nagar, Jawahar Chowk, Bhopal (M.P.) Mob.: 9826614217

Report

Patient name	Mrs. NEELU RAJPUT	Age/sex	32 Y / F
Referred by	Dr. PRERNA THAPA	Date	21/07/2023

USG EARLY PREGNANCY

Clinical details / Provisional diagnosis :

Single, well-defined intrauterine gestational sac seen.

Fetal pole present.

Cardiac activity seen. FHR 159 BPM

Mean CRL diameter 5.2 cm ~ 12 wks 00 days +/- 5 days.

Choriodecidual reaction is good.

Yolk sac is seen.

NT... 0.24 cm NB...0.22 cm

Cervix is normal in dimensions. Internal os closed

This is a routine scan for estimation for gestational age and FHR. This is not an anomaly scan

Impression /Opinion : Single LIVE intrauterine pregnancy of 12 wks 00 days +/- 5 days gestational age.

I, have not disclosed the sex of the child to the patient.

Dr. Santosh Raikwar
MD Radiodiagnosis.