



అవేణి హాస్పిటల్

TRIVENI HOSPITAL



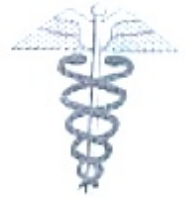

గ్రీన్లాండ్ హాస్పిటల్ గేటు ఎదురుగా, డాక్టర్స్ కాలనీ, నల్లగొండ.

Dr. G. TRIVENI

M.B.B.S., M.S.(Obgy.)

Obstetrician & Gynaecologist

Infertility Specialist

Regd. No. 52814

సంప్రదించు విధాలు :
ప్రత్యేక డి.గె. 10-00 నుండి వ్యాధి గె. 7-00 వరకు
అధివాచక డి.గె. 10-00 నుండి మి.గె. 2-00 వరకు

Cell: 7569550452, 6302900950

డా॥ జి. త్రివేణి

M.B.B.S., M.S.(Obgy.)

ప్రసూతి మరియు స్త్రీల వ్యాధి నిపుణులు

Regd. No. 52814

Pt.'s Name : Mrs. Abhishta w/o. Narsimha Vill. Elulogudem Age: 18 Sex: F

GPLAD

C UMA

Date: 26/02/23

Valid Upto: 6/08/23

✓ Wt : 50 kgs

clo Nerve

Temp : 98.6 F

TEMP : 14/04/23

PR : 82 bpm

O/E G.U. Exam

EDD : 21/01/24

BP : 100/70 mm/Hg

Afebr

S.EDD : 24/01/24

Heart : S, S₂ @

PR. 80 bpm

ML :

Lungs : NAO

Consanguinity Yes/No.

✓ DOB: 18.05.2005

PIA. let just Pub

Menstrual Periods :

Reg/Irregular

Adv

relax

Double
mar

-TSIT

5/8/23/50

- R
1. T. Pann 1-150
 2. T. Algetusa 200 1-150

3 T. Calca-2
+150

4. T. Uro D 140
—150

F

24440382

PRIME SCAN CENTRE

DIAGNOSTICS & POLY CLINIC

Beside Kadimi Hospital,
Doctor's Colony,
NALGONDA-508 001 (TS)
primediagnosics.nlg@gmail.com
www.primescancentre.com
Ph: 93465 06085, 9705344683

PT. NAME: MRS. CH. ANUSHA

AGE/SEX: 18YRS/F

REF BY: DR. G. TRIVENI MS

DATE: 24-Jul-23

REAL TIME ULTRASONOGRAPHY OF GRAVID UTERUS

UTERUS: Enlarged in size.

E/o a well defined, regular gestational sac with fetal pole in it.

Fetal cardiac activity seen & regular (147 bpm).

Crown to rump length is 76 mm corresponding to 13 weeks 5 days of gestational age.

NT: 2.3 mm

Nasal bone visualized

No e/o TR

Placenta seen anteriorly upper segment grade '0'

Cervical length: 3.3 cm.

EDD(CGA): 24-01-2024.

Ductus venosus shows normal wave form,
no e/o decrease / absent / reversal of diastolic flow

	PI	RI	S/D
Ductus venosus	1.2	0.5	2.4

IMPRESSION:

SINGLE LIVE INTRAUTERINE GESTATION OF 13 WEEKS 5 DAYS

Repeat scan at 20 weeks

FOR EXACT EVALUATION OF SUSPECTED ILUGR SERIAL SCANS ARE HELPFUL.
IN SPITE OF SINCERE SEARCH ABNORMALITIES CAN BE MISSED DUE TO TECHNICAL FACTORS.
FOR DETECTING MULTIPLE GESTATIONS, EARLY SCANS FROM 10 WEEKS ARE NECESSARY.
DETERMINATION OF FETAL SEX IS ILLEGAL (SECTION ACT 1994).
IN BOB WITH HTN, DOPPLER STUDIES ARE HELPFUL IN EVALUATING STABILITY.
THIRD TRIMESTER SCANS NOT FOR FETAL ANOMALIES.
CARDIAC ANOMALIES CAN NOT BE RULED OUT. SUGGESTED 18WK SCAN FOR CARDIAC EVALUATION.
I HAVE NOT DISCLOSED THE SEX OF THE FETUS TO ANYBODY IN ANY MANNER.

(This is professional opinion; please correlate with other necessary investigation & clinical examination.)


DR. CH. PRASHANTH REDDY
MBBS, DMRD
REGD NO: 43302
CONSULTANT RADIOLOGIST

OUR FACILITIES: CT Scan, Ultrasound, Colour Doppler, Digital X-Ray,
Computerized Laboratory