



త్రివేణి హాస్పిటల్

TRIVENI HOSPITAL

గ్రీన్లాండ్ హాస్పిటల్ గేటు ఎదురుగా, డాక్టర్స్ కాలనీ, నల్లగొండ.



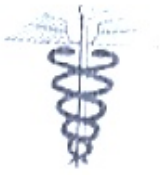

Dr. G. TRIVENI

M.B.B.S., M.S.(Obgy.)

Obstetrician & Gynaecologist

Infertility Specialist

Regd. No. 52814

విద్యుదధీను వేళలు :-
ప్రసవశాల ఉ. గ. 10-00 నుండి రాత్రి గ. 7-00 వరకు
అధివారు ఉ. గ. 10-00 నుండి మ. గ. 2-00 వరకు

Cell: 7569550452, 6302900950

డా॥ జి. త్రివేణి

M.B.B.S., M.S.(Obgy.)

ప్రసూతి మరియు స్త్రీల వ్యాధి నిపుణుడు

Regd. No. 52814

Pt's Name Mrs. Vasavi W/o. Prem. Vill. Nalgonda Age 35 Sex F

GPLAD

E DUMA o Termin

Date: 24/2/23

Wt: 78 Kgs

Temp: 98

PR: 80b/min

BP: 110/70 mm/Hg

Heart: S1S2

Lungs: NAD

clo G. weak

o/c Gc. Fan

Apk

PR. 80w

PAut 12-14w

Relaxed

Valid Upto: 7/8/23

LMP: 26/04/23

EDD: 31/01/24

S.EDD: 31/01/24

ML:

Consanguinity Yes/No.

Menstrual Periods:

Reg/Irregular

DOB: 18-08-1995

Adm
Doublemark

Early TIFPA
16wks
Cr. Nitch

T. Escorpen 150mg
1 150

T. Keipihope 100mg
1 150

T. Algeten SR 200mg
1 150

2x Bharghabe every 2 day
2x Snoropain 100mg daily

R

1. T. Pan p
1 - 150

2. T. Follox
1 - 150

3. T. Caca-t
1 - 150

4. Sep omnygr
100 - 100

23/01/23

50

Pre-natal Screening Report

Kalpanda Fetal Medicine and Scan Center

Dr.L.Kalpana reddy

Protecting the Precious...

MRS VASAVI

Date of birth : 18 August 1995, Examination date: 24 July 2023

Address: NALGONDA

Hospital no.: KFC10205

Mobile phone: 7330671895

Referring doctor: TRIVENI

Maternal / Pregnancy Characteristics:

Racial origin: South Asian (Indian, Pakistani, Bangladeshi).

Parity: 0.

Maternal weight: 77.0 kg; Height: 152.0 cm.

Smoking in this pregnancy: no; Diabetes Mellitus: no; Chronic hypertension: no; Systemic lupus erythematosus: no; Antiphospholipid syndrome: no; Patient's mother had preeclampsia: no.

Method of conception: Spontaneous;

Last period: 26 April 2023

EDD by dates: 31 January 2024

First Trimester Ultrasound:

US machine: E6. Visualisation: good.

Gestational age: 12 weeks + 5 days from dates

EDD by scan: 31 January 2024

Chorionicity: DICHORIONIC DIAMNIOTIC

Fetus 1:

Findings	Alive fetus	
Fetal heart activity	visualised	
Fetal heart rate	162 bpm	
Crown-rump length (CRL)	66.0 mm	
Nuchal translucency (NT)	1.5 mm	
Biparietal diameter (BPD)	24.0 mm	
Ductus Venosus PI	1.000	
Placenta	posterior low	
Amniotic fluid	normal	

Chromosomal markers:

Nasal bone: present; Tricuspid Doppler: normal.

Fetal anatomy:

Skull/brain: appears normal; Spine: appears normal; Heart: Appears normal; Abdominal wall: appears normal; Stomach: visible; Bladder / Kidneys: visible; Hands: both visible; Feet: both visible.

Fetus 2:

Findings	Alive fetus	
Fetal heart activity	visualised	
Fetal heart rate	160 bpm	
Crown-rump length (CRL)	63.0 mm	
Nuchal translucency (NT)	1.5 mm	
Biparietal diameter (BPD)	21.0 mm	
Ductus Venosus PI	1.200	
Placenta	anterior low	
Amniotic fluid	normal	

Chromosomal markers:

Nasal bone: present; Tricuspid Doppler: normal.

Fetal anatomy:

Page 1 of 2 printed on 24 July 2023 - MRS VASAVI examined on 24 July 2023.

8-2-71/1/ఎ, గ్రీన్‌లాండ్ హాస్పిటల్ ఎదురుగా, డాక్టర్స్ కాలనీ, నల్లగొండ - 508 001. తెలంగాణ

For Appointment : ☎ +91 8522 856 854 | +91 9704 234 016