



SagePath
Excellence In Health Care

PRENATAL SCREENING REQUEST FORM

First Trimester (Dual Marker 9.0-13.6 wks)

Triple and Quad Marker (14.0-22.6 wks)

Patient Name : Mr. Harshita Nigam Sample collection date : 07/08/23

Vial ID : 24125908

Date of Birth (Day/Month/Year) :

Weight (Kg) : 66 kg

L.M.P. (Day/Month/Year) :

Gestational age by ultrasound (Weeks/days) : _____ Date of Ultrasound : 02/08/2023

Nuchal Translucency(NT) (in mm) : _____ CRL (in mm) : _____ BPD : _____

Nasal bone (Present/Absent)

Ultrasound report : First trimester ☒ Second trimester ☐

Sonographer Name : _____

Diabetic status : Yes ☐ No ☒

Smoking : Yes ☐ No ☒

No. of Fetuses : Single ☐ Twins ☐

Race : Asian ☐ African ☐ Caucasian ☐ Others ☐

IVF : Yes ☐ No ☐ If Yes, Own Eggs ☐ Donor Eggs ☐

If Donor Eggs, Egg Donor birth date : / /

Previous pregnancies :

With Down Syndrome : Yes ☐ No ☐

With Neural tube Anomaly : Yes ☐ No ☐

Any other Chromosome anomaly : Yes ☐ No ☐

Signature : [Signature]



Diagnosis with care

4D
Sonography

BILASPUR SCAN & RESEARCH (P) LTD.

Madhya Nagari Chowk, Juni Line Road, BILASPUR (C.G.)
Ph. : (07755) 414320, 423832 (C) Mobile : 98930-14252

Image
Intelligence



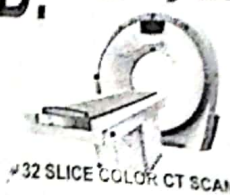

32 SLICE COLOR CT SCAN

NAME : MRS. HARSHITA W/O MR. SHUBHAM, 27 Yrs., Female
REF. BY : Dr. SHUBHRA MITRA DGO.; MARIYAM SAHAY KENDRA (BSP)
LMP: 6.6.23 EDD: 12.03.24
DATE : 02 Aug 2023
PGA: 8.1 WKS

REAL TIME B MODE SONOGRAPHY OBSERVATIONS: TAS

Scan on second generation 4D whole body color Doppler Scanner Voluson 730 Expert

- * Uterus is 9.4X6.19 cm in size. *Anteverted* in position, Myometrial echotexture is *homogenous*.
- * Intrauterine gestational sac measuring 29.9 mm is seen = 8.1 wks of gestation. SD $\pm$ 1 wk (Chilcote et al). *Chorionic frondosum is posterior*.
- * Single fetal pole seen.
- * Fetal cardiac activity wave form taken on Duplex Doppler 181 BPM.
- * CRL is 15.49 mm = 8.0 wks.
- * Rt. ovary *shows echofree area measuring* 2.2x1.85 cm and Lt. ovary is 2.2x1.54 cm in size.
- * Bladder is normal in outline and no vesical calculus or diverticulum seen.
- * No fluid in POD Present.

**** IMPRESSION:** SINGLE LIVE INTRAUTERINE PREGNANCY OF 8.0 Wks. ACORDING TO CRL. RT. LUTEAL CYST.
ADV: REVIEW AT 11-13 WKS FOR NUCHAL TRANSLUCENCY.

Thanks for reference

DECLARATION: I declare that neither detected nor disclosed the sex of the foetus of pregnant women to anybody as laid down in rule 10(1A).

DR. NAVNEET SINGH
MBBS, DMRD, FICU
R.NO.C.G.M.C.-889/2007
CONSULTANT RADIODIAGNOSIS

(Disparity in final diagnosis can occur due to technical pitfalls ie false positive & false negative results. Hence please correlate all USG observations with clinical and other investigations. fetal malformations can be masked in large fetus, oligohydramnios and due to positioning. No legal liability is accepted. Not for medico legal purpose. Subject to Bilaspur jurisdiction only)

Pooja Singh

M.B.B.S. D.G.O. F.C.S.P.

Gynaecology & Infertility

Reg. No. C.G.M.C. - 2803/2010

प्री. पी. सी. सल्लय : सुबह 10.30 से दोपहर 2 बजे तक, शाम 6 से रात्रि 8 बजे तक



पूजा नर्सिंग होम एण्ड हॉस्पिटल

Investigation :

Hb

TLC, DLC, ESR

Blood Group

Blood Sugar ^R/_{PP}

LFT

RFT

BT, CT

Urine ^R/_M

Sickling

VDRL

T3, T4, TSH

TB IgG, IgM

HIV

HbsAg

USG

HSG

Husband's
Semen
Analysis

Smr. Hershifter.

27 years

P. simi

LM P - 6/06/23

M/L 2 kgs

P/A - soft

Ins
Double marker
test
part

Date
7/8/23

B.P. 120/80

Pulse - 88

O2 - 98%

Temp - 98°F

Wt - 61 kg

2 months preg

No - nausea
Headache
since 15 days
off & on

Rx
- Tab Folabel - D
200 x 30
- Tab Thyronorm (150)
200 x 30

नर्सिंग होम में उपलब्ध सुविधाएँ :-

- गर्भवती महिलाओं की संपूर्ण जाँच ● दर्द रहित प्रसव सुविधा ● आपरेशन द्वारा प्रसव की सुविधा ● माहवारी संबंधी रोगों का पूर्णतः उपचार
- हाईरिस्क प्रेग्नेन्सी मैनेजमेंट ● बच्चेदानी का आपरेशन-पेट द्वारा एवं बिना चीरा द्वारा ● बांझपन का इलाज ● गर्भस्थ शिशु की जांच-फीटल मॉनिटर द्वारा
- 24 घंटे आपातकालीन भर्ती ● इलाज एवं आपरेशन ● पूर्णतः वातानुकूलित नर्सिंग होम ● वातानुकूलित प्राइवेट वार्ड की सुविधा