



UJJWALA NURSING HOME

• Maternity • Infertility • Laparoscopy Centre

Dr. Sucharitha Hospital, Vidyanagar, NALGONDA - 508 001 (TS)



డా. సుచరిత .కె

యం.డి.

ప్రసూతి మరియు స్త్రీ వైద్య నిపుణులు

TIMINGS

10-00 a.m. to 7-00 p.m.

(Monday - Saturday)

Ph: 08682-222248, 227843, 72071 21483
ujjwalanursinghome@gmail.com

డా. దీప్తి కోడె

MS, DNB (OBGY), FGE, FRM

ప్రసూతి మరియు స్త్రీల వైద్య నిపుణులు
ల్యాప్ సర్జన్, IVF నిపుణుని

OUT PATIENT DETAILS

Name	: Mrs. SHAHEELA MUBEEN	Mobile	: 9705000072
	: OP4210005643	App Date	: 17-07-2023 12:57 PM
ender	: 26Y/Female	MR No	: MR4210002552
s	: NALGONDA	Doctor Name	: Dr. DEEPTI KODE | MBBS, MS, DNB, FRM, FMAS
in	: W/O	Guardian Name	: ALTHAF HUSSAIN



Brother of Dr. Sucharitha Hospital

G3P2L2 with 2MBA come for ANC

Wt 70 kg
BP 110/60 mm
Temp 100

ole-Gefain
H/WAD

do spotting/day

WHP-11/5/23
EOD-15/6/24
GA- 9w4d

ANC profile + T.H.

PLA soft.

ML-bys

I-Q - now 5yrs NVD

II-Q - now 3yrs NVD

III-PP.

Adv

- T. BIROLATE 5mg x 10d.

- T. DYDROFEM 10mg x 10d

✓ 3mg HCG 5000 IU Every 4th day

- T. DOXINATE 500.

17/7/23
21/7/23
25/7/23
29/7/23

Dr. Deepti Kode
MS, DNB (OBGY), FGE
Fellowship in Lap & Laparoscopy
Reg.No. TSMC03676



Dr. P.V.N. MURTHY'S
APURV
SCAN CENTRE
 (TVS & DIAGNOSTIC CENTRE)

Dr. Lakshminarayanan Hospital, Indira Road, Prakasham Bazar, Nalgonda-508001
 Tel: 08682-232571, Cell: 98494 25356, 90522 01442



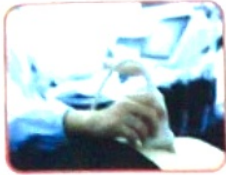

Dr. P.V.N. MURTHY
 M.D., B.D. (Diploma)
 Sr. Consultant Radiologist
 Professor of Radiology (KIMS)
 Regd. No. 5375B
 (వైద్యం చేసే వైద్యుడు)

PT'S NAME: Mrs. SHAHEELA MUBEEN AGE: 26Y/ FEMALE
 REF. BY: DR. ZAKIR HUSSAIN DATE: 15/08/2023
 MBBS, DCH, DNB P

గుండె వైద్య విభాగము

Dr. V. Mukesh Rao
 M.D., D.M. (Cardiology)
 Sr. Consultant Cardiologist
 Global Hospital, Hyd
 (Every Friday)

ULTRASOUND OF OBSTETRICS

మెదulla వైద్య విభాగము

Dr. Ch. Suresh Reddy
 M.D., D.M. (Neurology) (NIMS)
 Sr. Consultant Neuro Physician
 Global Hospital, Hyd
 (Every Thursday)

Single live intrauterine gestation.

Placenta : Anterior, Lower Segment, Grade - 0

No retroplacental bleed.

మూత్రపిండ వైద్య విభాగము

Dr. T. Narendar
 M.S., D.N.B.
 Consultant Urologist
 Asst. Professor, KIMS
 (Every Tuesday)

FHR : 156 b/m

C. R. L. : 74 mm

C. G. A : 13 weeks 4 days

శిశు వైద్య విభాగము

Dr. D.S. Saibabu
 M.S., FSGE (NIMS), FMAS,
 FBMS, FAIAS
 Surgical Gastroenterologist
 Yashoda Hospital, Hyd
 (Every 2nd & 4th Friday)

E. D. D : 16.02.2024

No subchorionic / retromembranous bleed.

**సహజ & రీలే వారా
వైద్య విభాగము**

Dr. A. Ranjith Kumar
 DNB (Gen. Surgery)
 Mch (Vascular & Endovascular Surgery)
 Consultant Vascular & Endovascular Surgeon
 (Every 3rd Thursday)

IMPRESSION: EARLY GESTATION OF 13-14 WEEKS

పెండ్లి వైద్య విభాగము

Dr. Sandeep Devi Reddy
 DNB (Gen. Med), DM (Endocrinology)
 Consultant Endocrinologist
 (Every 2nd & 4th Saturday)

NOTES: 13-14 WEEKS SCAN IS ADVISED FOR CHROMOSOMAL ABNORMALITIES.

NOT VALID FOR MEDICO LEGAL CASES.

TO RULE OUT ANOMALIES TIFFA & 3D, 4D STUDIES ARE HELPFUL

TIFFA IS IDEALLY ADVISED BETWEEN 20-28 WEEKS.

FOETAL ECHO CARDIOGRAPHY TO BE ADVISED BETWEEN 24-28 WEEKS.

FOR EXACT EVALUATION OF SUSPECTED IUGR SERIAL SCANS ARE HELPFUL.

IN BOH WITH HTN **DOPPLER STUDIES** ARE HELPFUL.

IN SPITE OF SINCERE SEARCH, ABNORMALITIES CAN BE MISSED DUE TO TECHNICAL FACTORS.

FOR DETECTING MULTIPLE GESTATION, EARLY SCANS FROM 10 WEEKS ARE NECESSARY.

THE REPORTED RESULTS ARE FOR INFORMATION AND FOR INTERPRETATION OF THE REFERRING DOCTOR ONLY

I DECLARE THAT WHILE CONDUCTING USG I HAVE NEITHER DETECTED NOR DISCLOSED

THE SEX OF HER FOETUS TO ANY BODY IN ANY MANNER.

[Signature]

RADIOLOGIST

Our Services: Digital X-Ray, 2D Echo (గుండె స్క్రీనింగ్), 4D, 3D, 2D, TVS, Colour Doppler, Digital EEG, PFT, TMT.

A.P.'s 3rd & District's 1st "GE VOLUSON E8 ULTRA SOUND MACHINE"