

Dr. Rajkumari (Badwani) Jeevan
M.B.B.S., M.D. (Radio Diagnosis)

BOMBAY DIAGNOSTIC CENTRE

Kazi Manzil, Jail Road, Kutchery Chowk, Near Medical College Hospital, Raipur (C.G.)

Ph. : 0771-2537222, Mob. : 9302537222

SONOGRAPHY

KSHAMA PANDEY 35/F

7.8.2023

REF. BY DR.ABHA SINGH MS,FICOG,FICS

OBSTETRICAL USG NT SCAN-

Single foetus is seen in changing position.
Foetal cardiac activity and movements are present. Foetal heart rate is 149/mt.
Placenta is anteriorly low lying of grade 0 maturity. The edge is seen up to os.. No evidence of retroplacental haematoma.
Cervix measures 2.79cm.
Internal os is closed.
Foetal structure-
Brain-midline falx seen. Intracranial translucency is normal.
Nasal bone -is visualized(3.1mm).
Nuchal translucency is -1.1mm.
Normal situs.
Stomach bowel & urinary bladder is visualized.
Normal cord insertion.
Normal foetal limbs.
Ductus venosus flow is normal.
No tricuspid regurgitation.
CRL -4.0cm 11 Weeks
LMP-10.5.2023
GA(LMP) 12Weeks 5 days EDD(LMP)-14.2.2024
AUA 11 Weeks 0 days EDD(AUA)-26.2.2024
Both ovaries are normal in size & appearance.
No evidence of adnexal mass.

MEAN UTERINE ARTERY PI-1.61

RIGHT UTERINE ARTERY PI-2.03
LEFT UTERINE ARTERY PI-1.19


SONOLOGIST

(Dr. Rajkumari (Badwani) Jeevan)


Note : No single diagnostic test can be conclusive for the diagnosis.
it has to be correlated with clinical finding & / or other diagnostic tests.

Dr. Rajkumari (Badwani) Jeevan
M.B.B.S., M.D. (Radio Diagnosis)

BOMBAY DIAGNOSTIC CENTRE

Kazi Manzil, Jail Road, Kutchery Chowk, Near Medical College Hospital, Raipur (C.G.)

Ph. : 0771-2537222, Mob. : 9302537222

SONOGRAPHY

NAME-KSHAMA PANDEY AGE-35Y/F DATE-7.8.2023

IMPRESSION-

1. Single, live intrauterine gestation of average 11 weeks..
2. Ultrasound EDD-26.2.2024
3. Marginal placenta previa.
4. Aneuploidy screening does not reveal increased risk for chromosomal abnormality.
5. Uterine artery screening reveals borderline mean PI-1.61

Suggeste-Targetted Anamoly scan at 20-22 weeks.

I Dr. Rajkumari Badwani, declare that while conducting Ultrasonography image screening on Mrs. KSHAMA PANDEY I have neither detected nor disclosed the sex of her foetus to any body in any manner.

Thanks for reference.

Kshama

Rajkumari
SONOLOGIST

(Dr. Rajkumari (Badwani) Jeevan)

Note : No single diagnostic test can be conclusive for the diagnosis.
it has to be corelated with clinical finding & / or other diagnostic tests.

KSHAMA PANDEY 35 DR.ABHA SINGH MS,FICOG,FICS / 38381820230807 / 07/08/2023 / Visit No 1



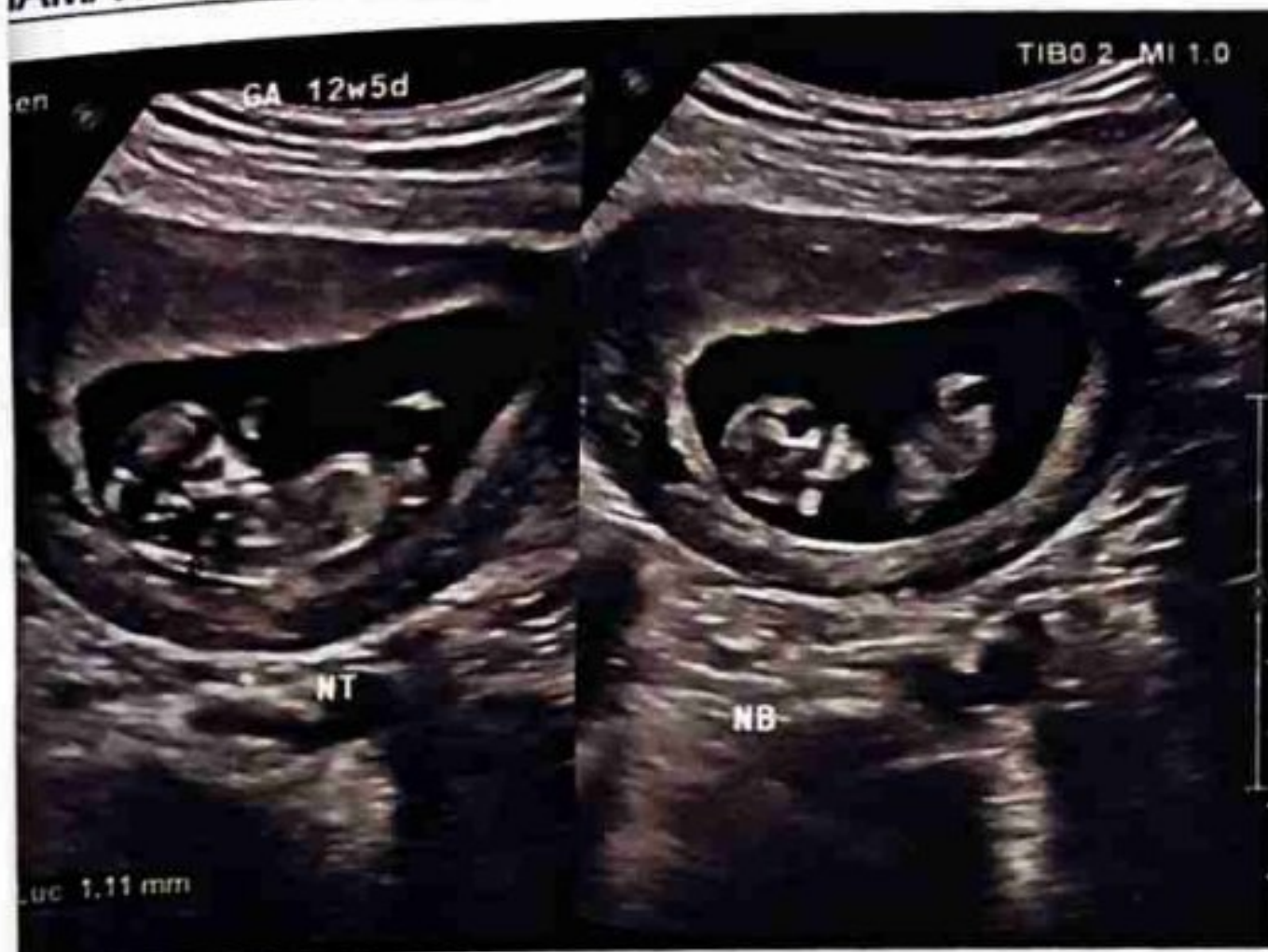

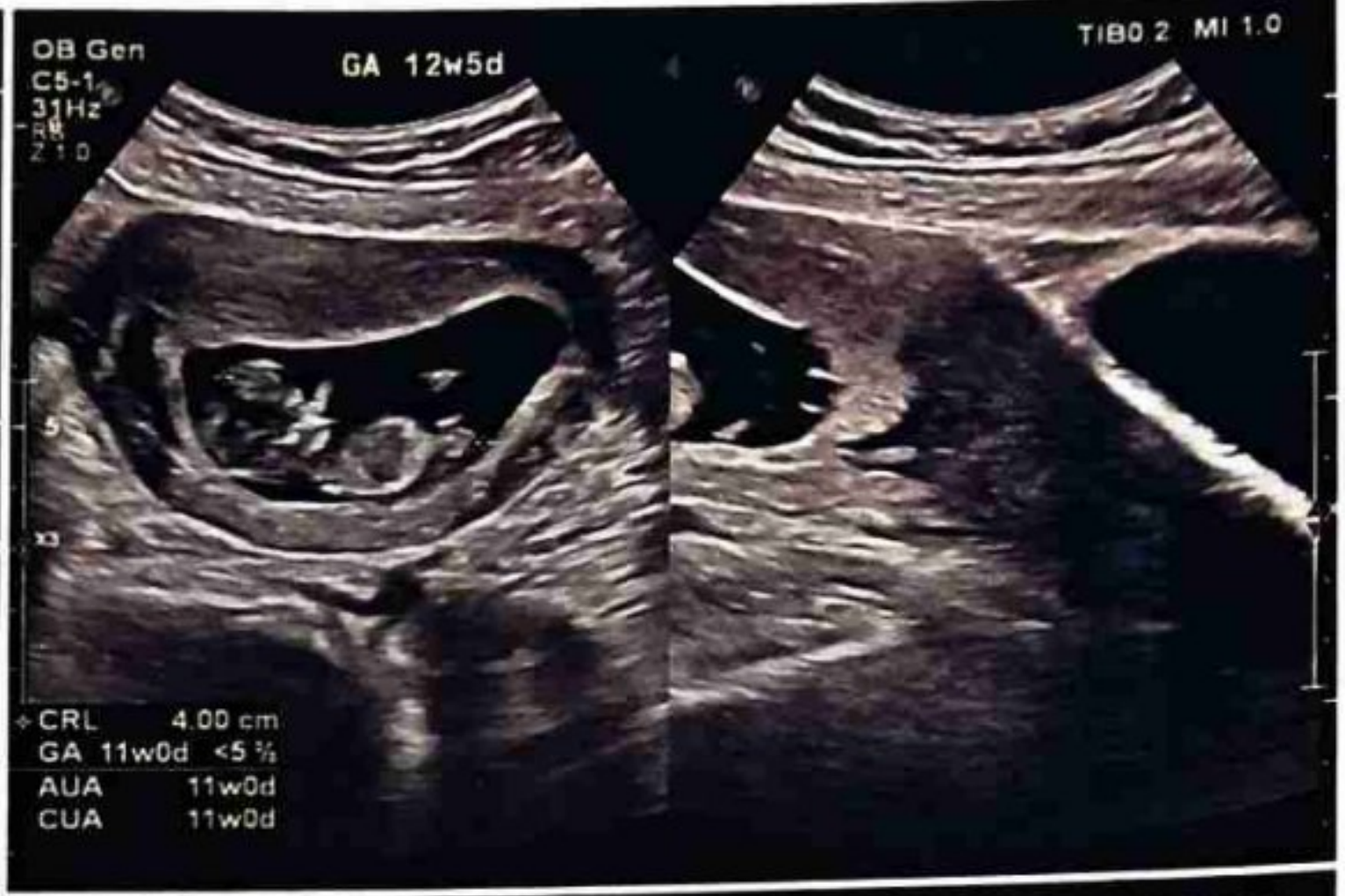

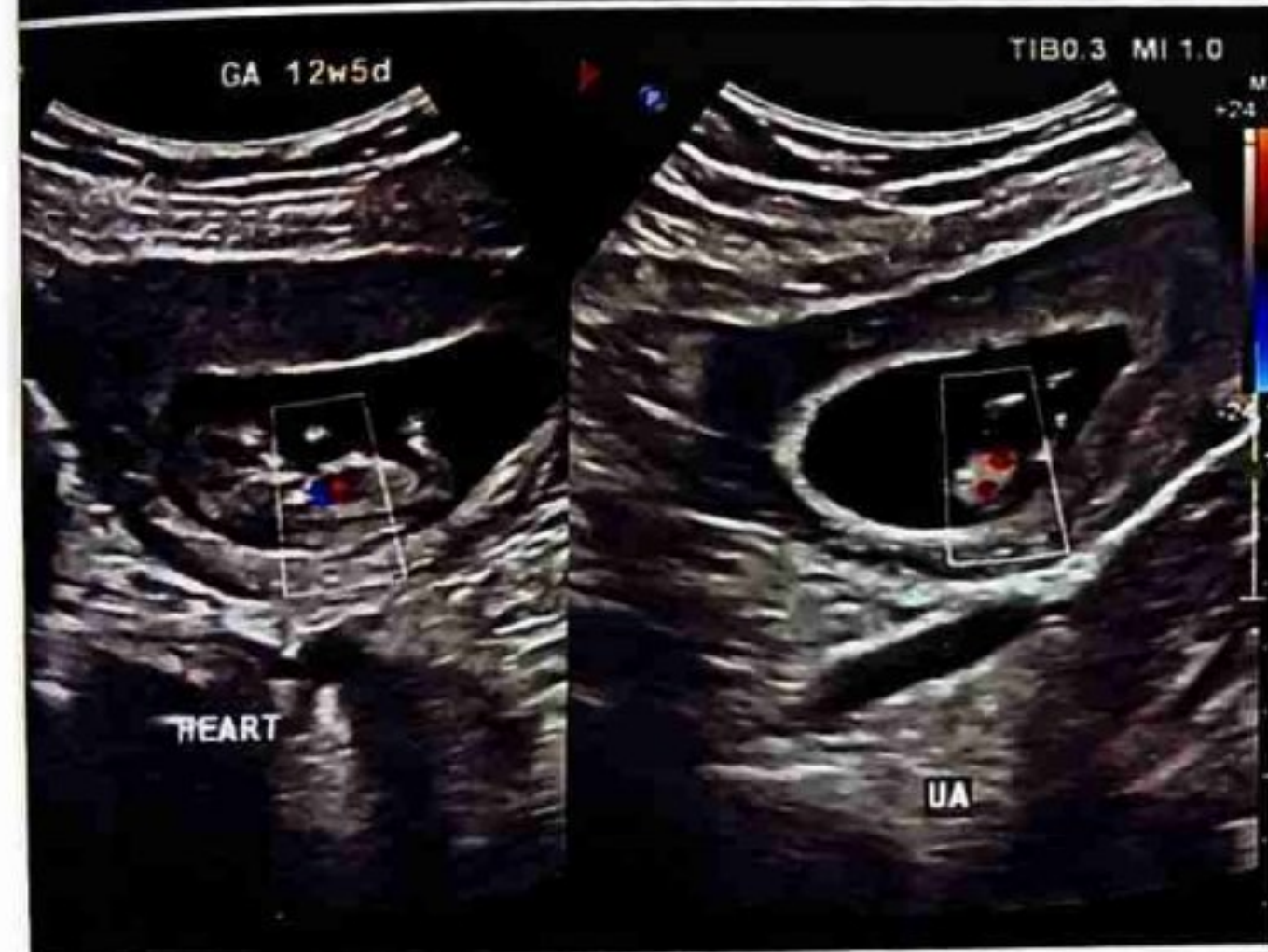

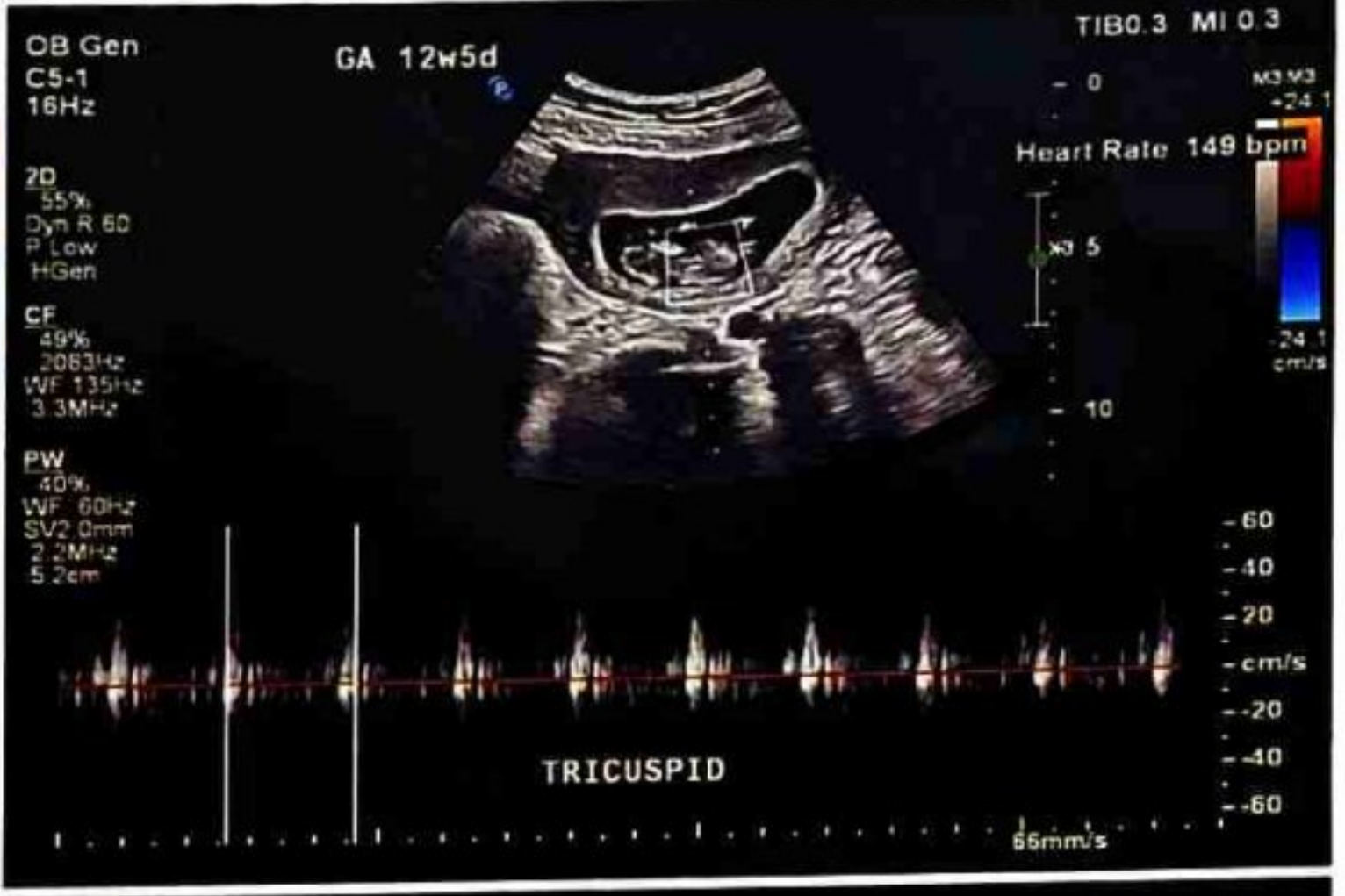

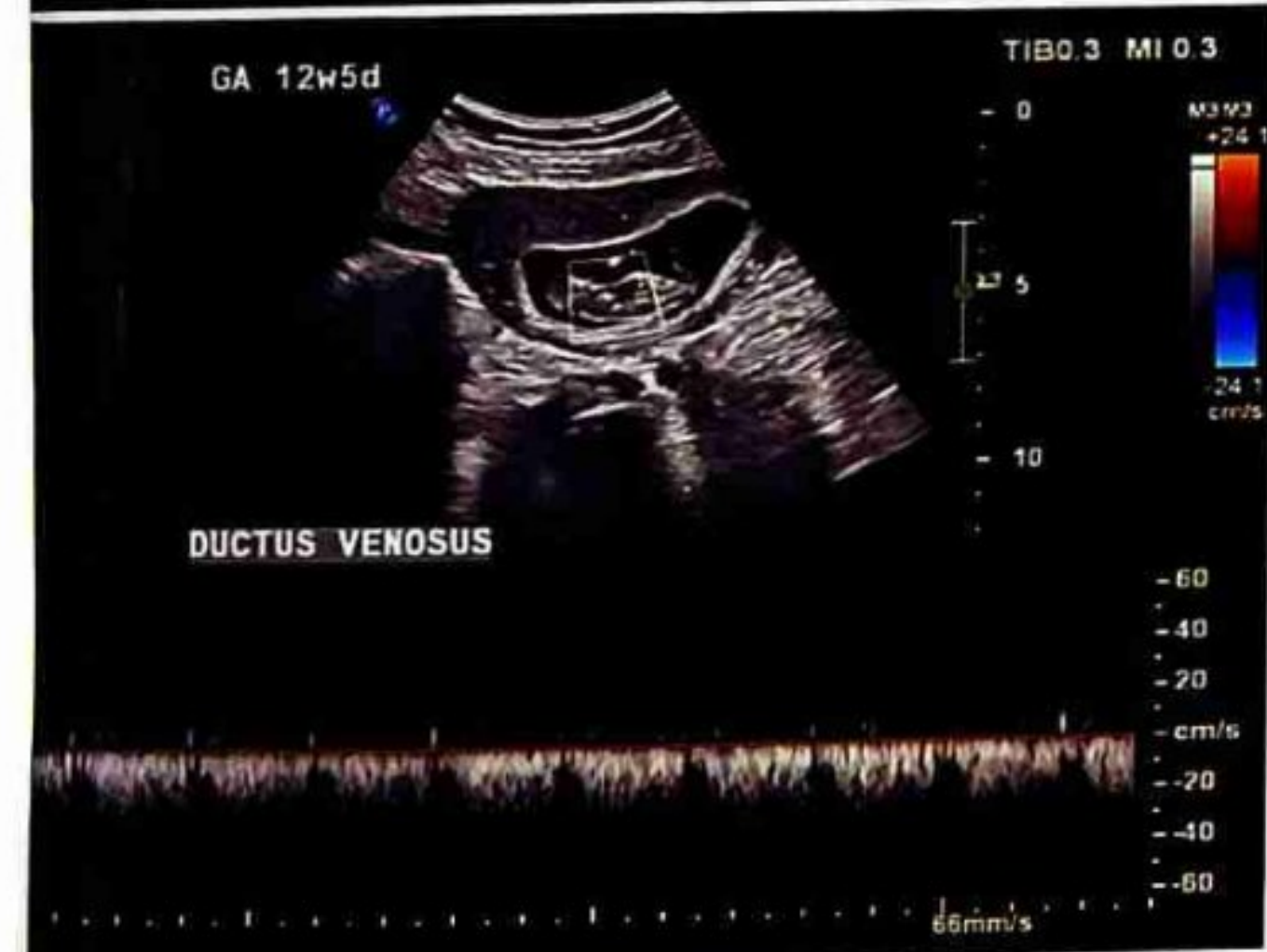

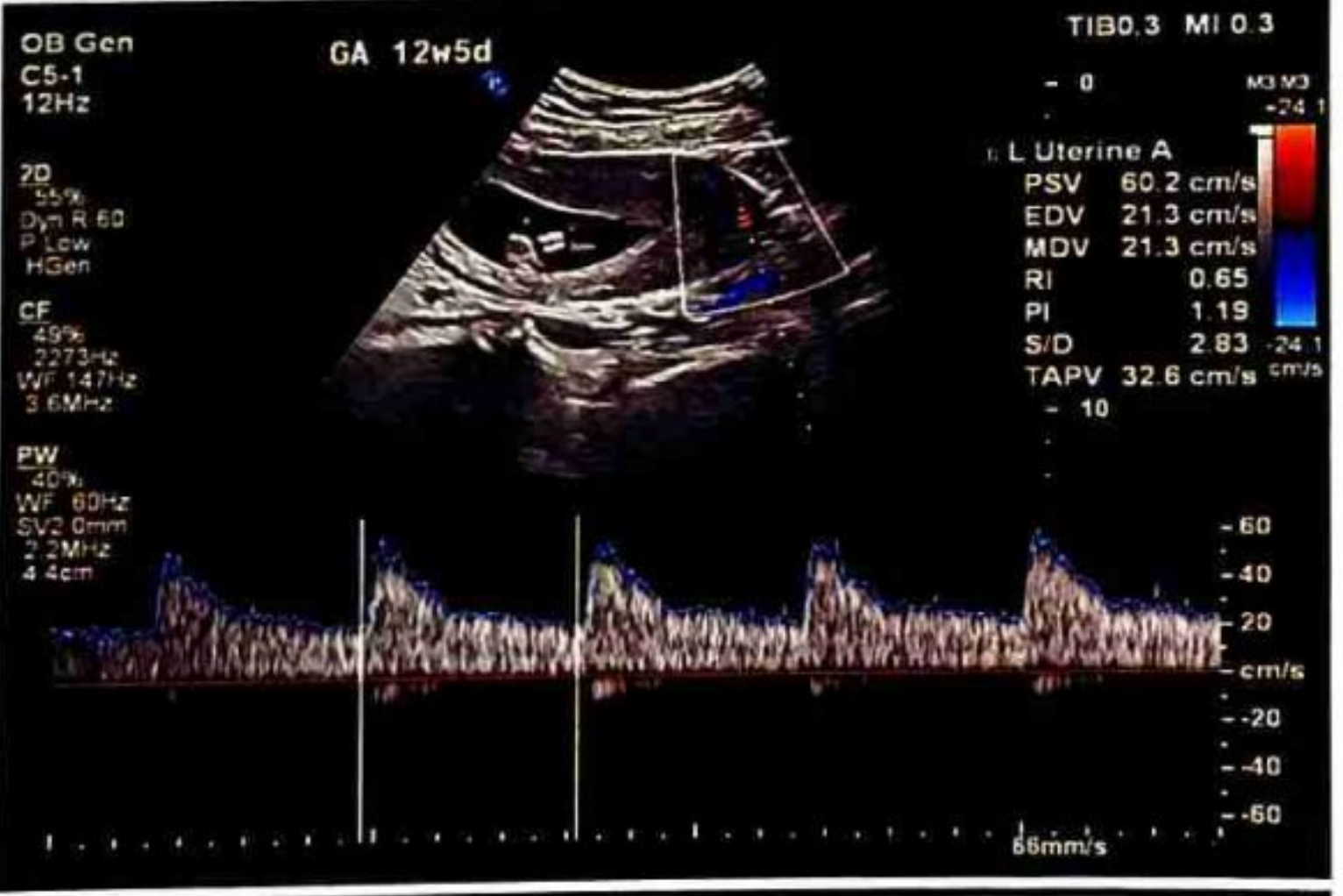

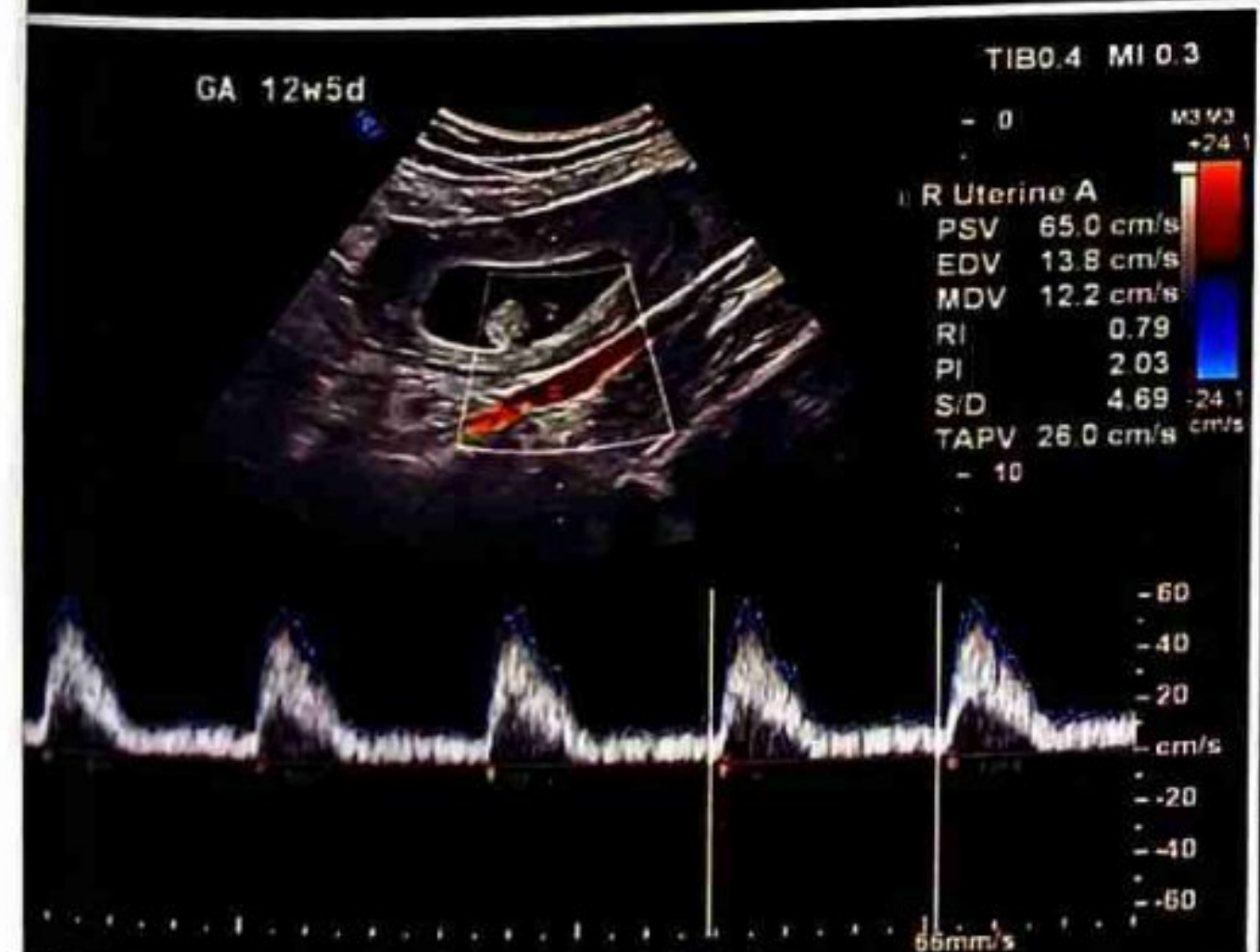

Patient Demographics					
KSHAMA PANDEY 35, DRABHA SINGH MS,FICOG,FICS					
Patient ID: 38381820230807	Age:	Accession #:	Gender:	He:	Wt:
DOB:					
Study Date: 07/08/2023					
OB: Summary					
AUA: 11w0d GA(LMP): 12w5d EDD(LMP): 14/02/2024 LMP: 10/05/2023 Fetuses Count: 1 EDD(AUA): 26/02/2024					
OB: Measurements and Calculations					
Fetal Measurements					
Fetal Biometry and Growth					
CRL	4.00 cm	GA	11w0d	Range	Author
Nuchal Luc	1.11 mm			Percentile	SD
				-5 %	-1.99
				Growth Author	Shinozuka
Velocities and HR					
Heart Rate	149 bpm	GA		Range	Author
				SD	Growth Author
KSHAMA PANDEY 35, DRABHA SINGH MS,FICOG,FICS 38381820230807 07/08/2023 Created: 06:52PM 07/08/2023 1/2					

WOMEN'S HEALTH CENTRE

Dr. Mrs. Abha Singh

M.S., FICS (India), FICOG

- Ex Professor, Dept. of Obst. & Gyne
- Ex Dean, J.N.M. Medical College, Raipur
- Reg. No 5881



डॉ. श्रीमती आभा सिंह

एम एस एफ आई सी एफ
एम आई सी ओ जी

- पूर्व प्रोफेसर स्त्री रोग विभाग,
- पूर्व डीन पं. जवाहर लाल नेहरू मेडिकल कालेज, रायपुर (छ.ग.)

5 मील श्री विहार, रायपुर - 492006 (छ.ग.), मो : 7722947901, E-mail : asingh7612@gmail.com

कृपया What's App पर दवाई न पूछें, Appointment वालों को ही देखा जायेगा। नहीं आने पर कृपया सूचित करें।

Name Kshama / Guman मोबाईल नं. Age 35y Date 24.7.23

LMP:- 10th May EDD 17/8/24
Regular

Abhanpur

~~LMP~~ - USG - 19.7.23.

9 wks 0 days.

74 kg

118/64

Conj pinu

P/A soft.

Adv.

ANC Profile 11.5 HCT ↓
TSH - 3.43

USG - 7.8.23
Placenta low lying
12 wks

Conj pinu

No pedal oedema Baseline PJ

75 kg

92/56

P/A JP.

NIPT.

Rx

• T. Qf3 1 daily
✓✓✓ Syp Bevon 2 tdy BD

- Protinex mother
2 tdy twice daily.

* 30 days.

• Tab Speedral 1 daily
• Tab Foltop M 1 daily
• Tab Supracal HD 1 dai
+ Protinex.

PRENATAL SCREENING REQUEST



NEPT

First Trimester (Dual Marker 9.0-13.6 wks)

Triple and Quad Marker (14.0-22.6 wk)

Patient Name : MRS. Kshama 35/F Sample collection date : 11/08/2023

Vial ID : 24240451

Date of Birth (Day/Month/Year) :

Weight (Kg) : 75 kg

L.M.P. (Day/Month/Year) : 10/05/2023

Gestational age by ultrasound (Weeks/days) : 12 weeks 5 days Date of Ultrasound : 7/8/23

Nuchal Translucency(NT) (in mm) : 1.1 mm CRL (in mm) : BPD :

Nasal bone (Present/Absent)

Ultrasound report : First trimester ☐ Second trimester ☐

Sonographer Name : DR. Rajkumari Badwani

Diabetic status : Yes ☐ No ☒

Smoking : Yes ☐ No ☒

No. of Fetuses : Single ☒ Twins ☐

Race : Asian ☐ African ☐ Caucasian ☐ Others ☐

IVF : Yes ☐ No ☒ If Yes, Own Eggs ☐ Donor Eggs ☐

If Donor Eggs, Egg Donor birth date : / /

Previous pregnancies :

With Down Syndrome : Yes ☐ No ☐

With Neural tube Anomaly : Yes ☐ No ☐

Any other Chromosome anomaly : Yes ☐ No ☐