



DEPARTMENT OF RADIODIAGNOSIS  
ALL INDIA INSTITUTE OF MEDICAL SCIENCES BHOPAL  
Saket Nagar, Bhopal M P India- 462020

82



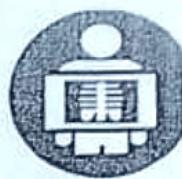

ULTRASONOGRAPHY REPORT

Early Obstetrics

Patient's Name: Pratibha

Age: 33 F

Date: 10/8/23

OPD Registration No: 239212201366928

Referred By:

LMP: 13/5/23

• GA by LMP ..... 12w5d ..... EDD by LMP ..... 17/2/24 .....

EDD by USG ..... 28/2/24 .....

• CRL ..... 4.18 cm (11w1d) .....

• MSD ..... - .....

• Fetal Pole ..... seen ..... Cardiac activity ..... 174 bpm .....

• Yolk Sac ..... Visualised .....

• Adnexa ..... B/L adnexa - clear .....

• Cx ..... os closed .....

Others: NT - 0.9 mm

NB - Visualised

IMPRESSION: Single live intrauterine gestation with CRL corresponding to 11w1d.

**DECLARATION**

I ..... Dr. Shubhankar ..... declare that while performing sonography/ Image scanning of ..... Pratibha ..... I have neither detected nor disclosed sex of the fetus to her or anybody in any manner.

SONOLOGIST

SENIOR RESIDENT  
All India Institute of Medical Sciences  
Saket Nagar, Bhopal (M.P.)

H - 154 cm

W - 61.9

B - 24/03/1989

---

## DIAGNOSTICA SPAN

when quality matters....

**Bangalore | Mumbai | Pune | Barshi | Aurangabad | Bhopal | Nanded | Nashik**

To know more about our network, please visit our website

[www.spandiagno.com](http://www.spandiagno.com)

contact our customer care

+91 98887 99994

**Head Office: Ground Floor, Deccan central, No. 79, 40th Main, M.E.I Road, 2nd Stage, Industrial Suburb,  
Yeshwanthpur, Bengaluru -560022. Phone No.: +91 98887 99994 | Email: [enquiry@spandiagno.com](mailto:enquiry@spandiagno.com)**