

दडा हास्पिटल

NMC Reg. No.-849

डॉ. आर. एच. दर्डा

MBBS, EX. TALUKA HEALTH OFFICER

फिजीशियन अँड सर्जन

Regd. No. 68007

समय : सुबह ११ से ३, शाम ७ से १०

हॉस्पिटल : इतवारा स्टेशन रोड, बिनाकी, नागपूर - ४४००१७



रविवार समय : सुबह ११ से २

डॉ. अनिता आर. दर्डा

MBBS, DGO (ICMCH)

प्रसूती व स्त्री रोग तज्ञ

Regd. No. 74888

समय : सुबह १२ से ३, शाम ७ से ९

8999797908

Vanshika Aunta

Age -

Adv

Double marker test



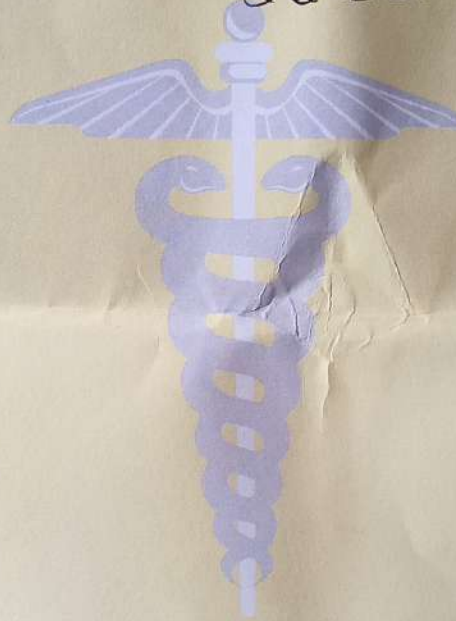

D.O.B- 7/8/2004

L.M.P- 26 May

Weight - 38.8

Height - 5.

Phone no. - 7307651376

Dr. Anita R. Darda
MBBS, DGO
Gynaecologist
Regd. No. 74888

उपलब्ध सुविधाएँ

शासनमान्य गर्भपात केंद्र

कुटुंबकल्याण शल्यक्रिया केंद्र

बंधत्व निवारण केंद्र

प्रसूती सुविधा

सुसज्जित ऑपरेशन कक्ष

फिटल मॉनीटर

ई.सी.जी.

नेब्युलायझर

रक्तचाप, शुगर तपासणी

लेप्रोस्कोपीक शल्यक्रिया

हड्डी के ऑपरेशन की सुविधा

ए.सी. रुम, स्पेशल रुम व जनरल रुम

हर्निया, हायड्रोसेल, अपेन्डीक्स, पाईल्स,

भगंदर व सभी प्रकार के ऑपरेशन की सुविधा

चमडी के रोग का चर्म रोग तज्ञ द्वारा ईलाज

सोनोग्राफी केंद्र

Patient name Mrs. VANSHIKA GUPTA
Patient ID 25082023132000
Referred by Dr. ANITA DARDA MBBS DGO
LMP date 26/05/2023, LMP EDD: 01/03/2024[13W]

Age/Sex 20 Years / Female
Visit no 1
Visit date 25/08/2023

OB - First Trimester Scan Report

Indication(s)

NT SCAN

Real time B-mode ultrasonography of gravid uterus done.

Route: Transabdominal

Single intrauterine gestation

Maternal

INTERNAL OS CLOSED

Right Uterine	1.35	—●— (30%)
Left Uterine	1.1	—●— (9%)
Mean PI	1.225	—●— (20%)

Fetus

Survey

Placenta : Posterior
Liquor : Adequate
Umbilical cord : Three vessel cord seen
Fetal activity : Fetal activity present
Cardiac activity : Cardiac activity present

Bionetry (mm)

CRL	75.9, 13W 5D	—●— (77%)
BPD	25.1, 14W 2D	—●— (87%)
HC	88.8, 14W	—●— (68%)
AC	67.9, 13W 3D	—●— (68%)
FL	9.8, 12W 6D	—●— (39%)

Fetal doppler

Ductus Venosus PI	0.85	—●— (48%)
-------------------	------	-----------

Mrs. VANSHIKA GUPTA / 25082023132000 / 25/08/2023 / Visit No 1

Aneuploidy Markers (mm)

Nasal Bone 3.1 —●— (50%)

Present

NT 1.7 —●— (36%)

Normal

Ductus Normal flow

Venosus

Tricuspid No TR

Regurgitation

Fetal Anatomy

Intracranial structure appeared normal. Midline falx seen.

Both lateral ventricle appeared normal..

No identifiable lesion seen.

Neck appeared normal.

Foetal spine, appears normal

No evidence of cleft /palate seen

No evidence of significant open neural tube defect seen.

Foetal face seen in coronal and profile views.

Both orbits nose and mouth appeared normal.

Both lungs seen. No evidence of pleuropericardial effusion seen.

No evidence of SOL in thorax.

Normal cardiac situs .Four chambers ,three vessels view normal. .Overall heart appeared normal . Cardi:
situs normal.

Abdominal situs appeared normal.

Normal insertion of three vessel cord seen.

Stomach and bowel appeared normal.

Both foetal kidneys and urinary bladder appeared normal.

SONOLINE (M) 9881725969
BHAWATKAR DIAGNOSTIC CENTRE

Dr. Mrs. Manisha Bhawatkar
M.B.B.S., D.M.R.E (FMF203671)
(Mumbai)

Reg. No 1025/03/2003 *Consultant in FETAL MEDICINE*
& *RADIOLOGIST Certified fellow SCHOLAR MD, INDIA.*

101, Karamsheel Heights, Infront Of Maharashtra Emporium, Dr Ambedkar Marg, Indora Square, Nagpur (Ph.2644889)

Dr. Ashish Bhawatkar
M.B.B.S. D.M.R.D. (FMF203670)
(Govt. medical college, Nagpur)

Reg. No. 083558 *Consultant in FETAL MEDICINE*
& *RADIOLOGIST Certified fellow SCHOLAR MD, INDIA*

Risk for preeclampsia (VANSHIKA GUPTA)

Report date 25-08-2023
Examination date 25-08-2023
Gestational age 13⁺₄ weeks
BC3F920F8E302C

Maternal characteristics

Age in years 19.1
Height in cm 155
Weight in kg 39
Racial origin South Asian
Smoking during pregnancy No
Family history of preeclampsia No
Method of conception Spontaneous
Singleton or twins Singleton

Medical history

Chronic hypertension No
Diabetes type I No
Diabetes type II No
Systemic lupus erytheromatosus No
Anti-phospholipid syndrome No

Obstetric history

Parity Nulliparous

Biophysical measurements

Mean arterial pressure 59 mmHg (0.754 MoM)
Uterine artery PI 1.8 (1.053 MoM)
Measurement date 25-08-2023
Preeclampsia risk from history only
< 37 weeks: 1 in 164
Preeclampsia risk from history plus MAP, UTPI
< 37 weeks: 1 in 3333

SONOLINE (M) 9881725969
BHAWATKAR DIAGNOSTIC CENTRE

Dr. Mrs. Manisha Bhawatkar
M.B.B.S., D.M.R.E (FMF 203671)
(Mumbai)

Reg. No 1025/03/2003 Consultant in FETAL MEDICINE
& RADIOLOGIST Certified fellow SCHOLAR MD, INDIA.

101, Karamsheel Heights, Infront of Maharashtra Emporium, Dr Ambedkar Marg, Indora Square, Nagpur (Ph.2644889)

Dr. Ashish Bhawatkar
M.B.B.S. D.M.R.D. (FMF 203670)
(Govt. medical college, Nagpur)

Reg. No. 083558 Consultant in FETAL MEDICINE
RADIOLOGIST Certified fellow SCHOLAR MD, INDIA.

Mrs. VANSHIKA GUPTA / 25082023132000 / 25/08/2023 / Visit No 1

All four limbs overall appeared normal.

No evidence of club foot noted.

No obvious congenital anomaly noted as per this scan.

Impression

INTRAUTERINE GESTATION CORRESPONDING TO A GESTATIONAL AGE OF 13 WEEKS

GESTATIONAL AGE ASSIGNED AS PER LMP

EDD 01-03-2024 is assigned as per LMP

Preeclampsia risk from history only

< 37weeks : 1 in 164

Preeclampsia risk from history plus MAP, UTPI

< 37weeks : 1 in 3333 (low risk) Cutoff is 1 in 150

Suggested to incorporate this new PE risk with serum PAPP A to derive the final risk for
Preeclampsia/FGR

First trimester screening for Downs

Maternal age risk 1 in 1505

Fetus Risk estimate - NT Risk estimate - NT + Markers name

NB

A 1 in 7921

1 in 26404

Nasal Bone Present

Disclaimer

I DR. MANISHA BHAWATKAR NEITHER DETECT NOR DISCLOSED THE SEX OF THE FOETUS TO THE PATIENT OR
RELATIVE IN ANY MANNER.

Dr. MANISHA BHAWATKAR

DMRE (FMF ID: 203671)

FMF (UK) CERTIFIED FELLOW SCHOLAR MD

CONSULTANT FETAL MEDICINE EXPERT & RADIOLOGIST.