

दर्डा हॉस्पिटल

NMC Reg. No.-849

डॉ. आर. एच. दर्डा

MBBS, EX. TALUKA HEALTH OFFICER

फिजीशियन अँड सर्जन

Regd. No. 68007

समय : सुबह ११ से ३, शाम ७ से १०

हॉस्पिटल : इतवारा स्टेशन रोड, बिनाकी, नागपूर - ४४००१७



रविवार समय : सुबह ११ से २

डॉ. अनिता आर. दर्डा

MBBS, DGO (ICMCH)

प्रसूती व स्त्री रोग तज्ञ

Regd. No. 74888

समय : सुबह १२ से ३, शाम ७ से ९

8999797908

Divande Lenha

age- 25 / female.

Ado

~~XXXXXX~~ XXXXXXXX tal

Dual marker.



3

L.M.P- 29 / may

weight- 58.9

Height- 5.3

D.O.B- 10/3/1998

Phone No- 7058110091

Dr. Anita R. Darda

M.B.B.S., DGO

Gynaecologist

Regd. No. 74888

उपलब्ध सुविधाएँ

- शासनमान्य गर्भपात केंद्र
- सुसज्जित ऑपरेशन कक्ष
- रक्तचाप, शुगर तपासणी
- कुटुंबकल्याण शल्यक्रिया केंद्र
- फिटल मॉनीटर
- लेप्रोस्कोपीक शल्यक्रिया
- वंध्यत्व निवारण केंद्र
- ई.सी.जी.
- हड्डी के ऑपरेशन कि सुविधा
- प्रसूती सविधा
- नेब्यलायझर
- ए.सी. रुम. स्पेशल रुम व जनरल रुम

- हर्निया, हायड्रोसील, अपेन्डीक्स, पाईल्स,
- भगंदर व सभी प्रकार के ऑपरेशन कि सुविधा
- चमडी के रोग का चर्म रोग तज्ञ द्वारा ईलाज

सोदोगाणी केन्द्र



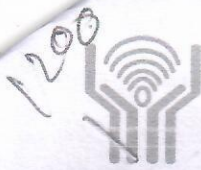

॥ श्री ॥

SONOCARE IMAGING CENTRE

PNDT Reg No. 428

Dr. (Mrs.) Priyanka Samdadiya (Betala)
MBBS, DMRD (Mumbai)
DMRE (Mumbai)
Reg. No. 2010/05/1826

Facilities :
Whole Body Sonography,
Colour Doppler,
Small Part & Transvaginal USG
DIGITAL X-RAY



Dr. Siddharth M. B
MBBS, DMRE (Mu
Reg. No. 2006/04
M.: 91465

NAME DIMPLE
REF BY DR ANITA DARDA
L. M. P. 29/52023

DATE 30/8/2023

E. D. D. By
L.M.P. 4.3.2024

ULTRASOUND OF PELVIS(NT SCAN)

Uterus is anteverted & contains a single gestation sac . It contains a live embryo of 7.3 cms. crown to rump length, which corresponds to 13weeks 3 day of gestation.

Fetal cardiac activity is normal. FHR : 172 bpm

Good decidual reaction is seen. No evidence of chorionic haemorrhage is seen. Myometrial echoes are uniform. Cervix and vagina are normal. Cervical length is 3 cm

EDD: 3/3/2024

Nuchal translucency: 2.28 mm

Nasal bone present . Facial angle is normal.

Ductus venosus shows normal waveform with positive a wave.

Bilateral uterine arteries show normal mean pulsatility index.

Left ovary shows 33 x24 mm anechioc cyst otherwise
Both ovaries show normal size, shape and echogenecity.

There is no mass lesion in the pelvis.

Both the parametria are free.

No evidence of fluid is seen in pouch of Douglass.

Urinary bladder shows normal shape and contour.

IMPRESSION :- SINGLE LIVE INTRAUTERINE GESTATION OF 13WEEKS 3 DAYS IS SEEN.

I DECLARE THAT WHILE UNDERGOING ULTRASONOGRAPHY ON PATIENT, NEITHER DETECTED NOR DISCLOSED THE SEX OF THE FETUS TO ANYBODY IN ANY MANNER

Dr. (Mrs.) Priyanka Samdadiya (Betala)
Consultant Radiologist

Save The Girl Child

Dr. Siddharth M. Betal
Consultant Radiologist

Shop No. S1, Parshwa Complex, Plot No.11, Near Bank of Maharashtra, Bhagwan Sambhavnath Mandir Square,