



త్రివేణి హాస్పిటల్

TRIVENI HOSPITAL

గ్రీన్లాండ్ హాస్పిటల్ గేటు ఎదురుగా, డాక్టర్స్ కాలనీ, నల్లగొండ.



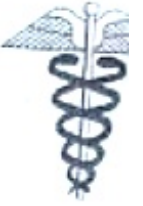

Dr. G. TRIVENI

M.B.B.S., M.S.(Obgy.)
Obstetrician & Gynaecologist
Infertility Specialist
Regd. No. 52814

సంప్రదించే వేళలు :
ప్రతిరోజు ఉ. గం. 10-00 నుండి రాత్రి గం. 7-00 వరకు
ఆదివారం ఉ. గం. 10-00 నుండి మ. గం. 2-00 వరకు

Cell: 7569550452, 6302900950

డా॥ జి. త్రివేణి

M.B.B.S., M.S.(Obgy.)
ప్రసూతి మరియు స్త్రీల వ్యాధి నిపుణులు
Regd. No. 52814

Pt's Name Sri Latha Lakshminarayana VIII panagala Age 26 Sex F

GPLAD

112

2 Ac 2

Date: 21/8/23

Lwt: 52kg

Temp: 98

PR: 82b

BP: 90/60 mmHg

Heart: S1S2

Lungs: clear

DOB: 14-07-1997

Ac

UPT positive

DMG NEG

TSI NEG
serum pregnancy test positive
HLNBWOG

overload

Ab

ANC4

TSI prep

4/9/23

TIFFA team

40 Gweekam 4
Nausea

01E GC: Fm
flor

PR 80b

PA: 16-18cm

flor
FHS +

flor
flor

Valid Upto: 11/9/23

SLMP 14/4/23

LMP: 14/4/23

EDD:

S.EDD: 21/11/24

ML: 5yrs 18y

Consanguinity Yes/No.

Menstrual Periods: 6 days
Reg/irregular

I-2nd month abortion

II-3rd month abortion

III-4th month abortion

R

1. T. Panu Dsn
1-15d

2. T. RB tonex
1-15d

3. T. Calcib
+15d

4. Syp Micovit
1-15d

5. P1 not puchi
C-mul

21/8/23

PRIME SCAN CENTRE

DIAGNOSTICS & POLY CLINIC

Beside Kadimi Hospital,
Doctor's Colony,
NALGONDA-508 001 (TS)
primediagnosics.nlg@gmail.com
www.primescancentre.com
Ph: 93465 06085, 9705344683

PT NAME: MRS.G.SRILATHA

REF BY: DR TRIVENI MS

AGE/SEX: 26YRS/F

DATE: 4-Sep-23

REAL TIME ULTRASOUND ANTENATAL- TIFFA

FINDINGS:

Single live intrauterine fetus in **breech** presentation at present.

Placenta: **fundal ,posterior, upper segment** with **grade I** maturity.

Cervical length--- 3.5 cm, internal os closed

Fetal movements are active at time of scan.

Fetal cardiac activity - **136 bpm** and regular.

Amniotic fluid **Adequate** for the gestational age.

FOETAL BIOMETRY

B.P.D. : 46 mm corresponding to 20 weeks 1 days

H.C. : 177 mm corresponding to 20 weeks 2 days

A.C. : 147 mm corresponding to 20 weeks 1 days

F.L. : 32 mm corresponding to 20 weeks 2 days

Estimated fetal weight (EFW): 335 +/- 49 grms.

GA: 20 WEEKS 2 DAYS

EDD according to U/S: 20-01-2024.

Cntd...

PRIME SCAN CENTRE

DIAGNOSTICS & POLY CLINIC

Beside Kadimi Hospital,
Doctor's Colony,
NALGONDA-508 001 (TS)
primediagnosics.nlg@gmail.com
www.primescancentre.com
Ph: 93465 06085, 9705344683

The visualized fetal head cardiac chambers, stomach, urinary bladder, spine, CV junction and extremities are unremarkable at this gestational age.

Cerebellum	- visualized.
Both orbits	- visualized.
Cerebral ventricles	- Visualized.
Fetal face	- visualized.
CV junction	- visualized.
Fetal spine	- visualized.
Sacrum	- visualized.
Four chamber view of heart-	visualized.
Diaphragm	- visualized.
Fetal stomach	- visualized.
Both kidneys	- visualized.
Fetal liver	- visualized.
Urinary bladder	- visualized.
Upper limbs	- visualized.
Lower limbs	- visualized.
Extremities of limbs	- evaluated.
Umbilical cord	- visualized.

No e/o major congenital anomalies detected at this gestational age. However Minor anomalies cannot be ruled out.

IMPRESSION:

1. SINGLE LIVE INTRAUTERINE FETUS OF AVERAGE GESTATIONAL AGE 20 WEEKS 2 DAYS IN BREECH PRESENTATION.

Suggested follow-up scan for progressive anomalies

FOR EXACT EVALUATION OF SUSPECTED FGR SERIAL SCANS ARE HELPFUL.
IN SPITE OF SINCERE SEARCH, ABNORMALITIES CAN BE MISSED DUE TO TECHNICAL FACTORS.
FOR DETECTING MULTIPLE GESTATIONS, EARLY SCANS FROM 10 WEEKS ARE NECESSARY.
DETERMINATION OF FETAL SEX IS ILLEGAL (SECTION ACT 1994).
IN BOH WITH HTN, DOPPLER STUDIES ARE HELPFUL IN EVALUATING VIABILITY.
THIRD TRIMESTER SCAN IS NOT FOR FETAL ANOMALIES.
CARDIAC ANOMALIES CAN NOT BE RULED OUT. SUGGESTED TFFA SCAN FOR CARDIAC EVALUATION.
I HAVE NOT DISCLOSED THE SEX OF THE FETUS TO ANYBODY IN ANY MANNER.

(This is professional opinion, please correlate with other necessary investigation, clinical examination)


DR. CH. PRASHANTH REDDY
MBBS, DMRD
REGD NO: 63302
CONSULTANT RADIOLOGIST

**OUR FACILITIES: CT Scan, Ultrasound, Colour Doppler, Digital X-Ray,
Computerized Laboratory**