

RADIOLOGY REPORT

PT. NAME :	Mrs. PRIYANKA BARESA	AGE/SEX :	30yr/F
REF. BY :	ESIC	DATE :	04.09.2023

NT/NB ULTRASOUND

LMP : 30.05.2023
EDD (LMP) : 05.03.2024
EDD (USG) : 02.03.2024

GA (LMP) : 13 weeks 6day
GA (USG) : 14 weeks 2day

Scan shows single intrauterine gestation sac having single fetus

FETAL CARDIAC ACTIVITY IS PRESENT FHR- 150 bpm

Placenta is developing anteriorly , Grade 0

Parameter	Measurement	Gest. age
CRL	8.38 cm	14 wks 02 days

Cervix is maintained. Internal OS is closed

Bilateral ovaries are normal in size shape and echotexture. No adnexal mass lesion.

Nasal bone present and normal in echogenicity (3.3mm)

Nuchal translucency is within normal limits (2.0 mm)

Ductous venosus shows normal color flow and waveform pattern. No "a" wave reversal.

Bilateral uterine artery show normal waveform pattern. Mean PI : 0.94

IMPRESSION:

- Early intrauterine pregnancy 14 weeks 02 days seen.
- Normal NT/NB scan

DECLARATION OF DOCTOR CONDUCTING ULTRASONOGRAPHY

I Dr. AJAY KR. GAUTAM declare that while conducting ultrasonography of above patient, I have neither detected nor disclosed the sex of her foetus to any body in any manner.

Dr. AJAY KR. GAUTAM
MBBS, MD (R.N.)
(RADIOLOGIST)

This is not an anomaly scan. Owing to technical & biological limitation in case of any error in the study, the doctor signs of no parties cannot be held responsible for claim of damages of any nature and this report is not valid for any medical legal aspect. It must be noted all fetal anomalies can not be detected by USG due to various factors. The only such anomalies are detected by fetal echocardiography.

Dr. Ajay Kumar Gautam
MD (Radiologist)
Reg. No. 140222

• Facility Available •

• CT Scan 128 Slice (Cardiac CT) • Ultrasound 4D • Digital X-Ray • ECG • Echo/Color Doppler • Endoscopy • Colposcopy
• Dialysis • Physiotherapy • Clinical Pathology • Microbiology • Biochemistry • Hematology • Histopathology • Immunology

📍 **CAREER COLLEGE CAMPUS, OPP. DUSHEHARA MAIDAN, GOVINDPURA (BHEL)**
BHOPAL - 462023 ☎ 0755-2488090, 9301099405, 9303700498 Fax : 0755 - 2488390

✉ info@cancerhospital.in / info@careerhospital.in • <https://careerhospital.in/cancerhospital.org.in>



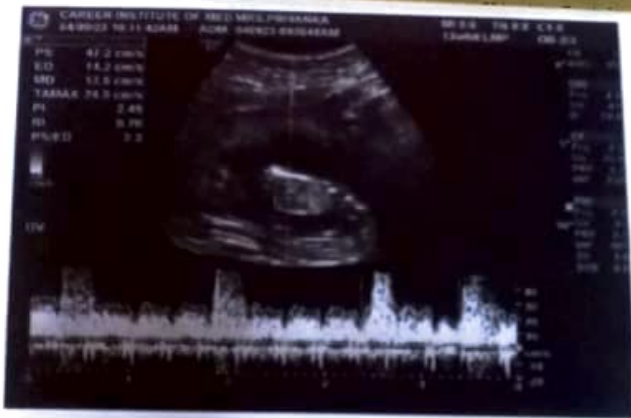

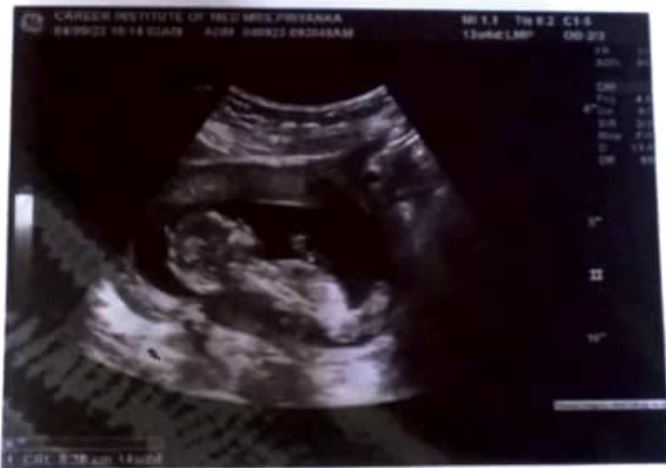

CAREER INSTITUTE OF MED. MRS. PRIYANKA
04/09/23 10:34 AM ADM 040923 093045AM 13umLMP

Exam: LMP LMP: 04/09/23 SEX: FIA: Single EDC: 04/09/24
Fetus: AC: CUA: 14x24cm, 14cm EDC: 04/09/24
Fetus: PFC: PLAC: Ref: Physician: Page: 1/2

B Mode Measurements			
Exam product	W	5.28 cm	5.28
Doppler Measurements			
DO 213			
Time	0.000 s	0.000	Max
HR	150 bpm	150	
Metric			Max
Rt Peak PS	111.0 cm/s	113.0	
Rt Peak ED	38.8 cm/s	38.8	
Rt Peak SD	32.0 cm/s	32.0	
Rt Peak TAMAX	84.3 cm/s	84.3	
Rt Peak PI	1.54	1.54	
Rt Peak RI	0.67	0.67	
Rt Peak PULS	0.2	0.2	
Rt Peak AC	14.2	14.2	Max
Lt Peak PS	10.1	10.1	



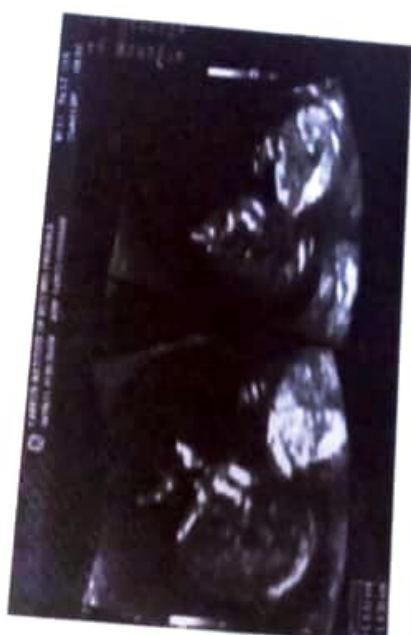

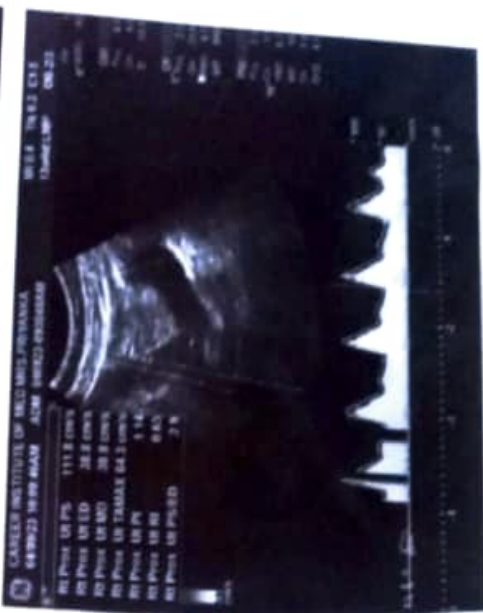

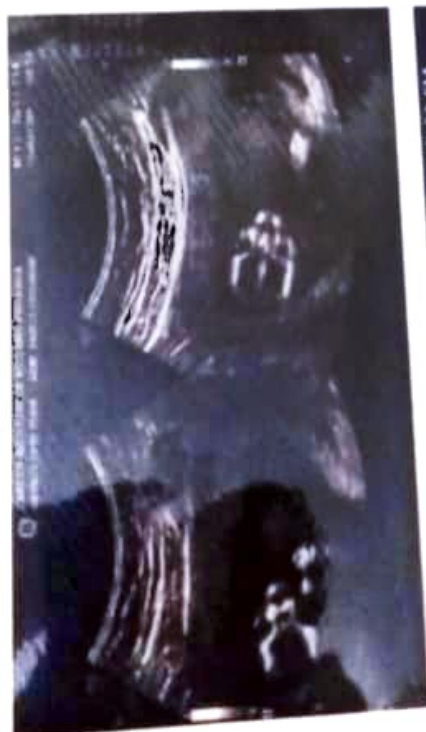

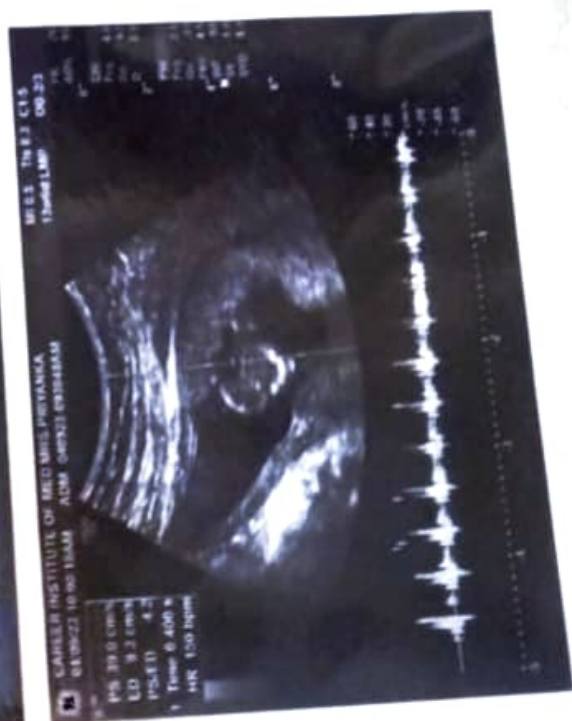

RADIOLOGY REPORT

PT. NAME : Mrs. PRIYANKA BARESA
REF. BY : ESIC

AGE/SEX : 30yr/F
DATE : 04.09.2023

NT/NB ULTRA SOUND

(Transvaginal) (M, done with 7.5 MHz convex transducer)

LMP : 30.05.2023
FDD (LMP) : 05.03.2024
EDD (USG) : 02.03.2024

GA (LMP) : 13 weeks 6day
GA (USG) : 14 weeks 2day

Scan shows single intrauterine gestation sac having single fetus.

FETAL CARDIAC ACTIVITY IS PRESENT FHR- 150 bpm

Placenta is developing anteriorly , Grade 0

Parameter	Measurement	Gest. age
CRL	8.38 cm	14 wks 02 days

Cervix is maintained. Internal OS is closed

Bilateral ovaries are normal in size shape and echotexture. No adnexal mass lesion.

Nasal bone present and normal in echogenicity (3.3mm)

Nuchal translucency is within normal limits : 2.0 mm.

Ductus venosus shows normal color flow and waveform pattern. No "a" wave reversal.

Bilateral uterine artery show normal waveform pattern. Mean PI : 0.94

IMPRESSION:

- **Early intrauterine pregnancy 14 weeks 02 days seen.**
- **Normal NT/NB scan**

DECLARATION OF DOCTOR CONDUCTING ULTRASONOGRAPHY

(Dr. AJAY KR. GAUTAM) declare that while conducting ultrasonography of above patient, I have neither detected nor disclosed the sex of her foetus to any body in any manner.

Dr. AJAY KR. GAUTAM
MBBS, MD (R.N. 16773)
(RADIOLOGIST)

This is not an anomaly scan. Owing to technical & biological limitation in case of any error in the study, the doctor/patient or its partners cannot be held responsible for claim of damages of any nature and this report is not valid for any medical/legal aspect. It must be noted all fetal anomalies can not be detected by USG due to various factors. The above vascular abnormalities are detected by fetal in loco only.

Dr. Ajay Kumar Gautam
MD (Radiologist)
Reg. No. 16773

• Facility Available •

• CT Scan 128 Slice (Cardiac CT) • Ultrasound 4D • Digital X-Ray • ECG • Echo/Color Doppler • MRI • Colonoscopy • Colposcopy • Dialysis • Physiotherapy • Clinical Pathology • Microbiology • Biochemistry • Hematology • Histopathology • Immunology

• CAREER COLLEGE CAMPUS, OPP. DUSHEHARA MAIDAN, GOVINDPURA (BHEL)

BHOPAL - 462023 ☎ 0755-2488090, 9301099405, 9303700498 Fax : 0755 - 2488390

✉ Info@cancerhospital.in / Info@careerhospital.in • https://careerhospital.in / cancerhospital.org.in