



త్రివేణి హాస్పిటల్

TRIVENI HOSPITAL

గోనలూర్ హాస్పిటల్ గేటు ఎదురుగా, డాక్టర్స్ కాలనీ, నల్లగొండ.



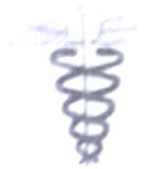

Dr. G. TRIVENI

M.B.B.S., M.S. (Obgy.)

Obstetrician & Gynaecologist

Infertility Specialist

Regd No 52814

మహిళా ఆరోగ్య సంరక్షణ కేంద్రం
జననం, పుష్కరికం, పిండం, పిల్లల ఆరోగ్యం

Cell: 7569550452, 6302900950

89: 24441450

డా॥ జి. త్రివేణి

M.B.B.S., M.S. (Obgy.)

జననం, పుష్కరికం, పిండం, పిల్లల ఆరోగ్యం

Regd No 52814

Pt's Name Hemalatha W/o Dilip Bhaskar Mylapragada Age 21 Sex F

GPLAD

3 LMP

Date: 12/7/23

Valid Upto: 26/9/23

Wt 52 kg

Temp (N)

PR 78 mt

BP 110/80 mm/Hg

Heart: S1S2

Lungs: (N)

C/O Cough
& Nausea

O/E GC: Fair

Active

218 gms

PA-SOFT

Nausea

Present Bwky

LMP 6/06/2023

EDD 13/03/24

S.EDD 21/3/24

ML 4 months
Consanguinity: Yes/No

Menstrual Periods
Reg/Irregular: Gday

I-E-P-P

TSH (N)

DMT (N)

HTN (N)

Blood transf: (N)

Adv

UPT - positive

1. T. Parv

1-150

2. T. Optigut

+15

3. T. Foline

1

4. T. Conular

1

Adv
ANC &
TSH profile
DM. Under
2. 771CC/M

Aparna Hospital Scan Centre

Beside Greenland Hospital, Doctors Lane, Anaparthi Colony, Narasimha

Aoola Aparna Reddy
Reg No: 51278

98682 734555

సామంతం సెంటర్

గర్భిణి అధ్యయనం కోసం ఇది ఉత్తమ స్థానం.

డా. రామారావు రెడ్డి
Reg No: 51278

PATIENT NAME: HEMA LATHA AGE: 21 Y/F DATE: 12/09/2024
REF BY DR: TRIVENT MS OBG

EARLY OBG SCAN WITH NT

Uterus bulky with single regular gestational sac
Yolk sac present
Fetal pole present
Fetal movements present
Fetal cardiac activity present FHR: 156 BPM

Placenta anterior grade 0 lower segment

CRL	6.18 cm	12 weeks 5 days
LDD	21/01/2024	
NT	0.80 mm	(within normal limits)
Nasal bone	0.17 cm	
CX	3.0 cm	

Visualised fetal parts appear normal

Ductus venous doppler show normal forward wave form with spectral pattern without reversal.

Tricuspid shows normal forward flow no regurgitation

Both uterine arteries show normal colour flow & spectral pattern.
E/o end diastolic notches seen? physiological

Impression : Early gestation of 12 weeks 5 days gestational age with normal NT and normal DV,TV, Uterine arteries spectral forms

advised double marker

DR. RAPARNA
RADIOLOGIST

I Dr. RAPARNA declare that while conducting USG on HEMA LATHA 21 Y/F I have neither detected nor disclosed the sex of the fetus to anybody in any manner. Note: all anomalies cannot be ruled out by ultra sound, since assessment of fetal anomalies depends on fetal position, liquor volume and period of gestation at the time of scan. USG has its own limitation.

Note : Please correlate clinically. Thanks for referral.
The science of the radiological diagnosis is based on the interpretation of various shadows produced by both normal & abnormal tissue. Dissimilar diverse diseases produce similar shadows, hence this report is not confirmation for the diagnosis and only represents part of professional opinion in some of the various possibilities and number of variables known & unknown does exist.

Your trust is our motivation

మంచి మనసుతో ఆలోచించండి - మన బోధక రూపం మనసులోని బీజం.