

NAME : SANJUKTA GOGOI
AGE/GENDER : 32 YRS/FEMALE
PROCEDURE : USG PREGNANCY(NT SCAN)

REPORT DATE:14-09-2023
REFERRED BY: IRA BISWAS

USG PREGNANCY(NT SCAN)

Uterus is bulky and shows well formed gestational sac in the fundal uterine cavity.

Normal embryo noted. Visible cardiac pulsation noted(FHR 161bpm).

Placental plate is formed posteriorly.

Cervix length normal.

Os is free.

Choriodecidual reaction is normal.

GS measures 80mm.

CRL measures 77mm , corresponding 14 Weeks of gestational age.

Nuchal traslucency (NT)is 1.4mm(N <2.5mm)

SOMATIC SIZE BY LMP=13 WEEKS 2 DAY.	EDD BY LMP=13.06.2023
SOMATIC SIZE BY USG= 14 WEEKS	EDD BY USG=19.03.2023

Ovaries are normal in size and echotexture.

**IMPRESSION : SINGLE LIVE INTRAUTERINE PREGNANCY CORRESPONDING TO
14 WEEKS OF GESTATIONAL AGE WITH NORMAL NUCHAL TRANLUCENCY.**



Dr Tania Das
Consultant (DNB Radiodiagnosis)



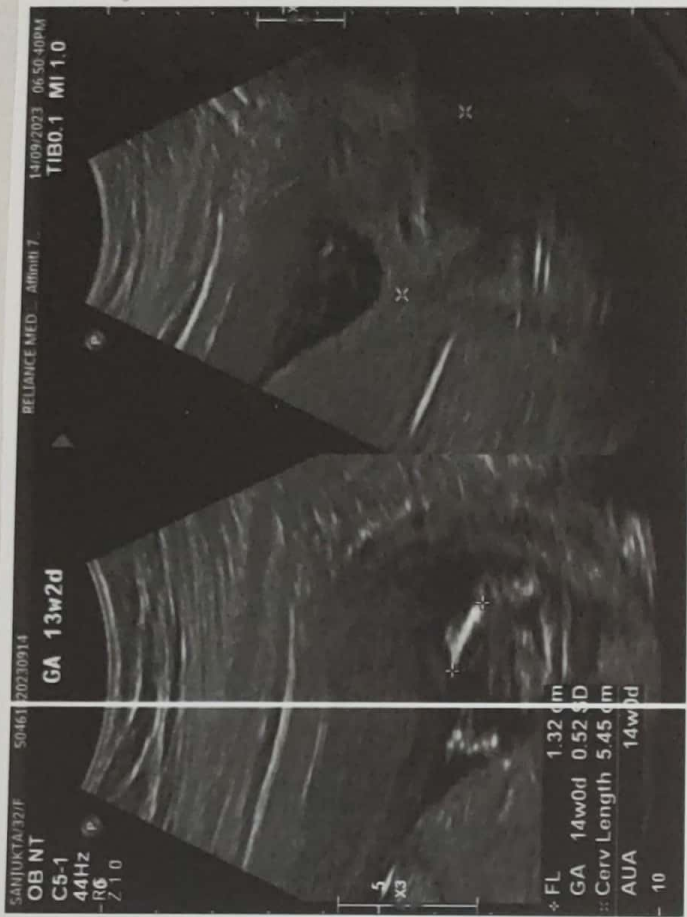

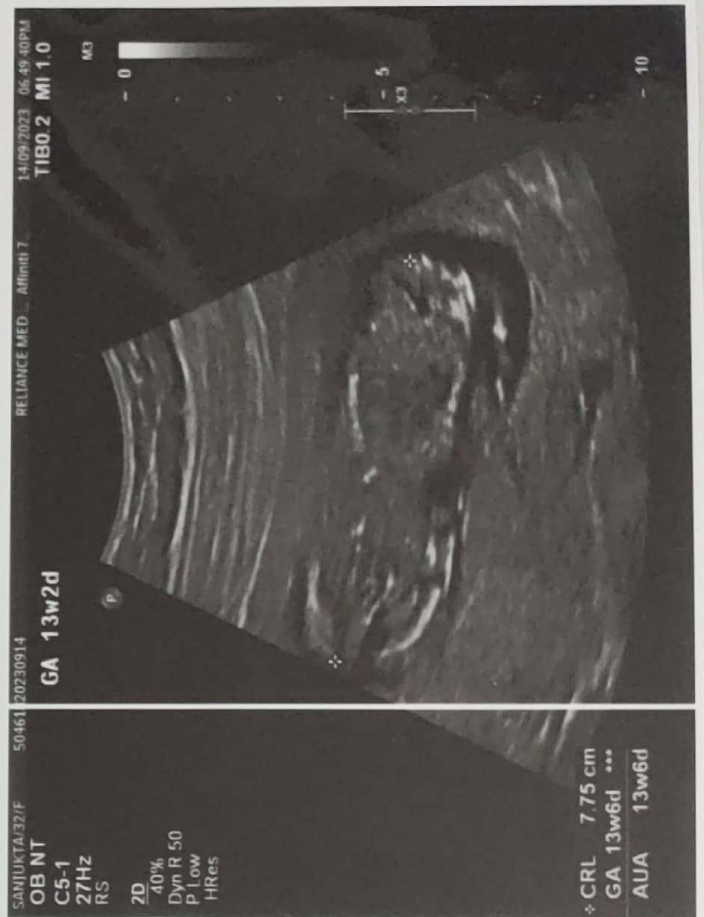

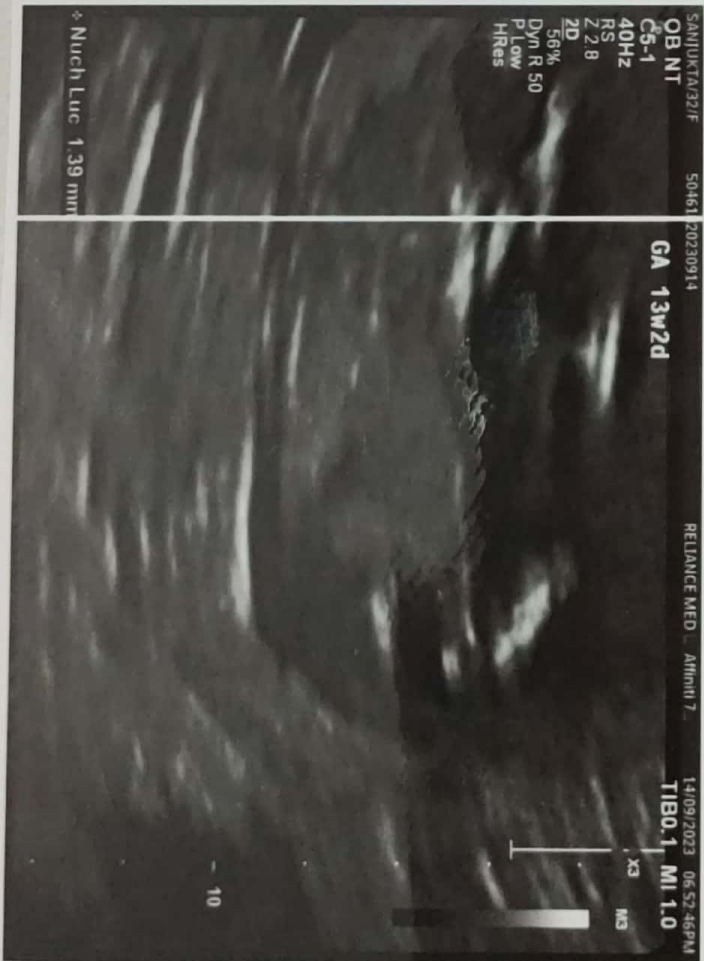

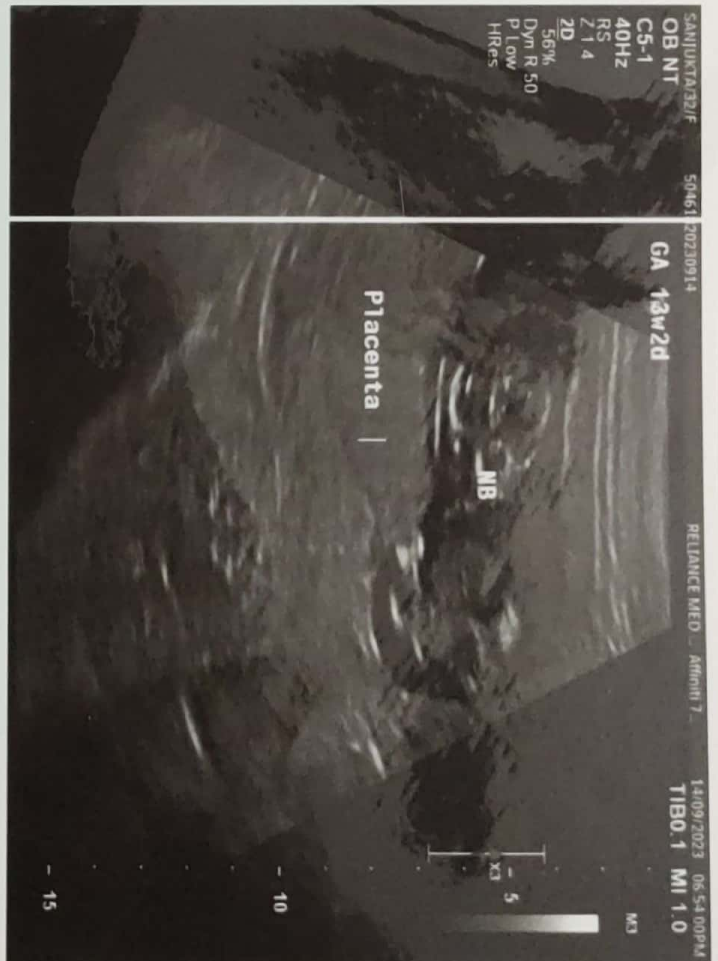

Patient Demographics							
Patient ID: SANJUKTA/32/F	Study Date: 14/09/2023						
DOB: 5046120230914	Age: Accession #: Alt ID:						
Institution: RELIANCE MEDICAL	Gender:						
OB: Summary							
MIA: 13w0d	EDD(MD): 14/03/2024						
GA(MP): 13w2d	EDD(MP): 14/03/2024						
LMP: 13/06/2023	Fetuses Count: 1						
ETD: 13/03/2024 (c)							
OB: Measurements and Calculations							
Fetal Measurements							
Fetal Biometry and Growth							
	CR	GA	Range	Author	Percentile	SD	Growth Author
CR	1.75 cm	13w0d		Hadlock	***	***	Shinozuka
Mean Sac Diam	7.96 cm	***	(***)	Nyberg			
Sac Diam1	10.05 cm						
Sac Diam2	5.85 cm						
Sac Diam3	7.87 cm						
Head Circ	1.39 cm						
FL	1.32 cm	13w0d	(-/- 13w0d)	Hadlock	70%	852	Hadlock
SANJUKTA/32/F 5046120230914 14/09/2023 Created: 06:55PM 14/09/2023 1/2							

