

दर्डा हॉस्पिटल

NMC Reg. No.-849

डॉ. आर.एच. दर्डा

MBBS, EX. TALUKA HEALTH OFFICER

फिजीशियन अँड सर्जन

Regd. No. 68007

समय : सुबह ११ से ३, शाम ७ से १०



रविवार समय : सुबह ११ से २

डॉ. अनिता आर. दर्डा

MBBS, DGO (ICMCH)

प्रसूती व स्त्री रोग तज्ञ

Regd. No. 74888

समय : सुबह १२ से ३, शाम ७ से ९

8999797908

हॉस्पिटल : इतवारा स्टेशन रोड, बिनाकी, नागपूर - ४४००१७

24/11

Ashwini Dharwadkar
age- 26 / female

Adv

double marker Acl.



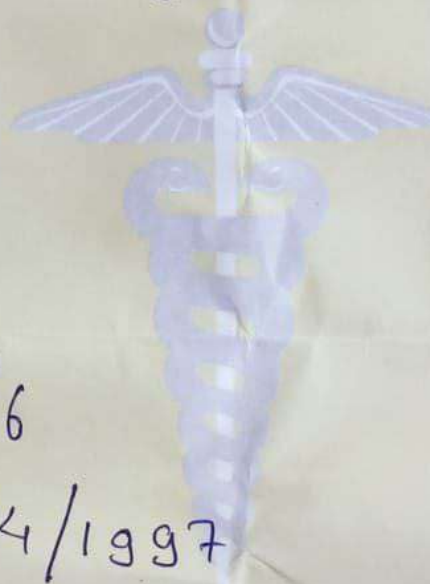

L.M.P - 22/6

D.O.B - 30/4/1997

weight - 50.2

Height - 5

Phone No - 9284548937

Signature

Dr. Anita R. Darda

M.B.B.S., DGO

Gynaecologist

Regd. No. 74888

उपलब्ध सुविधाएँ

- शासनमान्य गर्भपात केंद्र
- सुसज्जित ऑपरेशन कक्ष
- रक्तचाप, शुगर तपासणी
- कुटुंबकल्याण शल्यक्रिया केंद्र
- फिटल मॉनीटर
- लेप्रोस्कोपीक शल्यक्रिया
- बंधत्व निवारण केंद्र
- ई.सी.जी.
- हड्डी के ऑपरेशन कि सुविधा
- प्रसूती सुविधा
- नेब्युलायझर
- ए.सी. रुम, स्पेशल रुम व जनरल रुम

- हर्निया, हायड्रोसील, अपेन्डीक्स, पाईल्स,
- भगंदर व सभी प्रकार के ऑपरेशन कि सुविधा
- चमडी के रोग का चर्म रोग तज्ञ द्वारा ईलाज

सोनोग्राफी केन्द्र

SONOLINE (M) 9881725969
BHAWATKAR DIAGNOSTIC CENTRE

Dr. Mrs. Manisha Bhawatkar
M.B.B.S., D.M.R.E (FMF 203671)
(Mumbai)
Reg No 1025/03/2003 Consultant in FETAL MEDICINE
& RADIOLOGIST Certified fellow SCHOLAR MD, INDIA.
101, Karamsheel Heights, Infront of Maharashtra Emporium, Dr Ambedkar Marg, Indora Square, Nagpur (Ph 2644809)

Dr. Ashish Bhawatkar
M.B.B.S. D.M.R.D. (FMF 203670)
(Govt. medical college, Nagpur)
Reg. No. 083558 Consultant in FETAL MEDICINE
RADIOLOGIST Certified fellow SCHOLAR MD, INDIA.
101, Karamsheel Heights, Infront of Maharashtra Emporium, Dr Ambedkar Marg, Indora Square, Nagpur (Ph 2644809)

Patient name Mrs. ASHWINI DHARMIK
Patient ID 21092023132838
Referred by Dr. ANITA DARDA MBBS DGO
LMP date 22/06/2023, LMP EDD: 28/03/2024[13W]

Age/Sex 26 Years / Female
Visit no 1
Visit date 21/09/2023

OB - First Trimester Scan Report

Indication(s)

NT SCAN

Real time B-mode ultrasonography of gravid uterus done.

Route: Transabdominal

Single intrauterine gestation

Maternal

INTERNAL OS CLOSED

Right Uterine	0.92	●—+ (4%)
Left Uterine	1	●—+ (4%)
Mean PI	0.96	●—+ (4%)

Fetus

Survey

Placenta	: Posterior
Liquor	: Adequate
Umbilical cord	: Three vessel cord seen
Fetal activity	: Fetal activity present
Cardiac activity	: Cardiac activity present Fetal heart rate - 148 bpm

Biometry (mm)

CRL	77.2, 13W 5D	—+● (81%)
BPD	24.3, 14W	—+● (80%)
HC	92.4, 14W 1D	—+● (78%)
AC	71.1, 13W 5D	—+● (75%)
FL	13.1, 13W 6D	—+● (69%)

Mrs. ASHWINI DHARMIK / 21092023132838 / 21/09/2023 / Visit No 1

Fetal doppler

Ductus Venosus PI 0.85 —●— (48%)

Aneuploidy Markers (mm)

Nasal Bone 3.2 —●— (53%)

Present

NT 1.46 —●— (11%)

Normal

Ductus Venosus Normal flow

Tricuspid No TR
Regurgitation

Fetal Anatomy

Intracranial structure appeared normal. Midline falx seen .

Both lateral ventricle appeared normal..

No identifiable lesion seen .

Neck appeared normal.

Foetal spine, appears normal

No evidence of cleft /palate seen

No evidence of significant open neural tube defect seen.

Foetal face seen in coronal and profile views.

Both orbits nose and mouth appeared normal.

Both lungs seen. No evidence of pleuropericardial effusion seen.

No evidence of SOL in thorax .

Normal cardiac situs .Four chambers ,three vessels view normal. .Overall heart appeared normal . Ca
situs normal.

Abdominal situs appeared normal.

Normal insertion of three vessel cord seen.

Stomach and bowel appeared normal .

Both foetal kidneys and urinary bladder appeared normal.

Mrs. ASHWINI DHARMIK / 21092023132838 / 21/09/2023 / Visit No 1

All four limbs overall appeared normal.
No evidence of club foot noted.

No obvious congenital anomaly noted as per this scan.

Impression

INTRAUTERINE GESTATION CORRESPONDING TO A GESTATIONAL AGE OF 13 WEEKS
GESTATIONAL AGE ASSIGNED AS PER LMP
EDD 28-03-2024 is assigned as per LMP

Preeclampsia risk from history only

< 37weeks : 1 in 103

Preeclampsia risk from history plus MAP, UTPI

< 37weeks : 1 in 476 (low risk) Cutoff is 1 in 150

Suggested to incorporate this new PE risk with serum PAPP A to derive the final risk for Preeclampsia/FGF

First trimester screening for Downs

Maternal age risk 1 in 1253

Fetus Risk estimate - NT Risk estimate - NT +

Markers name

NB

1 in 24569

Nasal Bone Present

Disclaimer

I DR. MANISHA BHAWATKAR NEITHER DETECT NOR DISCLOSED THE SEX OF THE FOETUS TO THE PATIENT OR RELATIVE IN ANY MANNER.

Dr. MANISHA BHAWATKAR

DMRE, FMF (U.K) CERTIFIED FELLOW SCHOLAR MD. (203671)
CONSULTANT FETAL MEDICINE EXPERT & RADIOLOGIST.

Risk assessment

Risk for preeclampsia

Report date 21-09-2023

Examination date 21-09-2023

Gestational age 13⁺⁵ weeks

Maternal characteristics

Age in years 26.4

Height in cm 152

Weight in kg 51

Racial origin South Asian

Smoking during pregnancy No

Family history of preeclampsia No

Method of conception Spontaneous

Singleton or twins Singleton

Medical history

Chronic hypertension No

Diabetes type I No

Diabetes type II No

Systemic lupus erythematosus No

Anti-phospholipid syndrome No

Obstetric history

Parity Nulliparous

Biophysical measurements

Mean arterial pressure 84 mmHg (1.026 MoM)

Uterine artery PI 1.0 (0.608 MoM)

Measurement date 21-09-2023

Preeclampsia risk from history only

< 37 weeks: 1 in 103

Preeclampsia risk from history plus MAP, UTPI

< 37 weeks: 1 in 476

27/9/23