



SIDDHIVINAYAK

ULTRASOUND RESEARCH CENTER

WHOLE BODY ULTRASONOGRAPHY & COLOUR DOPPLER

www.surcindia.in

Member :

aium
Association for medical ultrasound
AMERICAN INSTITUTE OF ULTRASOUND IN MEDICINE

American Institute
of Ultrasound in
Medicine.



The International Society
of Ultrasound in Obstetrics
and Gynecology.

ESIR
European Society of Radiology

Dr. Satish K. Pawar
MBBS, DMRD.
PG Dip. MSK US, UCAM, Spain.
Radiologist & Sonologist

Name	Mrs Asma Ayaz Shaikh	Age	28 Years
Patient ID	SURC/189/2023-2024/493	Gender	FEMALE
Ref By	Dr. Kokare Rajesh MBBS, DGO DFP	Date	18/09/2023

OBSTETRIC ULTRASONOGRAPHY - NT SCAN

LMP : 12/06/2023	G A: 14 weeks 0 days	EDD : 18/03/2024
------------------	----------------------	------------------

Survey

Gravid uterus reveals a single intra-uterine fetus in changing lie. Fetal cardiac activity is normal. Placenta is fundoposterior. Cervical length is 3.82 cm. Internal os is closed. Amniotic fluid volume is adequate.

Calvarium, midline falx, aqueduct of sylvius, cisterna magna and both choroid plexus visualised. Facial profile, nasal bone, vomeropalatine junction, retronasal triangle and mandibular gap visualised.

Nuchal translucency (1.27 mm), internal translucency (1.8 mm) is normal. Both lungs, Stomach bubble, Both kidneys, bladder and spine visualized. Both upper and lower limbs visualised. Umbilical cord and cord insertion visualised. Fetal heart shows normal situs, size, shape, four sized chambers and three vessel view.

Biometry

Parameter	Value	GA	Percentile	Chart
CRL	7.86 cm	13 W 6 D	44.1	
BPD	2.80 cm	15 W 0 D	84.7	
HC	10.35 cm	14 W 6 D	75.5	
AC	7.35 cm	13 W 6 D	52.0	
FL	1.30 cm	13 W 6 D	36.7	
Fetal Weight	87 g	+/- 12 gms		
Gestational age by USG	13 weeks 6 days			
Expected date of delivery	18/03/2024			

Doppler

Colour Doppler of both uterine arteries and Ductus venosus is normal. Mean uterine artery PI is within normal limits.

Impression : Single live intrauterine fetus of 13 Weeks 6 Days.

I, Dr. Satish K Pawar declare that while conducting ultrasonography/image scanning on Mrs Asma Ayaz Shaikh have neither detected nor disclosed the sex of her fetus to anybody in any manner. Please note that all anomalies cannot be detected all the times due to various technical and circumstantial reasons like gestation period, foetal position, quantity of liquor etc.

Dr. Satish K Pawar MBBS, DMRD (75837)



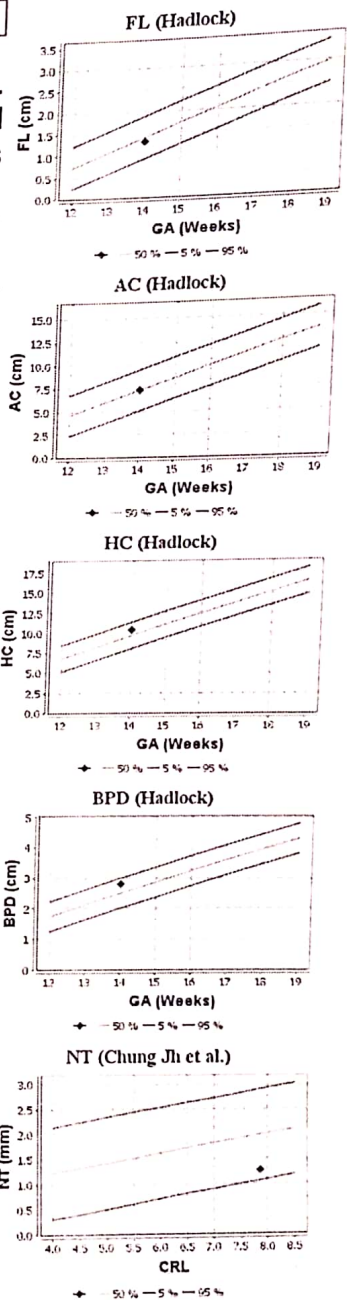

Powered By Omniview

48-50, Sunshine Plaza, Sai Ganesh Nagar, Bhigwan Road, Baramati - 413 102.
Ph.: (02112) 226088, Mob.: 9022478384. Email : satish.pawar@yahoo.com

SIDDHIVINAYAK ULTRASOUND RESEARCH CENTER



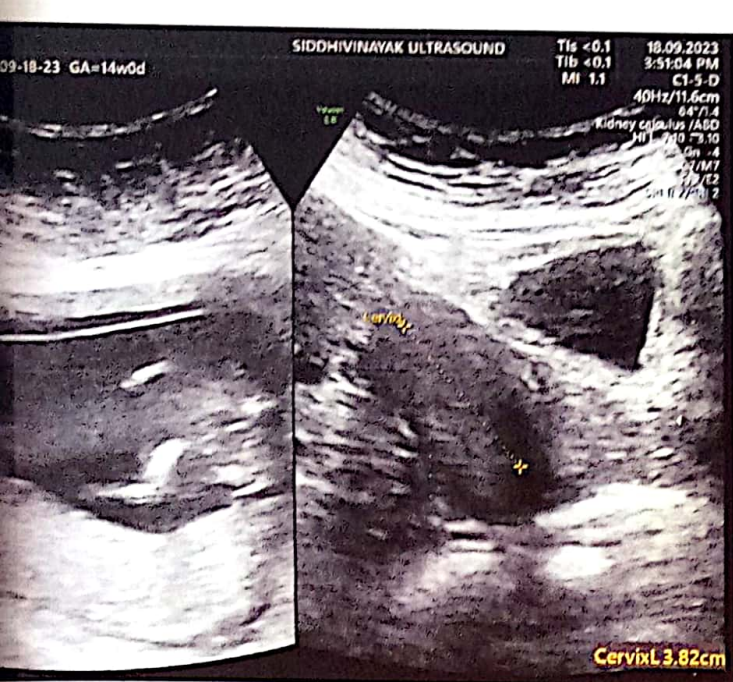

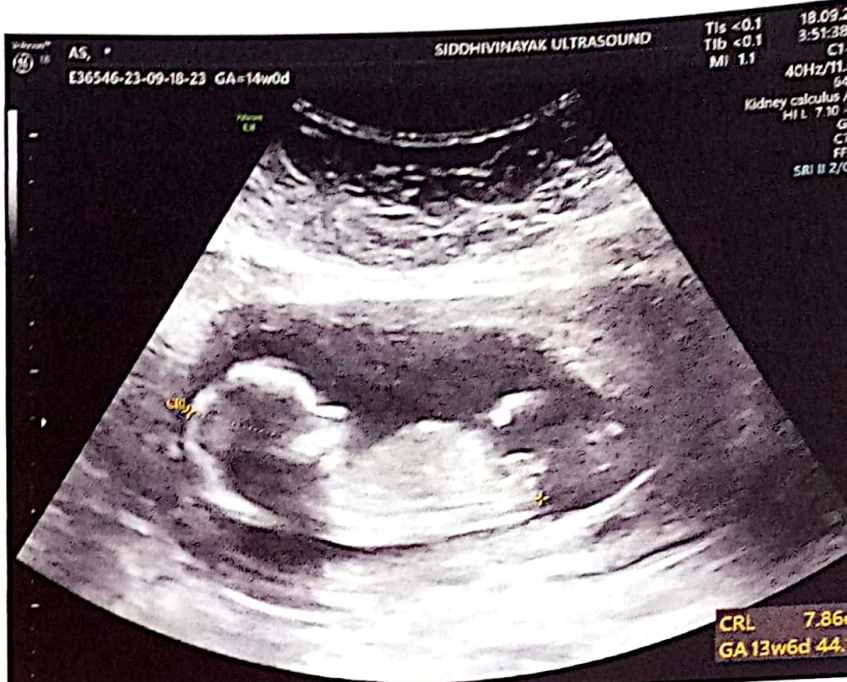

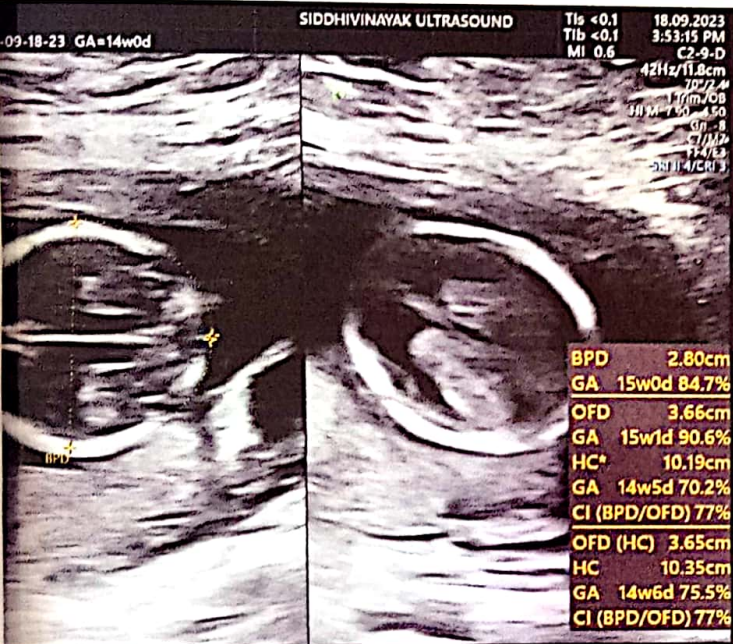

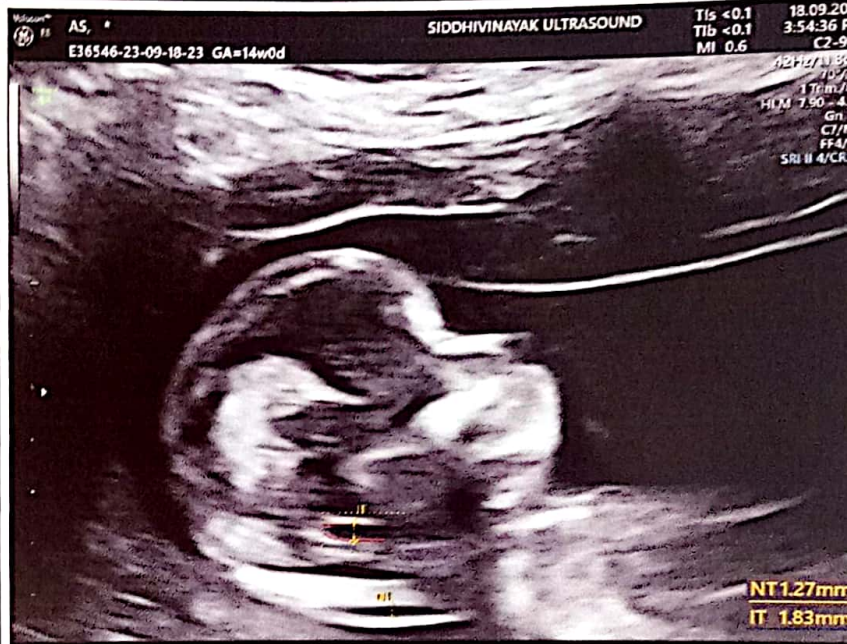

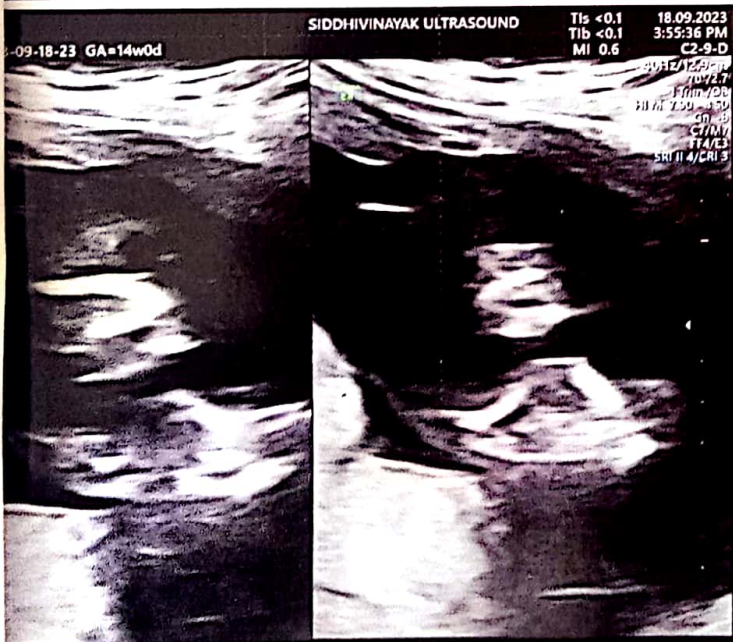

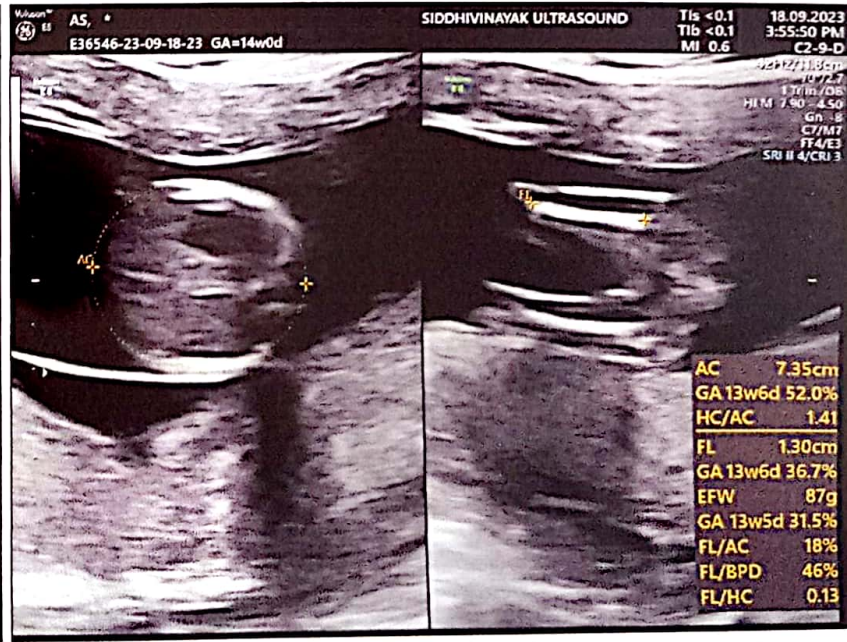

SIDDHIVINAYAK ULTRASOUND RESEARCH CENTER

