



**ASHA NIKETAN MULTISPECIALITY HOSPITAL**  
E-6, ARERA COLONY, BHOPAL- 462016 (M.P.)



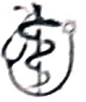

Patient's Name: SNEHA PANJWANI U.S.G.NO:604/2023 L.M.P: 21.07.2023

Referred by: DR. SHOBHA MATHEW DATE: 24.10.2023

**SONOGRAPHY OF GRAVID UTERUS – G.A.BY LMP: 13.4 WEEKS**

There is a single live fetus seen in the uterine cavity.

CRL measures 72.1mm corresponding to 13 weeks 3 days of gestational age

Fetal heartbeats are seen and recorded on Doppler. Fetal heart rate is 156beats/min

Cervix measures 3.5 cms. Os is closed.

Both ovaries are normal in size shape and echo texture.

No fluid in cul de sac.

All four limbs are visualized.

Nuchal translucency is normal (1.5 mm).

Nasal bone seen.

**EDD BY LMP IS: 26.04.2024**

**EDD BY USG IS: 27.04.2024**

**IMPRESSION : SINGLE LIVE FETUS IN UTERINE CAVITY ESTIMATED FETAL  
GESTATION IS 13 WEEKS + 3 DAYS +/- 1 WEEK.**

**DOCTORS DECLARATION I SOLEMNLY DECLARE THAT I HAVE NOT DISCLOSED THE SEX OF BABY TO THE ATTENDANTS OR  
THE PATIENT**

It must be noted that detailed fetal anatomy may not be visible due to technical difficulties due to fetal position fetal movement's tissue echogenicity etc therefore all fetal abnormalities may not be detected. In special cases targated scan with Doppler is indicated.

**Dr.SHOBHA MATHEW**  
**MS. (OBS & GYANE)**  
**Reg.No. m.p.-15011**

Ph : 2563546

# ASHA NIKETAN HOSPITAL

E-6, Arera Colony, Bhopal - 462 016 (M.P)

Sneha Panchwar

24/10/23

Sneha Panchwar

3209/21

3150

3541R

Double marker

HCV

VORL

RBS

RFT

DB

Wght

Hght

m.vu

81