

ERNI
08/08/23



- 9 AUG 2023

Review aft
① mt

Ask
USG NT Scan 12 SEP
+
Double mark test-

Bp 110/70
wt 51.4 kg
PIA - Soft

H/O Amen 2 mth 5 day

Rest
R₀

Syp Totalen 3756 x HD
y (v) z

TAB NP IN 180 x 3 day

6 OCT 2023

कृपया 30 दिन बाद
अगल दिनांक

Bp - 110/60
wt 51.4

H/O Amen 4 mth 2 day
C/-

Ask

- USG
+

- Quadruple marker
test.

- T3 T4 TSH

PI Aut - 16 WHP

ENS (P)

R₀

T₁ Received 12 Sep

- TAB - NANO Calcium Daily
x mth

- TAB - RARICAP Daily x mth

q/m

Patient
D
Name
Birth Date
Gender

06102023-033020PM
AARTI

Exam

Accession #
Exam Date
Description
Operator

06-10



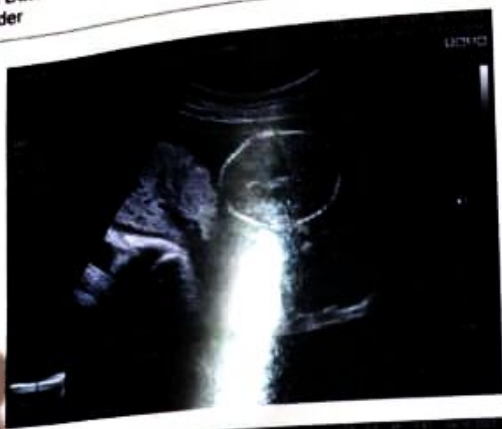

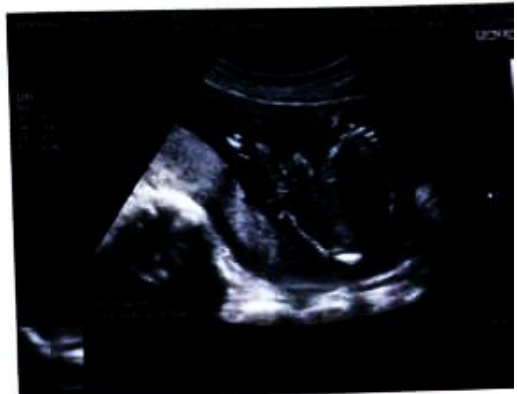

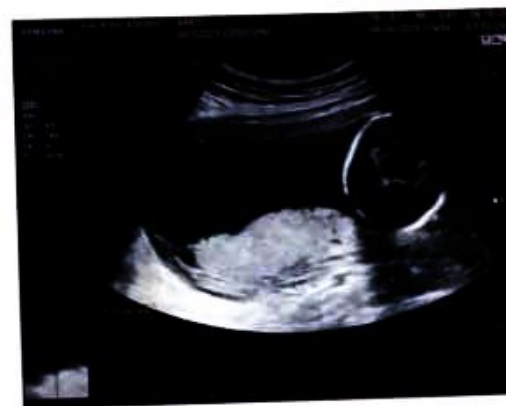

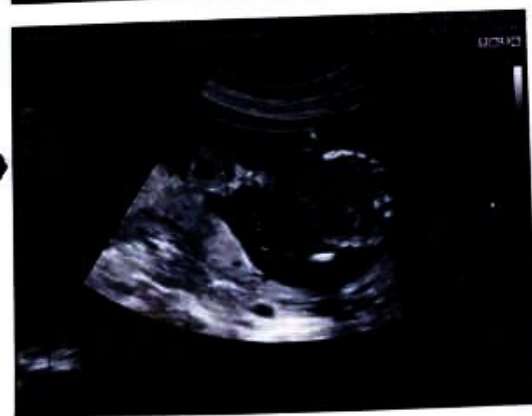

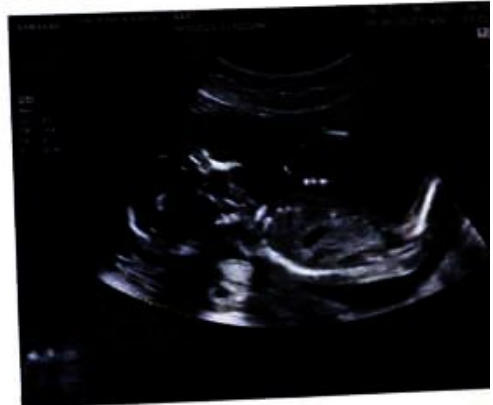

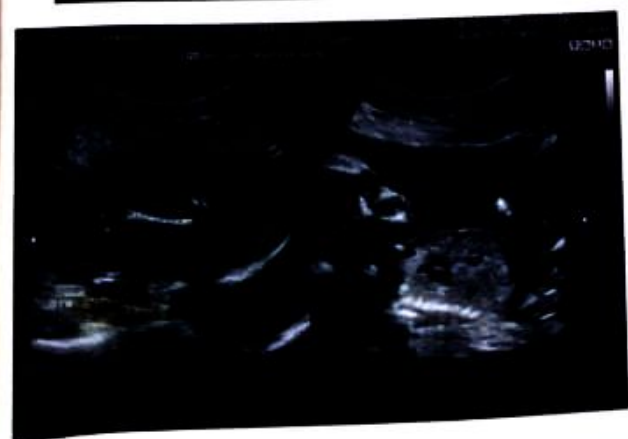

अंकुर नर्सिंग होम एवं प्रसूति गृह

104-105 प्रिंस कालोनी, नानक टेकरी, भोपाल

UHID : 49197
 NAME : MRS. AARTI PATEL W/O MR. ANIL PATEL
 AGE/SEX : 26/F
 DATE : 06/10/2023
 REF BY : DR MAMTA GUPTA, MBBS , DGO

ANC SONOGRAPHY REPORT

FOETUS : Single
 POSITION : Breech Presentation
 CARDIAC ACTIVITY : Regular
 MOVEMENTS : Regular
 AMNIOTIC FLUID : Adequate
 PLACENTA : Posterior Grade I Maturity

FOETAL MEASUREMENTS.

BPD	38	MM	17	WKS	5	DAYS
HC	139	MM	17	WKS	3	DAYS
AC	123	MM	18	WKS	0	DAYS
FL	25	MM	17	WKS	4	DAYS
HL	25	MM	17	WKS	6	DAYS

FOETAL WEIGHT : 214-GMS EDD : 10.03.2024

INTERNAL OS : Closed

INFERENCE : Single Live Intrauterine Gestation
 17 Weeks 05 Days
 Breech Presentation

DECLARATION OF DOCTOR :

I Dr. AKBAR ALI declare that while conducting sonography scanning on MRS. AARTI PATEL W/O MR. ANIL PATEL. I have neither detected nor disclosed the sex of fetus to any body in any manner.

DR. AKBAR ALI, MD (RADIOLOGICAL DIAGNOSIS) MCR No : 2868