

डॉ. शिल्पा डोडानी

M.B.B.S., D.G.O.

Reg. No. MP 6669

प्रसूति स्त्री रोग एवं बांझपन विशेषज्ञ

IVF Specialist

Fellow Minimal Access Surgery Gynaecology

MHS Nasik

P & Post Natal Instructor (D.S.W. America)

Executive Member FOGSI

Certified Indian Menopause Practitioner

www.drshilpadodani.com

Name : MRS. SABIHA ATIF KHAN (27y, F)

Phone : 9977994488

ID : 12202

Address : Karond

For Online Consultation
App Doctor Code - HPLX88253

Healthplix

कैसे अब डॉक्टर से
लॉकडाउन में भी मिले
अभी बुक करें
Healthplix app से
डॉक्टर के साथ अपॉइंटमेंट।

DR. SHILPA DODANI

ऑनलाइन कंसल्टेशन
के लिए उपलब्ध है।

अभी बुकिंग करें
और पुनः अपना समय



ऑनलाइन परामर्श कैसे करें ?
Doc Code : HPLX88253

1. समय और दिनांक चुनें
2. ऑनलाइन बुकेशन करें
3. अपने डॉक्टर से फोन पर परामर्श लें

इशकृपा फर्टिलिटी एण्डोस्कोपी एण्ड IVF सेन्टर

104, 105, मोतिया तालाब, जी.पी.ओ. के पास, मोरणा

Nursing Home Reg. No. NH/6473/DEC/2017

For Appointment Please Contact :

0755 - 2730607, 4057847, 2643000

परामर्श समय (क्लीनिक)

प्रतिदिन दोपहर 12 बजे से शाम 7 बजे तक

(Sunday Open : 12 to 3.00 After Appointment Only)

Date : 10-Oct-2023

#Visit : 2

BP 120 / 60 mmHg Pulse 100 bpm Height 152 cm Weight 54 kg BMI 23.37 Kg/m² Blood Group B-VE GA 9W3D SPO2 98 %

LMP:- 02/08/2023 REGULAR 4-5 DAYS/28-30 DAYS

GPAL: MARRIED 2017

G2P1L1

1- M 3 Y FTND BABY- B+VE [DIG] RECEIVED ANTID

2- P-P

Complaints: ANC CHECK UP, GETTING OPERATED FOR CATARACT FOR TUBERCULOUS UVEITIS

Diagnosis:

- TUBERCULOUS UVEITIS

Rx

Medicine	Dosage	Timing - Freq. - Duration
1) FOL DHA CAP	1 - 0 - 0	After Breakfast - Daily - 30 Days
2) FOCAL CZ CAP	1 - 0 - 1	After Food - Daily - 30 Days
3) MACPROT POWDER KESAR	2 - 0 - 2	After Food - Daily - 30 Days
4) NOVOM TAB	1 - 0 - 1	Before Food - Daily - 40 Days
5) VITAL Z 140GM POWDER	1 - 1 - 1	Before Food - Daily - 45 Days
6) REOIL		Daily - 30 Days
Note : FOR LOCAL APPLICATION		
7) FULLYTE 3R SACHETS	1 - 0 - 1	After Food - Daily - 10 Days

Advice:

INFUSIONS D5 DNS INJ MVI HALF IN EACH, INJ ACILOC INJ EMESET

Next Visit : 30-Oct-2023 - Monday

Dr. Shilpa Dodani
Reg No. MP 6669

Powered by HealthPlix EMR - www.healthplix.com

vivo X50 5G

Nov 07 2023 22:33

मोनोंवाकी, पैरॉलोजी, समस्त सर्जरी एवं प्रसूति संबंधित ऑपरेशन की सुविधाएँ, बांझपन का इलाज, IVF टेस्ट ट्यूब बेबी, आई.यू.आई. गर्भवती स्त्री एवं बच्चों का टीकाकरण, लेप्टोस्पायरोसिस एवं हिस्टोप्लाज्मा (दूरबीन से जांच एवं ऑपरेशन) गर्भवती महिलाओं हेतु विशेष एक्सप्रेसआईज एवं परिवार नियोजन संबंधित जानकारी, कॉल्पोस्कोपी, हिस्टोसायटोलॉजी

ईशकृपा फर्टिलिटी एण्डोस्कोपी एण्ड IVF सेन्टर

Obstetrics Report

Page 1/1

ISHKRIPA FERTILITY ENDOSCO

Patient / Exam Information

Name KHAN, SAHIBA ARIF
Patient ID VS8809449-23-11-07-16
Age 27
Sex Female

Gravida 2
Para 1
AB
Ectopic
Fetus 1

Date of Exam: 07.11.2023

LMP 02.08.2023

EDD(LMP)

08.05.2024

GA(LMP)

13w6d

GA(AUA) 12w6d

EDD(AUA) 15.05.2024

Perf. Phys.

DR. SHILPA DODANI

Ref. Phys.

Dr Shilpa dodani

Sonographer

DR. SHILPA DODANI

Comment

2D Measurements	AUA	Value	m1	m2	m3	Meth.	GP	GA
CRL (Hadlock)	☒	6.52 cm	6.52			avg.	5.3%	12w6d
NT		0.80 mm	0.80			avg.		

Doppler Measurements	Value	m1	m2	m3	m4	m5	m6	Meth.
----------------------	-------	----	----	----	----	----	----	-------

Fetal Heart Rate

Ventricular FHR

159 bpm

159

avg.

Comment

Single live fetus with in uterine cavity.

CRL : 6.53cm = 12w6d

CHORIONIC FRONDOSUM : Posterior low lying grade 1 NASAL BONE SEEN

FHR : 159 bpm

AMNIOTIC FLUID : Adequate

INTERNAL OS : Closed

OPINION : Single live fetus corresponding to 12w6d

NOTE : This is only opinion not th final diagnosis. Hence all report should be correlated clinically & investigated further in clinical context.

I DR SHILPA DODANI hereby that i have not determine the sex of baby to the pt in any form.

Date: 07.11.2023

Perf. Physician:

DR. SHILPA DODANI

Sonographer:

DR. SHILPA DODANI



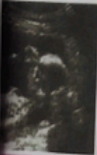

(Reg. No. MP 6669)

डॉ. शिल्पा डोडानी एम.बी.बी.एस., डी.जी.ओ.
स्त्रीरोग, प्रसूती एवं बॉइपन विशेषज्ञ
प्रसव पूर्व एवं प्रसव पश्चात मार्गदर्शक
(डि.एस.डब्ल्यू.) अमेरिका

सुविधाएँ :- लैपरोस्कोपी, हिस्टरोस्कोपी • कॉल्पोस्कोपी • सोनोग्राफी • IUI • IVF, संतानहीनता का इलाज

vivo X50

Nov 07, 2023, 23:04

पता : 104, 105, मोतिया तालाब, जी.पी.ओ. के पास, भोपाल फोन : 0755-2730607, 4057847, 2920010 नर्सिंग होम : सी-31, कोह-ए-फ़िजा, बी.डी.ए., भोपाल फोन : 0755-4250248, 2540606

प्रसवपूर्व लिंग निर्धारण कानूनन अपराध है। हम कन्याभूषण हत्या के खिलाफ हैं। सौजन्य - फागसी भोपाल

Ish Kripa Fe

104,105, Motia Talab,

Checkl

Name Shahw

IKFEC ID 12209

Bloodgroup B⁺ Negative

History G₂ P₁

EDD

1. Hb / CBC	2
2. Ob st USG	
3. RBS / GTT	2
4. VDRL	
5. HIV	
6. HBS Ag	
7. HCV	
8. TSH	
9. Urine R/M	
10. Rubella IgG	
11. Double Marker	
12. Quadruple Marker	
13. Target Scan	
14. HPLC	
15. Hb A1C	

DECLARATION OF PREGNANT WOMAN

I-----Declare that by undergoing ultrasonography/image scanning etc. I do not want to know the sex of my foetus.

Signature/LTI

DECLARATION OF DOCTOR/PERSON CONDUCTING ULTRASONOGRAPHY / IMAGE SCANNING

I DR. SHILPA DODANI Declare that while conducting ultrasonography / image scanning on Mrs I have neither detected nor disclosed the sex of her foetus to any body in any manner.

NOTE :-

It must be noted that detailed fetal anatomy may not Always be visible due to technical difficulties related to fetal position amniotic fluid volume, fetal movements, maternal abdominal wall thickness and tissue echogenicity. Therefore All fetal anomalies may not necessarily be detected.

Targetted 3-d scan for fetal anomalies has not been performed and is recommended.

This report is only opinion not the final diagnosis. It should be Correlated clinically

Patient is not recognized properly hence this report is not vaild for medicolegal purpose.

All the fetal abnormalities are not detected by sonography
Thanks for reference

Name & Signature
DR. SHILPA DODANI

VS8809449-23-11-07-16

KHAN SAHIBA ARIF

Exam Date: 07.11.2023 7:00:39 PM



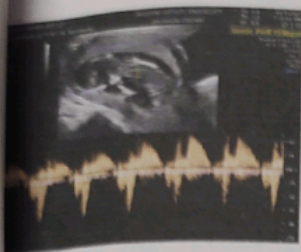

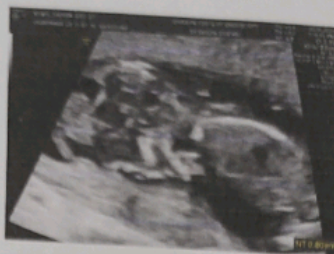

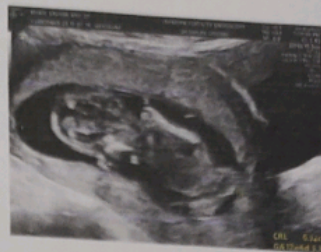

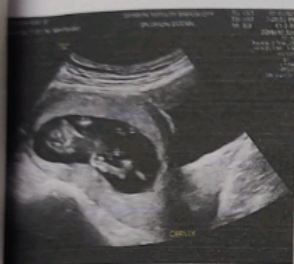

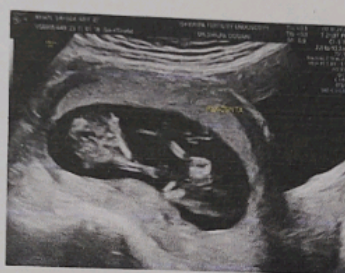

शिल्पा डोडानी

For Online Consultation
App Doctor Code - HPLX88253

D.G.O.

6669

रोग एवं बांझपन विशेषज्ञ

Access Surgery Gynaecology

Natal Instructor (D.S.W. America)

Member FOGSI

Indian Menopause Practitioner

shilpaodani.com

Name : MRS. SABIHA ATIF KHAN (Wife of Dr. Shilpa Dodani)

Phone : 9977994488

ID : 12202

Address : Karond

Healthplix

केसे अब डॉक्टर से

संवाद करने में भी मिले

आपकी सुरुआत

Healthplix app से

डॉक्टर के साथ कनेक्ट हो जायेंगे।

DR. SHILPA DODANI

ऑनलाइन कंसल्टेशन

के लिए उपलब्ध है।

आपकी सुरुआत

Healthplix app से

डॉक्टर के साथ कनेक्ट हो जायेंगे।

BOOK SLIP

Dr. Shilpa Dodani

13/08/2023 12:00

13/08/2023 12:00

13/08/2023 12:00

13/08/2023 12:00

13/08/2023 12:00

13/08/2023 12:00

13/08/2023 12:00

13/08/2023 12:00

13/08/2023 12:00

13/08/2023 12:00

13/08/2023 12:00

13/08/2023 12:00

13/08/2023 12:00

13/08/2023 12:00

13/08/2023 12:00

13/08/2023 12:00

13/08/2023 12:00

13/08/2023 12:00

13/08/2023 12:00

13/08/2023 12:00

13/08/2023 12:00

13/08/2023 12:00

13/08/2023 12:00

13/08/2023 12:00

13/08/2023 12:00

13/08/2023 12:00

13/08/2023 12:00

13/08/2023 12:00

13/08/2023 12:00

13/08/2023 12:00

13/08/2023 12:00

13/08/2023 12:00

13/08/2023 12:00

13/08/2023 12:00

13/08/2023 12:00

13/08/2023 12:00

13/08/2023 12:00

13/08/2023 12:00

13/08/2023 12:00

13/08/2023 12:00

13/08/2023 12:00

13/08/2023 12:00

13/08/2023 12:00

13/08/2023 12:00

13/08/2023 12:00

13/08/2023 12:00

13/08/2023 12:00

13/08/2023 12:00

13/08/2023 12:00

13/08/2023 12:00

13/08/2023 12:00

13/08/2023 12:00

13/08/2023 12:00

13/08/2023 12:00

13/08/2023 12:00

13/08/2023 12:00

13/08/2023 12:00

13/08/2023 12:00

13/08/2023 12:00

13/08/2023 12:00

13/08/2023 12:00

13/08/2023 12:00

13/08/2023 12:00

13/08/2023 12:00

13/08/2023 12:00

13/08/2023 12:00

13/08/2023 12:00

13/08/2023 12:00

13/08/2023 12:00

13/08/2023 12:00

13/08/2023 12:00

13/08/2023 12:00

13/08/2023 12:00

13/08/2023 12:00

इशकृपा फर्टिलिटी एण्डोस्कोपी एण्ड IVF सेन्टर

104, 105, मोतिया तालाब, जी.पी.ओ. के पास, मोपाल

Nursing Home Reg. No. NH/6473/DEC/2017

For Appointment Please Contact :

0755 - 2730607, 4057847, 2643000

परामर्श समय (क्लीनिक)

प्रतिदिन दोपहर 12 बजे से शाम 7 बजे तक

(Sunday Open : 12 to 3.00 After Appointment Only)

Date : 30-Sep-2023

#Visit : 1

P 100 / 70 mmHg Pulse 100 bpm Height 152 cm Weight 54 kg BMI 23.37 Kg/m² Blood Group B-VE GA

MP-: 02/08/2023 REGULAR 4-5 DAYS/28-30 DAYS

PAL: MARRIED 2017

EP1L1

M 3 Y FTND BABY- B+VE [DIG] RECEIVED ANTID

P-P

V EXAMINATION -- PER ABDOMEN SOFT

complaints: ANC CHECK UP, TAKEN AKT FOR 9 MONTHS 3 YRS BACK

agnosis:

• TUBERCULOUS UVEITIS since 3 years

Medicine	Dosage	Timing - Freq. - Duration
FOL DHA CAP	1 - 0 - 0	After Breakfast - Daily - 30 Days
FOCAL CZ CAP	1 - 0 - 1	After Food - Daily - 30 Days
MACPROT POWDER KESAR	2 - 0 - 2	After Food - Daily - 30 Days
NOVOM TAB	1 - 0 - 1	Before Food - Daily - 40 Days
VITAL Z 140GM POWDER	1 - 1 - 1	Before Food - Daily - 45 Days
CETRIZINE 10MG TAB	0 - 0 - 1	After Food - Daily - 5 Days
CROCIN ADVANCE TABLET	1 - 0 - 1	After Food - Daily - 5 Days

Note : FOR PAIN AND FEVER

vice:

ST USG ESTIMATION OF GESTATIONAL AGE

ts Prescribed : ANC PROFILE, CBC WITH PLATLETS, RBS, TSH, VDRL, HIV, HBSAG, BLOOD GROUP & TYPE, URINE RM, HBHPLC, HCV, RUBELLA IGG

st Visit : 30-Oct-2023 - Monday

[Signature]

Dr. Shilpa Dodani
Reg No. MP 6669

धारा :

Powered by HealthPlix EMR. www.healthplix.com

माजी, समस्त सर्जरी एवं प्रसूति संबंधित ऑपरेशन की सुविधाएँ, बाँझपन का इलाज, IVF टेस्ट ट्यूब बेबी, आई.यू.आई. गर्भवती स्त्री एवं बच्चों का टीकाकरण, लेपरोस्कोपी, इन्सुलिन से जांच एवं ऑपरेशन) गर्भवती महिलाओं हेतु विशेष एक्सरसाईज एवं परिवार नियोजन सम्बंधित जानकारी, कॉल्पोस्कोपी, हिस्टरोसापिगोग्राफी

vivo X50

Nov 07, 2023, 23:04

शक्रिपा फर्टिलिटी एण्डोस्कोपी एण्ड IVF सेन्टर

Obstetrics Report

Page 1/1

ISHKRIPA FERTILITY ENDOSCO

Patient / Exam Information

Name: Khan, Sahiba Atif
Patient ID: VS8809449-23-09-30-11
Age: 27
Sex: Female

Gravida: 2
Para: 1
AB: 1
Ectopic: 1
Fetus: 1

Date of Exam: 30.09.2023

MP: 02.08.2023

GA(AUA): 7w1d

DD(AUA): 17.05.2024

EDD(LMP): 08.05.2024 GA(LMP): 8w3d

Ref. Phys. DR. SHILPA DODANI Ref. Phys. Indication

Dr. Shilpa Dodani Sonographer DR. SHILPA DODANI

2D Measurements	AUA	Value	m1	m2	m3	Meth.	GP	GA
CRL (Hadlock)	☒	1.08 cm	1.08			avg.	<1%	7w1d

Doppler Measurements	Value	m1	m2	m3	m4	m5	m6	Meth.
Fetal Heart Rate								
Ventricular FHR	156 bpm	156						avg.

Comment

Single live fetus with in uterine cavity.

CRL : 1.08cm = 7w1d
CHORIONIC FRONDOSUM : Posterior low lying grade 1
FHR : 156bpm
AMNIOTIC FLUID : Adequate
INTERNAL OS : Closed

OPINION : Single live fetus corresponding to 7w1d

NOTE : This is only opinion not th final diagnosis. Hence all report should be correlated clinically & investigated further in clinical context.

I DR SHILPA DODANI hereby that i have not determine the sex of baby to the pt in any form.

Date: 30.09.2023

Perf. Physician: DR. SHILPA DODANI

Sonographer: DR. SHILPA DODANI



(Reg. No. MP 6669)

डॉ. शिल्पा डोडानी एम.बी.बी.एस., डी.जी.ओ.
स्त्रीरोग, प्रसूती एवं बाँझपन विशेषज्ञ
प्रसव पूर्व एवं प्रसव पश्चात मार्गदर्शक
(डि.एस.डब्ल्यू.) अमेरिका

vivo X50

Nov 07, 2023, 23:04

निर्धार :- लैपरोस्कोपी, हिस्टरोस्कोपी • कॉल्योस्कोपी • सोनोग्राफी • IUI • IVF, संतानहीनता का इलाज
104, 105, मोतिया तालाब, जी.पी.ओ. के पास, ओपाल फोन : 0755-2730607, 4057847, 2920010 नर्सिंग होम : सी-31, कोह-ए-फ़िजा, बी.डी.ए., ओपाल फोन : 0755-4250248, 2540606

Ish Kripa Fer

104, 105, Motia Talab, T

Checkli

Name Shahu

KFEC ID 17209

Bloodgroup B Negative

History G2 P1

DD

1. Hb / CBC

2. Obst USG

3. RBS / GTT

4. VDRL

5. HIV

6. HBS Ag

7. HCV

8. TSH

9. Urine R/M

10. Rubella IgG

11. Double Marker

12. Quadruple Marker

13. Target Scan

14. HPLC

15. Hb A1C

DECLARATION OF PREGNANT WOMAN

I-----Declare that by undergoing ultrasonography/image scanning etc. I do not want to know the sex of my foetus.

Signature

DECLARATION OF DOCTOR/PERSON CONDUCTING ULTRASONOGRAPHY / IMAGE SCANNING

I DR. SHILPA DODANI Declare that while conducting ultrasonography / image scanning on Mrs _____ I have neither detected nor disclosed the sex of her foetus to any body in any manner.

NOTE :-

It must be noted that detailed fetal anatomy may not Always be visible due to technical difficulties related to fetal position, amniotic fluid volume, fetal movements, maternal abdominal wall thickness and tissue echogenicity. Therefore All fetal anomalies may not necessarily be detected.

Targetted 3-d scan for fetal anomalies has not been performed and is recommended.

This report is only opinion not the final diagnosis. It should be Correlated clinically Patient is not recognized properly hence this report is not valid for medicolegal purpose.

All the fetal abnormalities are not detected by sonography
Thanks for reference

Name & Signature
DR. SHILPA DODANI

APHY T011
KIDS SABIHA
2015

SHILPA PODDAR
24381154

LMP 02/08/2023
DOB 21/3/1996
Wt 54 kg

Blood cup B Nait