



త్రివేణి హాస్పిటల్

TRIVENI HOSPITAL



గ్రీన్లాండ్ హాస్పిటల్ గేటు ఎదురుగా, డాక్టర్స్ కాలనీ, నల్లగొండ.

Dr. G. TRIVENI

M.B.B.S., M.S.(Obgy.)
Obstetrician & Gynaecologist
Infertility Specialist
Regd. No. 52814

సంప్రదించే వేళలు :

ప్రతిరోజు డా. గా. 10-00 నుండి రాత్రి గా. 7-00 వరకు
ఆదివారం డా. గా. 10-00 నుండి మూ. గా. 2-00 వరకు

Cell: 7569550452, 6302900950

డా॥ జి. త్రివేణి

M.B.B.S., M.S.(Obgy.)
ప్రమాతి మరియు స్త్రీల వ్యాధి నిపుణులు
Regd. No. 52814

Pt.'s Name A. Swarna. w/o Venu. Vill. Nemmani Age 24y Sex F

PLAD

E 2MA 0 US

Date: 13/11/2023

Valid Upto 26/11/23

Wt: 58kg

Temp: 98

PR: 82bpm

BP: 100/70mmHg

Heart: S1S2P

Lungs: WAO

(DM-)

(TSH-)

(FTN-)

Blood: No

APT: Positive
Cat home

O-Roe

DOR: 03-01-1999

Adv

N++DM

Adv

Surgical proph
TSH proph
HbA1c

Sys Microvit
1000
28/11/23/US

Clo 4 weakly

glucose

PR: 80bpm

PA: 80bpm

at pulse

Pre at Build

LMP: 16/8/23

EDD: 21/5/23

S.EDD:

ML: 5yrs

Consanguinity Yes/No

Menstrual Periods: Scarf
Reg/Irregular

I - Smooth abortion

II - 3 month abortion

III - 4 month abortion

IV - P.P

1. T. Paracetamol
1 - 150

2. T. Folio
1 - 150

3. T. Truquid
1 - 150

4. T. Bical
1 - 150



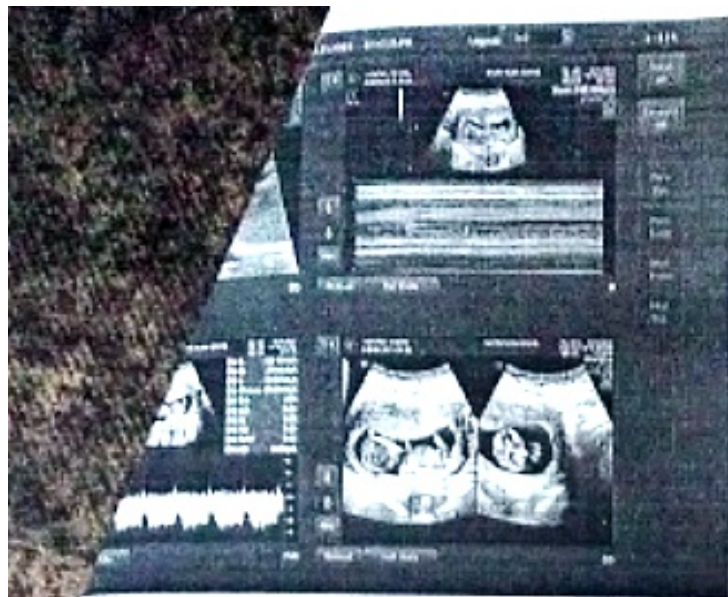

Dr. P.V.N. MURTHY
M.D., R.C. (Dismantle)
Sr. Consultant Radiologist
Professor of Radiology (KIMS)
Regd. No. 33730
(పెద్దపల్లి, నైపులూరు)

Q-232571 | Cell: 98494 25355, 90522 01442

AGE: 23Y/ FEMALE
DATE: Nov. 13, 23

ANAL ULTRASOUND OF METRICS

uterus is anteverted bulky shows well defined intrauterine gestational sac with single viable foetus.

Desidual reaction good.

No perigestational collection.

Yolk sac noted.

F. H. R. : 146 bpm, regular.

C. R. L. : 55 mm - 12 weeks 1 day

E. D. D. : 26.05.2024.

Nuchal Translucency - 1.0 mm (within normal limits).

Cervix length - 3.7 cms. Internal Os closed. No funneling.

Nasal bone demonstrated.

Maxillary angle normal.

Spontaneous limb movements observed.

Limbs to the extent visualized are normal.

No subchorionic / retromembranous bleed.

IMPRESSION: EARLY PREGNANCY OF 12-13 WEEKS

NOTE : 11-13.6 WEEKS SCAN IS ADVISED FOR CHROMOSOMAL ABNORMALITIES.

TO RULE OUT ANOMALIES TIFFA & 3D, 4D STUDIES ARE HELPFUL

TIFFA IS IDEALLY ADVISED BETWEEN 20-28 WEEKS.

FOETAL ECHO CARDIOGRAPHY TO BE ADVISED BETWEEN 24-28 WEEKS.

FOR EXACT EVALUATION OF SUSPECTED IUGR SERIAL SCANS ARE HELPFUL.

IN BOY WITH HTN DOPPLER STUDIES ARE HELPFUL

IN SPITE OF SINCERE SEARCH, ABNORMALITIES CAN BE MISSED DUE TO TECHNICAL FACTORS.

FOR DETECTING MULTIPLE GESTATION, EARLY SCANS FROM 10 WEEKS ARE NECESSARY.

THE REPORTED RESULTS ARE FOR INFORMATION AND FOR INTERPRETATION OF THE REFERRING DOCTOR ONLY.

I DECLARE THAT WHILE CONDUCTING USG I HAVE NEITHER DETECTED NOR DISCLOSED

THE SEX OF HER FOETUS TO ANY BODY IN ANY MANNER.

RADIOLOGIST

Our Services: Digital X-Ray, 2D Echo (నూతన ప్యాకేజీ), 4D, 3D, 2D, TVS, Colour Doppler, Digital EEG, PFT, TMT.

A.P.'s 3rd & District's 1st "GE VOLUSON E8 ULTRA SOUND MACHINE"