



SAMARPAN

IMAGING (SONOGRAPHY) CENTER

Diagnosis with Care and Excellence

Dr. Manoj B. Jadhav

MBBS (JJH), MD (PAO), DNB, MNAMS, DICR, EDIR
FFM (Fellowship in Fetal Medicine), Bangalore
Ex. Senior Resident Sion Hospital, Mumbai
Ex. Clinical Associate, Apollo Hospital, Navi Mumbai
Consultant Radiologist
Fetomaternal Imaging Consultant
FMF Certified (11-13 wks Scan)

PATIENT NAME	: MRS. RUSHALI KIRAN KHAWALE	AGE/SEX	: 22 Years/F
REF. BY	: DR. MORE VARSHA D., MBBS, DFP, DGO	DATE	: 21-Oct-23

OB-First Trimester Scan Report

LMP: 11-Jul-23	GA (LMP): 14 weeks 4 days	EDD (LMP): 16-Apr-24
----------------	---------------------------	----------------------

Real time B-mode ultrasonography of gravid uterus done.

Route: Transabdominal

Maternal:

Cervix measured 3.80 cm in length. OS closed.

Right uterine PI : 1.76

Left uterine PI : 3.49

Mean PI : 2.63 (98 %)

Fetus Survey

: Single intrauterine gestation.

Placenta : Anterior wall.

Liquor : Normal.

Umbilical cord : Three vessel cord seen.

Fetal activity : Fetal activity present

Cardiac activity : Cardiac activity present. Fetal heart rate-167 bpm

Biometry (Headlock)

	Measurement	GA	Percentile	
BPD	2.63 cm	14 weeks 4 days	40.10 %	
HC	9.88 cm	14 weeks 4 days	28.00 %	
AC	7.96 cm	14 weeks 3 days	47.60 %	
FL	1.22 cm	13 weeks 4 days	10.90 %	
EFW	89 gms	13 weeks 6 days	10.70 %	

CRL- 7.51 cm. (13 weeks 2 days) IT (Intracranial translucency) - 0.23 cm

Aneuploidy Markers

Nasal Bone : 0.22 cm -Present

Nuchal translucency : 0.17 cm -Normal.

Ductus venosus : No "a" wave reversal.

Tricuspid regurgitation : No tricuspid regurgitation seen.

Fetal anatomy:

Head : Skull/brain appears normal. Intracranial structures appear normal.

Neck : Neck appears normal.

Spine : Spine appears normal.

Face : PMT and orbits seen.

Thorax : Thorax appears normal.

Heart : Four chamber and outflow tracts appear normal.

Abdomen : Stomach bubble appears normal. Cord insertion seen.

KUB : Bladder appears normal. Kidneys could not be evaluated at present.

Extremities : Both upper limbs and lower limbs seen.

P.T.O

Dr. Manoj B. Jadhav

Reg. No. 2013/07/2596

Shop No. 5, Near Nikita Hotel, Kurduwadi Road, Barshi - 413401. For Appointment : 74986 48919, 78409 01



Scanned with OKEN Scanner

DR. MANOJ B. JADHAV, MD.
*SAMARPAN IMAGING (SONOGRAPHY) CENTRE
REF. BY: DR. MORE VARSHA D., MBBS, DFR, DGO
me: Mrs. RUSHALI KIRAN KHAIWALE



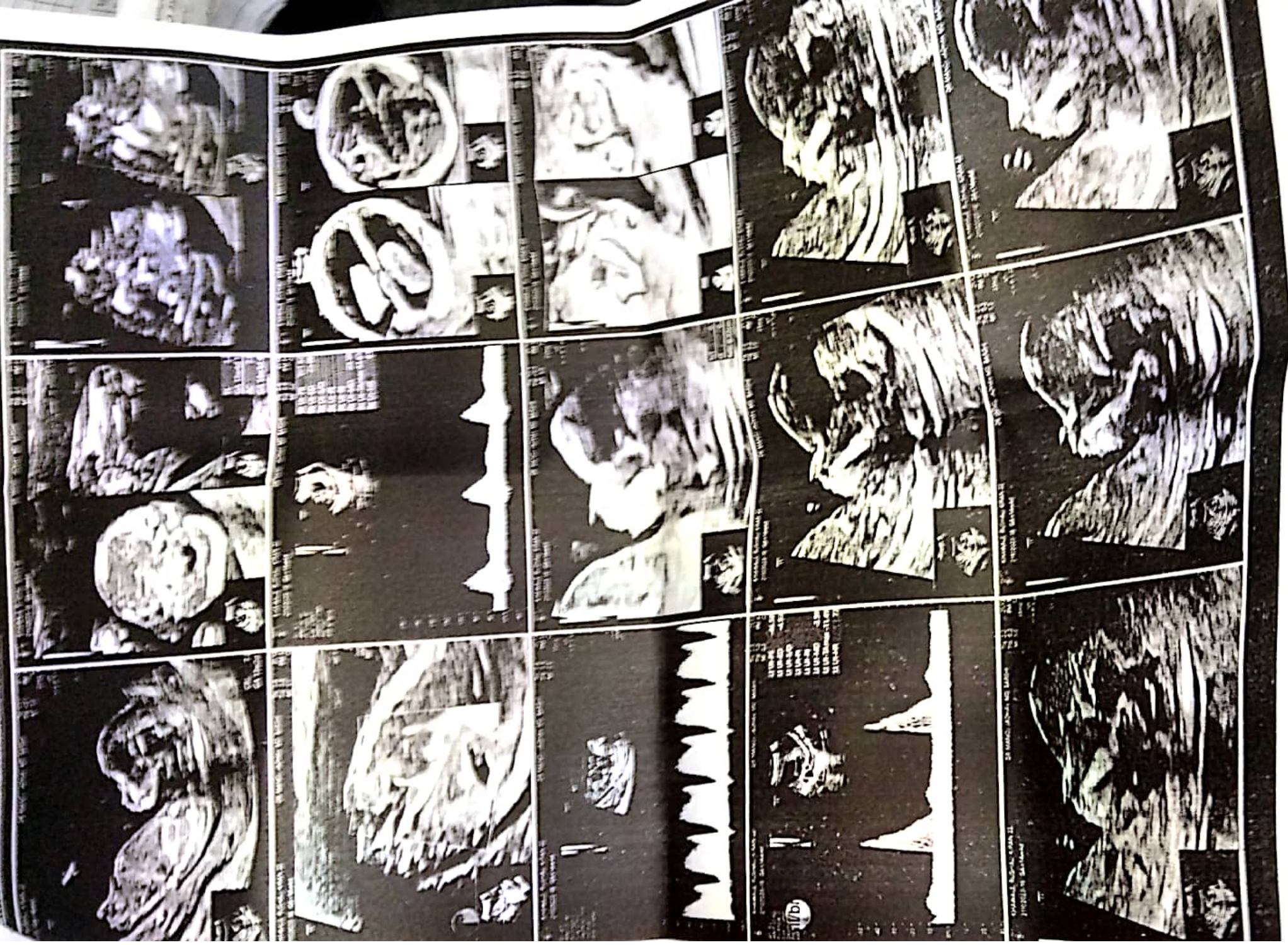

- 1) Hight = 6 Foot
- 2) Date of Birth = 18/09/2002
- 3) weight = 55 kg