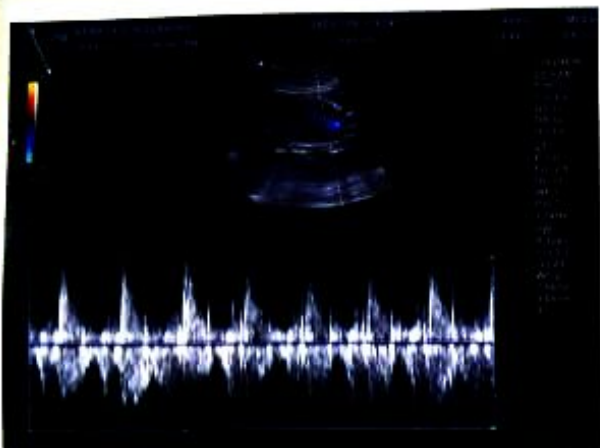




shot on moto g^{5s} plus





BAWEJA SONOGRAPHY CENTRE

SHOP No.7, G.F-2, NIRUPAM ESTATE, HOSHANGABAD ROAD, BHOPAL

DR. SAURABH BAWEJA
MBBS, DMRD, DNB
MOB:- 9303131845, 7723965552

4D TARGET SCAN

Name:- Mrs. KAMALTI	Ref By DR. SHWETA
Age/Sex:- 33/F	Date: 28 /11 /23

REPORT

FETAL CNS

Fetal spine is traced normal.

No evidence of any spina bifida or meningocele is seen.

Fetal brain is normal.

Both thalami, cerebellum and cavum septum are normal.

Ventricles and brain stem are normal.

No evidence of hydrocephalus is seen.

FETAL LIMBS

Fetal upper and lower limbs are normal.

Hands and feet are normal.

No evidence of CTEV is seen.

FETAL CHEST & ABDOMEN

Fetal chest and abdominal walls are normal.

Both lungs are normal.

Normal four chambers of heart seen (dedicated fetal echo not done).

No evidence of any omphalocele is seen.

No evidence of gastroschisis is seen.

No diaphragmatic hernia / sequestration.

Fetal- Liver, stomach, both Kidneys and urinary bladder are normal.

No dilated echogenic bowel loops seen.

DR. SAURABH BAWEJA
DMRD

Dr. & Sonologist

No. 11

FACILITIES AVAILABLE:- 4D ULTRASOUND / COLOR DOPPLER / CD ECHO

श्री बावेजा सोनोग्राफी सेंटर



BAWEJA SONOGRAPHY CENTRE

an4D

SHOP No.7, G.F-2, NIRUPAM ESTATE, HOSHANGABAD ROAD, BHOPAL

DR.SAURABH BAWEJA
MBBS, DMRD, DNB

MOB:-9303131845, 7723965552

Cont.

Name:-Mrs KAMALTI	Ref By DR SHWETA DGO
Age/Sex:-A/F	Date 28 /11 /23 28/11/23

UMBILICAL

Number of vessels three.

Insertion normal.

FETAL FACE & NECK

Fetal orbits, palate and mandible are normal.

Interorbital distance is normal.

No evidence of any cleft palate is seen.

Imp:-Normal Study.

Declaration

I Dr S Baweja declare while doing ultrasound of Mrs KAMALTI
fetus to anybody in any manner .

I have not disclosed the sex of her



Dr. SAURABH BAWEJA
DMRD, DNB
Radiologist & Sonologist
Reg. No.: M.P.-2400

FACILITIES AVAILABLE:- 4D ULTRASOUND / COLOR DOPPLER / CD ECHO



BAWEJA SONOGRAPHY CENTRE

SHOP NO.7, G.F-2, NIMUPAM ESTATE, HOSHANGABAD ROAD, BHOPAL.

DR. SAURABH BAWEJA
MBBS, DMRD, DNB
MOB:- 9303131845, 7723965552

Name	MRS KAMALTI A/F	REF DR SHWETA
		28/11/23

USG ANC

Single live intrauterine fetus is seen with variable position GA 22 weeks 1d

Cardiac activity normal HR 150 b/min

BPD	57.5	mm GA 23 weeks 3d
FL	36	mm GA 21 weeks 3d
AC	161.3	mm GA 21 weeks 1d

Fetal stomach bladder seen

Liquor is adequate AFI 13

EDD by USG 31/3/24

Fetal spine is normal

Placenta is anterior lower end reaching internal os EFW 418 gms

Os closed Cx 40 mm long

IMP Single live intrauterine fetus is seen with variable position presently GA 22 weeks 1d

Placenta is anterior lower end reaching internal os

Declaration

I Dr S Baweja declare while doing ultrasound of Mrs KAMALTI I have not disclosed the sex of her fetus to anybody in any manner.

AT

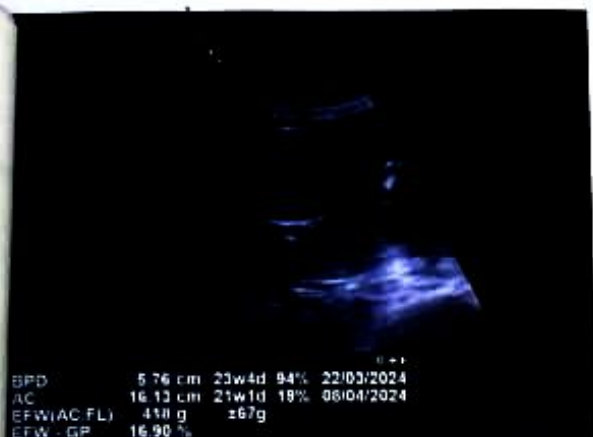

BPD 5.76 cm 23w4d 84% 22/03/2024
AC 16.13 cm 21w1d 18% 08/04/2024
EFW(AC FL) 418 g ± 67 g
EFW - GP 16.90 %



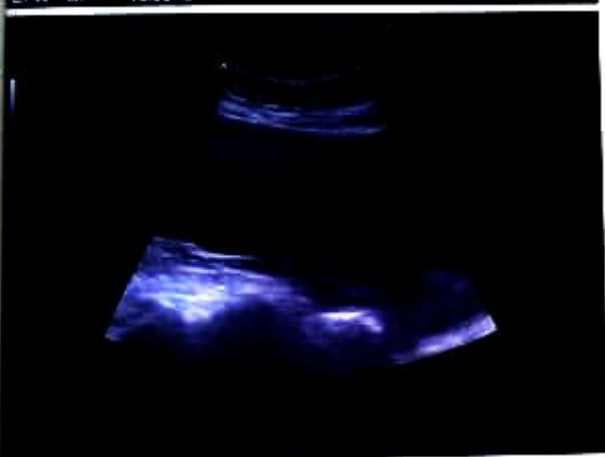

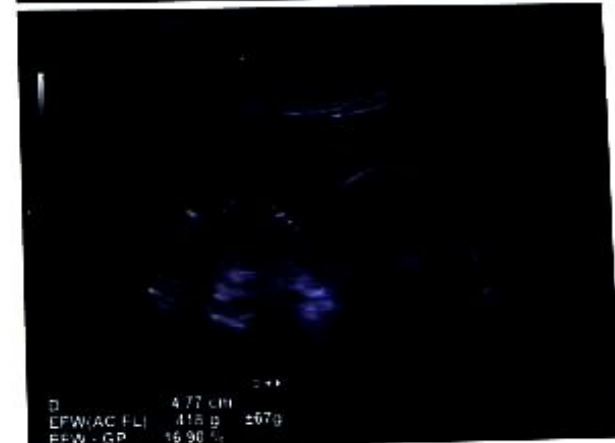

D 4.77 cm
EFW(AC FL) 418 g ± 67 g
EFW - GP 16.90 %



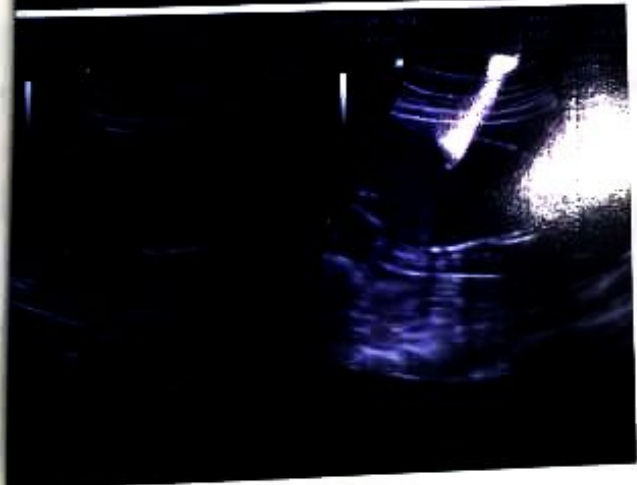

Copyright 2024