



Name :	Sau. Tejaswini Nande	Age /Sex	24 Yrs / F.
Ref by Dr:	Mrs. Priyanka Paliwal . M.B.B.S. , M.D., D.G.O.	U.S.G. :	N.T. Scan
Real time B-Mode U.S.G. done on (4-D H.D. 11-X.E - -PHILIPS) Color Doppler machine with routine curvilinear abdominal & high frequency linear H.D.I WIDE-BAND probes.			

U.S.G. : Pelvis & T.V. Sonography Of Gravid Uterus.

L.M.P : 03 / 09 / 2023.

SCAN DATE : 27 / 11 / 2023.

G.A BY L.M.P : 12 weeks 1 days.

E.D.D BY L.M.P : 09 / 06 / 2024.

Gravid uterus showing single gestational sac with good decidual reaction & single live fetus of C.R.L = 5.27 cms. Corresponding to 12 weeks 0 days which is corresponding to menstrual age.

➤ B.P.D. measures 1.52 cms Corresponding to 12 weeks 0 Day

- Cardiac activity of fetus present & is normal.
- Fetal Cardiac activity - Normal 152 / min.
- Placenta -- Posterior lower uterine segment lower tip covering internal OS.
Feature S/o Placenta preveia in present U.S.G.
Retroplacental space appears normal.
- Liquor - Adequate.
- Fetal upper & lower developing limbs with good somatic movements noted.
- Head , body , trunk differentiation of fetus noted .
- Fetal spine , stomach , both foot & face profile noted .
- Cervical length with in normal limit.
- Internal OS - Closed sonologically.

P.T.O.



OPPO A77s

2023.11.27 15:29

Near S. P. College, I.M.A. Hall, Ganj Ward, CHANDRAPUR ☐ 9822500030
Ph. : (07172) 254146 (Clinic), TIME : 10.00 A.M. TO 4 P.M. & 6.00 P.M. TO 8.00 P.M.

रविवार फक्त
इमरजेंसी



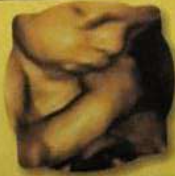

- Both adnexa & both ovaries are normal.
- No fibroid like structure seen in uterus.

- Nasal bone noted. ○ Nasal bone thickening measures : 3.4 mm
- Nuchal fold thickness (N.T.) is 1 mm. (Normal upper limit 3 mm.)

Doppler study

- Both uterine artery shows normal flow parameters.
- Rt. uterine artery : RI : 0.75 PI : 1.58
- Lt. uterine artery : RI : 0.79 PI : 1.71
- (Mean RI : 0.77 Mean PI : 1.64)

U.S.G Interpretation :

- Gravid uterus showing single gestational sac with single live fetus of C.R.L = 5.27 cms. corresponding to 12 weeks 0 days which is corresponding to menstrual age.
- Placenta : Posterior lower uterine segment lower tip covering internal OS.
Feature S/o Placenta preveia in present U.S.G.

Next scan appointment On Date : 06 February 2024 for TIFFA SCAN.
(TARGETED IMAGING FOR FETAL ANOMALY).

Suggested : Clinical co - relation & further evaluation is suggested

All fetal body parameters
I declare while conducting

subject to statistical variation.

Date : 27/11/2023.

red nor disclosed the sex of her fetus to anybody in any manner.

CHANDRAPUR ☎ 9822500030
M. TO 4 P.M. & 6.00 P.M. TO 8.00 P.M.

रविवार फक्त
इमरजेंसी