

दडा हास्पिटल

डॉ. आर. एच. दर्डा

MBBS, EX. TALUKA HEALTH OFFICER

फिजीशियन अँड सर्जन

Regd. No. 68007

समय : सुबह ११ से ३, शाम ७ से १०

हॉस्पिटल : इतवारा स्टेशन रोड, बिनाकी, नागपूर - ४४००१७



रविवार समय : सुबह ११ से २

डॉ. अनिता आर. दर्डा

MBBS, DGO (ICMCH)

प्रसूती व स्त्री रोग तज्ञ

Regd. No. 74888

समय : सुबह १२ से ३, शाम ७ से ९

☎ 8999797908

Rashmi Bolcole

Date of Birth : 23/09/1986

Age : 37

Ph. No : 9158699443

: 9372166964

weight : 45

height : 4.11

LMP : 10/09/23

Darda Cole - 148



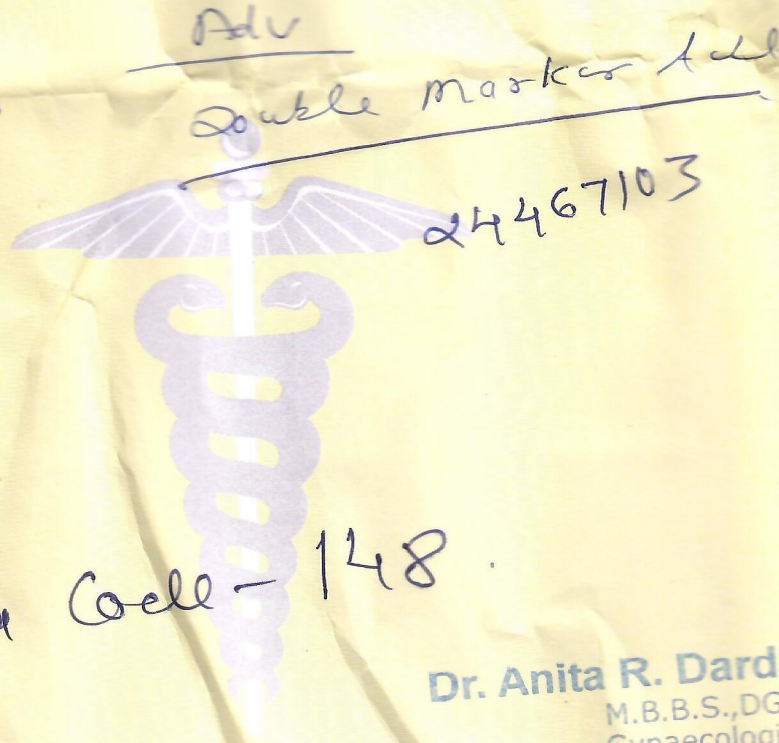

Dr. Anita R. Darda
M.B.B.S., DGO
Gynaecologist
Regd. No. 74888

उपलब्ध सुविधाएँ

- | | | |
|----------------------------------|------------------------|------------------------------------|
| ■ शासनमान्य गर्भपात केंद्र | ■ सुसज्जित ऑपरेशन कक्ष | ■ रक्तचाप, शुगर तपासणी |
| ■ कुटुंबकल्याण शल्यक्रिया केंद्र | ■ फिटल मॉनीटर | ■ लेप्रोस्कोपीक शल्यक्रिया |
| ■ बंधत्व निवारण केंद्र | ■ ई.सी.जी. | ■ हड्डी के ऑपरेशन कि सुविधा |
| ■ प्रसूती सुविधा | ■ नेब्युलायझर | ■ ए.सी. रुम, स्पेशल रुम व जनरल रुम |

- हर्निया, हायड्रोसील, अपेन्डीक्स, पॉइल्स,
- भगंदर व सभी प्रकार के ऑपरेशन कि सुविधा
- चमडी के रोग का चर्म रोग तज्ञ द्वारा ईलाज

सोनोग्राफी केन्द्र

SONOLINE (M) 9881725969
BHAWATKAR DIAGNOSTIC CENTRE

Dr. Mrs. Manisha Bhawatkar
M.B.B.S., D.M.R.E (FMF 203671)
(Mumbai)
Reg.No 1025/03/2003 Consultant in FETAL MEDICINE
& RADIOLOGIST Certified fellow SCHOLAR MD, INDIA.
101, Karanesh Heights, Infront of Maharashtra Emporium, Dr Ambedkar Marg, Indora Square, Nagpur (Ph 2644889)

Dr. Ashish Bhawatkar
M.B.B.S. D.M.R.D. (FMF 203670)
(Govt. medical college, Nagpur)
Reg. No. 083558 Consultant in FETAL MEDICINE
RADIOLOGIST Certified fellow SCHOLAR MD, INDIA.
101, Karanesh Heights, Infront of Maharashtra Emporium, Dr Ambedkar Marg, Indora Square, Nagpur (Ph 2644889)

Patient name Mrs. RASHMI BOKDE
Patient ID 09-12-2023-0024
Referred by Dr. ANITA DARDA MBBS DGO
LMP date 10/09/2023, LMP EDD: 16/06/2024[12W 6D]

Age/Sex 37 Years / Female
Visit no 1
Visit date 09/12/2023

OB - First Trimester Scan Report

Indication(s)

NT SCAN

Real time B-mode ultrasonography of gravid uterus done.

Route: Transabdominal

Single intrauterine gestation

Maternal

Cervix measured 4.72 cm in length.

INTERNAL OS CLOSED

Right Uterine 0.96 ●—| (4%)

Left Uterine 0.48 ●—| (<1%)

Mean PI 0.72 ●—| (2%)

Fetus

Survey

Placenta : Anterior

Liquor : Adequate

Umbilical cord : Three vessel cord seen

Fetal activity : Fetal activity present

Cardiac activity : Cardiac activity present
Fetal heart rate - 127 bpm

Biometry (mm)

CRL 67.1, 13W ●—| (52%)

BPD 22, 13W 4D ●—| (64%)

HC 81, 13W 3D ●—| (53%)

AC 65.3, 13W 1D ●—| (67%)

FL 9.4, 12W 6D ●—| (41%)

Fetal doppler

Ductus Venosus PI 0.82 ●—| (43%)

Mrs. RASHMI BOKDE / 09-12-2023-0024 / 09/12/2023 / Visit No 1

IT - 2.11 mm

Aneuploidy Markers (mm)

Nasal Bone	3.1	—●— (51%)
	Present	
NT	1.56	—●— (37%)
	Normal	
Ductus Venosus	Normal flow	
Tricuspid Regurgitation	No TR	

Fetal Anatomy

Intracranial structure appeared normal. Midline falx seen .
Both lateral ventricle appeared normal..
No identifiable lesion seen .
Neck appeared normal.
Foetal spine, appears normal
No evidence of cleft /palate seen
No evidence of significant open neural tube defect seen.
Foetal face seen in coronal and profile views.
Both orbits nose and mouth appeared normal.
Both lungs seen. No evidence of pleuropericardial effusion seen.
No evidence of SOL in thorax .
Normal cardiac situs .Four chambers ,three vessels view normal. .Overall heart appeared normal . Cardiac situs normal.
Abdominal situs appeared normal.
Normal insertion of three vessel cord seen.
Stomach and bowel appeared normal .
Both foetal kidneys and urinary bladder appeared normal.
All four limbs overall appeared normal.
No evidence of club foot noted .

Risk assessment

Risk for preeclampsia

Report date 09-12-2023

Examination date 09-12-2023

Gestational age 12⁺⁷ weeks

Maternal characteristics

Age in years 37.3

Height in cm 150

Weight in kg 45

Racial origin South Asian

Smoking during pregnancy No

Family history of preeclampsia No

Method of conception Spontaneous

Singleton or twins Singleton

Medical history

Chronic hypertension No

Diabetes type I No

Diabetes type II No

Systemic lupus erythematosus No

Anti-phospholipid syndrome No

Obstetric history

Parity Nulliparous

Biophysical measurements

Mean arterial pressure 90 mmHg (1.114 MoM)

Uterine artery PI 0.7 (0.432 MoM)

Measurement date 09-12-2023

Preeclampsia risk from history only

< 37 weeks: 1 in 92

Preeclampsia risk from history plus MAP, UTPI

< 37 weeks: 1 in 476

Mrs. RASHMI BOKDE / 09-12-2023-0024 / 09/12/2023 / Visit No 1

No obvious congenital anomaly noted as per this scan .

Impression

INTRAUTERINE GESTATION CORRESPONDING TO A GESTATIONAL AGE OF 12 WEEKS 6 DAYS
GESTATIONAL AGE ASSIGNED AS PER LMP

EDD 16-06-2024 is assigned as per LMP

Preeclampsia risk from history only

< 37weeks : 1 in 92

Preeclampsia risk from history plus MAP , UTPI

< 37weeks : 1 in 476 (low risk) Cutoff is 1 in 150

Suggested to incorporate this new PE risk with serum PAPP A to derive the final risk for
Preeclampsia/FGR

First trimester screening for Downs

Maternal age risk 1 in 210

Fetus	Risk estimate - NT	Risk estimate - NT + NB	Markers name
A	1 in 1050	1 in 3500	Nasal Bone Present

Disclaimer

I DR. ASHISH BHAWATKAR NEITHER DETECT NOR DISCLOSED THE SEX OF THE FOETUS TO THE PATIENT
OR RELATIVE IN ANY MANNER.

Dr. ASHISH BHAWATKAR

DMRD,BCFRG,ACFRG.

NATIONAL FELLOW SCHOLAR MD.

FMF (U.K.) CERTIFIED.(FMF ID : 203670)

TRAINED AT FETAL MEDICINE & INFERTILITY CENTRE .CIMAR,COCHIN.

TRAINED FOR FETAL ECHO AT MEDISCAN ,CHENNAI.

CONSULTANT FETAL MEDICINE EXPERT & RADIOLOGIST.

4

Patient name Mrs. RASHMI BOKDE
 Patient ID 09-12-2023-0024
 Referred by Dr. ANITA DARDA MBBS DGO

Age/Sex 37 Years / Female
 Visit no 1
 Visit date 09/12/2023

Visit(s) used : 09/12/2023

