प्राप्त
या
शर्ति

URANGABAD DIAGNOSTIC CENTER Near T V Center, N-II, Cideo, Aurangabad - 431003 Phone No: 0240238255

Ref By: Dr. Shantree Sarode MS OBGY
 Study: Obstetrics Scan
 Examined By: Dr. Anup G Chavrade

MR. SEEMA GADKAR
 23 Years



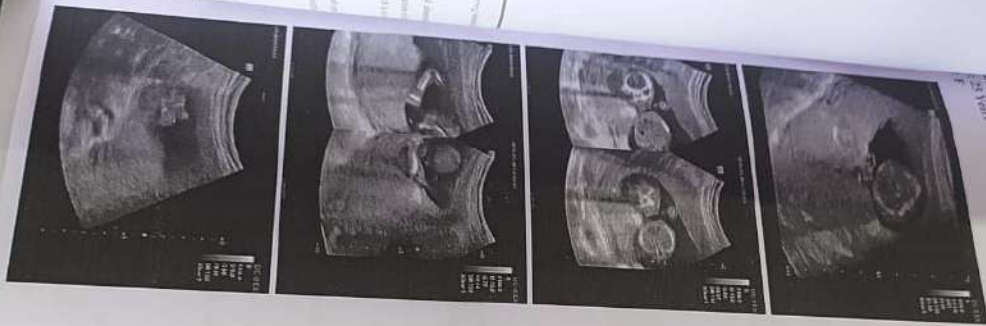

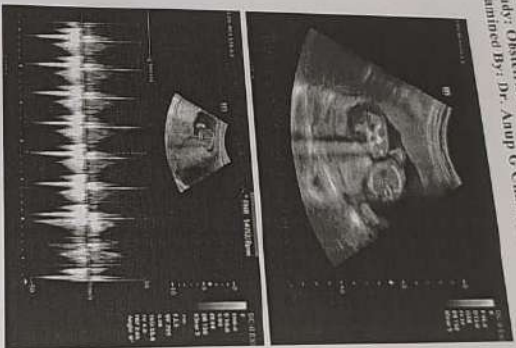

Fetal Growth Chart		Fetal Weight Chart		Fetal Length Chart		Fetal Head Circumference Chart	
Week	Weight (kg)	Weight (kg)	Length (cm)	Length (cm)	Head Circumference (cm)	Head Circumference (cm)	Head Circumference (cm)
1	3.5	3.5	15	15	30	30	30
2	4.5	4.5	20	20	35	35	35
3	5.5	5.5	25	25	40	40	40
4	6.5	6.5	30	30	45	45	45
5	7.5	7.5	35	35	50	50	50
6	8.5	8.5	40	40	55	55	55
7	9.5	9.5	45	45	60	60	60
8	10.5	10.5	50	50	65	65	65
9	11.5	11.5	55	55	70	70	70
10	12.5	12.5	60	60	75	75	75





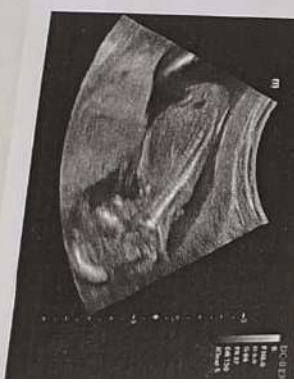

AURANGABAD DIAGNOSTIC CENTER

- Sonography • Fetal Radiology
- Colour Doppler
- Anomaly Scan • 3D/ 4D
- Fetal Echo
- Digital X-rays & Procedures

TIMING : 9.00 AM to 9.00 PM Monday To Saturday

Name: Mrs. SEEMA GADEKAR
Age: 25 Years
Sex: F
Date: 11-Dec-2023

Ref By: Dr. Shamalee Sarode MS OBGY
Study: Obstetrics Scan
Examined By: Dr. Anup G Chalwade

OBSTETRICS SCAN

LMP- 24.08.2023

GA by LMP- 15 WKS 4 DAYS

EDD-30.05.2024

MATERNAL CERVIX- CERVICAL LENGTH IS 31mm INTERNAL OS CLOSED.

E/O SINGLE LIVE INTRAUTERINE PREGNANCY.
PRESENTATION- CHANGING
PLACENTA -FUNDAL ON RIGHT SIDE
LIQUOR - ADEQUATE
MOVEMENTS AND CARDIAC ACTIVITY REGULAR
FHR- 147 / bpm

FETAL LV, ORBITAL FOSSA, ST,BL, SB, UL,LL, SPINE, 4 CH HEART SEEN.

FETAL BIOMETRY

B.P.D.	32.8 mm	16 WEEKS 2 DAYS
H.C.	120.4mm	16 WEEKS 0 DAYS
A.C.	100.0mm	16 WEEKS 1 DAYS
F.L.	17.4mm	15 WEEKS 1 DAYS

AVG US GESTATIONAL MATURITY IS 15 WKS 6 DAYS

EFBW- 131 +/- 19 gms.

EDD (by todays USG) 28.05.2024

IMPRESSION - 15 WKS 6 DAYS LIVE INTRAUTERINE PREGNANCY WITH CHANGING PRESENTATION, & ADEQUATE LIQUOR.

Adv-Detailed anomaly scan.

I declare that while conducting the USG on patient I have neither detected nor disclosed the sex of foetus in any way.
All anomalies could not be ruled out at this stage of gestation.

Note - Scanning done in Covid 19 pandemic period, patient came for emergency scan, without obvious history pertaining to Covid 19 infection.

Dr. Amit K. Ingle
Consultant Radiologist

Dr. Neha R. Madle
Consultant Radiologist

Dr. Anup G. Chalwade
Consultant Radiologist

Police Well Fare Complex, Beside Police Petrol Pump, MGM-TV Center Road, N-10 CIDCO,
Aurangabad . Ph . : 0240-2951501 / 2382255 / 9730556587