

Antarang Sonography & Colour Doppler Centre

Antarang', 20, Tilaknagar, Near Sawarkar Chowk, Darga Road, Aurangabad - 431 005.
Mobile : 9764189479, 9022189479

Available
1 & Pelvic Sonography
Renal Sonography
1st trimester Anomaly Scan
Scans & Colour Doppler
Thyroid & Breast
Doppler : Obstetrics, Renal & Peripheral Vessels



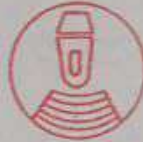

Dr. Shilpa Satarkar
M. D. (Radiology)
Consultant Sonologist
Foetal Medicine Specialist
Regd. No. 70925
Foetal Medicine Foundation (UK) ID 1751

S. FARHEEN SHAIKH / E82371-23-11-10-6 / 10/11/2023 / Visit No 1

Fetal Anatomy

RAIN:

Skull --seen. Normal and smooth. Midline falx -- seen. Normal Choroid Plexus--seen. Normal
No identifiable intracranial lesion.

NECK: No cystic lesion noted around neck.

SPINE :- Developing spine seen well.

FACE:

Orbits seen Facial triangle seen.

HEART:

Rate & rythm is normal. Cardiac situs --- Normal. 4 chamber view is seen.

ABDOMEN:

Stomach shadow seen. Urinary bladder seen. Abdominal situs is normal.

Both kidneys and bladder appeared normal.

LIMBS

Upper limbs three segments and movements seen.

Lower limbs three segments and movements seen.

Impression

A single live intrauterine foetus of 13 wks by CRL.

Placenta fundo-posterior, just touching the os

Risk of Trisomy 21 is (1: 3799) Screen negative

Risk of preeclampsia (1: 435) (FMF)

Risk of FGR (1: 277) (FMF)

Agreed EDD is assigned as per LMP and is 17 / 05 / 2024

Suggested combined screening

Suggested Anomaly scan at 19- 20 wks.

Disclaimer

I have neither detected nor disclosed the sex of foetus to anybody in any form.

With regards.


Dr. SHILPA SATARKAR
MD(RADIOLOGY)

Certified by FMF (UK) for 1st trimester screening.

FMF Id: 175107

Dr. SHILPA SATARKAR
M.D. (RAD)
Regd. No. 70925

Antarang Sonography & Colour Doppler Centre

Antarang', 20, Tilaknagar, Near Sawarkar Chowk, Darga Road, Aurangabad - 431 005.
Mobile : 9764189479, 9022189479



Dr. Shilpa Satarkar

M. D. (Radiology)

Consultant Sonologist

Foetal Medicine Specialist

Regd. No. 70925

Foetal Medicine Foundation (UK) ID 175107

able
& Pelvic Sonography
al Sonography
rimester Anomaly Scan
ans & Colour Doppler
yroid & Breast
oppler : Obstetrics, Renal & Peripheral V essels

ient name	Mrs. FARHEEN SHAIKH	Age/Sex	27 Years / Female
ient ID	E82371-23-11-10-6 / 940411123075	Visit no	1
ferred by	Dr. Nafeesa Idris MBBS.DGO	Visit date	10/11/2023
IP date	11/08/2023, LMP EDD: 17/05/2024 C-EDD: 17/05/2024		

OB - First Trimester Scan Report

LMP : 11 / 08 / 2023

GEST. AGE BY LMP: 13 Wks

oute: Transabdominal and Transvaginal

ingle intrauterine gestation

Maternal

Cervix measured 4.00 cm in length.

Internal os is closed.

Right Uterine	1.32	—●— (28%)
Left Uterine	1.19	—●— (17%)
Mean PI	1.255	—●— (22%)

Fetus

Survey

Placenta fundo-posterior, just touching the os.

Liquor - Adequate

Umbilical cord - Three vessel cord seen

Fetal activity present

Cardiac activity present

Fetal heart rate - 154 bpm

Biometry(Hadlock)

BPD 23 mm 13W 5D (68%ile)	HC 86.6 mm 13W 6D (62%ile)	AC 67.4 mm 13W 3D (67%ile)	FL 10 mm 13W (41%ile)
5% 50% 95%	5% 50% 95%	5% 50% 95%	5% 50% 95%

CRL - 68.1 mm(13W)

IT - 1.4 mm

Aneuploidy Markers

Nasal Bone : Seen

Nuchal translucency : 1.5 mm Normal.

Ductus venosus : No " A " wave reversal.

Tricuspid regurgitation : No TR.

Dr. Shilpa Satarkar

Dr. SHILPA SATARKAR

M.D. (RAD)

Regd. No. 70925

Plot No.51, Dilras Colony, ARIF Colony, Aurangabad - 431001.
Ph. No. - (0240) 2401101