

DR. DHOKE RUPALI / 20231218-115358-39C0 / 18/12/2023 / Visit No 1



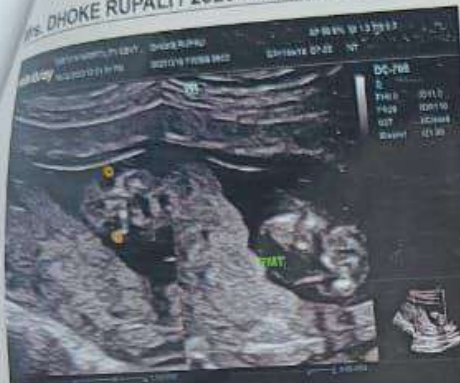

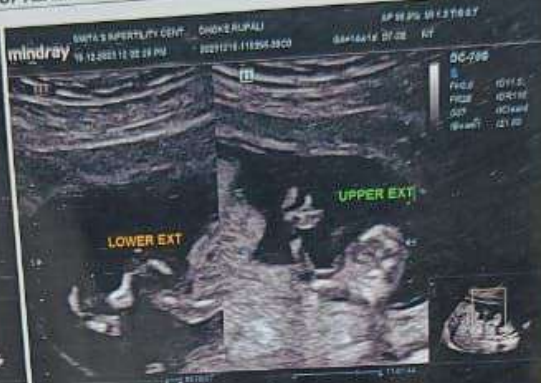

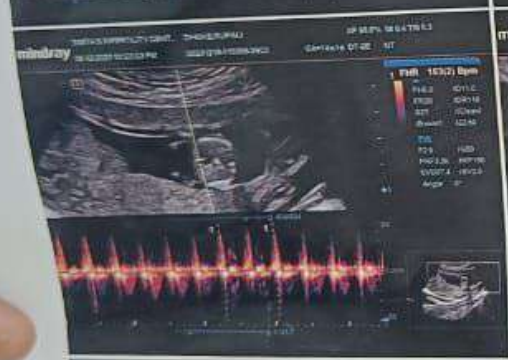

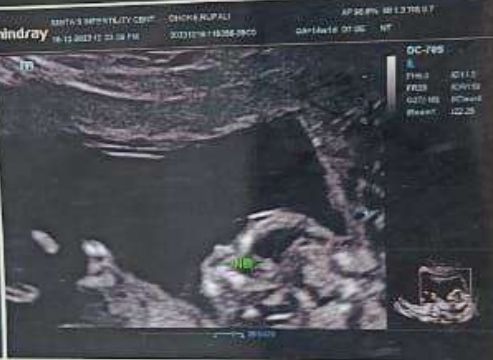

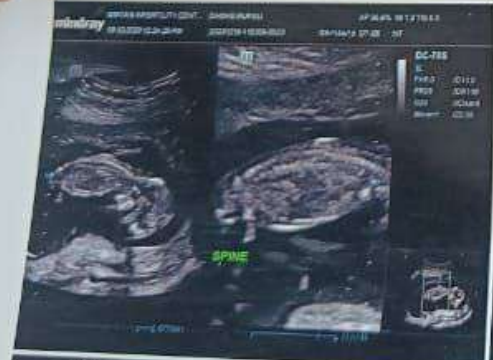

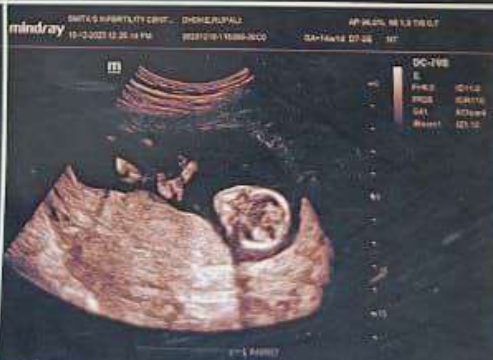

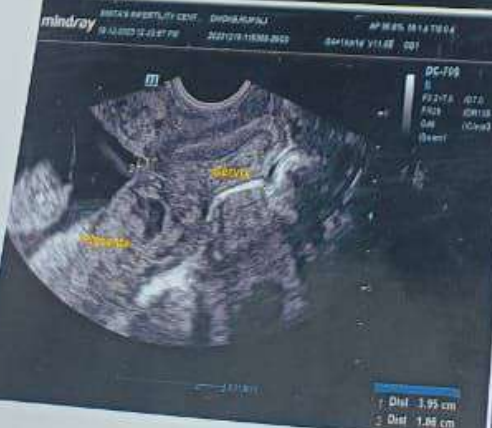

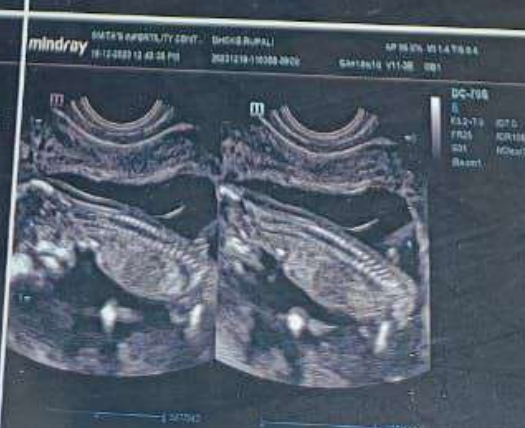

Mrs. DHOKE RUPALI / 20231218-115358-39C0 / 18/12/2023 / Visit No 1



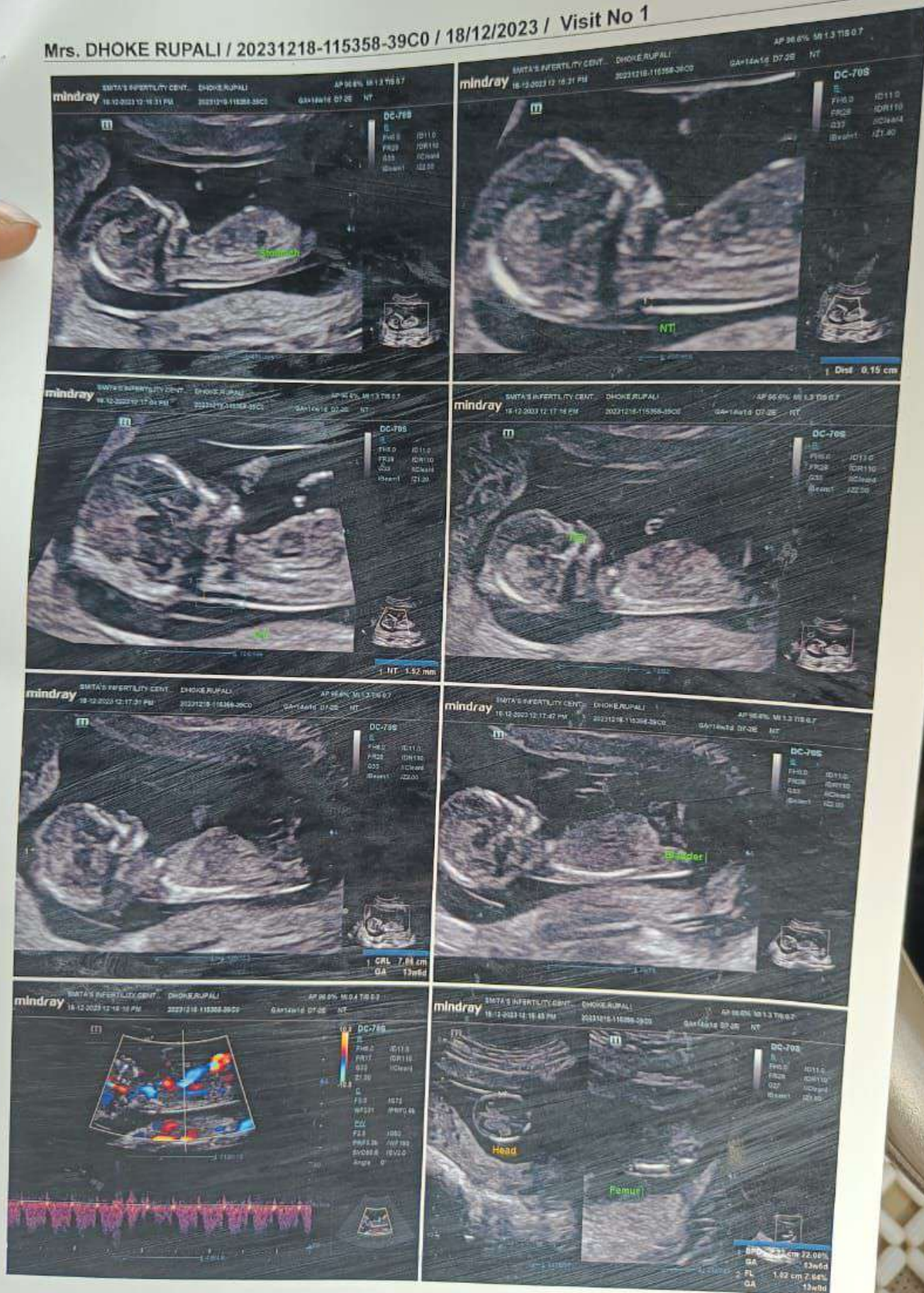

Mrs. DHOKE RUPALI / 20231218-115358-39C0 / 18/12/2023 / Visit No 1

First trimester screening for Downs

Maternal age risk 1 in 1455

Fetus	Risk estimate - NT	Risk estimate - NT + NB
A	1 in 8559	1 in 28529

Disclaimer

*I declare that while conducting ultrasonography/image scanning on this patient,
I have neither detected nor disclosed the sex of her fetus to anybody in any manner.*

Dr. Smita A. Kathale
MBBS, MD (OBGY) Reg.082585
Smita's Infertility Center & Maternity

Dr. Smita A. Kathale

M.B.B.S., M.D. (OBGY)

Consultant Obstetrician, Infertility specialist,
Laparoscopic Surgeon



Patient name	Mrs. DHOKE RUPALI	Age/Sex	22 Years / Female
Patient ID	20231218-115358-39C0	Visit No	1
Referred by	Dr. SMITA KATHALE	Visit Date	18/12/2023
LMP Date	10/09/2023 LMP EDD: 16/06/2024[14W 1D] C-EDD: 19/06/2024[13W 5D]		

OB - Early pregnancy Scan Report

Real time B-mode ultrasonography of gravid uterus done.

Route: Transabdominal

Single intrauterine gestation

Maternal

Cervix measured 3.60 cms in length.

Fetus

Survey

Placenta : Posterior
Fetal activity : Fetal activity present
Cardiac activity : Cardiac activity present
Fetal heart rate - 163 bpm

Biometry(Hadlock)

CRL - 78.4 mm(13W 5D)

BPD - 23.18 mm(13W 6D)

Aneuploidy Markers

Nasal Bone : Present

Nuchal translucency : 1.3 mm Normal.

Ductus venosus : Normal flow.

Tricuspid regurgitation : NO.

Fetal Anatomy

FETAL HEAD , NECK , ST , BL , NB , FEMUR , FACIAL TRIANGLE , ALL FOUR LIMBS SEEN .

Impression

Intrauterine gestation corresponding to a gestational age of 13 Weeks 5 Days

Gestational age assigned as per biometry (CRL)

Menstrual age 14 Weeks 1 Day

Corrected EDD 19-06-2024

Placenta - Posterior

SLIUG AT 13.3 WKS

LAG REDUCED TO 5 DAYS

ANOMALY SCAN ON 29.01.2024

Dr. Smita A. Kathale
MBBS, MD (OBGY) Reg.082585
Smita's Infertility Center & Maternity

Dr. Smita A. Kathale
Reg.No. 082585