

Ref: Dr. Dr. Shankar, Saavde SNS OBGY  
 Study: ST OBST SCAN  
 Examined By: Dr. Anil K. Ingole

Name: Mrs. PDDA CHULEKAR  
 Age: 23 Years  
 Sex: F



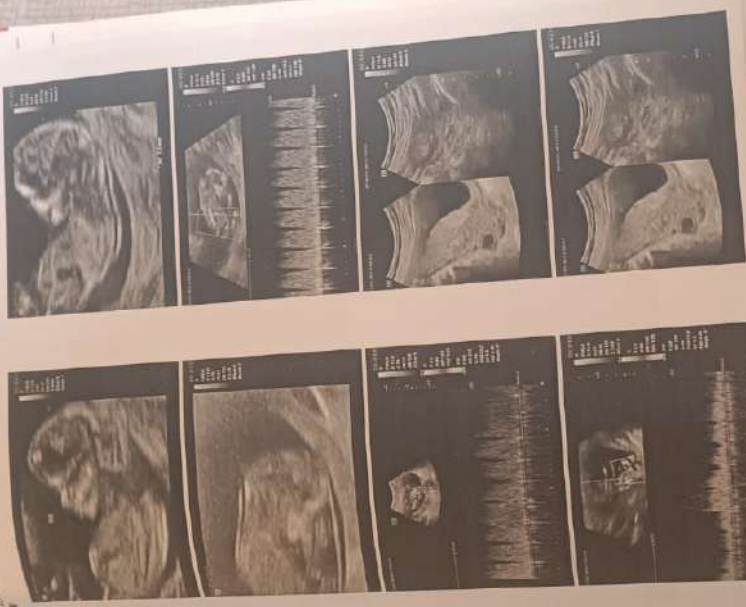

DR. UMMAES  
 Obstetrics & Gynaecology Specialist

Report  
 Pediatric Intensive Care

# AURANGABAD DIAGNOSTIC CENTER

Police Staff Complex, Beside Police Chowk, Police Colony, Near T.V. Center, N-11, Calcutta,  
Aurangabad - 431003  
Phone No: 02402382255

Ref By: Dr. SHAMDE SARODE MS OBGY

Study: NT OBST SCAN

Examined By: Dr. Amit K. Ingle

Name: Mrs. POOJA CHELEKAR

Age: 23 Years

Sex: F

Date: 15 Dec-2023



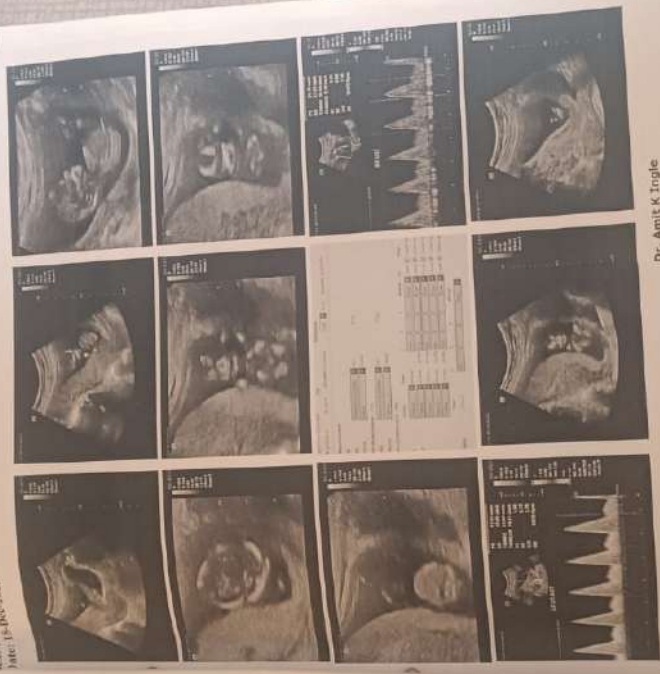

Dr. Amit K. Ingle

Specialty: Pediatric Ultrasonology

Specialty: Endocrinology & Infectious Diseases



## AURANGABAD DIAGNOSTIC CENTER

• Sonography • Fetal Radiology  
• Colour Doppler  
• Anomaly Scan • 3D/4D  
• Fetal Echo  
• Digital X-rays & Procedures

TIMING : 9.00 AM to 9.00 PM Monday To Saturday

Name: Mrs. POOJA CHELEKAR  
Age: 23 Years  
Sex: F  
Date: 18-Dec-2023

Ref By: Dr. Shamalee Sarode MS OBGY  
Study: NT OBST SCAN  
Examined By: Dr. Amit K Ingle

### OBSTETRIC US

LMP- 25.09.2023      GA by LMP- 12 wks 0 days      EDD by LMP- 01.07.2024

E/o single live intrauterine pregnancy with Changing presentation at present.

Cervix is normal, cervical length is 30 mm

Placenta is forming posteriorly, low lying at present reaching up to the os.

Liquor is adequate.

Movements and cardiac activity regular. Cardiac acceleration with movements normal.  
FHR-159/min.

Foetal head, limb buds, pulsatile heart, stomach bubble, orbits, NB, PMT, DV seen. No TR.

### Biometry-

CRL- 64.6 mm      12 wks 6 days

B.P.D- 21.2 mm      13 wks 3 days

H.C - 78.6 mm      13 wks 3 days

A.C. - 68.5 mm      13 wks 4 days

F.L. - 10.2 mm      13 wks 0 days

Average USG gestational maturity 13 wks 1 days. EDD-23.06.2024

NT-thickness 1.1 mm (NT value is 13 percentile for this CRL).

Mean uterine artery PI is 1.410 (33%tile)

**IMPRESSION** -13 wks 1 days single live intrauterine pregnancy with changing presentation.

Advice- follow up anomaly scan and double marker test correaltion

I declare that while conducting the USG on patient I have neither detected nor disclosed the sex of foetus in any way.

Dr. Amit K. Ingle  
Consultant Radiologist

Dr. Neha R. Madle  
Consultant Radiologist

Dr. Anup G. Chawade  
Consultant Radiologist

Police Well Fare Complex, Beside Police Petrol Pump, MGM-TV Center Road, N-10 CIDCO,  
Aurangabad . Ph : 0240-2951501 / 2382255 / 9730556587

Pediatric Intensivist

Ref By: Dr. Shanmug Surend MS OBGY  
Study: NT OBST SCAN  
Examined By: Dr. Amit K Ingole

Name: Mrs. POOJA CHELEKAR  
Age: 23 Years  
Sex: F  
Date: 18-Dec-2023

**Risk assessment**

Risk for trisomies at 11-13 weeks  
Report date: 18-12-2023  
Examination date: 18-12-2023  
Gestational age: 12+5 weeks

**Maternal characteristics**

Age in years: 24  
Previous baby/fetus with T21: No  
Previous baby/fetus with T18: No  
Previous baby/fetus with T13: No  
Measurements at 11-13 w:

Fetal crown-rump length: 64.6 mm  
Nuchal translucency: 1.1 mm  
Fetal heart rate: 159 bpm

**Risks from history only**

Trisomy 21: 1 in 909  
Trisomy 18: 1 in 2500  
Trisomy 13: 1 in 10000

**Risks from history plus NT, FHR**

Trisomy 21: 1 in 5000  
Trisomy 18: 1 in 10000  
Trisomy 13: 1 in 10000

This software is based on research carried out by The Fetal Medicine Foundation. Neither the FMF nor any other party involved in the development of this software shall be held liable for results produced using data from unconfirmed sources. Clinical risk assessment requires that the ultrasound and biochemical measurements are taken and analyzed by accredited practitioners and laboratories.

Signature:  
Paediatric Ultrasonologist

Unit: Medical  
Endoscopy & Intensity Specialist