

AURANGABAD DIAGNOSTIC CENTER

Police welfare Complex, Beside Police petrol Pump, Police Colony, Near T V Center, N-11, Cidco,
Aurangabad - 431003
Phone No: 02402382255

me: Mrs. KARUNA JADHAV
e: 24 Years
x: F
ite: 21-Dec-2023

Ref By: Dr. Shamalee Sarode MS OBGY
Study: NT OBST SCAN
Examined By: Dr. Anup G Chalwade



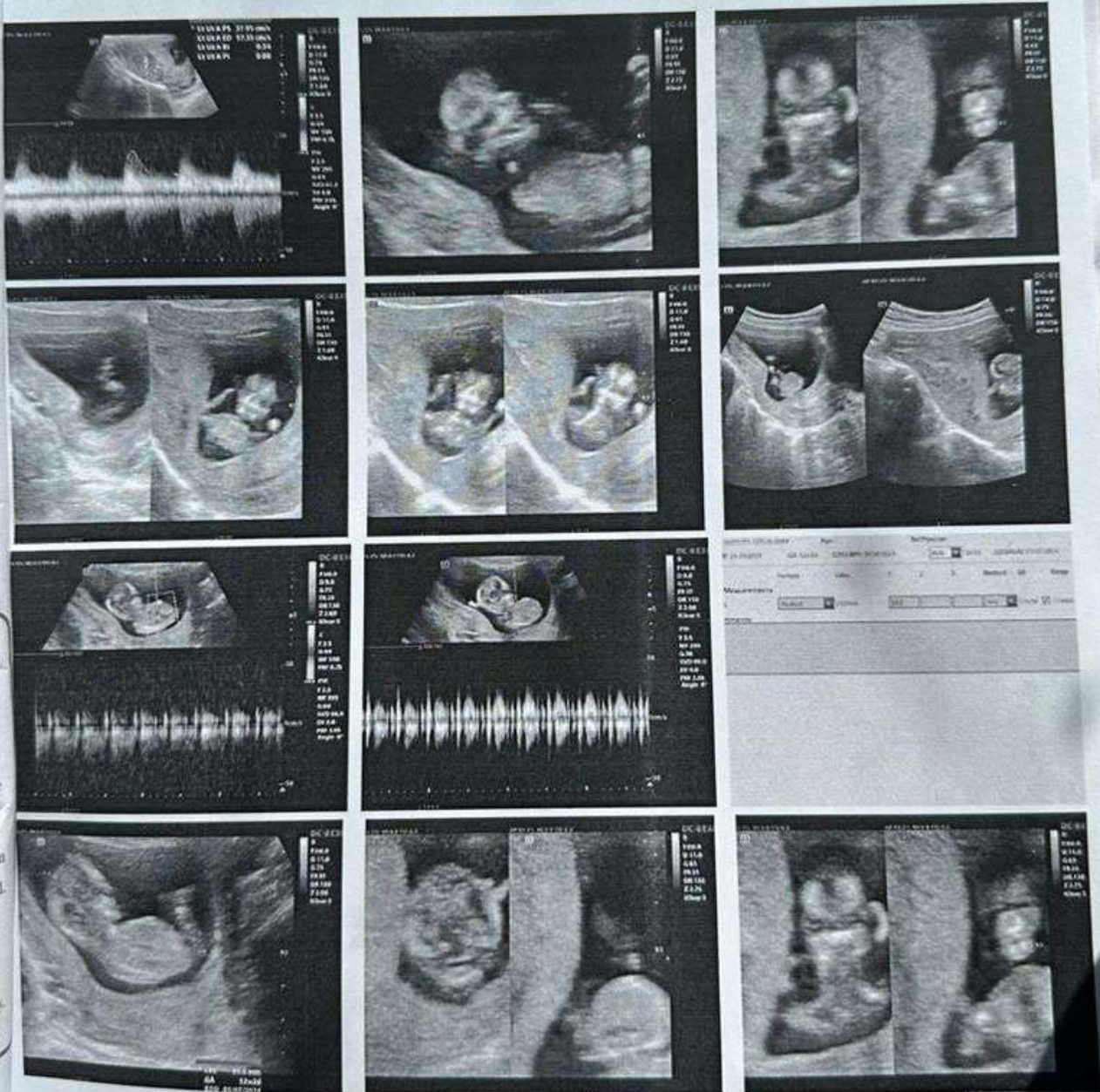

Dr. Anup G Chalwade



AURANGABAD DIAGNOSTIC CENTER

- Sonography • Fetal Radiology
- Colour Doppler
- Anomaly Scan • 3D/4D
- Fetal Echo
- Digital X-rays & Procedures

TIMING : 9.00 AM to 9.00 PM Monday To Saturday

Name: Mrs. KARUNA JADHAV
Age: 24 Years
Sex: F
Date: 21-Dec-2023

Ref By: Dr. Shamalee Sarode MS OBGY
Study: NT OBST SCAN
Examined By: Dr. Anup G Chawade

EARLY PREGNENCY SCAN / NT SCAN

LMP- 24.09.2023

GA by LMP- 12 wks 4 days

EDD-30.06.2024

MATERNAL- INTERNAL OS IS CLOSED . CX IS NORMAL 32 MM .
UTERINE ARTERY PI - RIGHT- 1.13 UTERINE ARTERY PI -LEFT - 0.88
MEAN UTERINE ARTERY PI -1.005(8%tile)

E/O SINGLE LIVE INTRAUTERINE PREGNANCY WITH CHANGING PRESENTATION .
PLACENTA- FUNDAL POSTERIOR LOWER EDGE REACHING UP TO THE OS .
LIQUOR-NORMAL.
FETAL ACTIVITY PRESENT.
FHR- 160 bpm

FETAL BIOMETRY-
C.R.L 59.0 mm 12 WKS 3 DAYS (EDD BY USG- 01.07.2024)

EXTENDED BIOMETRY-
NASAL BONE SEEN.(PMT SEEN).
NT(Nuchal Translucency)-1.4 mm.
DV show normal pattern.
Tricuspid regurgitation - Not seen.

FETAL ANATOMY-
FETAL HEAD, ORBITAL FOSSA, PMT, ALL FOUR LIMBS, ST SEEN.

IMPRESSION -

12 WKS 3 DAYS SINGLE LIVE INTRAUTERINE PREGNANCY .
PLACENTA - FUNDAL POSTERIOR .
LIQUOR- NORMAL

DOUBLE MARKER CO-RELATION & FOLLOW UP SCAN.

I declare that while conducting the USG on patient I have neither detected nor disclosed the sex of foetus in any way.
All anomalies could not be ruled out at this stage of gestation.

Dr. Amit K. Ingle
Consultant Radiologist

Dr. Neha R. Madle
Consultant Radiologist

Dr. Anup G. Chawade
Consultant Radiologist

Police Well Fare Complex, Beside Police Petrol Pump, MGM-TV Center Road, N-10 CIDCO,
Aurangabad . Ph : 0240-2951501 / 2382255 / 9730556587