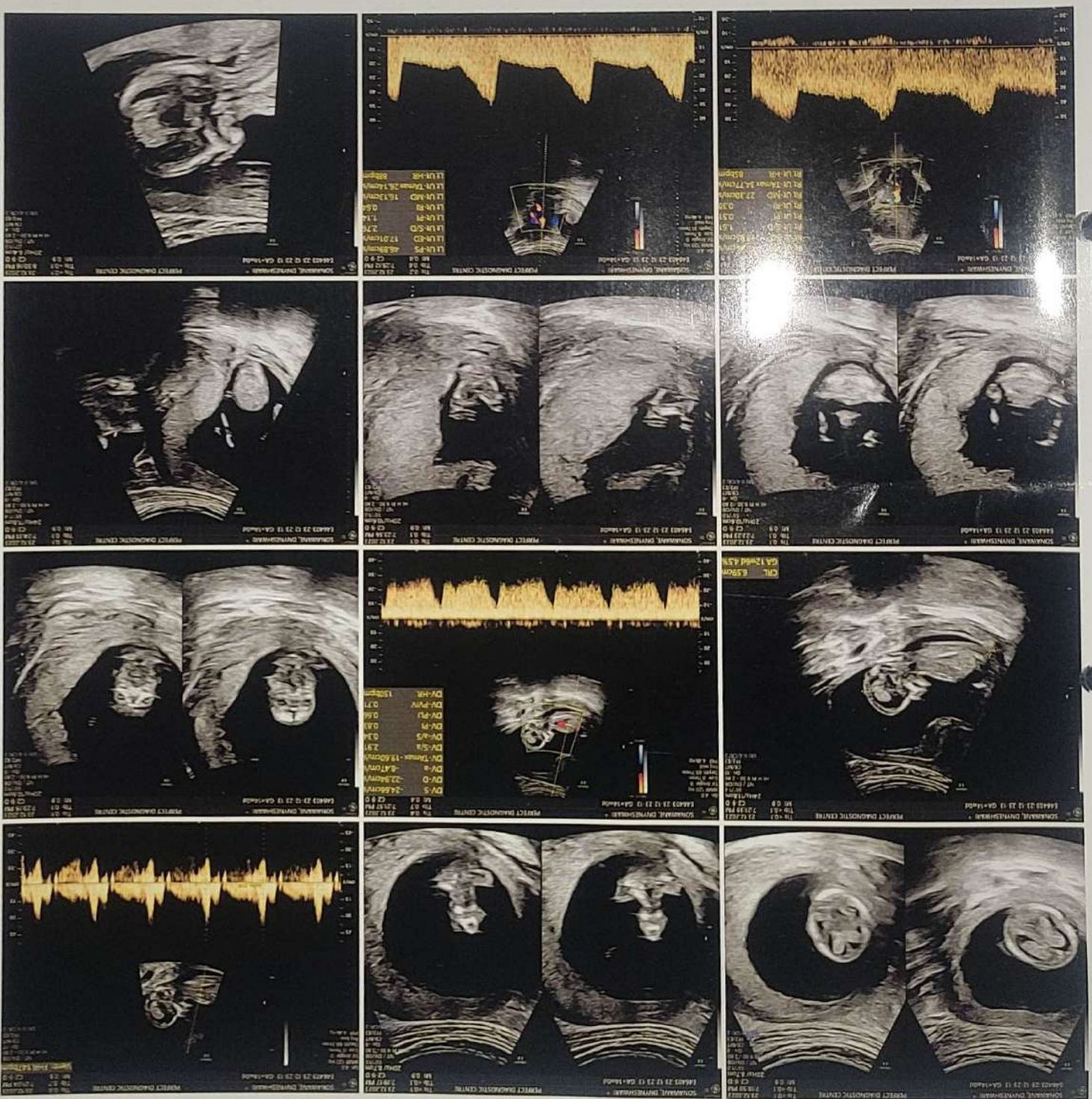




Name		Mrs. SONAWANE DNYNESHWARI	
Patient ID		E46403-23-12-23-13	
Referred by		DR. RAJSHREE PATIL	
Age/Sex	19 Years / Female	Visit No	1
Visit Date	23/12/2023		

name	Mrs. SONAWANE DNYNESHWARI	Age/Sex	19 Years / Female
ent ID	E46403-23-12-23-13	Visit No	1
Referred by	Dr. RAJSHREE PATIL	Visit Date	23/12/2023





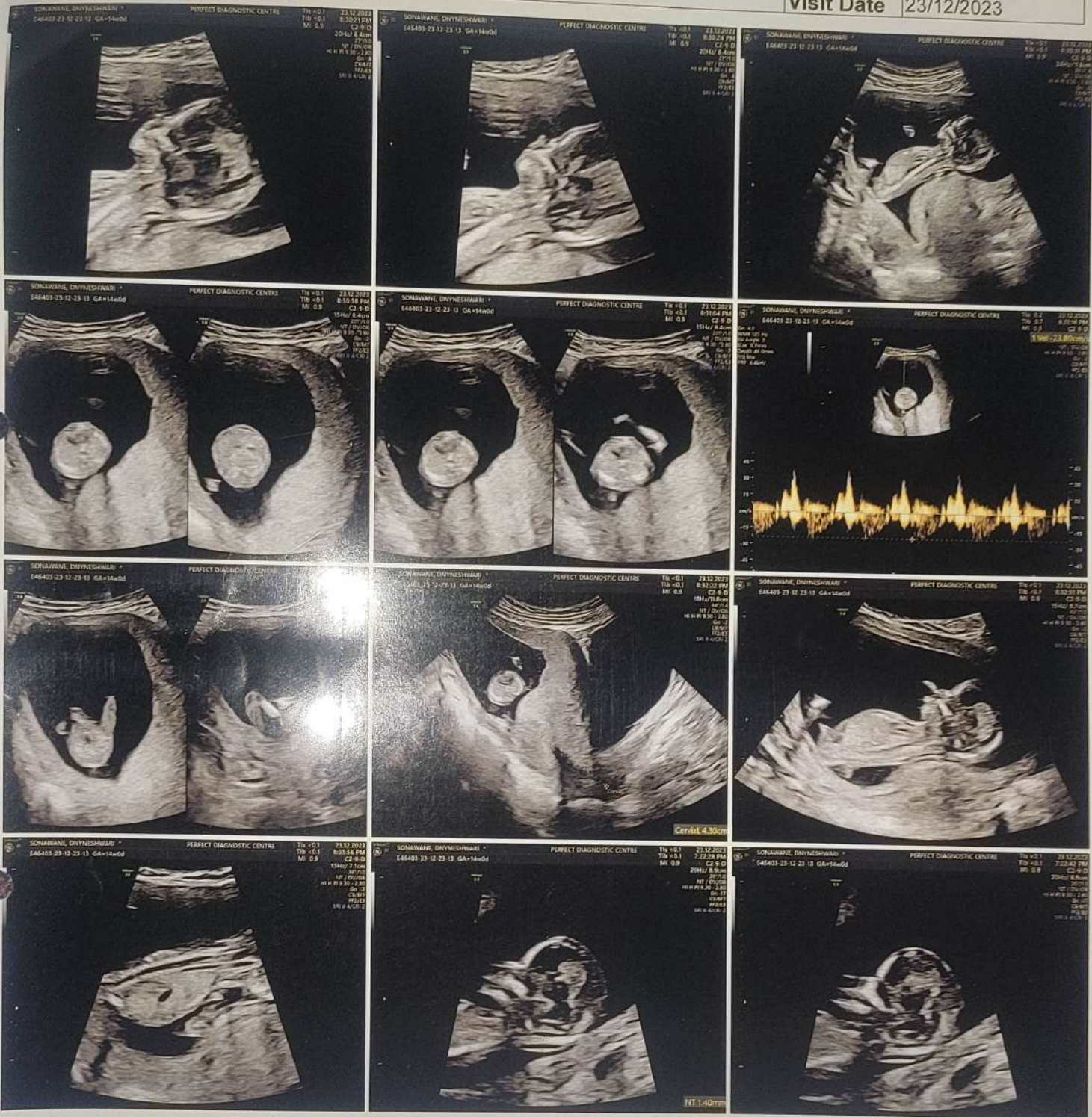

Perfect Diagnostic Centre

Sonography | Colour Doppler | Digital X-Ray | Digital OPG

Dr. Vijay Jadhav MD (Radiodiagnosis) | Dr. Priti Jadhav DMRD, DNB (Radiodiagnosis)

Patient name	Mrs. SONAWANE DNYNESHVARI			Age/Sex	19 Years / Female
Patient ID	E46403-23-12-23-13			Visit No	1
Referred by	Dr. RAJSHREE PATIL			Visit Date	23/12/2023
LMP Date	16/09/2023 LMP EDD: 22/06/2024(14W) | C-EDD: 30/06/2024(12W 6D)				

OB - First Trimester Scan Report

Real time B-mode ultrasonography of gravid uterus done.

Route: Transabdominal

Single intrauterine gestation

Right uterine PI : 0.51.

Left uterine PI : 1.14.

Mean PI : 0.82 (3%ile)

Fetus

Survey

Placenta - Anterior

Liquor - Normal

Fetal activity present

Cardiac activity present

Fetal heart rate - 147 bpm

Low lying at present scan, just reaching upto internal os

Biometry/(Hadlock)

CRL - 65.9 mm(12W 6D)

Aneuploidy Markers

Nasal Bone : Present

Nuchal translucency : 1.4 mm Normal.

Ductus venosus : Normal flow.

Tricuspid regurgitation : Absent.

Fetal doppler

Ductus/Venosus PI : 0.83

Fetal Anatomy

Fetal skull seen. Midline echo and choroid plexuses filling the lateral ventricles are seen. Vertebral bodies demonstrated.

Both orbits appear normal. The retromaxillary triangle is seen. Heart appears in the mid position. Stomach appears normal.

Bladder appears normal. Both the hands and feet are seen.

Impression

Intrauterine gestation corresponding to a gestational age of 12 Weeks 6 Days

Gestational age assigned as per biometry (CRL) EDD 30-06-2024

SUGGEST: DOUBLE MARKER TEST, ANOMALY SCAN AT 19-20 WEEKS

(All measurements including estimated fetal weight are subject to statistical variation.

Not all congenital anomalies can be ruled out in USG.)

Dr. Vijay Jadhav, MD

Registration No. 20060201248

Page #1 - 23/12/23 09:38 PM