

Aasha

AJ - 27/F

Dr. Amita Bhatti

Test - Dull Marker

- 24820703

D.O.B - 14/11/1959

LMP - 28/03/23

Wt - 52 kg.



PNDT/PAT-435/2013

Mob.: 9835491585, 9835217474

SHREE DIAGNOSTICS

Choudhary Sweets Lane, Near UCO Bank, Samanpura, Raja Bazar, Patna-800014

REPORT OF M-MODE / 2 - DIMENSIONAL / DOPPLER / COLOUR FLOW MAPPING /
CONTRAST ECHOCARDIOGRAPHY,

Name : MRS. AASTHA

LMP: 28 09 2023

Date: 18 12 2023

Age Years

Refd By: DR. AMITA BHARTI

MBBS, MS

USG FOR FETAL WELL BEING(NT SCAN)

UTERUS -

Gravid uterus with a single live intrauterine fetus of
CRL— 56.9mm corresponding with 12wks 2days of gest.age in variable lie .
FHR—162 beats/min
E.D.D— 29.06.2024
Nuchal translucency—1.0mm. Nasal Bone—2.6mm.
Cervix— 3.5cm.
Int.os-closed.
Placenta— Posterior, grade '0'.

IMPRESSION: (1)Gravid uterus with a single live intrauterine fetus of 12wks 2days of gest.age.

(2)Nuchal translucency—1.0mm. Nasal Bone—2.6mm.

(3)Normal continuous flow pattern seen in ductus venosus.

(4)Fronto-maxillary facial angle—84degrees.

(5)Normal low resistance flow seen in both uterine arteries.Right ut. art. PI - 1.00
Left ut. art. PI - 0.84

(6)Intracranial translucency—1.95mm.

(7)No evidence of tricuspid regurgitation noted.

I, Mrs.AASTHA declare that while undergoing ultrasound, I do not want to know the sex of my fetus.

I DR. JAISHREE declare that while conducting ultrasound on Mrs.AASTHA I have neither Detected nor disclose the sex of her fetus to anybody in any manner.

Radiologist

Dr. Jaishree

MBBS DMRD

Reg. no BCMR 31018

Note: This study does not guarantee detection of all congenital anomalies. Detection of fetal anomalies depends on the gest.age fetal position, adequacy of liquor & other variables at the time of scanning. An anomaly can also be missed due to changing fetal position. p. in relation to fetal limbs & heart. Hence all congenital anomalies may not be detected on a single scan. This study does not include fetal echo. Hence cardiac anomaly cannot be entirely excluded.

Dr. Jaishree
M.B.B.S., D.M.R.D.
CONSULTANT RADIOLOGIST
& SONOLOGIST

Facilities : • ECG • Digital X-Ray (300 MA Siemens) • All Contrast Studies (IVP, RGU, MCU, HSC etc.)
• USG (Ultrasound) • Colour Doppler • Echo Doppler • Trans Vaginal USG (TVS) • Vascular Doppler • TMT • PFT • Holter
Time : 9.30 AM to 7.30 PM (Monday to Saturday); 9.30 AM to 1.30 PM (Sunday)

(Please co-relate clinically. not for medico-legal purpose)



एडभांस ऑर्थोपेडिक एण्ड मेटरनिटी सेन्टर



पाटलिपुत्रा स्टेशन, पानी टंकी के सामने, गौधी नगर, रोड नं-5B, पटना

Contact No.- 9006982665

डॉ० अमिता भारती
Dr. Amita Bharti

M.B.B.S. (Hons.)
M.S. (Gyne & Obst.) PMCH (Patna)
Trained in Infertility & Ultrasound
Senior Resident -PMCH Patna
Fellowship in Cosmetic Gynaecology &
Sexual Medicine

स्त्री एवं प्रसूति रोग विशेषज्ञ

Timing - 09.00 AM - 01.00 PM

BCMR-34221



डॉ० पी० के० झा
Dr. P. K. Jha

MBBS, MS (ORTHO) PMCH PATNA
Ex Senior Resident, NMCH, Patna
Ex Asst. Professor, ANMCH, GAYA
Arthroplasty and Arthroscopy Specialist
Ilizarov Specialist

हड्डी, जोड़ एवं नस रोग विशेषज्ञ

Timing - 12.00 AM - 1.00 PM

4.00 PM - 7.00 PM

(मंगलवार और बुधवार बंद)

BCMR-33222

Name Aastha Age 27 years

Address Kijang Nagar Weight 53 Kg Pulse B.P. 110/70

Regd. No.

Date 18.12.2023

C/O 2 1/2 months pregnancy

backache.

G/E p, i, o chest
CV S3 NAD

NT scan
Double marker test

P/A
ut 14 week
EB +

flow 1. Tab. Biopreg F-1X1

2. Tab. vit D₃ (2000 IU) -1X1

3. Sy. hiv-52 DS -1X1X2

4. Tab. Doxinalt - 2tab stat
at bed time

5. Mehegesic oil to apply locally.

Tot 1 month

विहटा क्लिनिक :- विहटा चौराहा, आरा रोड, प्रत्येक बुधवार एवं शनिवार 12:00 AM से 4:00 PM तक

पटना क्लिनिक :- प्रत्येक दिन सुबह 9:00 AM से 1:00 PM बुधवार एवं शनिवार छोड़कर

स्वास्थ्य कार्ड पर बी० पी० एल० मरीजों का मुफ्त इलाज

आयुष्मान भारत के तहत गोल्डेन कार्डधारी को मुफ्त इलाज एवं ऑपरेशन की सुविधा।



एडभांस ऑर्थोपेडिक एण्ड मेटरनिटी सेन्टर



पाटलिपुत्रा स्टेशन, पानी टंकी के सामने, गाँधी नगर, रोड नं-5B, पटना

Contact No.- 9006982665

डॉ० अमिता भारती
Dr. Amita Bharti

M.B.B.S. (Hons.)
M.S. (Gyne & ObsL) PMCH (Patna)
Trained in Infertility & Ultrasound
Senior Resident -PMCH Patna
Fellowship in Cosmetic Gynaecology &
Sexual Medicine

स्त्री एवं प्रसूति रोग विशेषज्ञ

Timing - 09.00 AM - 01.00 PM

BCMR-34221



24 घंटे सेवा उपलब्ध है।
फीस 25 दिन पर लगेगा।

डॉ० पी० के० झा
Dr. P. K. Jha

MBBS, MS (ORTHO) PMCH PATNA
Ex Senior Resident, NMCH, Patna
Ex Asst. Professor, ANMCH, GAYA
Arthroplasty and Arthroscopy Specialist
Ilizarov Specialist

हड्डी, जोड़ एवं नस रोग विशेषज्ञ

Timing - 12.00 AM - 1.00 PM

4.00 PM - 7.00 PM

(मंगलवार और बुधवार बंद)

BCMR-33222

Name Rastha Age 27

Address Nigay Nagar Weight Pulse B.P. 110/70

Regd. No.

Date 15/11/23

C/O 1 1/2 months amenorrhoea & dyspepsia

M/H - LMP - 28.09.2023

EDD - 05.07.2024

O/H - G, P

G/E p+, r, o chest
CVS 3NA's

P/A
NAD

Hb%
urine < R
GCT 2 hrs
after 75gm glucose
serum TSH
HCV, HBS Ag
HCV, VDR L
USG for FWS

1. Tab. Biopreg F - 1x1 for 1 month
2. Tab. Doxinate - 2 tabs stat at
bed time for 1 month
3. Sy. hiv-52DS - 1757 x 2 times daily
for 1 month

विहटा क्लिनिक :- विहटा चौराहा, आरा रोड, प्रत्येक बुधवार एवं शनिवार 12:00 AM से 4:00 PM तक

पटना क्लिनिक :- प्रत्येक दिन सुबह 9:00 AM से 1:00 PM बुधवार एवं शनिवार छोड़कर

स्वास्थ्य कार्ड पर बी० पी० एल० मरीजों का मुफ्त ईलाज

आयुष्मान भारत के तहत गोल्डेन कार्डधारी को मुफ्त ईलाज एवं ऑपरेशन की सुविधा।



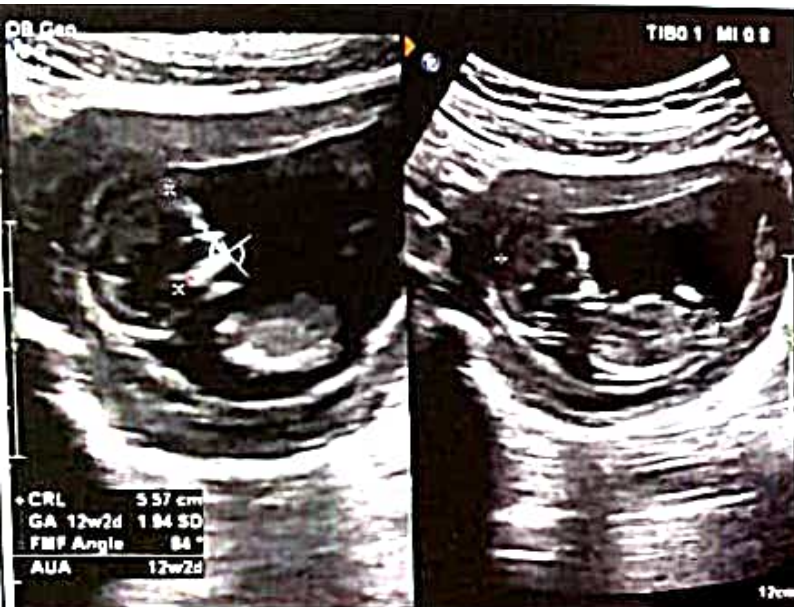

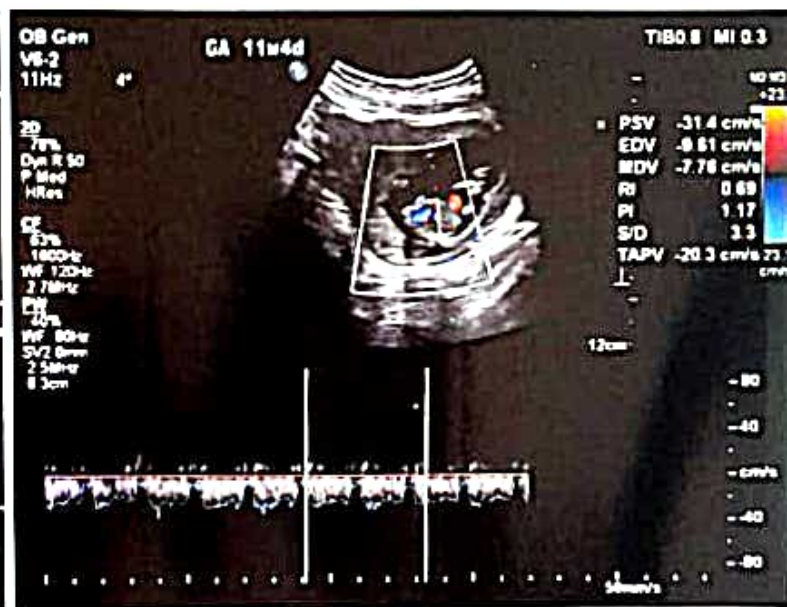

Patient Demographics

ASTHA P.J. SILLAMILLI SINGH Study Date: 09/13/2023
Patient ID: 001702082250

Age: Gender:

OB Summary

ASA Class 1
Cervix 3cm
LMP 08/01/2023
EDD 04/01/2024

Estimated Fetal Weight 1.8kg
Estimated Fetal Length 35cm
Estimated Fetal Head Circumference 21cm

OB Measurements and Calculations

Fetal Measurements

Fetal Biometry and Growth

CR	14.0 cm	GA	12w2d	Amniotic	Index	SD	Estimated Fetal Weight
CR	14.0 cm	12w2d	1.84 SD				
CR	14.0 cm	12w2d	1.84 SD				

Signature: _____ Date: _____

ASTHA P.J. SILLAMILLI SINGH 09/13/2023 Printed: 09/13/2023 10:00 AM



