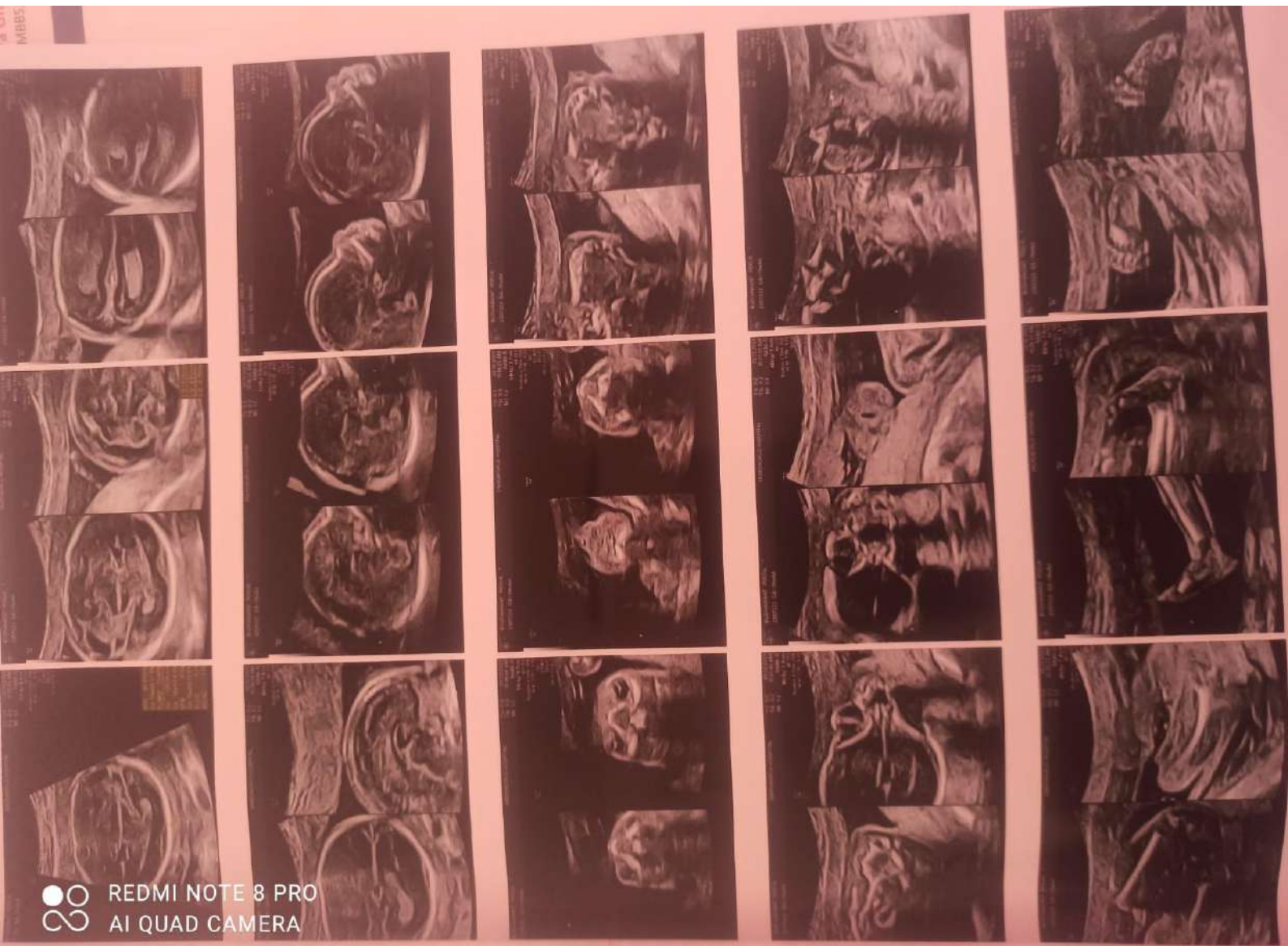




Mrs. POOJA BUDHAWANT / 2207222 / 25/12/2023 / Visit No 5

Fetal Anatomy

Head

Right lateral ventricle measured 5 mm

Left lateral ventricle measured 8.8 mm

Cisterna magna measured 4.8 mm

Midline falx seen.

Both lateral ventricles appeared normal.

Posterior fossa revealed a normal shaped cerebellum with normal trans - cerebellar diameter. No cisterna magna seen.

No identifiable intracranial lesion seen.

In the mid sagittal plane, the corpus callosum is visualised and appeared normal for GA.

The pericallosal artery appeared normal.

Neck

Fetal neck appeared normal.

Spine

Entire spine visualised in longitudinal and transverse axis. Vertebrae and spinal canal appeared normal.

Face

Face: Orbits, premaxillary triangle, mandibular gap seen. Palate and mandible appears normal.

Eyes and lens appear normal.

Fetal face appeared normal.

Fetal face seen in the coronal and profile views.

Both orbits, nose and mouth appeared normal.

Thorax

Both lungs seen.

No evidence of pleural or pericardial effusion.

No evidence of SOL in the thorax.

Both lungs appeared normal.

Heart

Heart appeared normal.

Heart appears in the mid position.

Normal cardiac situs. Four chamber view normal.

Outflow tracts appeared normal.

Four chamber view:

- Both atria of equal size
- Both ventricles of equal size
- Interventricular septum intact
- Foramen ovale - patent, normal right to left flow.
- Both atrio-ventricular valves appeared normal with equal flow.
- Descending thoracic aorta on left side.

3V and 3VTV :-

PROLIFERANT / 220722 / 25/12/2023 / Vial No 5

- Three vessels seen (pulmonary artery, aorta and superior vena cava)
- Normal alignment and arrangement.
- Antegrade flow in aortic and ductal arch.

Abdomen

- Abdominal situs appeared normal.
- Stomach and bowel appeared normal.
- Normal bowel pattern appropriate for the gestation seen.
- No evidence of ascites.
- Abdominal wall intact.

KUB

- Right and Left kidneys appeared normal.
- Bladder appeared normal.

Extremities

- All fetal long bones visualized and appear normal for the period of gestation.
- Both feet and hands appeared normal.

Impression

Single viable intrauterine pregnancy of 19.0 wks.
Gestational age assigned as per LMP - 08/08/2023 ~ 19.6 wks
EDD - LMP - 14/05/2024
EDD - biometry - 20/05/2024
Estimated fetal weight according to: - BPD, HC, AC, FL :- 276 gms 13.6 %.
HC - <5%
Mean uterine artery PI - 71 %.

Advice: - Follow up at
Quadruple / NIPT

LIF-58, 7CV1 cyst

Disclaimer
I declare that while conducting ultrasonography/image scanning on this patient,
I have neither detected nor disclosed the sex of her fetus to anybody in any manner.

Dr. Ganesh Palaskar
MBBS, MD (Radiology)
Reg. No. 2000/02/0870
PMF ID: - 202130

ENDOWORLDTM HOSPITAL Pvt. Ltd.

Department of Radiology

Dr. Rinku Palaskar
MBBS, MRCRAN (UK)
Fetal Medicine Consultant
Reg. No. 1006123078

Patient name	Ms. PUSPA BUDHWANT	Age/Sex	23 Years / Female
Patient ID	220222	Visit no.	5
Referred by	Dr. ANCHANA GADEKAR	Visit date	26/12/2023
LMP date	06/07/2023 (LMP EDD: 14/05/2024 (19W 6D))		

OB - 2/3 Trimester Scan Report

Indication(s)

G1 - PP Spontaneous Conception
RTS - Not done.

Real time B-mode ultrasonography of gravid uterus done.

Route: Transabdominal

Single intrauterine gestation

Maternal

Cervix measured 3.70 cm in length.

Right Uterine	0.96	←→	(12%)
Left Uterine	1.73	←→	(97%)
Mean PI	1.345	←→	(71%)

Fetus

Survey

- : Changing
- : Presentation
- : Placenta
- : Adequate
- : Liquor
- : Three vessel cord
- : Fetal activity present
- : Cardiac activity present
- : Fetal heart rate - 149 bpm

Biometry (Hadlock, Mediscan)



TCD: 19.26 mm

Placental Markers

Placental Bone: Present

Placental Fold: 3.7 mm - Normal