



Name: Mrs. Anitee Pater
Age: 20 Sex: f Date: ,

LMP. - June last.
Weight. - 60kg.
Baby -
M.no. 4826159005

Quadrantal morbar

Height — 4.6

Weight — 60 kg.

D.O.B. — 03/07/1992





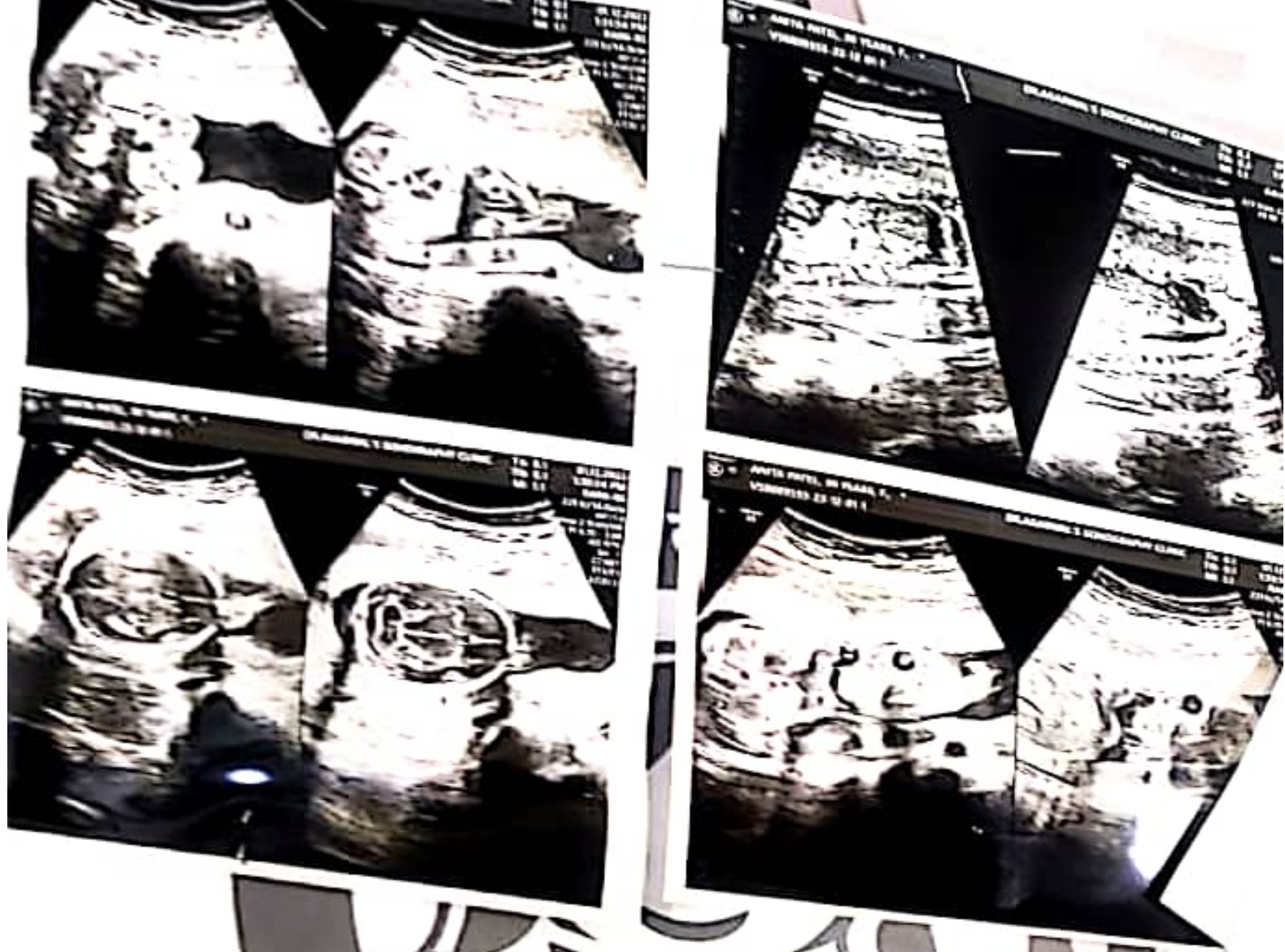

DR. AGARWAL'S X-RAY & SONOGRAPHY



Dr. ANIL AGARWAL

M.B.B.S., D.M.R. (Emeritus Member IRIA)
SENIOR CONSULTANT RADIOLOGIST
Reg. No.: CGMC 1191/2007

Dr. ESHA AGARWAL

M.B.B.S., D.N.B. (Radiodiagnosis)
CONSULTANT RADIOLOGIST
Reg. No.: CGMC 3917/2012

01-December-2023

Mrs. Anita Patel, 30 Years, F.
Ref Dr. Anil Thakral, M.S. (ENT).

OB - 2/3 TRIMESTER SCAN REPORT :

LMP - ?

Indication (s):

- 12- Assessment of liquor amnii.
- 17- Evaluation of fetal growth parameters, fetal weight and fetal well being.

Route: Transabdominal.
Single Intrauterine gestation.

Maternal Survey:

Cervix - 5.1cms in length.
Internal os - closed

Fetal Survey:

Presentation - Cephalic, fetal spine on maternal right side.
Placenta - Anterior, not low lying.
Liquor - Normal
Fetal activity - Present.
Cardiac activity - Present.
Fetal heart rate - 142bpm.
Umbilical cord - Two arteries and one vein.

Single loop of umbilical cord around fetal neck seen at the time of examination.

Biometry (Hadlock):

BPD - 44.39mm. (Corresponds to 18 wks 4 days)
HC - 158.62mm. (Corresponds to 18 wks 5 days)
AC - 135.08mm. (Corresponds to 19 wks 0 day)
FL - 28.35mm. (Corresponds to 18 wks 5 days)

Estimated Fetal Weight - 259 +/- 38 gms.
Average ultrasound age - 18 weeks, 5 days.
USG guided EDD - 28.04.2024

Page 1/2

Contd..



DIGITAL X-RAY

O. P. G.

ULTRASONOGRAPHY

Junl Line, Bilaspur (C.G.) 495 001, Phone : 07752-224252

This is only a professional opinion & not the diagnosis. Findings should be correlated clinically. Not for Medical Legal purpose.