

23/1/24

① Mrs. Shanti Chouksey

Age - 29 y/f

Double Marker

DOB - 19/09/1994

LMP - 19/10/2023

Height - 5'4"

Weight - 73.1 kg.

risar,
0788
: lsr@l

th Co
0788-
isdbh

ood S

REPO

GE: 2

PHY O

weeks

168 b/m



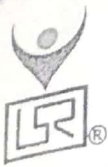

Life Care

SCAN & RESEARCH CENTRE
DIAGNOSTIC CENTRE

Om Parisar, Arya Nagar, Durg (C.G.) 491 001
Ph : 0788-2355701, 2355702, Mo.: 8349999518
E-mail : isr@lifecarescan.com | website : www.lifecarescan.com
Shivnath Complex, Beside Chouhan Estate, Bhillal (C.G.) 490 023
Ph : 0788-4910002, 4910003, Mo.: 9109176001
E-mail : isdbhillal@gmail.com | website : www.lifecarescan.com
Free Blood Sample Collection From Home, 24x7 Service

TEST REPORT

Reg. No : 151223/202
NAME : MRS. SHRUTI CHOUKSEY
REF. BY. : DR. MANSI GULATI

AGE : 29 YEARS

Date: 23.01.2024
SEX : F

TYPED BY - SV

ULTRASONOGRAPHY OF GRAVID UTERUS

- ❖ Two intrauterine gestational sacs are seen.
- ❖ Intertwine membrane seen.
- ❖ Lambda sign seen.

Fetus (A) maternal right side

- ❖ Good decidual reaction.
- ❖ Single live fetus is seen.
- ❖ CRL measures 6.10 cm, corresponds to 12 weeks 4 days.
- ❖ Fetal cardiac activity is noted. Heart rate 168 b/min.
- ❖ Nuchal translucency - 1.5 mm.
- ❖ Nasal bone (2.3 mm) seen.
- ❖ Ductus venous flow normal.
- ❖ No evidence of TR is noted.
- ❖ Placenta - Forming posteriorly

Fetus (B) maternal left side

- ❖ Good decidual reaction.
- ❖ Single live fetus is seen.
- ❖ CRL measures 6.06 cm, corresponds to 12 weeks 4 days.
- ❖ Fetal cardiac activity is noted. Heart rate 177 b/min.
- ❖ Nuchal translucency - 1.4 mm.
- ❖ Nasal bone (2.2 mm) seen.
- ❖ Ductus venous flow normal.
- ❖ No evidence of TR is noted.
- ❖ Placenta - Forming anteriorly.
- ❖ OS closed.
- ❖ Both ovaries appear normal in size and echotexture.
- ❖ Cervix (3.4 cm) and vagina appears normal.
- ❖ No adenexal mass lesion noted.
- ❖ Urinary bladder shows normal uniform wall thickness with smooth inner margin.

P.T.O.

Pathological Investigation/Radiological Impression are merely opinion and the final diagnosis as they are based on available auto generated/ imaging finding. These opinions should be correlated with clinical findings a review of further evaluation may be sought whenever considered appropriate.
Condition of Reporting: 1. It is presumed that the specimen belongs to the patient named in the test request form. 2. A test request might not be performed for following reasons: a. Insufficient specimen quality b. Unacceptable specimen quantity c. Specimen type d. Test cancelled either on request of patient or doctor or because of incorrect code, test name or specimen received. It is expected that a fresh specimen will be sent for the purpose of repeating the test.