

# MANUSHREE IMAGING CENTRE

Dr. Mayank Ujjaliya

MD Radiodiagnosis

Reg. No.: MP-16150

Ex. Consultant Radiologist

Bansal Hospital, Bhopal

Ex. SR. PGIMER Chandigarh

Ex. Consultant Star Hospital, Ahmedabad

Pt. Name:	MRS. PANKHURI TAMRAKAR	Age/Sex:	30 Years /Female
Ref. By:	DR. ASTHA RAGHUVANSHI	Date:	24/01/2024

## TARGET SCAN OF PREGNANCY FOR FOETAL ANOMALY

LMP: 05.09.2023      GA by LMP- 20w 1d

Single live foetus in breech presentation and longitudinal lie at the time of scan.

### Foetal Parameter:

BPD measures	53mm corresponding to	22weeks and	2days
HC measures	192mm corresponding to	21weeks and	3days
AC measures	165mm corresponding to	21weeks and	4days
FL measures	33mm corresponding to	20weeks and	4days
Composite gestational age by sonography		21weeks and	3days
Expected date of delivery by sonography		02/06/2024	
Effective fetal weight is approximately		407gm ± 59gm	

**Foetal cardiac activity:** is regular. Foetal heart rate is 150 beats/min. Foetal body and limb movements are normal.

**Placenta:** is on **Posterior** uterine wall shows **grade- I** maturation.

**Umbilical cord:** 3 vessels cord is seen. Placental insertion is central. No loop of cord around the neck is seen.

**Liquor:** is adequate in amount. AFI measures 13 cm.

**Internal os:** is closed. Cervix is normal in length (4.0 cm). Endocervical canal appears normal.

**Head:** Appears normal in size and shape. Intracranial assessment of cerebral parenchyma, thalamus, basal ganglia and cerebellum is normal. Transcerebellar distance is normal. Both lateral ventricles appear normal in size and show brightly echogenic choroid plexuses. Cavum septum pellucidum and midline falx are well visualized. Cisterna magna is normal. No SOL is seen. No encephalocele detected.

**Spine:** Full length of the vertebral column is visualized and appears normal. Posterior elements are seen as parallel bands of echoes with normal flaring in cervical region and convergence in sacrum. No evidence of spina bifida and sacral agenesis seen.

**Face:** Fetal face was visualized in profile and coronal scans. Anatomic assessment for forehead, orbits, eyeballs, lenses, nasal bone, lips, maxilla, hard palate and mandible is done. No gross facial anomaly detected. Intraorbital distance is normal.

Shop No. 4, CI Square, Kolar Road, Bhopal

Ph.: 0755-3597661, 9303614620

Timing : 9:00 am to 9:00 pm

Sunday : 10:00 am to 12:00 pm

# MANUSHREE IMAGING CENTRE

**Dr. Mayank Ujjaliya**

MD Radiodiagnosis

Reg. No.: MP-16150

Ex. Consultant Radiologist

Bansal Hospital, Bhopal

Ex. SR. PGIMER Chandigarh

Ex. Consultant Star Hospital, Ahmedabad

**Neck:** The anterior, posterior and lateral masses of neck are well appreciated. No cystic lesion is visible around the fetal neck. Nuchal thickness is normal.

**Heart:** Normal cardiac size, situs & position.

**Chest:** The thorax is assessed for the chest wall, lungs, mediastinum and diaphragm. Both lungs are echogenic, no lung cyst or SOL seen. No evidence of pleural or pericardial effusion seen. Fetal diaphragm is seen as smooth hypoechoic band of tissue. No diaphragmatic hernia seen.

**Abdomen:** Abdominal circumference is normal. Anterior abdominal wall appears intact. No evidence of omphalocele/gastroschisis seen. Liver, GB & spleen appear normal. Fetal stomach and bowel loops appear normal. No evidence of ascites seen.

**KUB:** Both kidneys appear normal in size, No evidence of pelvicalyceal dilatation seen. Urinary bladder appears normal in size.

**Limbs:** All four limbs are seen and appear normal for the period of gestation. The bones and soft tissues in proximal, mid and distal segments of both upper and lower limbs are normal. Digit count not included in this scan.

Right uterine artery PI-0.80 Left uterine artery PI-0.93. Mean PI-0.86 (Normal).

**Impression:** Intrauterine single live fetus of 21 weeks and 3 days duration  $\pm$  2 weeks. No gross foetal anomaly seen.

Expected date of delivery by sonography

02/06/2024

I, Dr. MAYANK UJJALIYA, MD, declare that while conducting USG, I have neither declared nor disclosed the sex of her fetus to anybody in any manner. (It must be noted that detailed fetal anatomy may not always be visible due to technical difficulties related to fetal position, amniotic fluid volume, fetal movements, maternal abdominal wall thickness & tissue echogenicity. Therefore all fetal anomalies may not be detected at every examination. Patient has been counselled about the capabilities & limitations of this examination. This report is not for medico-legal purpose. Fetal ECHO and digits count is not done in this study.)

  
**DR. MAYANK UJJALIYA**  
MD (MP-16150)  
Consultant Radiologist.

Shop No. 4, CI Square, Kolar Road, Bhopal  
Ph.: 0755-3597661, 9303614620

Timing : 9:00 am to 9:00 pm  
Sunday : 10:00 am to 12:00 pm







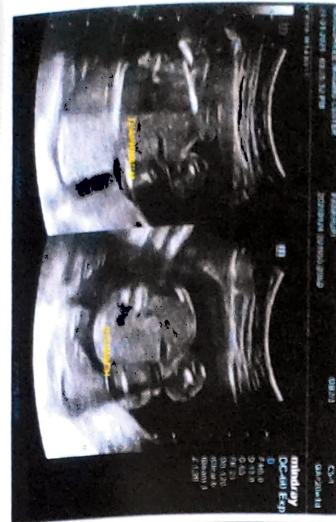

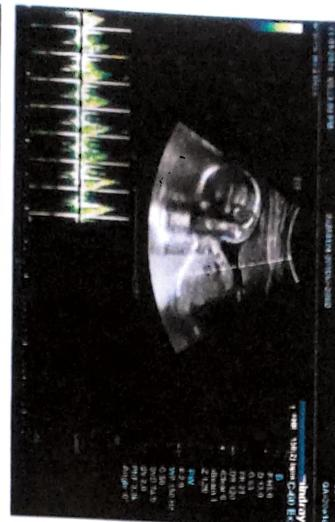

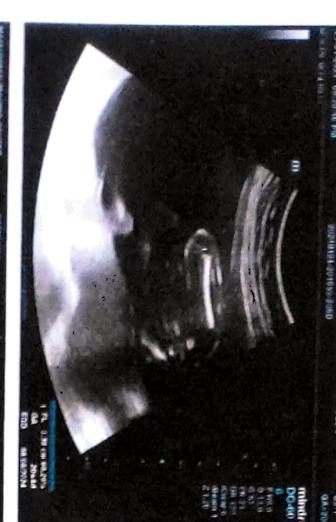

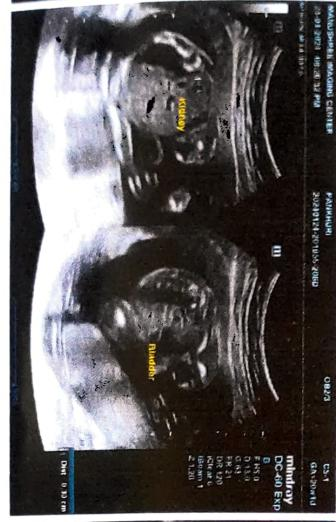

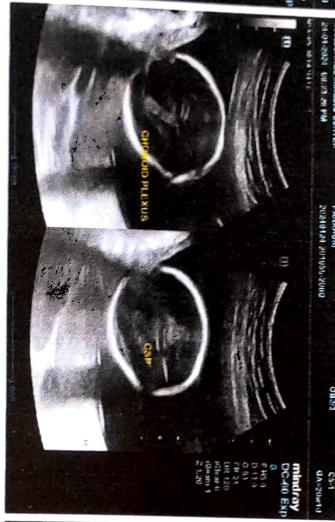

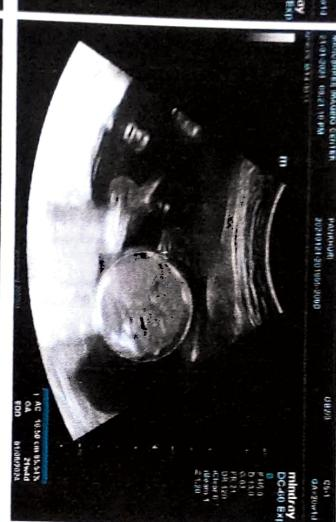

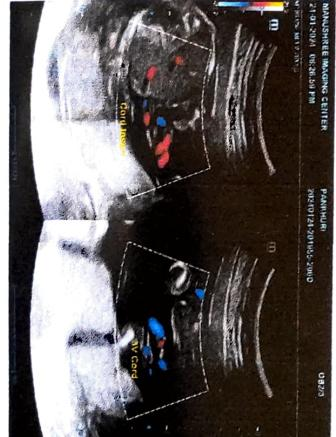

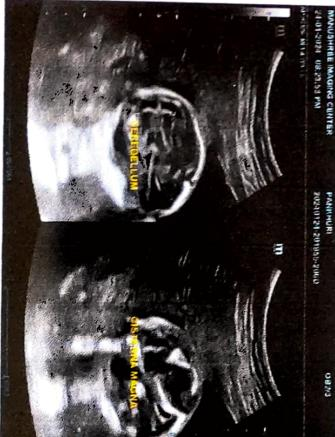

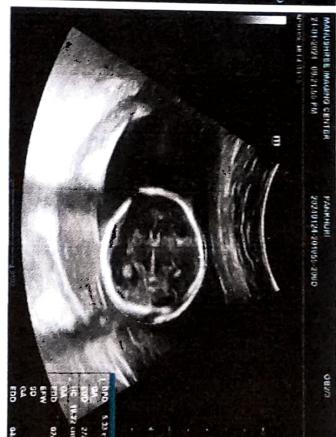

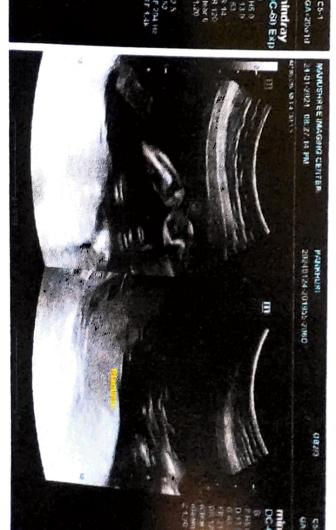

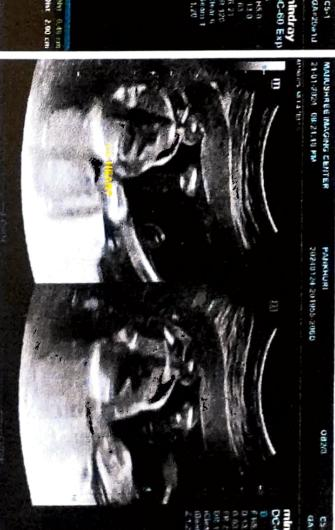

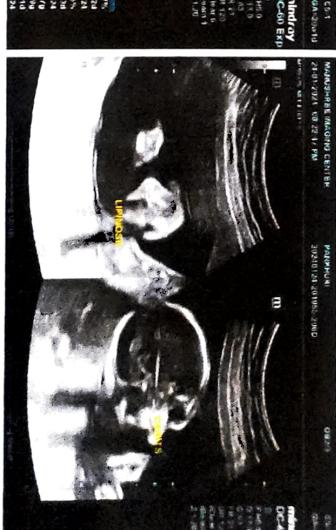

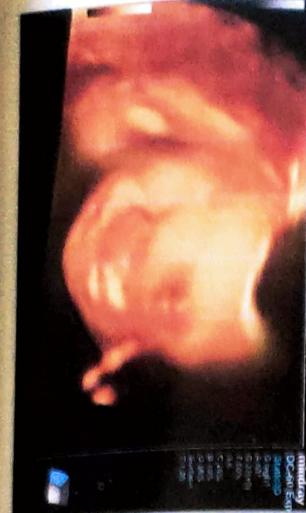

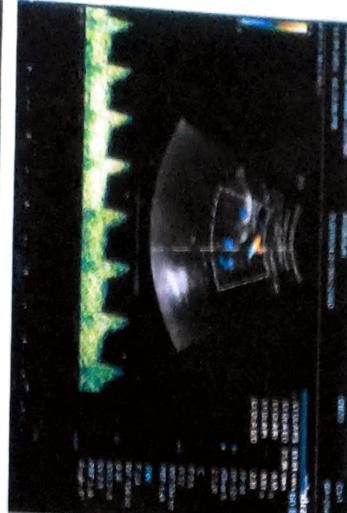

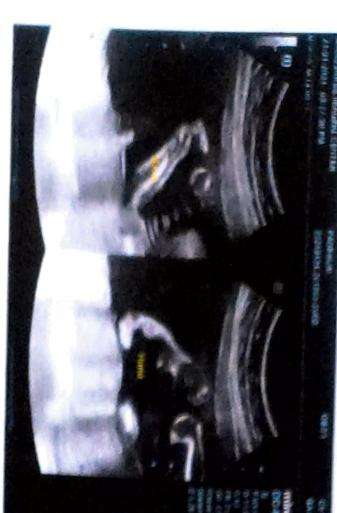

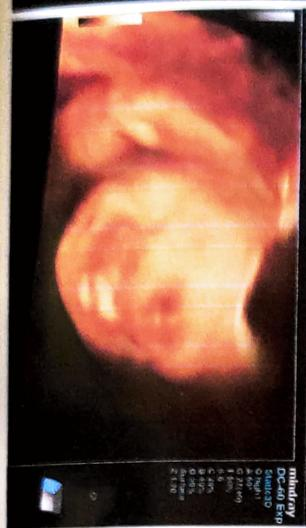

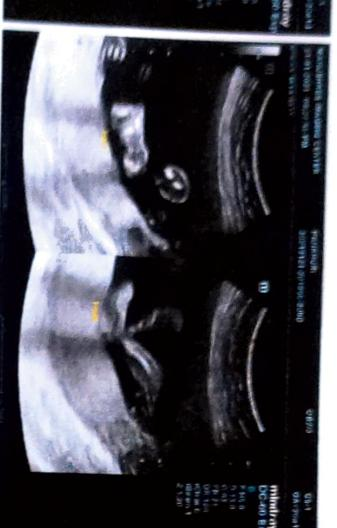

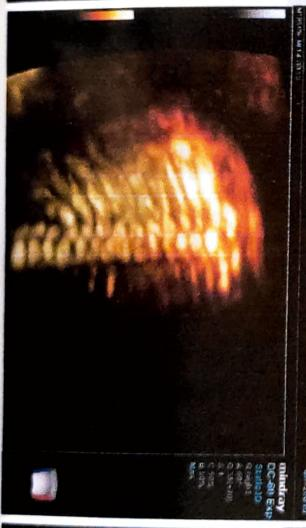

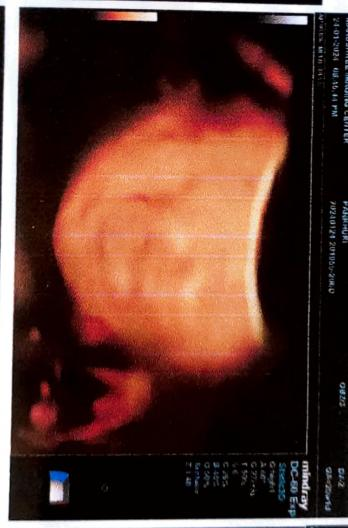

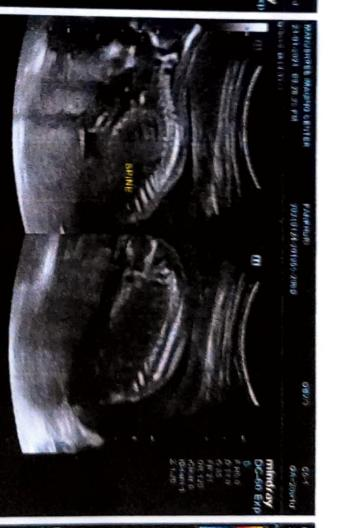

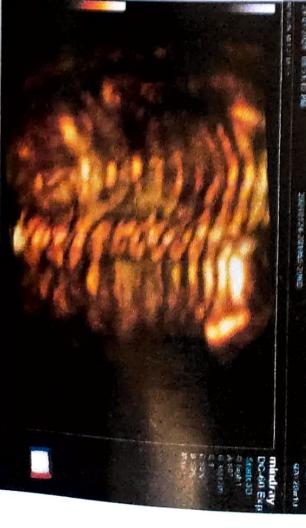

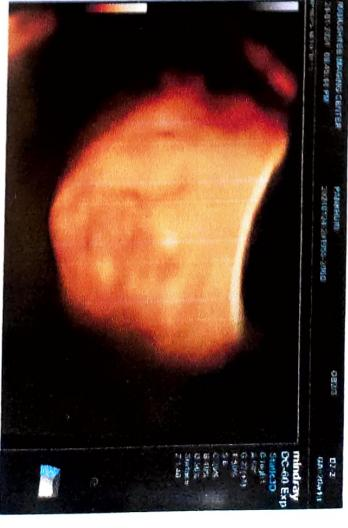

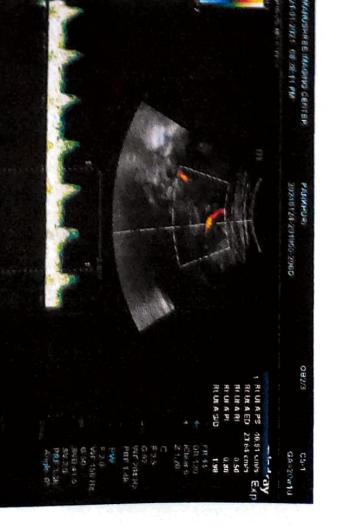

# L. N. MEDICAL COLLEGE & J. K. HOSPITAL

J. K. TOWN, KOLAR ROAD, BHOPAL

Phone : 0755 - 4087000, 4087006



OPD R 263

## OPD REGISTRATION

UHID NO.	: LMH2024029622	Registration Date	: 19-Jan-2024
Patient Name	: Mrs PANKHURI TAMRAKAR	Age / Gender	: 30 Year(s)/Female
Guardian Name	: W/O Bhavesh	Patient type	: New
Address	: sarvadhrm b sector kolar road bhopal,	Department	: Obstetrics and Gynecology
Payer	: General	Ayushman Card No	: -----

1st Visit

old w DR ADITI SINGH (AP)

H/O Drug Allergy

Fill Whichever is Applicable

Allergy:

Temp:

Pulse: 102

°C/F

/min

/min

R.R.:

B.P.: 110/60

mmHg

SpO<sub>2</sub>:

Pain: 100+

%

Weight:

Height: 55kg.

/10

Kg

cm

Length:

cm

Head C.:

cm

MUAC:

Adv

cm

DLMP:

- CBC

EDOD:

- URM

Gravida:

- ABORN

Para:

- F/T/PT/TH

Abortion:

-

Live:

- HIV/HBStg/

HCV/HBVR

Vision BE

- N/A

R/E:

- Target

L/E:

- Scan

- Quadrangle marker

- DIPS

O/H :- PRIMI

AMC - 1 yr.

M/H :- LMP - 5/9/23.

EDD - 11/ Jun/24

DOB - 19 wk + 3 days by (COP)

POG - 21 w/e + 1 days (by UScan 19/12/23 → 16<sup>+</sup> w/e)

P/M/C - Regular

PMH:- pt a was a seed hypothyroid; on Tab THYROX 25mcg : 5/12/29  
No H/o DM/HTN/ Asthma / TB; No H/o BT in past  
No H/o chronic illness; No H/o major surgery in past.

P/H:- N/A

Adv

- Cap Uprise D3 60/c - 0  
(once a week X 6 weeks)

- Tab Susten SR 300mg  
- 0 HS X 15 days

- Tab Ferugth - 0 OD

- Tab CC LAM - 0 OD

- Target Scan c Quadrangle marker

Doctor's Name & Signature

- Rev Review c Report.

Pain Assessment Tool

0 1 2 3 4 5 6 7 8 9 10

8962524398

Pankhuri

Adv Quadrangle Marker  
Test

Anty

DR Sweta (P-2)