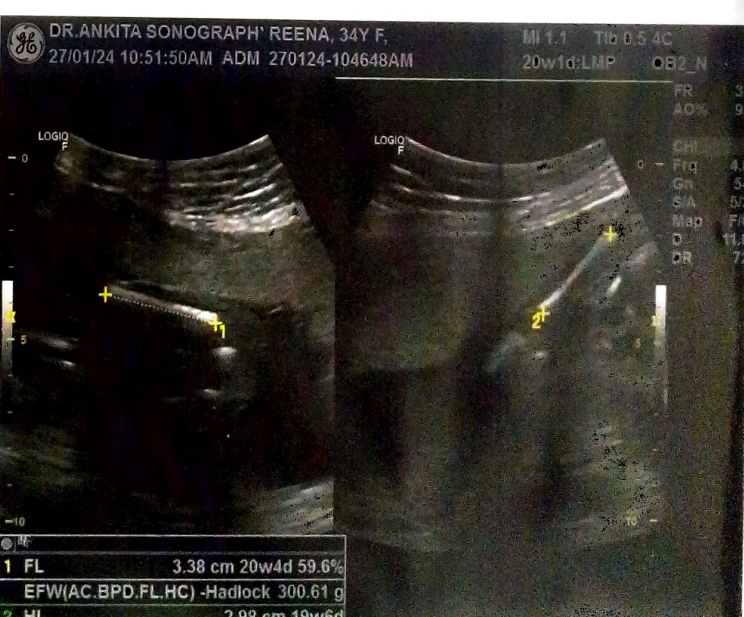
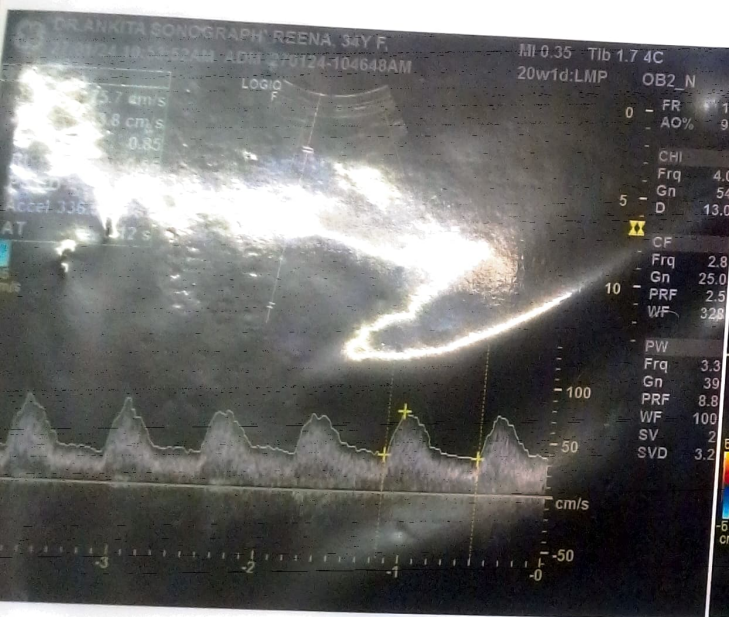
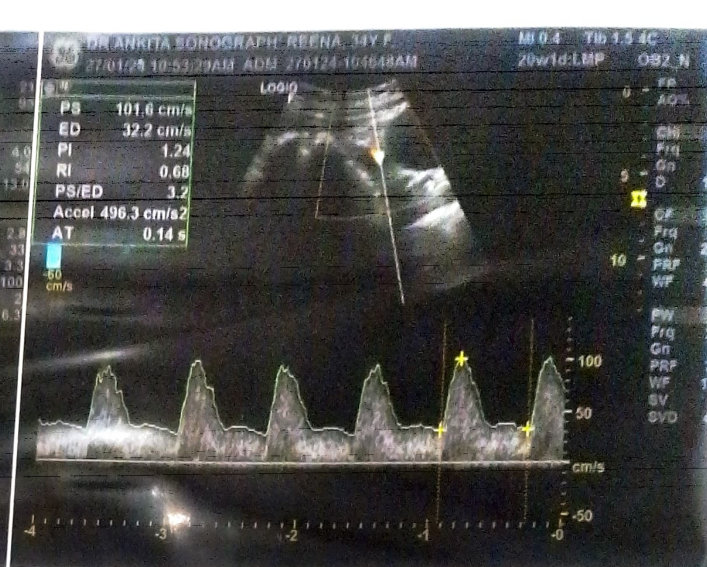
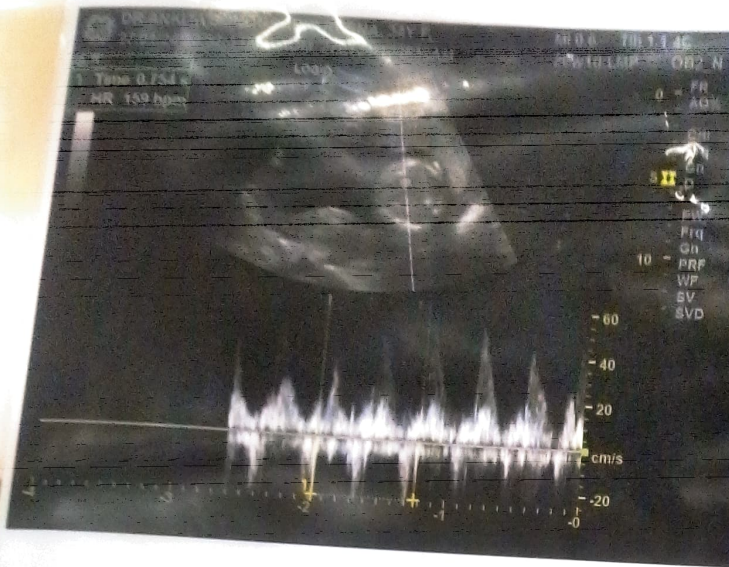






DR. ANKITA SONOGRAPHY REENA, 34Y F  
27/01/24 10:47:00AM ADM 270124-104648AM  
20w1d:LMP

| Origin    | LMP | 08/09/2023 | BBT  | GA 20w1d      | EDD(LMP) | 14/06/2024 |
|-----------|-----|------------|------|---------------|----------|------------|
| Fetus A/1 |     |            | CUA  | 19w4d+/- 1w3d | EDD(CUA) | 18/06/2024 |
| FetusPos  |     |            | PLAC |               |          |            |

Page 1/2

| B Mode Measurements |          |       |                        |
|---------------------|----------|-------|------------------------|
| BPD(Hadlock)        | 4.49 cm  | 4.49  | Avg. 19w4d 17w6d-21w2d |
| TCD(Hill)           | 2.02 cm  | 2.02  | Avg. 19w3d 18w4d-20w3d |
| HC(Hadlock)         | 16.05 cm | 16.05 | Avg. 18w6d 17w3d-20w2d |
| OFD(HC)             | 5.59 cm  | 5.59  | Avg. 18w6d 16w5d-20w6d |
| AC(Hadlock)         | 13.31 cm | 13.31 | Avg. 19w6d 17w1d-22w4d |
| HL(Jeanty)          | 2.98 cm  | 2.98  | Avg. 20w4d 18w6d-22w3d |
| FL(Hadlock)         | 3.38 cm  | 3.38  | Avg. 19w3d             |
| BD(Jeanty)          | 3.01 cm  | 3.01  | Avg.                   |
| NT                  | 0.28 cm  | 0.28  | Avg.                   |
| Va                  | 0.38 cm  | 0.38  | Avg.                   |

| 2D Calculations            |                               |
|----------------------------|-------------------------------|
| EFW(AC BPD,FL,HC) -Hadlock | 300.61g+/-45.09g (11oz+/-2oz) |
| EFW(Hadlock)-GP            | 18.1%                         |
| CI(Hadlock)                | 80.32 (70.00-86.00)           |
| FL/AC(Hadlock)             | 25.43 ( - )                   |

# अकिता विजयवर्गीय

बी. एस. डी. एम आर डी  
र आई. फेलोशिप :  
डी हॉस्पिटल, मुंबई  
हॉस्पिटल, मुंबई  
ज्योलाजिस्ट :

हॉस्पिटल, नोएडा  
बी. हॉस्पिटल, दिल्ली  
हॉस्पिटल लिमिटेड, कानपुर  
जवाहर लाल नेहरू कैंसर हॉस्पिटल, भोपाल  
PATIENT'S NAME : MRS. REENA

## DR. ANKITA VIJAYVARGIYA

MBBS, DMRD

### MRI FELLOWSHIPS :

- NANAVATI HOSPITAL, MUMBAI
- HINDUJA HOSPITAL, MUMBAI

FMF Certified from

Fetal Medicine Foundation

Reg. No. MP-8932

### FORMER RADIOLOGIST AT:

- FORTIS HOSPITAL, NOIDA
- G.T.B HOSPITAL, DELHI
- REGENCY HOSPITAL LTD, KANPUR
- JAWAHAR LAL NEHRU CANCER HOSPITAL, BHOPAL

REF. BY : DR. PUJA SINGH ( MBBS, DGO)

AGE/SEX : 34Y/ F

DATE : 27.01.2024

### OBSTETRIC SONOGRAPHY WITH TARGETED FETAL SCAN

Sittings – 1

Total examination time – 35 Min.

LMP : 08.09.2023

GA (LMP) : 20 wk 1 d

EDD : 14.06.2024

Single live fetus seen in the intrauterine cavity in **Cephalic** presentation.

Spontaneous fetal movements are seen. Fetal cardiac activity is regular and normal & is 159 beats /min.

#### FETAL GROWTH PARAMETERS

|          |       |    |    |    |     |                       |
|----------|-------|----|----|----|-----|-----------------------|
| BPD      | 44.9  | mm | ~  | 19 | wks | 4 days of gestation.  |
| HC       | 160.5 | mm | ~  | 18 | wks | 6 days of gestation.  |
| AC       | 133.1 | mm | ~  | 18 | wks | 6 days of gestation.  |
| FL       | 33.8  | mm | ~  | 20 | wks | 4 days of gestation . |
| HL       | 29.8  | mm | ~  | 19 | wks | 6 days of gestation . |
| CD       | 20.2  | mm | ~  | 19 | wks | 3 days of gestation.  |
| OD       | 30.1  | mm | ~  | 19 | wks | 3 days of gestation.  |
| F        | 2.8   | mm | -- | -- | --  | --                    |
| /(atria) | 3.8   | mm | -- | -- | --  | --                    |

Quantity of liquor is adequate. Placenta is placed high, left antero-lateral (grade I ). Cervical length is normal 3.1 cm. Internal OS is closed at present.

EDD by USG – 18.06.2024 .

EFW – 300 gm +/- 45 gm.

➤ Baseline screening of both uterine arteries was done & reveals mean PI of ~ 1.045 (WNL for gestation ) .

#### IMPRESSION:

- ↓ Single, live, intrauterine fetus.
- ↓ Fetal size corresponds to 19 weeks 4 days +/- 1 week 3 days .
- ↓ Fetal gross morphology examination within normal limits.

P.T.O

### Head:

- Head appears normal in size and shape.
- Cerebral structure appears normal.
- Both Lateral ventricles appear normal. TD at atrium (LVa) measured 3.8 mm. Cavum Septum Pellucidum is seen.
- Cerebellum appears normal. Transverse cerebellar diameter (TCD) measures 20.2 mm.
- Cisterna Magana is Normal in size (4.2 mm) and shape.
- No SOL is seen.

### Spine:

- Full length of the vertebral column is visualized in Sagittal, Coronal and transverse planes. Normal alignment of vertebrae was recorded. No obvious defect was visualized.

### Neck:

- No cystic lesion is visible around the fetal neck.
- Nuchal skin fold thickness (NF) measured 2.8 mms.

### Face:

- Fetal face was visualized in profile and coronal scans.
- Both eyeballs, nose and lips appear normal.
- Nasal bone was well visualized.
- Pre-maxillary triangle appears intact.

### Thorax:

- Normal cardiac situs and position.
- Four chambers view and outflow tracts view appear normal. *All cardiac anomalies are out of preview of this study, dedicated Echo is not done & may be suggested for the same.*
- Both lungs were visualized.
- No evidence of pleural or pericardial effusion.
- NO SOL seen in thorax.

# डॉ. अंकिता विजयवर्गीय

डॉ. बी. बी. एस. डी. एम. आर. डी.  
आर. आई. फेलोशिप :  
रावटी हॉस्पिटल, मुंबई  
रावटी हॉस्पिटल, मुंबई  
रेडियोलॉजिस्ट :  
रेडियोलॉजिस्ट, नोएडा  
टी. बी. हॉस्पिटल, दिल्ली  
सी हॉस्पिटल लिमिटेड, कानपुर  
हॉस्पिटल, भोपाल  
MRS. REENA

## DR. ANKITA VIJAYVARGIYA MBBS, DMRD

### MRI FELLOWSHIPS :

- NANAVATI HOSPITAL, MUMBAI
- HINDUJA HOSPITAL, MUMBAI

FMF Certified from  
Fetal Medicine Foundation  
Reg. No. MP-8932

### FORMER RADIOLOGIST AT:

- FORTIS HOSPITAL, NOIDA
- G.T.B HOSPITAL, DELHI
- REGENCY HOSPITAL LTD, KANPUR
- JAWAHAR LAL NEHRU CANCER HOSPITAL, BHOPAL

### Abdomen :

- Anterior abdominal wall appears intact. Umbilical cord insertion was visualized.
- Normal abdominal situs.
- Fetal liver, gall bladder, stomach and bowel loops appear normal.
- No ascitis.

### Urinary Tract :

- Both kidneys appear normal in size. No pelvicalyceal dilatation.
- Urinary bladder appears normal.

### Limbs :

- All the four limbs are seen. The long bones appear normal for the period of gestation.
- Both the hands and feet appeared normal.

### mb. Cord :

- Cord appears normal and reveals two arteries and one vein.

It must be noted that detailed fetal anatomy may not always be visible due to technical difficulties related to fetal position, amniotic fluid volume, fetal movements, maternal abdominal wall thickness & tissue echogenicity. Therefore all fetal anomalies may not be detected at every examination. Patient has been counselled about the capabilities & limitations of this examination. )

Dr. Ankita Vijayvargiya, declare that while conducting Sonography I have neither detected nor disclosed the of the fetus to anybody in any manner. )

( DR. ANKITA VIJAYVARGIYA )