

WPNL00117-24-01-23-29

Parameter	Value	Unit	Range	Age	Range	GA	Method
CRL	5.76	cm	5.74 - 5.78	12w2d	12w2d	12w2d	12w2d
GA	12w2d						
OR	OR						





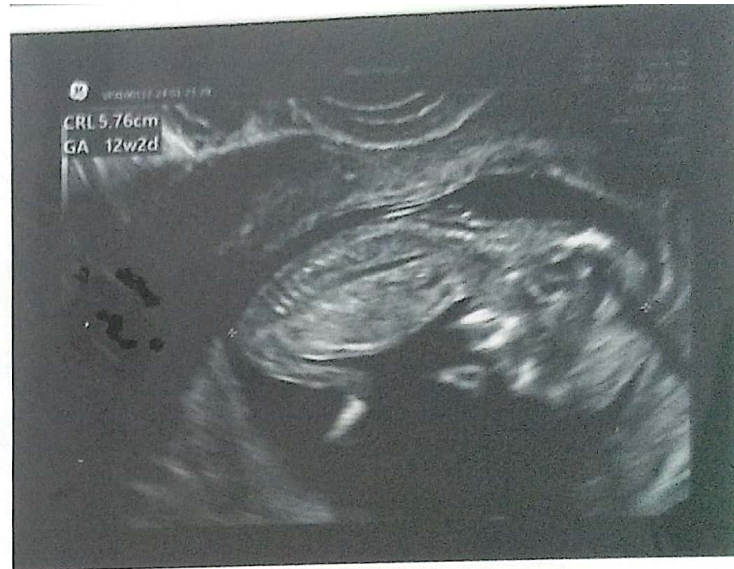

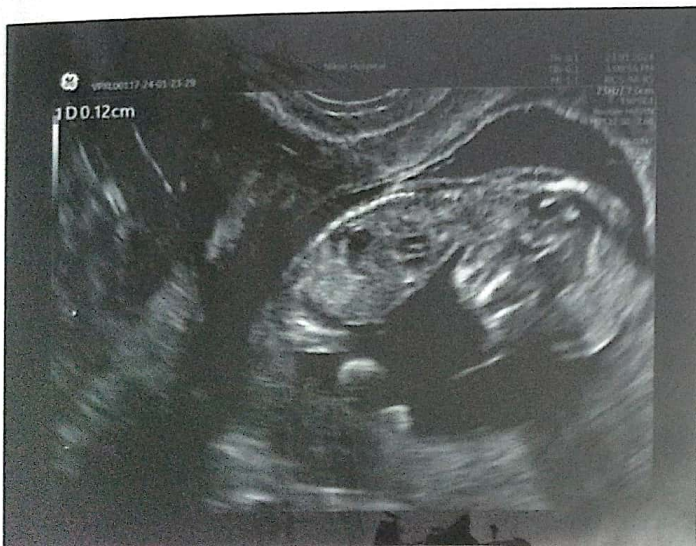

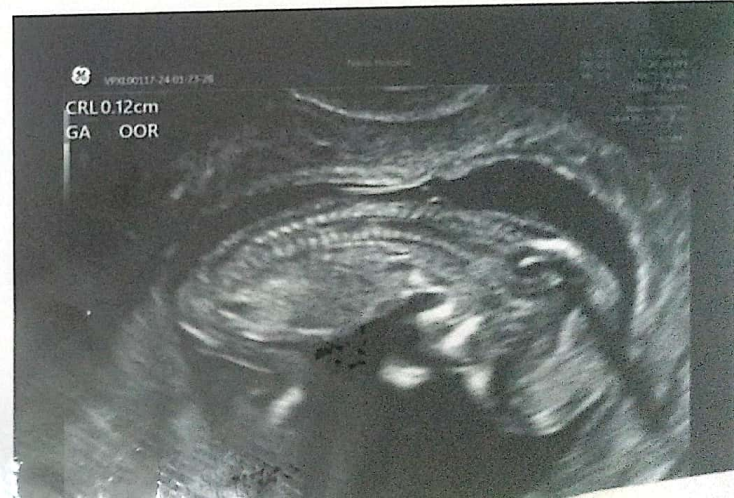

NIKOS HOSPITAL & RESEARCH CENTRE

MIDLAND

DIMAPUR- 797112, NAGALAND

NAME: Mrs Sukmani

DATE: 23/01/24

AGE: 32 YRS

SEX: FEMALE

REFD BY: DR. Sunil

PARTS SCANNED: USG (LOWER ABDOMEN)

Uterus: Is anteverted, and shows foetus of 12wk2days

Foetus shows adequate cardiac activity and movements

EDD is on 04/08/2024

NT thickness measures 1.2mm

Nasal bone seen normally

No free fluid seen in pouch of Douglas.

Ovaries: Both ovaries are normal in size and echotexture. No focal lesions seen

IMPRESSION:

- ***Early intrauterine pregnancy***
- ***Normal NT thickness and Nasal bone***

Dr. Sunil Sharma