



NIKOS HOSPITAL & RESEARCH CENTRE
MIDLAND
DIMAPUR- 797112, NAGALAND

NAME: Mrs Sonam

DATE: 24/01/24

AGE: 27 YRS

SEX: FEMALE

REFD BY: DR. Sunil

PARTS SCANNED: USG(LOWER ABDOMEN)

Uterus: Is anteverted, and shows foetus of 12wk6days

Foetus shows adequate cardiac activity and movements

EDD is on 01/08/2024

NT thickness measures 1.9mm

Nasal bone seen normally

No free fluid seen in pouch of Douglas.

Ovaries: Both ovaries are normal in size and echotexture. No focal lesions seen

IMPRESSION:

- *Early intrauterine pregnancy*
- *Normal NT thickness and Nasal bone*

Dr. Sunil Sharma



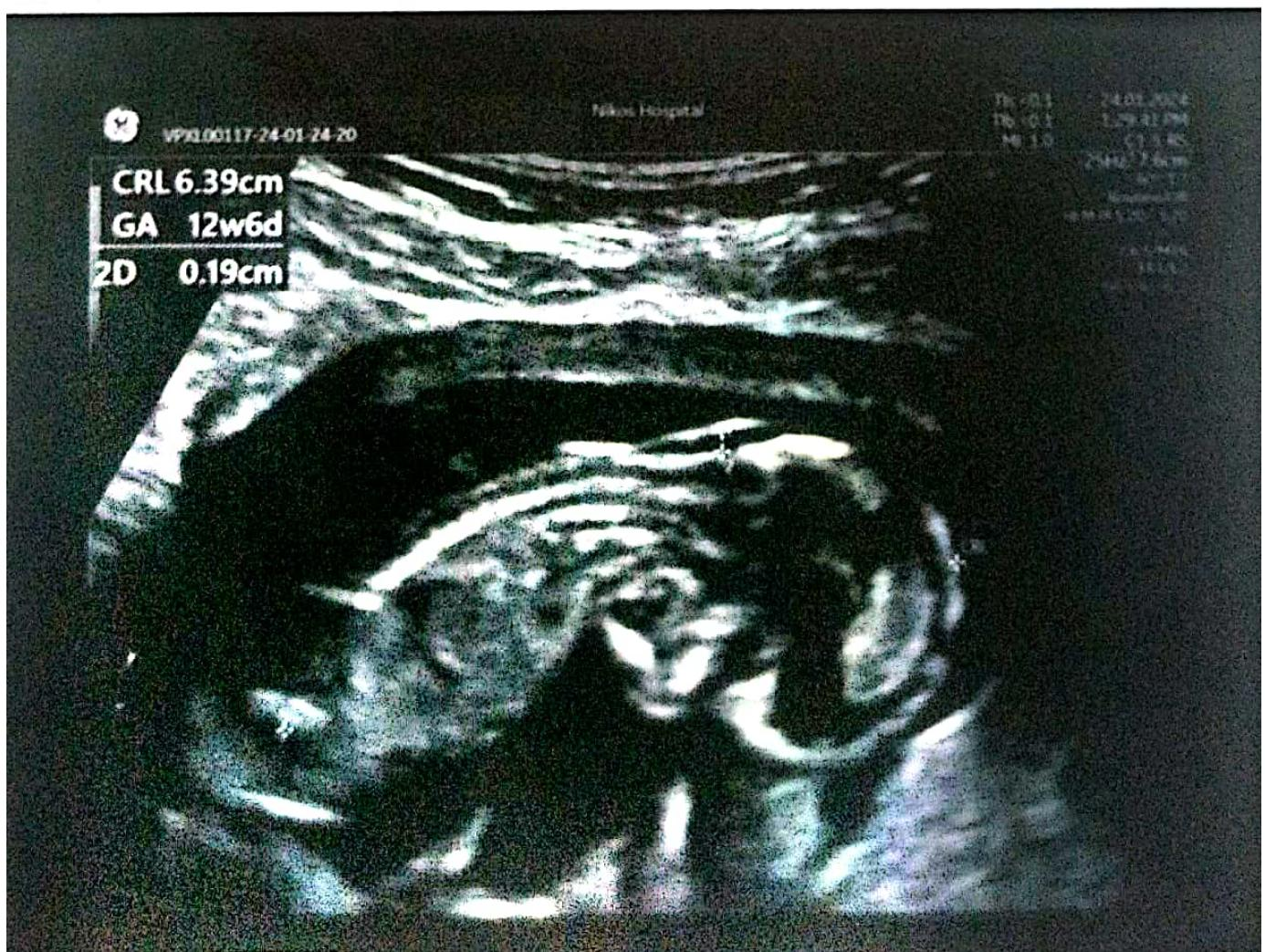

Nikos Hospital		Date of Exam: 24.01.2024		Page: 1/25	
Name:		DOB:		Sex:	Female
Patient ID:	VPKL00117-24-01-24-20	Perf. Phys.:			
Indication:		Ref. Phys.:			
LMP:	GAI(LMP)	EDD(LMP):		G:	Ab
DOC:	GA(AUA)	EDD(AUA):	01.08.2024	P:	Ex
EFW (Hadlock/AC/BPD/FL/HC)	Value	Range	Age	Range	GP: Hadlock
2D Measurements: AUA EFW	Value	m1	m2	m3	GP: N/A
CRL (Hadlock)	6.39 cm	6.39		avg.	Age: 12w6d

