

SHIVALAYA HOSPITAL

MIC 58, Sumitra Parivar Phase 1, Kolar Road, Bhopal
 E-mail: drjaya.namdeo@gmail.com
 For Appointment Call: 626 210 6767, 0755 292 4400

Dr. Jaya Namdeo

MBBS, DGO

प्रसूति एवं स्त्री रोग विशेषज्ञ
 विशेषज्ञ एनफर्टिलिटी

Ex. Consultant Malti Hospital, Bhopal

Ex. Consultant, Nobel Hospital, Bhopal

Ex. Registrar, MGM, Medical College, Indore

Ex. Consultant Indira Memorial Hospital, Indore

Cell: +91 98264 83481

Reg No: M.P.-8203

Dr. Anupama Shrivastava, Age - 25 yrs

12/12/24

ANC Comm + 21 days

10 vomiting since 1 month

22/11/27

3-4/12/27

12/12/27

TH-315

B

→ Admin Admission :-

→ Rule ~~Fetal~~ Foame + ODOX 15 days

SHUF 6wks

→ The Guard in ND + ODOX 15 days

1G A1
 sp/ Atm/ | 88c (gut) |
 17 days

Adm

→ NTScan

+ Vaginal

→ mth

28/12

TH-142

(P-H)

RN-582

HS-12.27.27

1w/60

110/60

52/32

→ SH 1510



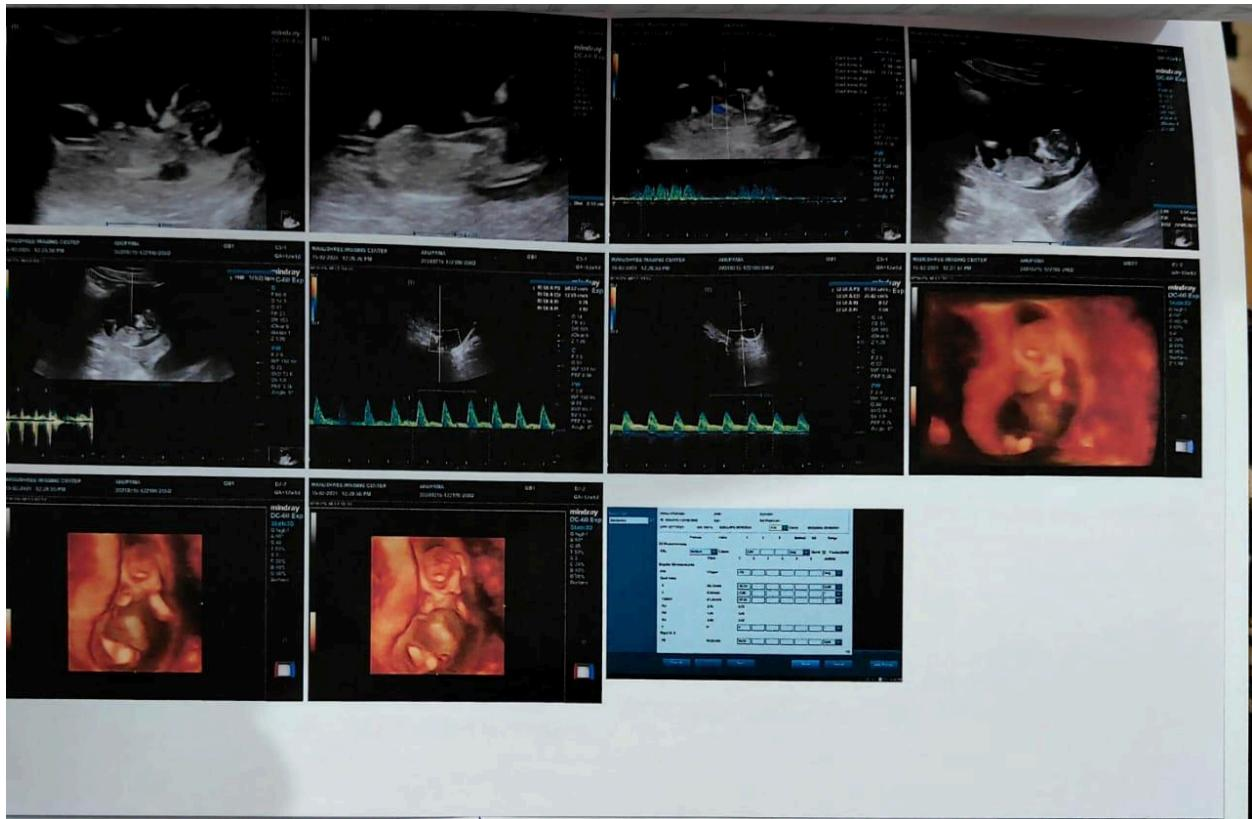

MANUSHREE IMAGING CENTRE

Dr. Mayank Ujjaliya

MD Radiodiagnosis

Reg. No.: MP-16150

Ex. Consultant Radiologist
Bansal Hospital, Bhopal

Ex. SR. PGIMER Chandigarh

Ex. Consultant Star Hospital, Ahmedabad

PN Name:	MRS. ANUPAMA SHIVPURIYA	Age/Sex:	35 Years / Female
Ref. By:	DR. JAYA NAMDEO DGO	Date:	15/02/2024

USG OBSTETRICS NTNB/EARLY ANOMALY SCAN

LMP- 22.11.2023

GA LMP- 12w1d.

Findings:

Single intrauterine gestation seen.

Changing lie and presentation.

Placenta -Posterior.

CRL- 55 mm corresponding to 12w1d.

Fetal heart rate 175 b/min.

Internal os is closed. Cervical length 4.3 cm.

First trimester anomaly scan

Nasal bone – present

Nuchal translucency (NT) measures – 1.0 mm (normal).

Normal ductus venosus waveform with positive 'a' wave.

Right uterine artery PI-1.92. Left uterine artery PI-1.09. Mean PI-1.50 (34th centile-normal).

IMPRESSION: Ultrasound findings are suggestive of single live intra-uterine pregnancy. The approximate gestational age is around 12w1d.

EDD by USG-28.08.2024

I, Dr. Mayank Ujjaliya, MD declare that while conducting USG, I have neither declared nor disclosed the sex of her fetus to anybody in any manner.


DR. MAYANK UJJALIYA
MD (MP-16150)



Shop No. 4, CI Square, Kolar Road, Bhopal
Ph.: 0755-3597661, 9303614620

Timing : 9:00 am to 9:00 pm
Sunday : 10:00 am to 12:00 pm

This report is not valid for Medico legal purpose