

2200

Mrs. Preeti Thakur

28/12

Double marker

HT-5.7

wt-7/kg

DR. BINDU JOSEPH

ID: D59283-24-02-13-9

prtl



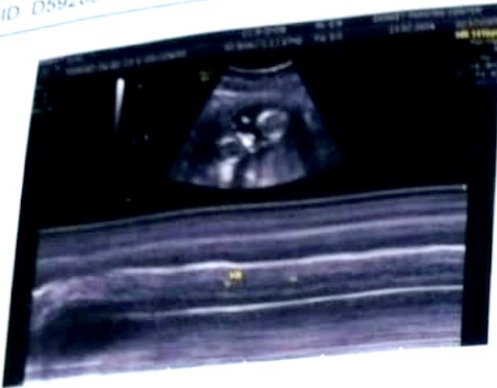

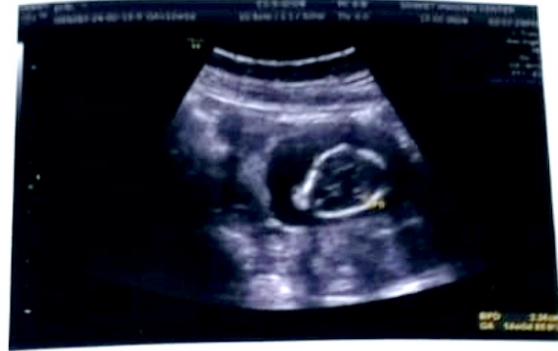

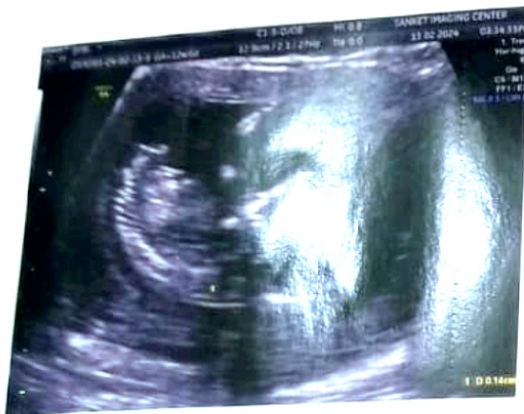

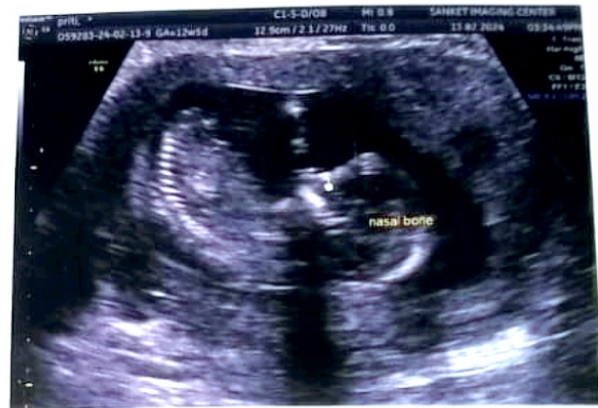

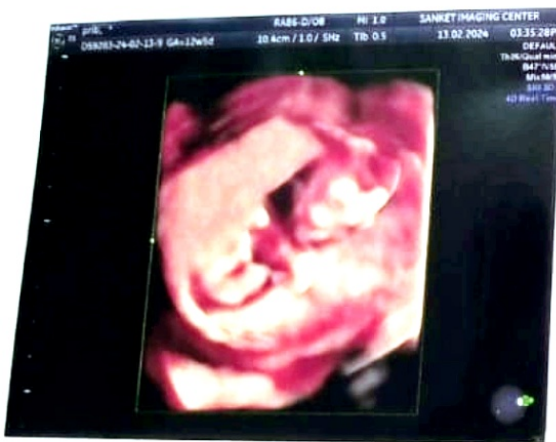

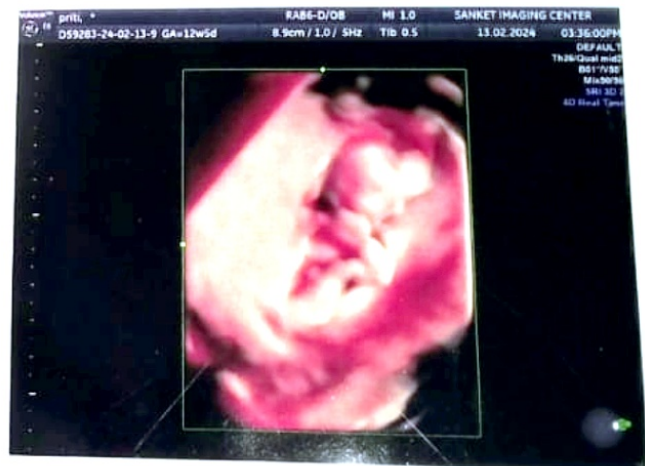

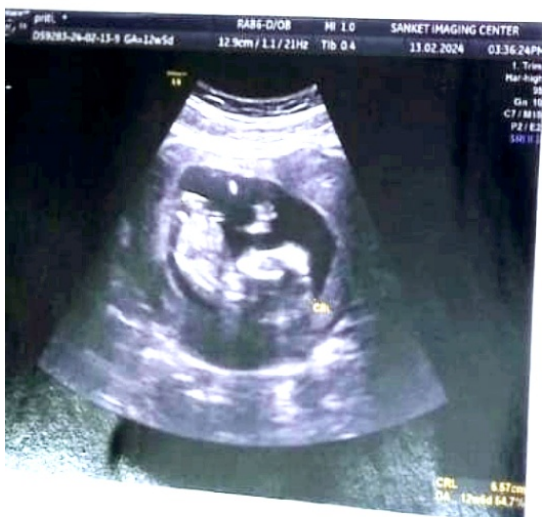

ST. JOSEPH HOSPITAL



भारत सरकार
Government of India

भारतीय विशिष्ट पहचान प्राधिकरण
Unique Identification Authority of India

नामांकन क्रम / Enrollment No. : 0820/28014/25884

To
Preeti
प्रीति
D/O Jagdish Singh Purviya,
Makan No 368,
Post- Bhataganv,
Teh- Sohagpur,
VTC: Bhatgaon,
District: Hoshangabad,
State: Madhya Pradesh, PIN Code: 461771,
Mobile: 9754158831

25/03/2012

03542891



KF035428917F1



आपका आधार क्रमांक / Your Aadhaar No. :

7038 7163 0743

मेरा आधार, मेरी पहचान



भारत सरकार
Government of India



प्रीति
Preeti
जन्म तिथि / DOB: 01/07/1997
महिला / Female

7038 7163 0743

मेरा आधार, मेरी पहचान

SANKET IMAGING CENTER

(A Unit of Advitiya Imaging And Medical Systems Pvt. Ltd.)

1.5 TESLA DIGITAL MRI
HIGH SPEED MDCT

<FACILITIES>

ANGIOGRAPHY
ULTRASONOGRAPHY

COLOR DOPPLER
DIGITAL X-RAY

PT. NAME	MRS PREETI THAKUR	AGE	25 Y/FEMALE
REF. DOCTOR	DR. BINDU JOSEPH	DATE	13/02/2024

ULTRA SOUND EARLY PREGNANCY SCAN(NT-NB SCAN)

LMP - 16/11/2023

GA(LMP) -12w05d

GA(USG)-12w06d

EDD(USG)- 21/08/2024

Imaging findings

Gravid uterus with single intrauterine gestation sac is seen. Decidual reaction is adequate.

Fetal pole seen. Fetal placenta appears forming on posterior wall of uterus.

Fetal cardiac activity is visualized. Fetal heart rate measures 141 beats/min.

CRL measures 6.5 cm corresponding to 12weeks and 06 day.BPD-2.3cm-14w0d.

Nuchal thickness within normal limit measures 1.4mm.Nasal bone is visualized.

Chorionic lining is smooth & regular. No evidence of choriodecidual separation seen.

Internal os is closed. Endocervical canal appears normal. Cervical length 3.6 cm.

Myometrium is normal. No obvious myoma noted.

No adnexal mass or ectopic seen.

No free fluid seen in POD.

Impression: Gravid uterus with single live intrauterine gestation corresponding to 12weeks and 06 days seen.

- Nuchal thickness within normal limit measures 1.4mm.Nasal bone is visualized.

I, Dr.SUMIT KUMAR VERMA declare that while conducting USG on Mrs. priti I have neither declared nor disclosed the sex of her fetus to anybody in any manner

DR SUMIT KUMAR VERMA, MBBS, MD

Consultant Radiologist.

REG. NO. MP-6510

Add : Narayan Nagar, ITI Road, Warehouse Ke Samne, Ward No. 17, Narmadapuram - 461001 Ph. : 07574796266