

FREEDOM HOSPITAL
GANDIPETH
GASTROPEdia SPECIALITY CLINICS-7842799509

NAME	:: Mrs. A Suganamma	Patient ID	:: 240210002	DATE	:: 10-02-2024
REF DR.	:: Freedom Hospital	Age	:: 65 Years	Sex	:: Female

COLONOSCOPY REPORT

Indication : Loose stool

Premedication : None.

P/R : Nad.

Proctoscopy : Nad.

Rectum : Normal.

Sigmoid Colon : Normal.

Transverse Colon : Normal.

Ascending Colon : Normal.

IC Valve : Normal.

Cecum : Normal.

Terminal Ileum : Normal.

Impression : Normal Study

Dr. Vinod W Chahare

DNB medical Gastroenterology



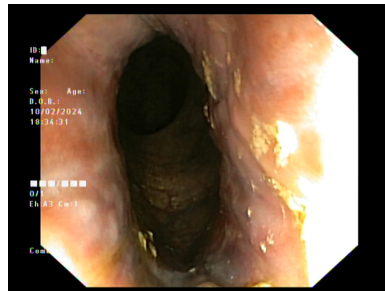

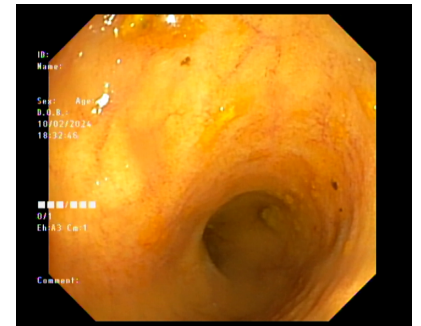

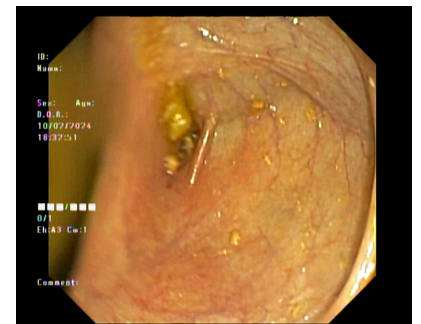

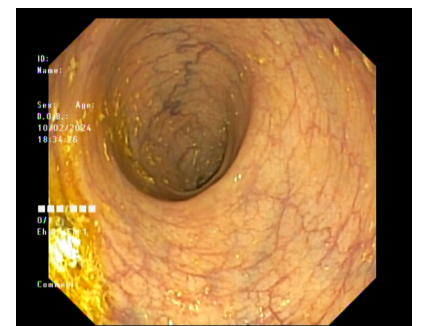

Consultant Gastroenterologist